

MANUAL  
OF  
OTOLOGY  
AND  
Rhinology

T. H. Jr.

YALE  
MEDICAL LIBRARY



HISTORICAL  
LIBRARY

THE GIFT OF  
Mrs. Thomas B. Walsh

Thomas Walsh Jr.







Digitized by the Internet Archive  
in 2012 with funding from  
Open Knowledge Commons and Yale University, Cushing/Whitney Medical Library



A MANUAL  
OF  
OTOLOGY.

BY

GORHAM BACON, A.B., M.D.,

PROFESSOR OF OTOTOLOGY IN CORNELL UNIVERSITY MEDICAL COLLEGE, NEW YORK ;  
AURAL SURGEON, NEW YORK EYE AND EAR INFIRMARY.

*WITH AN INTRODUCTORY CHAPTER.*

BY

CLARENCE JOHN BLAKE, M.D.,

PROFESSOR OF OTOTOLOGY IN HARVARD UNIVERSITY.

SECOND EDITION, REVISED AND ENLARGED.

WITH 114 ILLUSTRATIONS AND 3 PLATES.



LEA BROTHERS & CO.,  
NEW YORK AND PHILADELPHIA.

Entered according to the Act of Congress in the year 1900, by

LEA BROTHERS & CO.,

In the Office of the Librarian of Congress. All rights reserved.

RF121  
900 B

DORNAN, PRINTER.

## PREFACE TO SECOND EDITION.

---

THE demand for a second edition of this Manual in less than two years from the publication of the first is a source of pardonable gratification to the author.

In preparing this new edition the aim has been to bring it thoroughly up to date without altering its character and scope. To accomplish this the addition of some twenty-five pages of new matter has been necessary, a portion of which is occupied by a continuation of the introductory chapter from the pen of my friend, Dr. Blake. More extended consideration is given to the Schwartze-Stacke operation and to the use of the normal saline solution in intravenous injections.

The series of illustrations has been greatly enlarged and improved, the more notable additions being a plate containing nine colored figures of the drum membrane in health and disease, and another showing the pneumatic cells and tympanic cavity, while four temperature charts of brain abscess, sinus thrombosis, and leptomeningitis will be found to possess interest. A number of old illustrations have been replaced with new ones,

earliest stages, for thus is insured the best chance of preventing the more serious lesions, such as mastoid disease and intracranial complications. To these subjects I have purposely allotted considerable space on account of their major importance and the successful results that have of late followed operative interference therein.

In the preparation of this Manual I am greatly indebted to the kind assistance of my friend and colleague, Dr. Clarence J. Blake, of Boston.

47 WEST FIFTY-FOURTH STREET, NEW YORK.

September, 1898.



# CONTENTS.

---

	PAGE
INTRODUCTION . . . .	17
CHAPTER I.	
ANATOMY AND PHYSIOLOGY OF THE EAR . . . .	30
CHAPTER II.	
METHODS OF EXAMINATION OF THE EAR . . . .	66
CHAPTER III.	
DISEASES OF THE AURICLE . . . . .	97
CHAPTER IV.	
DISEASES OF THE EXTERNAL AUDITORY CANAL. . . .	112
CHAPTER V.	
DISEASES AND INJURIES OF THE DRUMHEAD AND MIDDLE EAR . . . . .	140
CHAPTER VI.	
OTITIS MEDIA PURULENTA ACUTA, OR ACUTE PURULENT OTITIS MEDIA . . . . .	155
CHAPTER VII.	
ADENOID GROWTHS. ENLARGED TONSILS. DISEASES OF THE NASAL PASSAGES . . . . .	173

## CHAPTER VIII.

	PAGE
OTITIS MEDIA CATARRHALIS CHRONICA, OR CHRONIC CATARRHAL OTITIS MEDIA . . . . .	206

## CHAPTER IX.

OTITIS MEDIA PURULENTA CHRONICA, OR CHRONIC PURU- LENT OTITIS MEDIA, OR CHRONIC SUPPURATIVE INFLAMMATION OF THE MIDDLE EAR. . . . .	240
---	-----

## CHAPTER X.

GRANULATIONS AND POLYPI—CARIES AND NECROSIS OF THE TEMPORAL BONE . . . . .	269
---	-----

## CHAPTER XI.

DISEASES OF THE MASTOID PROCESS . . . . .	288
---	-----

## CHAPTER XII.

INTRACRANIAL COMPLICATIONS . . . . .	335
--------------------------------------	-----

## CHAPTER XIII.

DISEASES OF THE SOUND-PERCEIVING APPARATUS . . . . .	382
--	-----

## CHAPTER XIV.

DEAF-MUTISM . . . . .	402
-----------------------	-----

# MANUAL OF OTOLOGY.

## INTRODUCTION.

THE growth of medical education during the past thirty years, shown in no way more markedly than by the establishment of special lines of research, has resulted in the practical advance of the so-called specialties in medicine, and, as a necessary result, an extension of medical school work, to enable it to include for the student such information in the special branches of his profession as he may be able to apply in the course of a general practice.

The extent of this instruction is limited both by the time which may be allotted to it in deference to the demands of other departments and by the ease or difficulty attending the particular form of clinical instruction.

The inaccessibility of all but the outermost parts of the organ of hearing to other than individual inspection, and the difficulty, therefore, of demonstration of diseases of the deeper portions of the ear, except to small classes or sections of a class, greatly limit the amount of instruction in clinical otology which may be given in the usual medical school course. The supplementing of undergraduate teaching by graduate instruction in the special branches of medicine has done something to

compensate for this defect, but has opened the door to an evil in the establishment of short courses in otology, as in other departments, which can, in a limited time, afford only a little knowledge and enable the superficial student to assume that he has acquired an ability in special practice which could really be obtained only through long and serious study.

The difficulty here presented, which can be met only by a considerable extension of the medical school curriculum and by the establishment of graduate departments of medical schools and graduate schools giving only long courses to small classes or to individual students, and including abundance of clinical material with adequate opportunities for continual observation of cases, is in a measure temporarily provided for by the publication of elaborate text-books, carefully compiled and richly illustrated. The demand for such text-books has resulted in their numerous production, and at the same time has awakened in both the student and the practitioner the desire for more compact compilations which afford in a small and conveniently accessible compass the information most desirable from a practical point of view. In a field comprising, as does otology, so much of interest and importance, and so many minute definitions, the selection and condensation of the subject-matter is a task of no little difficulty, and one which is to be accomplished only by the presentation of some of the subjects in a merely suggestive form, in order that space may be accorded for the necessary elaboration of others.

The book here presented has this aim in view, and, in addition to a text covering the more important points in regard to which the student and practitioner require

immediate information, it is so compiled as to be a text-book of moderate dimensions and a book of ready reference.

So intricate is the structure of the temporal bone and so important the study of the relationships of its component parts, not only to the understanding of the physiology of the organ of hearing, but also as a preparation for intelligent surgical treatment of its diseases, that even the most careful and painstaking reading must be supplemented or accompanied by a study of sections of the bone itself in order to gain an accurate knowledge of its anatomy.

If, in addition to this, the student himself makes sections of the temporal bone, it will not only render his knowledge more exact, but the manual process of section-making will help to fix in his memory dimensions and points of relationship which as a surgeon it will be necessary for him to bear constantly in mind.

In that important portion of clinical work in otology which includes hearing-test, such knowledge of acoustics as is necessary to an understanding of the process of sound-transmission within the ear itself is of importance to the student and a necessity to the special practitioner, and to this may well be added such further knowledge of the general subject as may form a basis for original research.

This is to be sought either in collateral reading or in lectures on acoustics, and a course of instruction in otology to be complete should include not only individual study of the minute anatomy of the temporal bone, but a demonstrative course in experimental acoustics as well, in order to lay a proper foundation for the intelligent clinical study of diseases of the ear.

In the objective study of his patients the student cannot impress upon himself too forcibly the importance of accurate and repeated observation; the field for inspection is so small and the variations in appearance in disease so manifold that differential diagnosis is often most difficult, and inspection must be supplemented by careful revision of the history of the individual case and of its cognate symptoms.

No amount of reading can compensate for the lack of personal instruction and individual observation, but to the student and the practitioner, to whom this book is commended for the condensed information which it contains, it will be found also to bring that stimulation to further study which is one of the purposes of all teaching.

The publication of the second edition of this manual suggests certain practical considerations in regard to the study of otology which may be added as a continuation of the preceding chapter.

The training of hand and eye essential to manipulation and observation in so minute a field as that presented by the human ear is enough in itself to constitute this branch of surgical work a special one, and the general practitioner, covering as he does a wider field, cannot expect to do more than to draw general conclusions and to determine the limit beyond which he cannot with safety go, and in which he must call for assistance upon his specially educated colleague.

That this sort of definition of his possibilities by the general practitioner is very necessary is shown by the constantly recurring cases in aural clinics and private practice of patients who have been treated too much or unskilfully for a simple aural disease, or in whom



a serious aural trouble has been neglected for want of proper recognition.

To this state of things the inadequate instruction in otology in the undergraduate departments of many of our medical schools, and the short courses of instruction to graduates, which apparently promise a speedy equipment, have much contributed; while, on the other hand, the eagerness of the special practitioner to establish himself remuneratively tends to put the question of his more serious and scientific education into the background.

The remedy, inevitable in the course of time with the advance of medical education, may be furthered by limiting the instruction of the undergraduate student to such points as it may be necessary for him to know in order for him to meet successfully the average aural cases coming to him in general practice, and by making his instruction largely clinical; while of the special student there should be required at least a year of additional study and practical experience in some one of the special aural hospitals or hospital aural departments.

Short courses to graduates, except within the limits above defined, should as a whole be discouraged, while for the undergraduate, or graduate intending to enter special practice or desiring something more than the superficial knowledge which has within it an element of danger, long courses properly graded, and including a maximum of clinical training, should be required.

A knowledge of the appearance of the normal external auditory canal and drumhead is an essential prerequisite to the appreciation of the value of the objective symptoms of disease of these and deeper-seated parts, and this knowledge the general practitioner who

has been instructed in methods of examination can, in time, acquire by his own observation ; and in the cases of patients applying for relief on account of symptoms occurring in one ear only, it is well to make it a rule to examine both ears, the normal ear not only affording a standard of comparison in the individual case, but refreshing the memory of the observer with regard to the normal appearance. The differences of contour of the external canal and the variations in the surface of the drumhead within normal limits, though slight, are so many that the superposition of many mental pictures is necessary to the attainment of the composite picture which shall represent the normal average.

In the diseases of children especially, a familiarity with the methods of examination of the ear, based upon previous instruction and self-acquired in the course of a general practice, will often enable the physician to determine for himself that the ear is not a factor in the causation of perplexing symptoms or that its condition is one in which special attention is demanded, and he may be able to hold himself free from the blame emphasized by the late Dr. Edward H. Clark, and approvingly quoted by V. Troeltsch, to the effect that "the physician who fails to examine the ears of a child in the course of one of the acute exanthemata may justly be denominated an unscrupulous practitioner."

Very nearly 25 per cent. of the patients attending our aural clinics are children under fourteen years of age ; of this number 50 per cent. are the subject of suppurative inflammation of the middle ear, and of this number 10 per cent. or more owe their origin to the exanthemata of childhood ; while of the cases of

deaf-mutism throughout the United States, 27 per cent. have been the result of suppurative middle-ear disease in early childhood, and it is probable that the more thorough investigation and the systematic examination of the ears of children in our deaf-mute schools will show a still larger percentage of these cases.

Of the diseases of the ear which come under the consideration of the general practitioner, and which do not menace life, the first in the list is the so-called chronic catarrhal inflammation of the middle ear, which makes in the temperate zone about 30 per cent. of all the material ultimately referred to the aural specialist, and includes a series of changes in the soft tissues of the sound-transmitting apparatus which are still the subject of interested study and investigation ; and one of the many fields of research open to the student of the future in otology is the further acquired differentiation of those alterations in structure, the result of disease, which interfere with the transmission of sound, and the etiology of which is often to be traced to a remote source. As an example of this may be taken the peculiar and often puzzling cases of variable hearing occurring in young women who ultimately become very deaf to all sounds aurally conveyed. The great variations, occurring as they did in girls soon after puberty, or in young women who were the subjects of considerable nervous and emotional strain, led, without other ascertainable cause, to the conclusion that these variations were purely of neural origin, and being merely symptomatic, were to be dealt with solely through attention to the general condition. A special study of these cases, however, through the aural speculum, showed, under conditions of the greatest hearing impairment, in many of

them, a localized congestion of the tympanic mucous membrane, especially of the niche of the oval window around the stapes. This peculiar blush was found most commonly, periodically, in connection with disturbances of the menstrual function, or with other evidences of pelvic disorder, and, with the assistance of the gynecologist, it was found, in the great majority of cases, that there was either malposition of the uterus, erosion of its neck, or atresia of its cervical canal, and that the remedying of these defects had a very material and beneficial influence upon the localized circulatory disturbance, and accompanying tissue change, in so important a portion of the middle ear as is the inner end of the sound-transmitting chain of bones.

Another example is shown in the cases of chronic non-suppurative middle-ear disease in which the deleterious changes in the lining membrane of the tympanic cavity are furthered by general nervous overstrain, overtire, and the coincident train of disturbances of nutrition. In these cases the local treatment of the ear is futile, or of but little and temporary benefit, without careful attention is given to general hygiene and to a consideration of the condition of environment of the patient, climatic or otherwise. The dependence upon local treatment alone in such cases is sometimes mischievous in its results, and at least fails of the benefit which might accrue from a broader view of the situation, and emphasizes the importance of a consultation between the aurist and the physician, who as the family adviser has cognizance of conditions which may have an important bearing upon the etiology and progress of the case in question.

The first tendency in specialism is to lay stress upon

the special character of the investigation to be followed and to emphasize its individuality, and with the broadening of the study, its relationship to and dependence upon general scientific research becomes more and more evident. Specialized specialism ceases to exist in proportion as it separates itself, and grows and broadens only as it keeps up its relationship with the main body; and here the military simile may be employed for the specialist, who, as a skirmisher exploring unknown country, cuts himself off from the main body which is his support, and to which he owes his allegiance, and who, seeking to exist to himself alone, fails of that usefulness in the line of duty which is the invariable price of any existence whatever.

One of the most striking examples of elucidative work in otology is that which has had to do with the definition and explanation of the curious complex of symptoms of which vertigo is the most marked and incapacitating manifestation.

With the recognition of the ear as a peripheral organ of equilibration, and with increased knowledge of its reflex relationship to the sympathetic nervous system, the better definition of its blood-supply, and the differentiation of its vasomotor tracts, there is an explanation of much that has been vague and mystifying in those cases of vertigo of sudden onset, formerly referred either to abnormalities in the circulation in the brain or to disturbances of the digestive apparatus, as their amenable cause; and the advances made in the study of the physiology of the sound-transmitting apparatus, and in the application of surgical rules to the treatment of diseases of the middle ear, has brought to our knowledge the possible advantage of establishing

still another differentiation, that of *aural* as distinguished from *auditory* vertigo.

An effusion or hemorrhage occurring in the labyrinth may affect the hearing or the balancing power, or both, of the individual, to a greater or less degree, according to its location and extent, and that the symptoms, so far as equilibration is concerned, may gradually disappear, to be reawakened at a later period by general conditions which induce a suspense of vasomotor inhibition, and thereby a secondary irritation of the terminal nerve apparatus. It is further established that a fixation of the sound-transmitting apparatus of the middle ear, by doing away with or decreasing the function of one of the outlets from the labyrinth for pressure exerted by dilatation of the intralabyrinthine vessels, favors disturbance of the nervous end apparatus by a lesser degree of circulatory pressure than would be possible were the elasticity of the membranes of the round and oval windows and the mobility of the ossicular chain unimpaired.

Aural records show an increasing observation of cases of suppurative disease of the middle ear in which pressure upon the stapes, as the result of a new growth, or of epidermal exfoliation, causes a series of symptoms very closely resembling those of the so-called Ménière's complex, and in which vertigo plays a prominent and disturbing part. These cases are almost invariably relieved by the removal of the morbid growths or accumulations, and the consequent release of the labyrinth from extrinsic mechanical pressure, and constitute the class of what may, therefore, be called the mechanical or aural vertigoes. For purposes of distinction, the first series of cases just cited may be termed auditory



or labyrinthine vertigo, and the second class may be considered as lying between these two extremes. Beyond this grosser differentiation it is possible to go into minute definitions as to immediate or reflex cause and effect, and to follow the subject into the domain of the neurologist, before it shall in any degree have received the attention in investigation which its importance demands; while the question of intralabyrinthine lesions as an accompaniment of diseases of the kidneys, of the digestive apparatus, of the pelvic organs in women, and of the constitutional diseases, of which syphilis stands at the head of the list in the number of cases of labyrinth implication, and of diseases of the internal ear in children, present problems toward the solution of which the general practitioner and the otologist may well take counsel together.

There is one other subject which should command the attention both of the aurist and the general practitioner, and that is what may be called the "fatigue of deafness," a common and often unestimated factor in the causation and persistence of neurasthenia, and one imposing upon sometimes feeble shoulders a burden which it becomes us to lighten if we cannot lift.

It may be taken as an accepted fact, among other evidences of the bounty of nature, that those of us who have normal ears start in life with double the amount of hearing absolutely necessary for the ordinary purposes of social communion, and it is, therefore, possible to lose one-half of one's hearing power before becoming conscious of the loss. Under these conditions, where the daily ordinary use of the hearing is regarded as the standard of perfection, it is easily understandable that a chronic progressive disease

impairing the hearing may become fairly established before attention is turned to the necessity of interference, with a view to prevention and repair; and it is, therefore, not unusual to find in the majority of the chronic progressive diseases, of which the slow impairment of hearing is the important symptom, that they have by the time they come into the hands of the aurist long passed the possibility of prevention, and have established a condition which can be in only a moderate degree repaired. The apparent hopelessness of many of these cases, the impossibility of effecting by the treatment more than a slight improvement, should be no deterrent to the honest and strenuous effort to ameliorate the condition of cases of this class; and it is in many of them that the general practitioner, the family physician, and the specialist can best work hand in hand. The deleteriously causative and influencing factors in the general condition in these cases are so many, and the progress toward improvement so slow, that the local treatment may often be advisedly limited to that which the patient can himself effect under the observation of his physician, with occasional examination and suggestion from the specialist; and there is probably no class of cases, although coming under the care of the aurist, which is so likely to become the subject of what may be termed overtreatment, either surgical or medical, as the chronic non-suppurative diseases of the middle ear. It is especially in connection with these cases of slowly progressive impairment of hearing that the fatigue of deafness manifests itself. Few intelligent observers outside of the very deaf themselves, or of those who have to deal much with persons so afflicted, can appreciate the profound exhaustion

resulting from the effort to compensate for a deficiency in this particular line of communication with the outer world in the person whose perception of that mode of motion to which we give the name of sound was once made without appreciable effort, and who has, under conditions of impaired hearing, first of all to make an effort to hear, and in default of hearing, an effort to appreciate vocal utterances by watching the motion of the lips of the speaker, and finally, in default, either through lack of perceptive power or through ability only to catch consonant sounds which are formed in front of the mouth, to solve the puzzle of the spoken sentence by filling in the missing consonant sounds, those imperfectly heard, or inadequately seen, from the appreciated context of the sentence ; so that where once understanding came without effort, three distinct and appreciable brain efforts are required : the first, to hear ; the second, to see ; and the third, to understand. In our estimate of the burdens of physical life, the consideration of which belongs especially to the ministry of the medical profession, we should endeavor to estimate more justly as scientific observers, more kindly, perhaps, as fellow-creatures, the nervous strain, the restrictive limit to useful expenditure of energy, and the demand for compensatory consideration for the pitifully deaf.

## CHAPTER I.

### ANATOMY AND PHYSIOLOGY OF THE EAR.

IN order to study the anatomy and physiology of the ear in a satisfactory manner, the organ of hearing is divided into (I.) the sound-conducting and (II.) the sound-perceiving apparatus.

I. The sound-conducting apparatus includes

*a.* The external ear, consisting of

1. The auricle (or pinna) and
2. The external meatus (or external auditory canal).

*b.* The middle ear (or tympanum) (or tympanic cavity), with

1. The membrana tympani and
2. The ossicles.
3. The Eustachian tube and
4. The mastoid process.

II. The sound-perceiving apparatus (or internal ear) comprises

1. The vestibule,
2. The semicircular canals, and
3. The cochlea.

The latter receives the peripheral expansions of the auditory nerve, the excitation of which produces in the brain-centre sensations which we call sound.

#### (*a*) **THE EXTERNAL EAR.**

The external ear consists of

1. The auricle (or pinna) and
2. The external meatus (or external auditory canal).

## 1. The Auricle.

The auricle, or pinna, pyriform in shape, is attached to the side of the head by means of ligaments and muscles. It usually forms an acute angle with the lateral portion of the head, although the angle varies in different individuals. The auricle is composed of yellow or reticulated cartilage, except the lower portion,

FIG. 1.



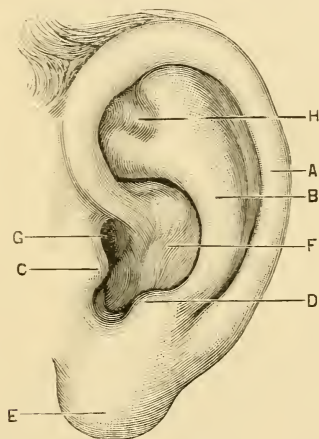

Auricle. (POLITZER.)

A. Helix. B. Antihelix. C. Tragus. D. Antitragus. E. Lobule.  
F. Concha. G. Orifice of the external meatus.

called the lobule, which is formed mostly of connective tissue, in the meshes of which are globules of fat. The lobule contains but few bloodvessels and nerves. The cartilage of the auricle, about  $\frac{1}{10}$  inch in thickness, is covered by the perichondrium, and outside of the perichondrium is the integument. The latter is more firmly attached to the anterior than to the posterior

surface of the cartilage. The anterior or concave portion of the auricle presents a number of ridges and depressions.

The helix (see Fig. 1, A) begins just above the external meatus at a point in the concha called the *crista helcis*, and extends upward, backward, and downward, and terminates just above the upper portion of the lobule.

The antihelix (B) is another elevation running in a parallel direction with the posterior portion of the helix. It starts by means of two *crura* above the *crista helcis*, and, passing backward and downward, terminates in the antitragus, D. Partly closing the external opening of the ear, and opposite the antitragus, is the tragus, C. Between the tragus and the antitragus is a depression called the *incisura intertragica*. The fossa of the antihelix, or fossa *scaphoidea* (H), lies between the two *crura* of the antihelix. There are a few sebaceous glands in the lobule, but they are much more numerous and of larger size in the concha.

There are two sets of muscles connected with the auricle. The first set consists of the

1. *Attollens aurem*, which takes its origin from the epicranial aponeurosis, and is inserted into the upper convex surface of the auricle. Its action is to support and pull the auricle upward.

2. *Attrahens aurem*, which also arises from the epicranial aponeurosis, is attached to the *crista helcis*. It draws the auricle forward and upward.

3. *Retrahens aurem*, which has its origin from the mastoid process, is inserted into the posterior convex surface of the concha. This muscle pulls the auricle backward, but the action of all these three muscles





5. Transversus auriculæ. } On the convex surface.  
 6. Obliquus auris. }

These muscles are rudimentary in man, and have very little action.

There are also various ligaments, some holding the auricle to the side of the head and others connecting the different portions of the cartilage together.

## 2. The External Meatus, or the External Auditory Canal.

The external meatus, about one and a quarter inch in length, is a continuation inward of the auricle, and

FIG. 3.



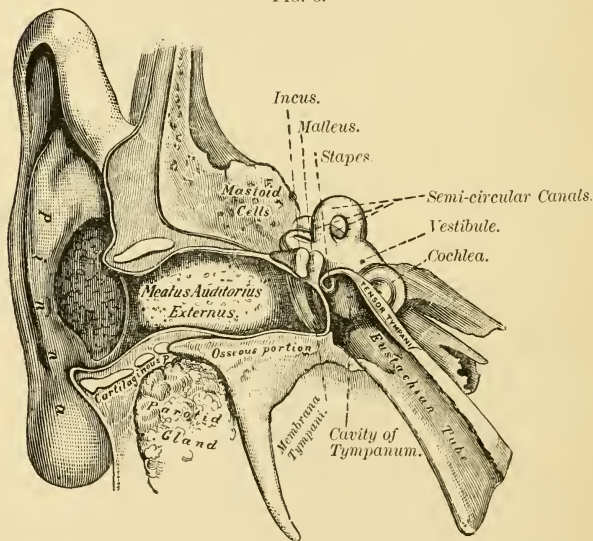

A front view of the organ of hearing. (Right side.) (GRAY.)

consists of a cartilaginous and a bony portion. The cartilaginous portion is not cartilaginous throughout its whole extent, the cartilage being wanting in the upper

and posterior portions of the canal, where a membranous layer attached to the lining membrane of the canal takes its place (Fig. 3). The fissures of Santorini, generally two in number, are situated in the lower and anterior wall of the cartilaginous meatus. These fissures, transverse to the long axis of the canal, are openings in the cartilage which are filled in with fibrous tissue, and are of importance to the aural surgeon, because in examinations of the ear they allow a certain straightening of the meatus, and, further, an inflammation of the external auditory canal may extend to the parotid gland through these fissures, and, *vice versa*, in case of parotiditis leading to the formation of an abscess, the pus may force its way through these openings into the external meatus and give rise to an otorrhœa, the source of which can only be accurately determined by means of the head-mirror and speculum.

### The Osseous Meatus.

The osseous meatus, forming about two-thirds of the entire external auditory canal, consists of a bony ring in the infant (the annulus tympanicus) (Fig. 4, C), which develops later in adult life into a bony canal about three-quarters of an inch in length. In the infant the tympanic ring is attached to the squamous portion of the temporal bone by its two extremities, between which is a space which, later, becomes the Rivinian segment, and connected with this ring is a membranous canal. Occasionally, in the fully developed temporal bone fissures are observed in the upper and posterior walls of the bony meatus. As prolongations of connective tissue extend into these fissures, it is easy to understand how inflammatory material may pass through

these openings and cause caries of the walls of the canal. The cartilaginous canal contains soft hairs and sebaceous and ceruminous glands. A few of the latter are found in the bony portion, especially in its upper wall. The lining membrane of the external meatus is simply a continuation inward of the integument of the auricle, and is not a mucous membrane, as was formerly supposed. The dermal layer in the bony portion is very

FIG. 4.



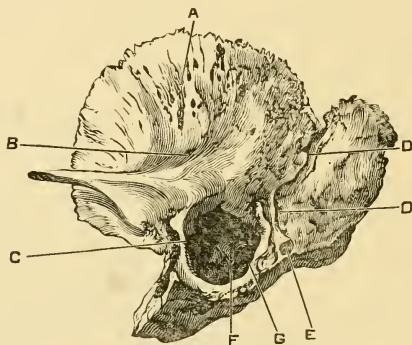

Temporal bone in the new-born infant. (POLITZER.)

A. Superior part of the squamous bone. B. Its inferior part below the line of the zygomatic process. C. Annulus tympanicus. D, D. The fissure between the squamous portion and mastoid process, reaching to the stylo-mastoid foramen. E. Stylomastoid foramen. F. Foramen ovale. G. Foramen rotundum. (Left ear.)

thin and closely attached to the periosteum, a fact which accounts for the excruciating pain sometimes observed in acute inflammation of the lining of the external meatus.

The blood-supply for the auricle and external meatus comes from the temporal and internal maxillary arteries.

The anterior or concave surface of the auricle and the outer portion of the external meatus derive their supply from several branches of the superficial temporal artery. The posterior surface is supplied by a branch of the posterior auricular artery (a branch of the external carotid). The inner portion of the external meatus is supplied by the deep auricular artery (a branch of the internal maxillary artery). The smaller branches of these arteries reach the deeper portions of the external meatus by passing through

1. The fissures of Santorini.
2. Through the fibrous connective tissue which joins the cartilaginous canal to the bony canal, and
3. Through the intermediate membranous layer which covers the margins of the cartilaginous groove.

They form a network of capillary vessels on the perichondrium and about the hair-sacs and sebaceous glands. These vessels are quite numerous about the upper border of the membrana tympani and extend along the posterior portion of the handle of the malleus to its inferior extremity.

The veins supplying the two surfaces of the auricle join the external jugular and mastoid veins, although in some cases there are veins that empty into the internal maxillary and temporal veins. Very little is known about the lymphatics of the ear.

The nerves distributed to the auricle and external meatus are derived

1. From the deep posterior auricular nerve (a branch of the facial), which supplies the posterior surface of the auricle.
2. From the cervical plexus through the auricularis magnus.

3. From the auriculo-temporal (a branch of the trigeminus), which supplies the skin of the auricle and external meatus.

4. From Arnold's nerve (a branch of the pneumogastric), which supplies the lining membrane of the external meatus.

In children, one of the difficulties in the way of a successful examination of the external meatus is the small size of the cartilaginous portion. The size and shape of the external meatus in the adult are subject to great variations. In some persons the cartilaginous canal is very wide, while in others it is extremely narrow. The diameter of the canal, which just inside of the external orifice is about  $\frac{2}{10}$  to  $\frac{3}{10}$  inch at first, becomes wider in its passage inward, and then narrows again at the point of junction with the bony canal. From this point toward the membrana tympani the bony canal becomes wider. The narrowest part of the bony canal is called the *isthmus*. It is here that foreign bodies are apt to become wedged, while if they pass beyond this constriction it is sometimes impossible to remove them without displacing the auricle forward, an operation to be described later. The distance from the anterior margin of the membrana tympani to the isthmus is about  $\frac{6}{20}$  to  $\frac{7}{20}$  inch, while the distance from the posterior margin of the drumhead along the posterior wall of the isthmus is but  $\frac{1}{20}$  to  $\frac{2}{20}$  inch. This fact should be carefully borne in mind in the case of impaction of a foreign body, which becomes lodged at this point, for serious injury may be done to the drumhead by means of instruments passed along the posterior wall. The cartilaginous canal, in passing inward, turns backward and upward, while the bony canal extends forward and



downward. In examining the ear, after introducing the speculum, the auricle should be pulled upward and backward, in order to straighten the external meatus and thus afford a better view of the drumhead.

### (b) THE MIDDLE EAR, OR TYMPANUM.

The middle ear, as previously mentioned, consists of

1. The tympanum, or tympanic cavity, with
2. The ossicles,
3. The Eustachian tube, and
4. The mastoid process.

#### 1. The Tympanum, or Tympanic Cavity.

The tympanum, or tympanic cavity, is very irregular in shape. Its greatest diameters are those extending antero-posteriorly and supero-inferiorly. The membrana tympani, or drumhead, forms the greater part of the outer wall of the tympanum, and lies at the inner extremity of the bony auditory canal, being placed almost in a horizontal position in the infant at birth, and gradually becoming more perpendicular in the adult. The membrana tympani receives the sound-waves from the external air and carries them by means of the ossicular chain to the labyrinth. The drumhead in the adult is placed obliquely with the long axis of the bony canal, so that the inferior and the anterior walls of the auditory canal are longer than the superior and posterior walls, an important point to be remembered in the extraction of foreign bodies and in other instrumental manipulations. The membrana tympani at its margin is attached to the groove in the bony canal, called the *sulcus tympanicus*, which belongs to

the tympanic ring. At the Rivinian segment, previously mentioned, the drumhead is attached partly to the margo tympanicus and partly to the lining membrane of the bony auditory canal. The normal drumhead is of a pearl or grayish color, somewhat oval in shape and drawn inward, the greatest point of concavity being at the *umbo*, at which point the inferior extremity of the malleus is attached by being enclosed in the layers of the drumhead. (See Fig. A, Plate II.) There is a partial convexity or bulging out of the membrana in its anterior and inferior segments, so that the drumhead, while concave as a whole, is convex from the centre to the periphery. The membrana, which resembles gold-beater's-skin in appearance, consists of three layers :

1. An external or dermal.
2. A middle or fibrous (*lamina propria*) and
3. An inner or mucous layer.

The long handle of the malleus lies between these layers and extends upward to the *short process*. The latter process is recognized as a short, teat-like projection, and is a most important landmark in examinations of the drumhead. Situated just in front of and behind this process are two folds, which are very important, for it will be demonstrated in another chapter that when the drumhead is drawn inward these folds stand out very prominently. There are two striæ, first described by Prussak (Fig. 5, S, S'), which lie just inside of the two folds, and which can often be made out in life as two tendinous bands. These striæ, together with the grooveless fissure, bound a triangular-shaped portion of the membrane called the *membrana flaccida*, or *Shrapnell's membrane* (Fig. 5, MS). This



membrane consists of very delicate and loosely arranged fibres of connective tissue, crossing each other irregularly, and covered by a thin dermic layer on the outer, and mucous layer on the inner surface, and is very much thinner than the other portions of the membrana tympani. The inner lining is a continuation of the mucous membrane of the tympanum. The outer or dermal

FIG. 5.



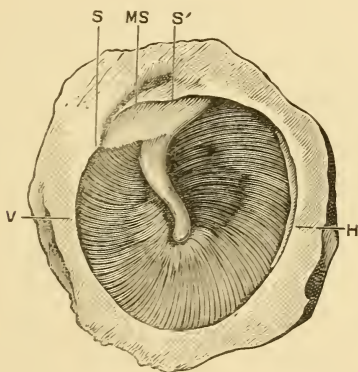

Outer surface of the left tympanic membrane of an adult. (POLITZER.)

V. Segment of the tympanic membrane lying in front of the handle of the malleus. H. Posterior segment of the tympanic membrane. S, S'. Prussak's striæ, passing from the short process of the malleus to the spina tym. post. et minor. MS. Shrapnell's membrane.

layer is a continuation inward of the skin covering the external meatus, and contains several strata of pavement epithelium. The middle layer, or lamina propria, consists of two sets of fibrous tissue. The outer fibres are attached to the tip of the malleus and radiate toward the circumference, while the inner fibres are circular in their arrangement. As previously stated, a network of

vessels descends behind the long handle of the malleus, and at the centre of the drumhead there is a communication between these arteries and veins with a vascular zone which is situated at the periphery of the membrana, and through this latter zone with the vessels of the middle ear.

The superior wall or roof of the tympanum consists of a thin plate of bone, upon which the middle lobe of the brain rests. In the infant there is a suture (petroso-squamosal suture) in the tympanic roof (see Fig. 4), through which connective tissue processes with blood-vessels pass from the dura into the middle ear, a fact which explains why an acute inflammation of the middle ear in an infant is apt to occasion more or less meningeal irritation. In the adult this suture is generally closed, but in some temporal bones the delicate superior wall is defective, there being several openings, an anomaly which is designated by Hyrtl as spontaneous dehiscence of the tegmen tympani, and is in all probability due to an arrest of development. The inferior wall is much narrower than the superior, and close to it is the *fossa jugularis*. The proximity of this fossa to the middle ear is to be remembered, because phlebitis and thrombosis of the jugular vein are complications liable to follow an inflammation of the tympanic cavity.

The inner wall separates the middle ear from the labyrinth or inner ear, and presents several points of interest in

1. The promontory which corresponds to the first turn of the cochlea ;
2. The fenestra ovalis, which contains the foot-plate of the stapes, and which lies a little above and behind the promontory ; below the fenestra ovalis is

3. The fenestra rotunda, closed by a membrane. Behind these foramina are seen (Fig. 6)

4. The pyramid, a cone-shaped projection containing the stapedius muscle, and

5. The aqueductus Fallopii, enclosing the portio dura, or facial nerve, a slight ridge of bone lying along the upper and posterior part of the inner wall. The facial nerve emerges at the stylomastoid foramen.

FIG. 6.



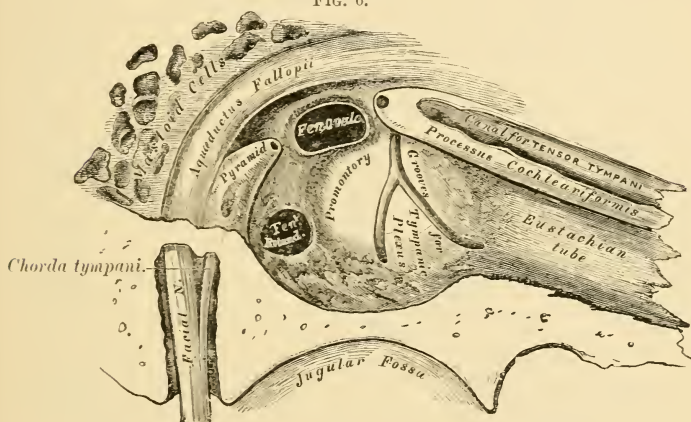

View of inner wall of tympanum. (Enlarged.) (GRAY.)

The upper portion of the tympanic cavity, which contains portions of the malleus and incus, is called the *attic*. The attic opens into the mastoid antrum posteriorly, while the *antrum* is the passage of communication between the mastoid cells and the middle ear. The short process of the incus lies in the inferior angle of the antrum.

In the anterior wall of the middle ear the bony Eustachian canal is situated. The carotid artery is also in close proximity to the anterior wall, so that in

cases of caries or necrosis, fatal hemorrhage may occur. The *tensor tympani muscle* lies in a bony canal just above and parallel with the Eustachian tube, and, passing around the *processus cochleariformis*, is attached to the upper and posterior part of the handle of the malleus.

## 2. The Ossicles.

The ossicles consist of the malleus, incus, and stapes. The malleus has

1. A head which articulates with the incus.
2. A short process (*processus brevis*), and



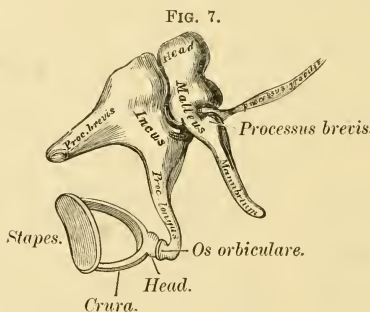

The small bones of the ear, seen from the outside. (Enlarged.) (GRAY.)

3. A long process or handle, or manubrium, and (Fig. 7)

4. A *processus gracilis*.

The incus, besides

1. The body, which resembles the crown of a molar tooth, has

2. A long process (*processus longus*), which articulates with the head of the stapes, as well as
3. A short process (*processus brevis*).

The latter is attached by a fan-shaped ligament to the lower angle of the mastoid antrum.

As its name implies, the stapes is shaped like a stirrup. Besides the head, already mentioned, which articulates with the incus, there are two

1. Crura, and
2. A foot-plate, the latter being attached to the foramen ovale by means of the annular ligament.

The *chorda tympani nerve* (see Fig. 67) enters the tympanum through a small canal at the posterior border of the membrana tympani, and, passing between the long process of the incus and the handle of the malleus, emerges at a small opening (canal of Huguier) close to the anterior border of the drumhead and at the inner extremity of the Glasserian fissure. It then passes down between the two pterygoid muscles, and meeting the lingual nerve accompanies it to the submaxillary gland.

The articular portions of the ossicles are connected together by capsular ligaments. In addition to these there are numerous ligaments between the ossicles and the tympanic cavity. The external ligament of the malleus should be mentioned, as it forms the upper boundary of *Prussak's space*. The other boundaries of this cavity, as shown in Fig. 8, are, internally, the neck of the malleus; below, the superior surface of the short process of the malleus, and, externally, the membrana flaccida, or Shrapnell's membrane. The conjoined bones, viz., the malleus and incus, serve to divide the attic into two compartments. The *outer compartment*, or *external attic*, is situated between the articulating bones and the outer bony wall, being bounded above by the superior ligament of the malleus and the fold of the incus. This *external attic* is further subdivided into a *superior* and an *inferior cavity* (see Fig. 8), the latter being known as

Prussak's space, and being bounded superiorly by the external ligament of the malleus and the system of cavities described by Politzer; internally, by the neck of the malleus; inferiorly, by the short process of the malleus, and externally, by the membrana flaccida. Prussak's space communicates with the upper part of the attic, and also with the posterior portion of the tympanic cavity by a small opening.



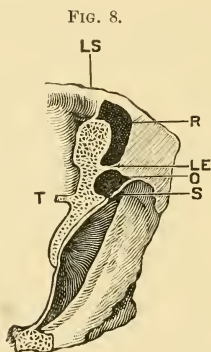

Prussak's space, section through the tympanic membrane, malleus, upper and outer tympanic wall of a decalcified preparation. (POLITZER.)

LS. Superior ligament of the malleus. LE. External ligament of the malleus. S. Shrapnell's membrane, or the membrana flaccida. O. Prussak's space. R. System of cavities between the body of the malleus and the incus and the external tympanic wall. T. Tendon of the tensor tympani muscle.

A good understanding of the subdivisions of the attic is most important to the aurist, for it is here that the inflammation of the middle ear is occasionally most marked, leading frequently to caries of the walls and of the ossicles.

The origin of the tensor tympani muscle is

1. From the cartilaginous portion of the Eustachian tube.



2. From the osseous wall of the pyramid close to the carotid canal, and

3. From the bony canal through which it passes.

The tendon curves around a bony process, the *processus cochleariformis* (see Fig. 6), and is inserted into the upper and posterior portion of the long process of the malleus. The stapedius muscle arises from the bony pyramid through which it passes, and the tendon is inserted into the neck of the stapes.

Experiments made by Politzer upon dogs proved

1. That the tensor tympani is supplied by the motor portion of the fifth nerve, and

2. That the central fibres of the stapedius muscle are under the control of the facial nerve.

The lining membrane of the middle ear is quite thin, and its epithelium is of the ciliated pavement variety in the upper part of its cavity, while in the lower portion it is ciliated cylindrical. The connective tissue which contains the bloodvessels and nerves serves as a periosteum, and the mucous membrane of the tympanum is a continuation inward of the mucous membrane of the pharynx and Eustachian tube. There are various folds of mucous membrane between the walls and the ossicles. In the new-born infant the lining membrane of the tympanum contains a great many bloodvessels and has a swollen appearance. During foetal life the tympanum is filled with a gelatinous mass, which degenerates rapidly after birth into a thick fluid, owing to the entrance of air into the middle ear. This fluid becomes absorbed.

The arteries supplying the tympanum are

1. The tympanic, from the internal maxillary.
2. Several branches from the middle meningeal.

3. A few branches from the internal carotid.
4. The ascending pharyngeal (a branch of the external carotid), and
5. The stylomastoid artery.

The veins supplying the tympanum communicate with those of the external meatus as well as with the plexus in the carotid canal and the plexus of the lower jaw, and further join the veins of the dura mater by passing through the petrososquamosal suture. Anatomical investigations undertaken by Politzer prove that "vascular connections are kept up between the middle ear and the labyrinth through the osseous wall separating them." This point is of importance, because it is easy to understand how involvement of the labyrinth may occur simultaneously with acute inflammation of the middle ear.

The nervous supply is derived from

1. The sympathetic.
2. Sensory fibres of the trifacial, and
3. The glosso-pharyngeal.

Jacobson's nerve, the tympanic branch of the glosso-pharyngeal, enters the tympanic cavity through a small canal in the inferior wall of the jugular fossa, and joins, at the promontory, the small superficial petrosal nerve.

The tympanic plexus lying on the inner wall of the middle ear is composed of

1. Branches of Jacobson's nerve.
2. The small superficial petrosal nerve, and
3. Branches from the carotid plexus.

This plexus distributes branches to the fenestra ovalis, the fenestra rotunda, and the lining membrane of the middle ear and Eustachian tube.



## 3. The Eustachian Tube.

This tube is named after Eustachius, who described it more minutely than other writers, although Vesalius

FIG. 9.



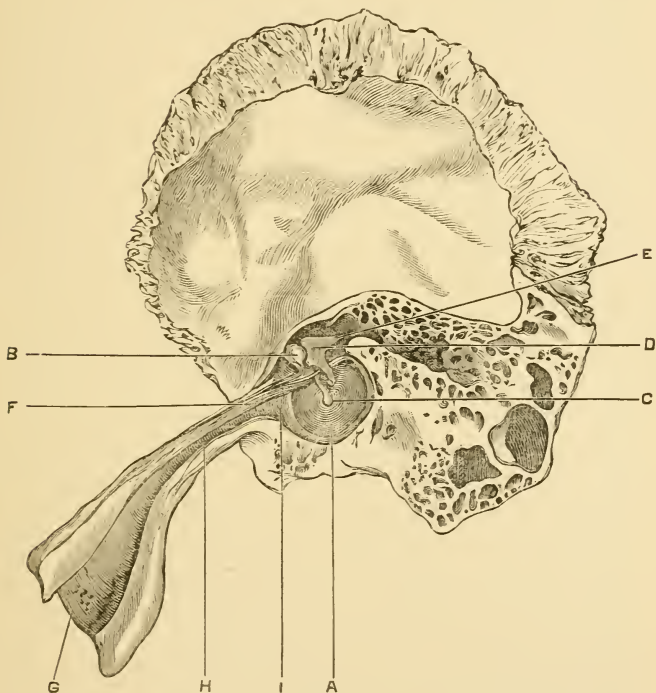

Eustachian tube and tympanic cavity. (POLITZER.)

A. Membrana tympani. B. Head of the malleus. C. Lower end of the handle of the malleus. D. Body of the incus. E. Short process of the incus. F. Tensor tympani muscle. G. Pharyngeal opening of the tube. H. Isthmus of the tube. I. Tympanic opening of the tube. (Right ear.)

had previously discovered it. It is the passage connecting the middle ear with the pharynx, and through

it the external air enters the tympanum. It is about one and one-half inches in length. The position of the tube is oblique, extending from the tympanum forward, downward, and inward, while its axis forms an angle of  $135^{\circ}$  with the horizontal axis of the meatus. It is wider at either extremity than at the junction of the cartilaginous and osseous portions, and is composed of a bony and a cartilaginous canal (Fig. 9).

The *osseous canal*, a continuation inward of the anterior portion of the tympanic cavity, is bounded externally by the tympanic bone, superiorly by the canal of the tensor tympani, inferiorly and to the inner side by the canal for the carotid artery. The average diameter of the tube is about  $\frac{1}{12}$  inch, although the greatest diameters vary from  $\frac{2}{12}$  to  $\frac{3}{12}$  inch, while its smallest normal calibre is large enough ordinarily to admit a small probe.

The *cartilaginous canal*, about two-thirds the whole length of the tube, is attached at its upper end by connective tissue to the irregular margin of the bony canal, and has a funnel-shaped opening into the nasopharynx. The canal is not composed throughout of cartilage, being partly cartilaginous and partly membranous. The posterior and upper walls are cartilaginous. The membranous portion forms the lesser half of the circumference of the tube, while the cartilaginous portion forms the boundary of one side and the superior wall. The calibre of the tube is slightly sigmoid and cleft-like in shape. The cartilaginous portion is stiff enough to prevent complete closure of the lumen of the canal, although the opposite surfaces of the lining membrane touch one another except at a point very near the union of the cartilaginous and bony portions and at the pharyngeal orifice. The cartilage is composed superficially of a

hyaline, but in the deeper part of a fibrous, fundamental substance. Zuekerkandl and Urbantschitsch describe numerous irregular fissure-clefts in the cartilage, and occasionally a division of the cartilage into several separate portions. The opening of the tube in the nasopharynx lies on the external wall of the latter, just behind the posterior extremity of the inferior turbinated bone, being rounded in the child, but oval-shaped in the adult. The Eustachian tube in children is much wider and shorter, its direction is more horizontal, and it contains less cartilage than in the adult; the opening also into the tympanum is larger, while the pharyngeal orifice is much smaller, and it is easier to inflate the middle ear in children than in adults, while the secretion passes more readily from the middle ear to the pharynx. The mucous membrane lining the Eustachian tube is of a light yellow color, and projects somewhat at the pharyngeal opening, but is firmly adherent to the deeper tissues. It is of the ciliated cylindrical variety, the cilia moving in a direction from the tympanum toward the pharynx, thus aiding the flow of mucus or of fluid from the middle ear or tube toward the pharynx. The mucous membrane in the cartilaginous portion is more fully developed than in the bony portion, and contains many acinose glands. In the bony portion there are but few of these glands, and the membrane is very thin, smooth, and closely adherent.

The tensor palati and levator palati are the muscles that open the tube during the act of swallowing, and thus favor the passage of air toward the tympanic cavity. The tensor palati has its origin from (1) the under surface of the sphenoid, from (2) the extremity of the cartilaginous hook, and also from (3) the mem-

branous wall of the cartilaginous portion of the tube. Passing downward around the hamulus pterygoideus, it spreads out in the fibrous prolongation of the hard palate. The tendon being quite firmly attached to the hamulus pterygoideus, it acts more fully on the Eustachian tube than on the soft palate when the muscle contracts. Its action on the tube is to separate the outer or membranous wall, together with the cartilaginous hook, from the inner wall.

The levator palati arises from the surface of the petrous bone adjoining the carotid canal. In its course parallel to the Eustachian tube it is joined by some connective tissue fibres to the membranous portion which forms the base of the tube, and also to the cartilaginous plate, and is inserted below the pharyngeal opening of the tube into the soft palate. The action of this muscle seems to increase the transverse diameter of the cartilaginous canal by pulling the lower wall of the tube upward and backward.

The arterial supply is derived from (1) the pharyngeal, a branch of the external carotid artery; (2) the middle meningeal, from the internal maxillary artery, and (3) some small branches from the internal carotid artery. The veins are numerous, and form a plexus which communicates with the cavernous sinus and with the plexus near the temporomaxillary articulation, and empty into the facial or internal jugular veins.

The tensor palati muscle derives its nervous supply from the otic ganglion and from the internal pterygoid nerve, which is a branch of the inferior maxillary nerve. The levator palati is supplied by a branch of the pneumogastric and by the facial through the vidian and petrosal nerves.



# PLATE I.



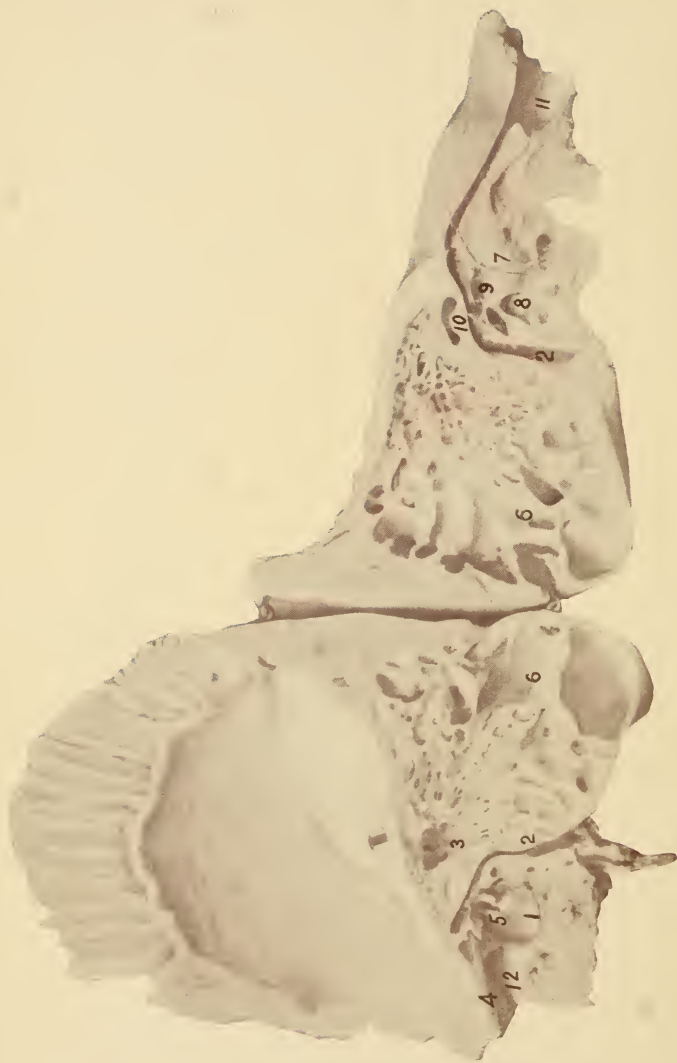

Section Showing Middle Ear and Mastoid Cells, Pneumatic Variety.

1. Membrana tympani. 2. Aqueductus Fallopii. 3. Mastoid antrum. 4. Tensor tympani muscle. 5. Malleus and incus.
6. Mastoid cells. 7. Promontory. 8. Foramen rotundum. 9. Foot-plate of stapes in foramen ovale.
10. Semicircular canal. 11. Canal of carotid artery. 12. Bony wall of Eustachian tube.

#### 4. The Mastoid Process.

The mastoid process under normal conditions communicates with the posterior part of the middle ear by means of the antrum. In the light of anatomical investigations we know that no two mastoid processes are exactly alike. According to Zuckerkandl, who made an examination of one hundred mastoid processes in the fresh state and of one hundred and fifty macerated ones, there were absolutely no air-cavities in 20 per cent. of the specimens. Of the entire number, 38.6 per cent. were perfectly pneumatic mastoid processes without diploëtic spaces. He also found that in some persons only the upper half of the process was pneumatic, while the lower half was diploëtic. It will thus be seen that there are three different kinds of mastoid processes: (*a*) the pneumatic, (*b*) the diploëtic, and (*c*) a mixed variety or a combination of the two. In the pneumatic variety (see Plate I.) very frequently numerous cellular spaces are found extending into the temporal bone in different directions—viz., around the lateral sinus, down to the apex, and backward to the occipital suture—a point to be remembered in operations on the mastoid, for it is most important in such cases to thoroughly remove all diseased tissue found in these cells. In an infant at birth there is usually found but one cell, the *antrum*, and the mastoid process is but a small tuberosity and undeveloped. From birth the mastoid process gradually develops by extending downward, until at five years of age it is very similar to that of an adult, as regards the position of the antrum and arrangement of the cells, except that it is smaller and the bony substance is not as firm and dense. In a pneumatic mastoid process, beside the



*antrum* already mentioned, there are usually a number of cells that communicate with one another as well as with the antrum. These contain air, and are lined with a continuation of the mucous membrane of the tympanic cavity, and the epithelium is of the non-ciliated variety. Those cells that are not pneumatic usually contain a fatty substance. The upper wall of the antrum is but a thin lamina of bone, which separates it from the dura mater. The lateral sinus is in close proximity to the mastoid cells, and rests against the inner wall of the process. The facial nerve may become involved in inflammation of the mastoid cells, or may be injured during operations, as its course is downward through the cells after passing along the upper portion of the tympanic cavity. A point which serves as an anatomical landmark in operations on the mastoid is the *spina supra meatum*. This is a prominence situated just a little above and behind the external meatus at the junction of the mastoid process with the posterior wall of the external auditory canal. Occasionally there are found cells in the occipital bone that communicate with the mastoid cells. Pus frequently makes its way down to the lowest extremity or tip of the process, and, as the inner wall is very thin, the bone is occasionally perforated, and an abscess may form underneath the muscles and deep fascia in the neck. The lateral sinus occasionally runs out of its usual course, so that great care should always be exercised in operations on the mastoid.

As we have seen that the internal structure of the mastoid process is subject to great variations in different individuals, so the outer surface of the process may have a very thick or a thin wall, or may be rounded or



flattened. It is very generally believed that in a normal mastoid process, in which the external wall is thick, the bone will be found thin at the mastoid tip and digastric fossa; and, further, that when the mastoid protuberance is small and with a well-defined digastric fossa the lateral sinus is apt to encroach upon the mastoid antrum. As the two mastoid processes in an individual are usually symmetrical, valuable information can often be obtained by comparing the normal with the one that is inflamed.

### THE INTERNAL EAR.

The inner ear, or sound-perceiving apparatus, consists of the bony and membranous labyrinth, together with the central origin and trunk of the auditory nerve.

#### The Labyrinth.

There is a bony labyrinth contained within the petrous portion of the temporal bone, and a membranous labyrinth within the bony one. The *bony labyrinth* is divided into (1) the vestibule, (2) the semicircular canal, and (3) the cochlea.

1. **The Vestibule** lies on the inner side of the tympanum in front of the semicircular canals and behind the cochlea, and is the central cavity by which the different parts of the bony labyrinth are in communication with one another. It is somewhat oval or elliptical in shape. On its outer wall is situated the *fenestra ovalis*, which is closed by the foot-plate of the stapes (Plate I.), and the latter is held in position by the annular ligament. There is a small depression, called the *fovea hemispherica*, at the anterior part of the inner wall,

which contains several minute perforations (maculæ cribosæ) for the passage of the filaments of the vestibular nerve. The *crista vestibuli* is a ridge lying behind this depression. At the posterior part of the inner wall is found the opening of the *aqueductus vestibuli* (Fig. 10), through which a small vein passes, and it is claimed by

FIG. 10.



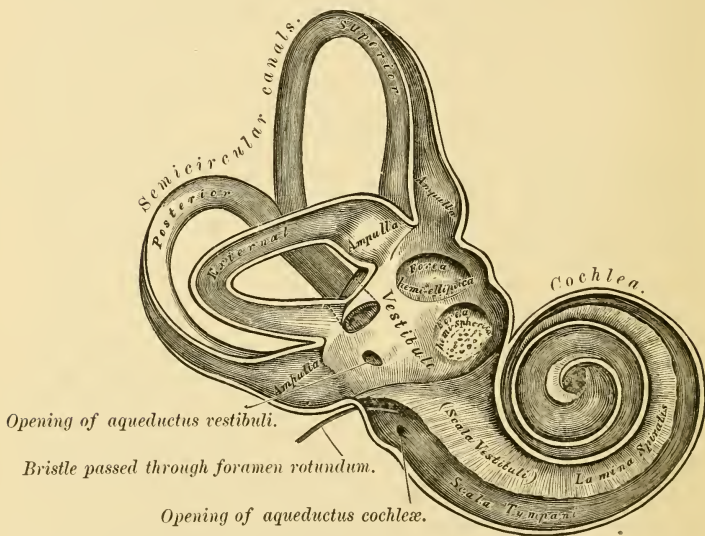

The osseous labyrinth laid open. (Enlarged.) (GRAY.)

some authorities that it contains a tubular prolongation of the lining membrane of the vestibule, and that it terminates in a cul-de-sac between the layers of the dura mater.

There is an opening in the vestibule which communicates with the scala vestibuli of the cochlea, called the *apertura scalæ vestibuli cochleæ*.

2. **The Semicircular Canals**, three in number, open into the posterior part of the vestibule by five orifices. They are of unequal length, flattened from side to side, and describe almost a circle in each case. The dilated end of each canal is called the *ampulla*. One of the canals is vertical in direction, and is called (1) *the superior semicircular canal*; another, directed backward, is also vertical in direction, (2) *the posterior semicircular canal*; the third, the shortest of the three, runs in a direction outward and backward, (3) *the external or hori-*

FIG. 11.



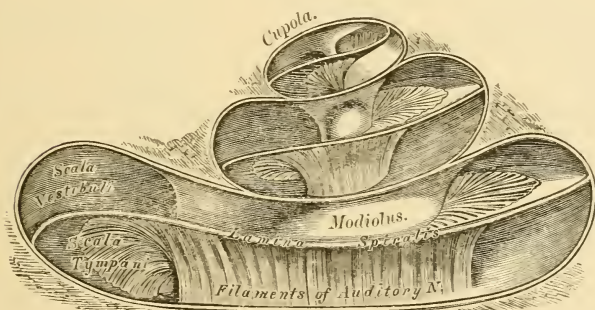

The cochlea laid open. (Enlarged.) (GRAY.)

*zontal semicircular canal*. Each end that is dilated, or has an ampulla, as well as the smaller end of the external semicircular canal, has a separate opening into the vestibule. The smaller ends of the posterior and superior canals, which join before entering the vestibule, have a common opening.

3. **The Cochlea**. The cochlea, resembling on a cross-section the ordinary garden-snail shell, consists of a tube which takes two and a half turns about its central axis or modiolus (see Figs. 10 and 11). In a macerated preparation it will be seen that there is an opening or

passage between the cochlea and vestibule, and also a communication between the cochlea and tympanum through the *fenestra rotunda*. The cochlea, conical in shape, is placed almost horizontally in front of the vestibule, with its base directed toward the internal auditory meatus and its apex or cupola toward the

FIG. 12.



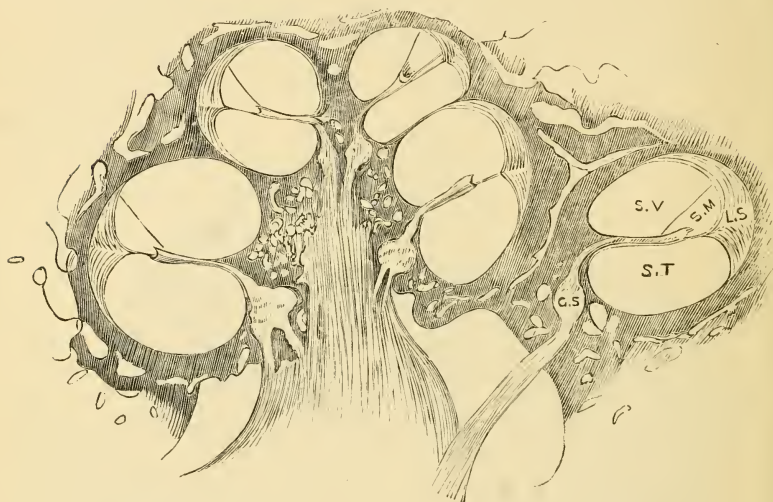

Longitudinal section of the cochlea, showing the relations of the scalæ, the ganglion spirale, etc. (GRAY.)

S. V. Scala vestibuli. S. T. Scala tympani. S. M. Scala media. L. S. Ligamentum spirale. G. S. Ganglion spirale.

tympanic cavity. There are several minute openings in the base for the passage of the cochlear branch of the auditory nerve. The tube or canal of the cochlea is partially subdivided by the *bony lamina spiralis*, which commences at about the *fenestra rotunda* and ends at the cupola in the *hamulus*. The *membranous lamina spiralis* is inserted into this bony lamina spiralis,

so that the canal is thereby subdivided into two passages, the superior called the *scala vestibuli* and the inferior the *scala tympani*. A second membrane cuts off a portion of the *scala vestibuli* and forms the *scala media* or *ductus cochleæ* (see Fig. 12), but the latter properly belongs to the membranous labyrinth. There is a communication at the apex of the cochlea between the *scalæ tympani* and *vestibuli* through the *helicotrema of Breschetius*. There is quite a large canal passing through the centre of the modiolus named the *canalis centralis modioli*, extending from the base to the cupola. It transmits a small nerve and artery. There is an orifice, the *aqueductus cochleæ*, which leads to a canal containing a small vein, and which opens on the basilar surface of the temporal bone. A swelling of the cochlear nerve, called the *ganglion spirale* (see Fig. 12), lies in a small canal, the *canalis spiralis modioli*. This canal winds around the modiolus and lies at a point where the bony lamina is attached to the modiolus. Ganglion cells are found in the *ganglion spirale*, from which nerves pass to the bony lamina and organ of Corti. The lamina spiralis terminates in a curved extremity, the *sulcus spiralis*, the upper lip of which is called the *labium vestibulare*, the lower lip the *labium tympanicum*. A delicate membrane, the *membrana basilaris* (see Fig. 13), completing the *scala tympani*, extends from the *labium tympanicum* to the cochlea. The *ligamentum spirale* is the dilated portion of the *membrana basilaris* that is attached to the cochlea. The *membrane of Reissner* is stretched across from the vestibular surface of the periosteum of the bony lamina to the external wall of the cochlea, and forms the superior boundary of the *scala media*, the lower wall being the *membrana basil-*



aris. A very thin membrane, described by Corti and called the *membrane of Corti*, or the *membrana tectoria*, extends across from the attachment of Reissner's membrane and the labium vestibulare to the outer wall of the cochlea. The *organ of Corti* consists of numerous rods or cells resting on the *membrana basilaris* and covered by the *membrana tectoria*. The two central cells, rod-like in character, are called the *inner* and *outer rods of Corti*, and rest on the *membrana basilaris*,

FIG. 13.



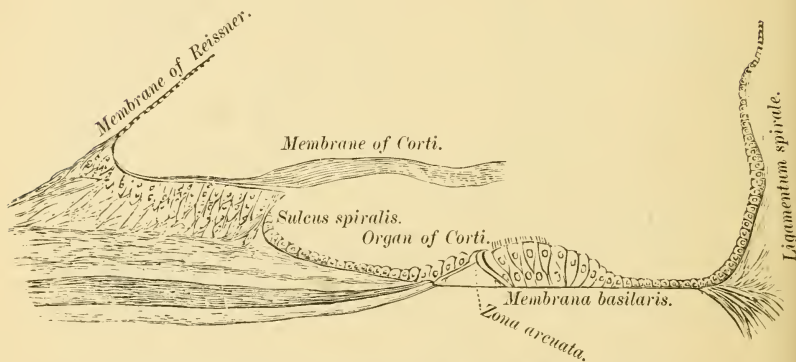

Floor of scala media, showing the organ of Corti, etc. (GRAY.)

somewhat separated from one another. This intervening space is called the *zona arcuata* (see Fig. 13). As the opposite extremities of these rods meet they form a series of arches covering over the *zona arcuata*. A very small canal is thus formed by these arches and by the *membrana basilaris*, which passes in a spiral direction throughout the whole length of the cochlea. In addition to the rods of Corti there are numerous rows of ciliated cells, and these cells receive the nerve-filaments.

The *membranous labyrinth* consists of (1) the membranous canals, (2) the utricle, and (3) the saccule. The *membranous semicircular canals* are similar in number, arrangement, and general form to the bony canals, except that they are only about one-third the size of the latter. They open by five orifices into the utricle, one opening being common to two canals. The ampulla is much thicker than the other portions of the canal, and almost fills the bony encasement. The membranous canal consists of three layers, the inner being formed of polygonal nucleated epithelial cells which secrete the *endolymph*, a fluid which is contained within the membranous tubes. A fluid quite similar to the endolymph, called the *perilymph*, surrounds the membranous canals and is contained within the osseous canals. The ampullæ receive nerve-filaments from the vestibular nerve.

The *utricle*, oblong in shape, lies in contact with the fovea semi-elliptica in the superior and posterior part of the vestibule. There is a yellow thickening on the anterior and lateral walls of the utricle, called the *macula acustica*. A clear, transparent, semi-fluid substance covers the neuro epithelium of the macula acustica, and contains crystals of carbonate of lime called the "*otoliths*."

The *saccule*, globular in shape, is situated in the fovea hemispherica, and apparently its cavity is distinct from that of the utricle. It has a macula acustica, and otoliths similar to those in the utricle. There is a small canal, the *canalis reuniens* (see Fig. 14), connecting the saccule with the ductus cochlearis of the membranous labyrinth. A number of stiff cilia project from the surface of the macula in both saccule and utricle, and

are connected with the nerve-filaments of the auditory nerve.

The arteries supplying the labyrinth are : the (1) internal auditory, which is a branch of the basilar ; (2) some branches from the occipital ; (3) the stylomastoid, from the posterior auricular. The *internal auditory artery* subdivides at the bottom of the internal auditory meatus into the *cochlear* and *vestibular* branches. The cochlear branch gives off numerous small vessels which

FIG. 14.



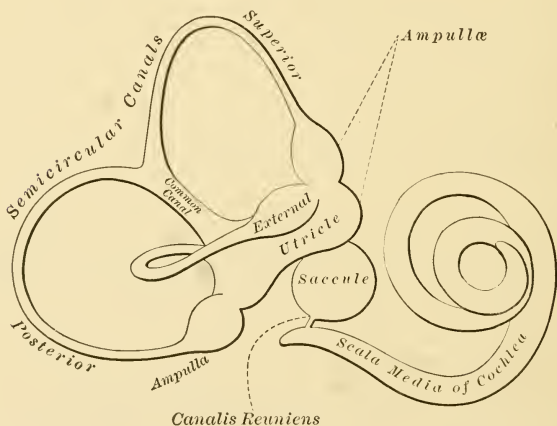

pass through the canals in the modiolus and enter the substance of the lamina spiralis in the form of a capillary network. The vestibular branch forms a capillary network which is distributed to the membranous labyrinth.

The veins from the semicircular canals, the vestibule, and the cochlea unite with the superior petrosal sinus.

The *auditory nerve*, or nerve of hearing, also called the *portio mollis*, is the eighth nerve. Its superficial



origin is at the lower border of the pons from a groove between the olivary and restiform bodies. There are two deep origins, both from the fourth ventricle. The nerve, after winding around the restiform body, passes, together with the facial nerve, across the posterior border of the middle peduncle of the cerebellum and enters the internal auditory meatus with the facial nerve. At the bottom of the meatus the nerve divides into the *cochlear* and *vestibular* branches.

The vestibular branch subdivides into the superior, middle, and inferior branches, which are distributed to the cristæ acusticæ of the semicircular canals and the maculæ acusticæ of the utricle and saccule. The cochlear branch divides into numerous twigs, and, after entering the base of the modiolus, passes between the plates of the osseous lamina spiralis, at which point the nerves form a plexus, the “ganglion spirale.” From this plexus nerve-filaments are distributed to the sulcus spiralis and organ of Corti.

### PHYSIOLOGY.

The function of the auricle is to collect the sound-waves and direct them to the membrana tympani. The concha is especially important for this purpose, as well as the cavity just beneath the tragus. After the sound-waves have reached the drumhead through the external auditory canal, they are transmitted by the chain of ossicles to the fluid of the labyrinth, the ossicles probably vibrating as whole bodies. The sound-waves then pass through the fluid in the cochlea and reach the organ of Corti. From the nerve-filaments in the cochlea the sensations called sound are conveyed through the auditory nerve to the brain centre.

According to experiments made by Helmholtz, it seems that the power of resonance of curved membranes is much greater than that of flatly-stretched ones, a point of great importance in considering the concavity of the drumhead. Experiments have also shown that the vibrations of the malleus are twice as great as those of the incus and four times as great as those of the stapes. It is probable that by means of the cochlea the pitch of the sound is appreciated, and, further, that different notes are perceived by certain portions of the spiral scale. As to the function of the fenestra rotunda, it is probable that, owing to its elasticity, when the foot-plate of the stapes is forced in and the labyrinthine pressure is increased, such pressure is compensated for by the bulging outward of this membrane. When this delicate membrane becomes thickened through pathological changes, the patient is likely to complain of noises in the ear and vertigo, if the pressure within the labyrinth is suddenly increased.

It was formerly believed that the function of the semicircular canals had to do with the perception of the general direction of sounds, but it is more probable, and a fact generally accepted, that the sense of motion and of equilibrium is the function of the semicircular canals and the utricle.

By means of the Eustachian tube, air is allowed to enter the middle ear and thus keep the atmospheric conditions equalized on both sides of the membrana tympani. The Eustachian tube is not constantly open, as its permeability varies in different individuals. In some persons a current of air will pass from the pharynx to the middle ear during ordinary respiration, while in others the act of swallowing or a powerful expiratory

act, with nostrils open or closed, will be necessary to cause the air to enter the Eustachian tube. When constriction of the tube takes place, so that the air does not enter the tympanum except with difficulty, the result is that the drumhead and ossicles are forced inward, and congestion of the middle ear occurs, which condition, if not relieved, is likely to be followed by deafness.

## CHAPTER II.

### METHODS OF EXAMINATION OF THE EAR.

WHEN a patient presents himself for advice and treatment for some aural disease, a most complete history of the case should first be obtained. He should be questioned as to whether he has any hereditary tendency to deafness; then inquiry should be made as to his general health, particularly as to any predisposition to catarrhal disease. The patient should then be questioned as to the exact symptoms for which he comes for advice, and the surgeon should make careful note of the pain, if present, the tinnitus, the discharge, or vertigo.

After having obtained (1) a full and complete history of the case in all its details, the surgeon should then (2) inspect with the eye the auricle and surrounding parts, looking for any inflammation of the pinna or external meatus, or any redness over the mastoid process. By palpation some information can be obtained, especially if there is any tenderness on pressure over the mastoid process. It is always well to compare both auricles and both mastoid processes of a patient, for it must be remembered that in some persons, generally those of an hysterical temperament, pain is occasionally complained of when firm pressure is made over the apex of the mastoid, so that it is always well to compare the two sides. Redness and tenderness over the mastoid

are symptoms suggestive of mastoid inflammation or furuncular inflammation of the *external meatus*. After having obtained all information possible by inspection and palpation, the surgeon should then (3) make a most thorough examination, by means of the head-mirror and speculum, of the external auditory canal, the membrana tympani, and, if the latter is perforated, of the middle ear, or tympanic cavity.

FIG. 15.



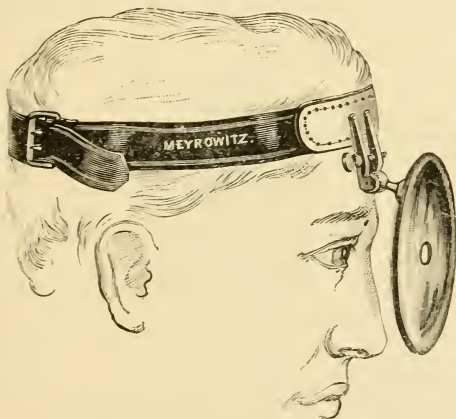

Indirect illumination of the ear.

A very good head-mirror is the one recommended by Politzer, and shown in Fig. 15. It is a concave mirror, with an aperture in the middle which allows the surgeon to look through the opening, if he desires to do so, and it should be fastened to the forehead-band or metal spring by means of a ball-and-socket joint. The mirror is two and three-quarters inches in diameter and has a focal distance of about six inches. In order to obtain the best view of the drumhead, the mirror should be pulled down over the eye, so that the surgeon can look

through the opening ; and to make a thorough examination of the external meatus and membrana tympani, it is most important to have good illumination, and for this purpose daylight from a northern exposure is the most satisfactory, since by this means the natural color of the drumhead will be preserved. Direct sunlight is usually too dazzling.

When good natural light cannot be obtained, artificial light should be substituted, such as that from an Argand burner, with or without a Mackenzie's bull's-eye lens

FIG. 16.



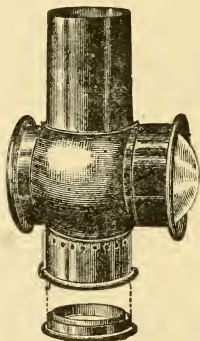

Mackenzie's bull's-eye lens and reflector.

and reflector. Some surgeons prefer the electric light, but for ordinary examination gas is still the most practical and desirable.

An excellent light is that obtained from a candle fitted in a holder and supplied with a lens. This can be carried by the surgeon in his satchel, and is particularly adapted for bedside examinations.

Illumination of the ear may be obtained by indirect illumination, as when an Argand burner or natural daylight is used, or by direct illumination, the latter method

FIG. 17.



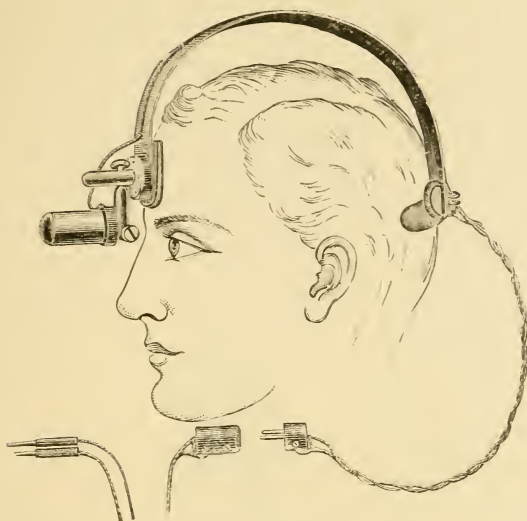

Direct illumination of the ear.



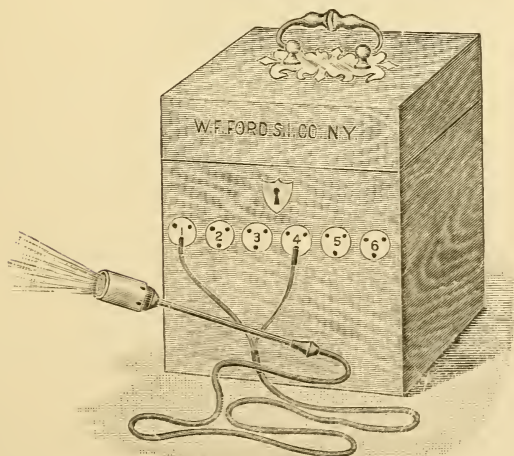

Electric light and portable battery.



consisting of an electric lamp attached to the head-band. An excellent electric lamp with head-mirror is the one devised by Leiter, of Vienna. Another lamp is represented in Fig. 17.

In order to make use of the electric current in a city house, a rheostat has lately been devised, which regulates the current so that the surgeon is enabled not only to obtain a good illumination of the ear, but also to

FIG. 18.



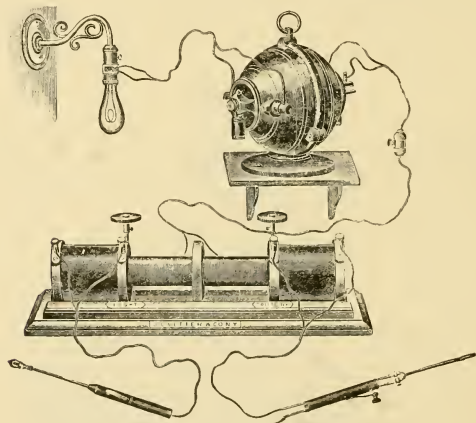

Electric motor with rheostat.

make use of a cautery and bone-drills at the same time (Fig. 18). For operations on the middle ear, and for operations performed at night, on account of the danger of conflagration, the electric light is indispensable, and should be used whenever possible. For this purpose a storage battery, as represented in Fig. 17, can be conveniently carried by the surgeon. A very small storage battery, to which the Leiter lamp can be attached, has been especially designed to be carried in the physician's

satchel. This will be found most convenient for bedside examinations and for short operations. The objection to the photophore for general use is that it becomes very hot when employed for any length of time, and consequently very disagreeable to the surgeon.

Brunton's otoscope (Fig. 19) is but little used in this country, but is more popular in England. Its advantages, as claimed by the inventor, are its simple construction and easy application; it can be used with either sunlight or artificial light, and with or without

FIG. 19.



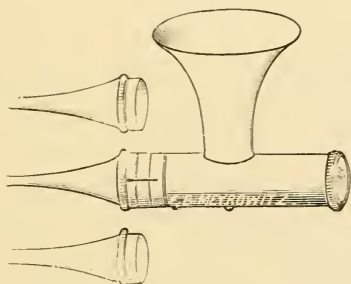

Brunton's otoscope.

the magnifying glass. The rays of light enter the funnel. An electric light has been adapted to this otoscope. Brunton's otoscope is obviously useless except for purposes of examination.

When making an examination with a head-mirror, it is of the greatest importance to place the patient in a good position. The ear to be examined should be away from the light. If gaslight is used, the Argand burner should be on a level with the ear, and the rays of light, striking the head-mirror at an angle of 45 degrees, should be reflected into the external auditory canal.

**Speculum.** The speculum that I find most satisfactory is that known as Gruber's. It is constructed of silver, the narrow part being highly polished inside, while the dilated portion inside is blackened. There are four sizes of these specula. The end to be introduced is conical in shape (Fig. 20), which allows the

FIG. 20.



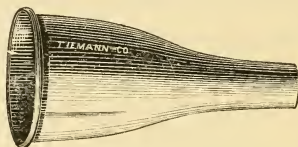

Gruber's speculum.

speculum to fit more accurately the external meatus, so that the surgeon is enabled to obtain a better view of both external auditory canal and drumhead.

Politzer's specula (Fig. 21) of hard rubber are also excellent ones, and will be found especially useful when caustic applications are to be made to the canal or

FIG. 21.

Politzer's speculum.

drumhead. The Gruber speculum is also made of hard rubber. Another speculum is that devised by Boucheron, of Paris (Fig. 22). I have modified the latter by having the extremity of the narrow end made oval instead of round. Before introducing the speculum it should be warmed, and particular care exercised that it

is not pushed in too far, as pressure on the bony canal is quite painful. After the speculum has been warmed it should be held by the thumb and index finger of the left hand, and with a gentle rotary motion carefully introduced into the meatus, while the auricle, held between the index finger and middle finger of the same hand, should be drawn outward, upward, and backward. Occasionally, long hairs obstruct the view, so that these must be pushed aside, while any cerumen, scales, purulent or cheesy matter must be removed by syringing or by means of cures or forceps, as the case may be.

FIG. 22.



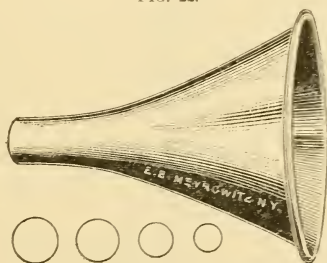

Boucheron's speculum.

Mistakes are frequently made by beginners in not pushing the speculum beyond the hairs at the meatus, which at times are covered with cerumen, so that a diagnosis of inspissated cerumen is occasionally made. Again, if the long axis of the speculum is not directed toward the drumhead, but against the walls of the auditory canal, the student will make a mistake in diagnosis, as the walls are frequently smooth, glistening, and pinkish in color, resembling at times an inflamed drumhead.

**OPERATING EAR SPECULA.** For operative purposes specula have been devised with a slit-like opening in

the narrow part of the speculum, to allow greater play for the use of instruments. A short speculum is especially adapted for such purposes. Blake's operating otoscope "consists of a hard-rubber speculum (Poltzer), fitted with a metallic rim, to which are attached a revolving prism and an arm bearing at its outer end a lens of about an inch focus; this arm is movable, but

FIG. 23.



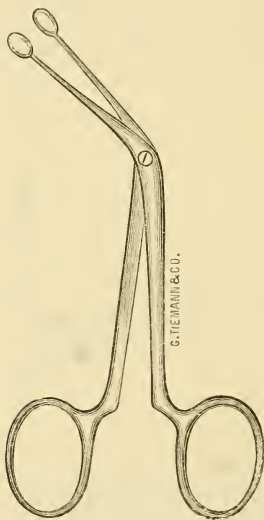

Author's curette forceps.

sufficiently firm to remain fixed at any angle at which it is placed."

All drops or solutions used in the ear should be warmed first, for otherwise they are liable to cause vertigo and inflammation. The syringe is the safest instrument that can be placed in the hands of the beginner, for the purpose of removing cerumen, purulent discharge, or scales, while forceps and curettes should

never be used by the inexperienced, nor at any times, except under excellent illumination. The curette for-

FIG. 24.



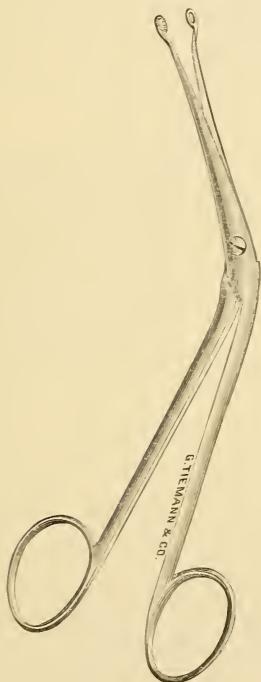

Foreign-body forceps.

FIG. 25.



Aluminium cotton-carrier

ceps (Fig. 23) I have used for many years, and find them especially adapted to removing hardened cerumen when syringing alone has failed. Another pair of forceps that will be found of service are those represented in Fig. 24.

In addition to the forceps, it is necessary that the surgeon should be well supplied with cotton-carriers (Fig. 25). Those of aluminium will be found the most serviceable, on account of their lightness and flexibility. The surgeon will find it necessary to have several sizes of blunt curettes, for the purpose of removing scales, cerumen, etc., from the auditory canal.

#### **APPEARANCES OF THE NORMAL EXTERNAL AUDITORY CANAL AND MEMBRANA TYMPANI.**

In introducing the speculum and pushing aside any hairs in the meatus, one should observe the appearance of the auditory canal. The osseous part of the normal canal is usually of a delicate pink color and somewhat smooth and glistening. A reflex cough is frequently caused by introducing the speculum, due to irritation of the auricular branch of the pneumogastric.

The normal membrana tympani, when examined with natural daylight, is of a pearly-gray color with a slightly bluish tint, while gaslight gives it a reddish-yellow color. Other points to be observed are the long handle of the malleus, running downward and backward from the short process to the umbo or central concavity of the membrana. The cone or pyramid of light, as shown in Figs. 26 and 27, extends from the umbo almost to the lower periphery of the drumhead, with the apex at the anterior part of the umbo. It is supposed to be due partly to the concavity of the drumhead and to the



angle that the membrana tympani forms with the axis of the canal, and partly to the glistening or reflecting surface of the membrana.

From the short process, extending forward and backward, are two folds called the *anterior* and *posterior folds*. The portion of the drumhead between these folds above the short process is called the *membrana flaccida*, the portion below being the *membrana vibrans*.

In looking at a drumhead, one must note particularly (1) its color, whether normal, congested, opaque, or

FIG. 26.

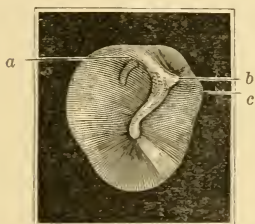

FIG. 27.



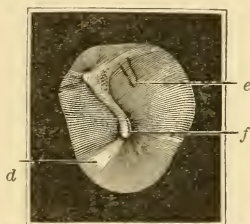

Normal drumhead (right ear).

Normal drumhead (left ear).

(POLITZER).

- a. Posterior fold. b. Short process. c. Anterior fold. d. Cone of light.  
e. Long handle of incus. . Umbo.

atrophic, and whether it contains opacities or chalky deposits; (2) the position of the drumhead, whether bulging, owing to a collection of fluid, or whether retracted. In the latter case the handle of the malleus, being retracted, will appear foreshortened; the short process will become more prominent, as well as the anterior and posterior folds, and the cone of light will be distorted or displaced. To decide as to the mobility of the drumhead, and whether bound down by adhesions, in addition to the Valsalvian method of

inflation (to be later described), more or less can be determined by touching the different parts with a probe. For this purpose, however, an instrument has been devised—viz., Siegle's pneumatic speculum—consisting of a speculum with its wide extremity closed by an

FIG. 28.



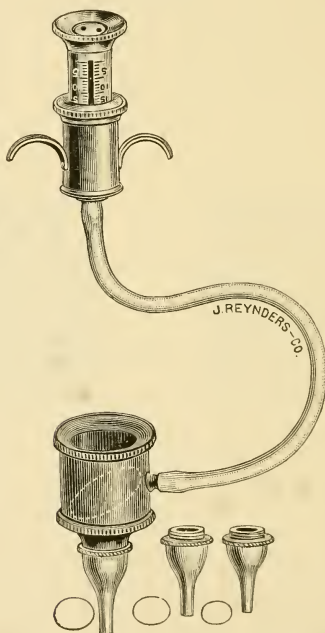

Siegle's otoscope, with masseur of Delstanche attached.

obliquely-placed thin plate of glass, so as to make it air-tight when inserted in the external auditory canal. There is a small opening on the side, connected by rubber tubing with a Politzer bag, or, better still, with the masseur of Delstanche (Fig. 28). It is well to cover the end of the speculum with a small piece of

rubber tubing, to make it fit the canal accurately. By manipulating the piston with the thumb the mobility of the membrane can be determined. I have modified this instrument by substituting the Gruber metallic speculum for the hard rubber ones, which are, as a rule, attached to this instrument (Fig. 28).

The use of the Siegle otoscope, for the purpose of exhausting the air in the external auditory canal, is indicated in cases of retraction of the drumhead due to catarrhal disease; to break up adhesions between the drumhead and walls of the middle ear; in certain cases of tinnitus, which frequently are much benefited after its use, and in cases of dizziness due to increased labyrinthine pressure from middle-ear disease; also in certain cases of perforation of the drumhead in which it is important to remove the secretion. The "rarefacteur," or masseur, of Delstanche is particularly useful in cases of adhesion between the membrana and walls of the tympanum, as rarefying and condensing the air in the external meatus effects what Delstanche calls "massage of the articulation of the ossicles." All instruments, for either rarefying or condensing the air in this manner should be used with great caution, and only when the surgeon can obtain a good view of the drumhead during such manipulation.

#### **APPEARANCE OF THE PHARYNX, NASOPHARYNX, AND NASAL PASSAGES.**

The surgeon should not consider the examination of the ear complete until he has inspected carefully the pharynx, the nasopharynx, and the nasal passages. For this purpose, in order to direct the light, a larger head-mirror is advisable.

First of all the tongue should be depressed by means of a spatula and the patient directed to make an inspi-

FIG. 29.



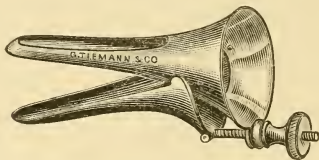

Colin's nasal speculum.

FIG. 30.



Mirror for posterior rhinoscopy.

ratory effort or to pronounce the word "ah," which latter procedure will raise the soft palate, and thus present an excellent view of the pharynx. Careful attention should be paid as to whether the pharynx is atrophic, hypertrophic, or granular, whether the tonsils are enlarged or not, and whether there are any ulcers.

As to the nasal passages, one should direct the patient to close one side of the nose and to force air in and out of the other passage, and to do the same on the other side, in order to determine the permeability of these passages. Afterward, inspection by means of a nasal speculum (Fig. 29) should be made, to ascertain the presence of polypi, or spurs on the septum, or to detect malformations, disease of the bone, or hypertrophic or atrophic nasal catarrh, or ozæna.

After the pharynx and the nasal passages have been explored, the attention of the surgeon should be directed to the condition of the nasopharynx. A mirror (Fig. 30) should be warmed and

carefully passed behind the soft palate, and the nasopharynx should be so illuminated by means of the head-mirror that the surgeon can decide if there are adenoid growths present, or polypi or hypertrophy of the mucous membrane, or any other abnormal change in the tissues. In children it is particularly difficult to employ posterior rhinoscopy, and in such the index finger can be easily passed up behind the soft palate, and the presence or absence of adenoid growths can be ascertained. In nervous and excitable children this method should never be employed, as I have seen little patients in whom this method had been attempted rendered so nervous that it was extremely difficult for the aural surgeon to regain their confidence. Whenever possible, it is much more satisfactory and considerate to give the patient a whiff of chloroform.

### EXAMINATION OF THE EUSTACHIAN TUBE AND MIDDLE EAR.

In order to ascertain the condition of the Eustachian tube it is necessary to try one of three methods of in-

FIG. 31.



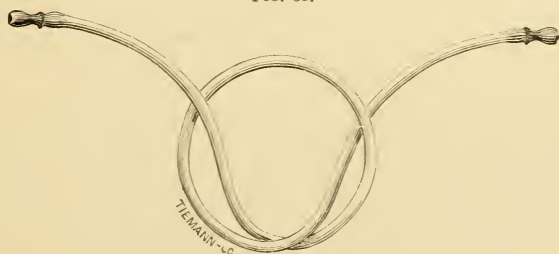

Diagnostic tube.

flation--viz., (a) Valsalvian method, (b) Politzerization, (c) catheterization. A diagnostic tube (Fig. 31), con-

sisting of rubber, from two and one-half to three feet in length, and provided with ivory tips, should always be used. One end is placed in the surgeon's ear and the other in that of the patient. When inflating the ear by either of the three methods, certain information can be obtained as to the condition of the Eustachian tube. In a normal case when the middle ear is inflated a dull sound or click will be heard. The presence of fluid in the tympanic cavity will give rise to a bubbling sound, while a perforation in the membrana tympani will be indicated by a blowing or hissing sound, according to the size of the perforation and the condition of the tube.

(a) VALSALVIAN METHOD. By this method the patient holds the nose closed with the thumb and index finger, and, the mouth being also closed, the condensed air in the nasopharynx is forced through the Eustachian tube into the tympanum when the patient makes a forced expiration. This method is useful only in cases in which it is desirable to make a diagnosis of the permeability of the Eustachian tube and to determine the mobility of the membrana. The drumhead should be inspected under good illumination whenever this method is employed, but the latter must never be recommended to patients, as it tends to produce congestion of the head, and when frequently practised, and for a long period of time, it is likely to stretch the ligaments of the ossicles, and thus cause a relaxed condition of the parts. This method is of limited value, and should never be used where there is much obstruction to the entrance of air in the tube.

(b) POLITZER'S METHOD. The method of Politzer is best described in his own words, as follows: "The

patient, being seated in a chair, takes a little water into his mouth—to facilitate swallowing—which he is required to swallow when told. The surgeon, standing on the patient's right, or in front, introduces the nozzle of the Politzer-bag 1 cm. into the nasal orifice of the corresponding side at its posterior angle (Fig. 32), and then compresses with the left thumb and forefinger the

FIG. 32.



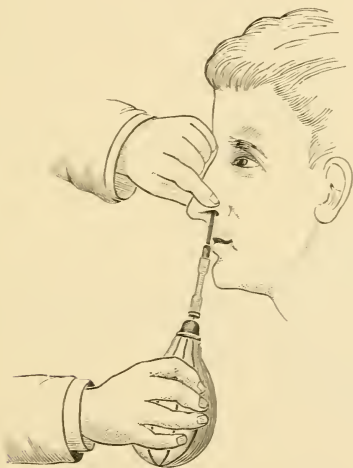

Poltzer's method.

alæ of the nose closely round the instrument. The patient is next told to perform an act of swallowing, and at the same moment the surgeon expels the air from the inflating-bag with his right hand. By the condensation of air produced in the nasopharynx in this manner the air is forced into both middle ears, the closure effected by the soft palate is forced open, and its vibrations give rise to a dull, gurgling noise, which



frequently, if not always, may be taken as an indication that the air has entered into the middle ear." Politzer has partially modified this method by allowing the patient to inspire through the nearly closed lips, or through a piece of rubber tubing held between the lips while the air is being forced into the nasopharynx. By this modification of the original method the nasopharynx is not only closed, but at the same time the Eustachian tube is made more open by the soft palate being pulled backward. By inspiration through the mouth air enters the middle ear more readily when the catheter is used than by simple catheterization.

In inflating the middle ear, in cases where there is fluid, it is well to have the patient's head inclined forward and sideways, in order to allow the secretion to gravitate toward the nasopharynx.

In cases of perforative inflammation of the middle ear it seems to be proved that, by Politzer inflation, the secretion in the middle ear is forced through the opening in the drumhead and not into the mastoid cells. In cases of hyperæmia of the middle ear, with deafness resulting from inflammatory action, inflation of the middle ear in many cases will produce absorption of the exudation, and will also have a favorable effect on the circulation in the tympanic cavity.

The fact that a hissing sound is not always heard when the Valsalvian or Politzer's method has been tried does not indicate that there is not a perforation of the drumhead, for there may be so much swelling or constriction of the tube that catheterization will be necessary to force air through the perforation.

The Politzer bag (Fig. 33) is pyriform in shape, and should hold about eight ounces. A rubber tube, six

inches in length, should be attached to the bag, and the nosepiece should be of glass, large enough to completely fill the nasal passage, glass being easily cleansed and rendered aseptic.

It is best to have a small opening on the side of the bag, which can be covered over by the thumb when compressed. The thumb should be immediately removed from the opening after compressing the bag, so

FIG. 33.



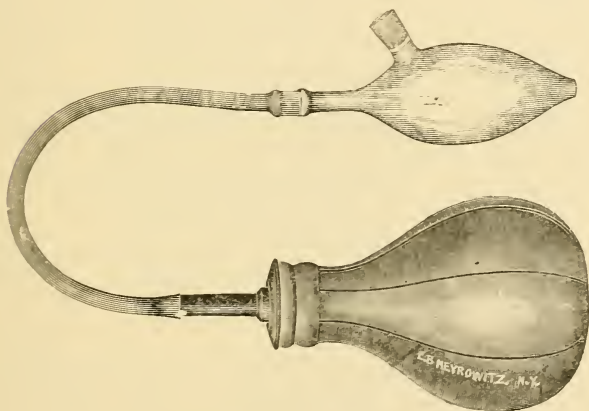

Poltzer's bag, with glass inhaler attached.

as to allow the air to enter the bag through this opening, rather than to have air and possibly some secretion drawn through the glass attachment.

Instead of having the patient swallow water, another method, recommended by Gruber, consists in the pronunciation of the word "hock" by the patient at the moment that the surgeon forces air through the nose. With young children both of these methods are unnecessary, for if the mouth of the child is closed it will

simply be necessary to use the Politzer bag. If the child cries it will facilitate matters also.

(c) CATHETERIZATION. Both hard-rubber and silver catheters are used. I prefer, however, the latter (Fig. 34), which should consist of four different sizes, while it is most important that each should have a probe-pointed extremity for introduction into the nose. The catheter should have a double curve, as recommended by Blake. The catheters formerly in use caused considerable pain and irritation when introduced. By using a catheter with a probe point very little discomfort is caused to the patient if the surgeon is skilful, and there is little if any danger of lacerating the parts and thereby causing emphysema of the connective tissue of the pharynx and neighboring parts.

FIG. 34.



Blake's Eustachian catheter.

The use of a 4 per cent. solution of cocaine sprayed into the nasal passages is advisable in some cases before passing the catheter, unless the patient is unpleasantly affected by this remedy. There are two methods generally employed in introducing a catheter :

*First Method.* The patient should be seated opposite the surgeon, and the former's head steadied by an assistant or allowed to rest against the back of a chair. The surgeon, either standing or sitting opposite the patient, then places the fingers of the left hand on the patient's forehead, gently pushing upward the extremity of the nose with the thumb of the same hand. With the catheter held in the right hand, the probe-pointed

end is introduced very carefully, after being warmed and smeared with olive oil or vaseline. The end of the catheter should be pushed along the lower wall of

FIG. 35.



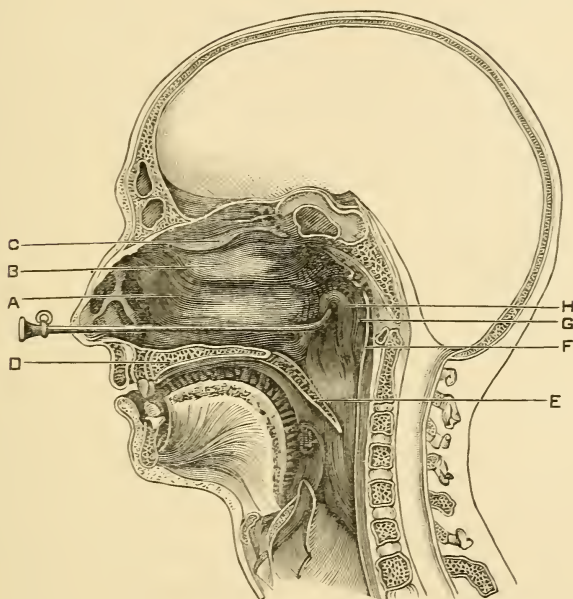

Vertical section of the nasopharynx, with the catheter introduced into the Eustachian tube. (POLITZER.)

A. Inferior turbinated bone. B. Middle turbinated bone. C. Superior turbinated bone. D. Hard palate. E. Velum palati. F. Posterior pharyngeal wall. G. Rosenmüller's fossa. H. Posterior lip of the orifice of the Eustachian tube.

the nasal passage until it touches the posterior wall of the pharynx, when it is turned obliquely outward, but not sufficiently to be in a horizontal position, and slightly forced into Rosenmüller's fossa. By with-

drawing the catheter and at the same time raising the probe-pointed extremity, the latter will be felt to glide over the posterior lip of the Eustachian tube. The point is then turned still further outward and upward, "so that the metal ring fastened to its posterior extremity is pointed toward the outer canthus of the eye of the same side" (Fig. 35). "The direction of the beak corresponds, as a rule, with the axis of the Eustachian tube" (Politzer). The catheter can be held in position by the surgeon, or, for this purpose, various clamps have been devised.

*Second Method.* By this method the posterior margin of the nasal septum serves as a guide. The catheter is introduced in the same way as in the first method, until the point reaches the posterior pharyngeal wall. Instead of turning the point outward, it should be turned inward, so that the extremity points toward the other Eustachian orifice. It is brought to a horizontal position, as determined by the metallic ring on the other end of the catheter. The catheter is then withdrawn until the curved portion reaches the posterior border of the nasal septum. The point of the catheter is now made to describe a complete semicircle by moving its point downward along the velum palati and then outward. It should thus enter the pharyngeal orifice, and be inserted afterward in the tube in the same manner as by the first method. Any action of the muscles of these parts that pushes the point of the catheter backward or throws it out of position will interfere with the success of this method. Before the introduction of the catheter the external extremity should be connected with the Politzer bag by means of a piece of rubber tubing about a foot in length, and the bag should

have an aperture on the side which can be closed by the thumb of the surgeon when it is compressed, so that it will be possible for air to enter the bag again without the necessity of disconnecting the tip of the Politzer bag after each compression of the bag, a procedure that is usually extremely disagreeable to the patient.

I prefer, in adults, catheterization to the inflation of the ear by Politzer's method, whenever practicable, for several reasons: 1. The air enters the middle ear much more directly, and much more is accomplished by this method when it is carefully performed. 2. Very frequently it is only necessary to force air into one middle ear. Politzer's method should always be employed in the case of children and nervous individuals.

Before inflating the ear the drumhead should be examined, to see if atrophic changes may not have made it very thin. During the first compression of the air-bag very little force should be used. I have seen the drumhead ruptured by Politzer's method, when sufficient gentleness was not used, in a case in which the drumhead had become very thin.

The obstacles to the introduction of the catheter are various pathological processes that involve the nasal passages, such as hypertrophic catarrh, polypi, adenoid growths, and congenital deformities of the nasal septum and spongy bones. In acute inflammation of the middle ear, with swelling of the orifice of the Eustachian tube, catheterization is difficult and painful, as well as in some individuals in whom its accomplishment is prevented by spasmodic coughing or vomiting. When catheterization is impossible, owing to constriction of the nasal passages, air has been forced into the middle ear by the



introduction of a catheter through the opposite nasal passage. Various catheters have been devised for this purpose, but the method was first advocated by Deleau in 1827.

The diagnostic tube should be used, as in Politzer's method, to determine the permeability of the Eustachian tube, as it is unwise to rely on the statement of the patient.

### TESTS FOR HEARING.

The tests for the hearing-power are of the highest importance, for by such means the surgeon is usually enabled not only to locate the seat of the trouble, whether in the middle or inner ears, but also to note the course of the disease and the results obtained by treatment. The ear perceives sound-waves communicated to it through the air as well as vibrations transmitted through the cranial bones, so that it is most important in all cases to make separate tests of this power of perceiving these sounds.

The watch and Politzer's acoumeter are generally used for determining the acuteness of hearing for sound waves transmitted through the air to the drum-head. It is best to have two watches for this purpose, the tick of one being higher than that of the other. First of all the distance heard by the normal ear is determined and found to be, for example, fifty-six inches. This number will represent the denominator, so that if a patient hears the watch at ten or twelve inches his hearing-distance for the watch should be recorded as being ten-fifty-sixths or twelve-fifty-sixths inches. The patient's normal ear should be carefully stopped by inserting the moistened finger into the



meatus; then the watch should be held at the normal distance from the affected ear and gradually brought toward it. The patient's eyes should be closed. It is well also to let the patient hear the watch tick before commencing the test. If the watch is placed in contact with the ear and gradually moved further away the patient will hear the tick at a much greater distance than if the reverse is done.

As all watches vary very much as to the pitch and intensity of sound, tests made in this way are necessarily unsatisfactory. For this reason Politzer has devised an acoumeter (Fig. 36), which consists of a

FIG. 36.



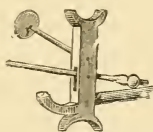

Poltzer's acoumeter.

horizontal steel cylinder, 28 mm. long and 4.5 mm. thick, connected by means of a tightly fitting screw with a perpendicular vulcanite column, at the superior and inferior extremities of which are two semicircles for holding the instrument, the forefinger being placed in the upper and the thumb in the lower one. A percussion hammer is placed just above the attachment of the cylinder, being fastened in an oval orifice of the vulcanite column. This hammer, falling upon the steel cylinder, produces the sound. The posterior short lever of the hammer, when pressed, is not allowed to go beyond a check, which consists of a soft India-rubber plate, so that the hammer always falls the same

height and should produce the same sound. There is a ring on the vulcanite column for the insertion of a pin having a round metal plate attached. This pin is inserted and applied to the temple or mastoid process, in order to determine sound vibrations through the cranial bones, and also in cases of extreme deafness, when it is placed in contact with the external meatus. The hearing-distance for the acoumeter should be measured by means of a tape-measure, or, better still, the number of feet and inches should be marked on the wall or floor. The only objection to this instrument is the fact that it is heard by the normal ear at a distance of forty-five feet, so that in cases of slight deafness it is better to make use of the watch. The patient's hearing-power for speech should always be tested—viz., for ordinary conversation as well as for the whisper. Investigations made by Oscar Wolf go to show that vowels are generally perceived at a greater distance and more readily than consonants, and especially words in which the vowels a, e, and i occur. Frequently in patients the hearing-power for the watch is very good, while conversation is heard with difficulty, and *vice versa*. Whispered speech is heard by the average normal ear in an absolutely still room at a distance of about fifty feet. It must be remembered that the hearing-power in a patient is subject to great variations, not only on different days, but on the same day. In those affected with atrophic catarrh this is particularly noticeable, the auditory nerve becoming fatigued in a very short space of time, even while the tests for hearing are being made. Note should be made in taking the history of a case as to whether the patient hears high, medium, or low tones of speech. Tests made with the

voice are not wholly satisfactory, as it is difficult to raise the voice to the same pitch at each examination. Each ear should be separately tested, and the ear being examined should be directed toward the surgeon, while the other one should be closed with the moistened finger.

Beside the watch and acoumeter, the aural surgeon should be equipped with (1) several tuning-forks, usually three in number, C—128, C<sup>2</sup>—512, C<sup>4</sup>—2048 (Politzer), (2) König rods, (3) a Galton whistle, (4) several shrill whistles and musical instruments for testing the hearing of those who are extremely deaf. Experiments prove that low-toned tuning-forks when vibrating are better heard when held close to the ear than the high ones, in cases of labyrinthine disease, while in middle-ear affections in which there is considerable inability to hear speech, low-toned tuning-forks are but faintly heard. It is well to have clamps attached to the extremities of the forks to prevent overtones.

By means of the tuning-fork a diagnosis can usually be made between disease of the middle and internal ears. In a normal case the tuning-fork, when vibrating and held close to the ear, will be heard more distinctly and louder than when placed against the mastoid process or on the side of the skull. In other words, the aerial conduction will be better than the bony conduction. If the finger is inserted in the external meatus the sound will be intensified on the affected side when the tuning-fork is placed against the mastoid process or on the top of the head or against the teeth. The same is true of disease involving the external or middle ear. In a case of deafness, when it is found that a patient hears the tuning-fork better by the air than by

the bone, it is fair to assume implication of the sound-perceiving apparatus, and when the bone conduction is lost, it is certain that labyrinthine disease exists. Where one tuning-fork alone is used, the tuning-fork of Blake, 512 v. s. (see Fig. 37), is to be preferred. As a general rule, although there are exceptions, the higher tuning-forks are heard much better by aerial conduction than the lower ones in cases of disease of the middle ear.

The Galton whistle is especially suited for testing the perception of the high notes, and consists of a cylindrical whistle. By turning the screw the note can be changed, and around the side of the whistle is a scale to show the numbers. The whistle has a com-

FIG. 37.



Blake's tuning-fork.

pass of more than the three highest octaves, with about 6000 to 80,000 vibrations per second. Beside the Galton whistle, the König rods will be found particularly useful. They consist of rods or cylinders of steel, which are of different lengths, producing vibrations of from 20,000 to 80,000 in the second, with intervals of 5000 vibrations.

The power of perception of sound transmitted through the cranial bones becomes very much diminished in old age. According to Politzer, after the sixtieth year the cases are rare in which a low-ticking watch is heard through the cranial bones.

RINNÉ'S TEST consists in placing a vibrating tuning-fork against the side of the skull or mastoid process.

When the sound is no longer perceived by bone-conduction the fork should be held close to the auricle without again striking it. If heard again, which is the case in the normal ear, this is called the *positive Rinné* test. The reverse is called the *negative Rinné* test. This test is of particular value in cases of considerable deafness due to middle-ear affections, the negative Rinné test being marked in these cases unless there is some implication of the labyrinth. In middle-ear affections in which the deafness is slight, Weber's test is more accurate.

**WEBER'S TEST.** A vibrating tuning-fork, usually of 512 v. s., is held on the median line of the skull, or on the forehead just above the nose, or against the teeth, or on the median line of the lower jaw, and the conclusion can be reached as to whether the bone conduction is better on one side or the other. With both Weber's and Rinné's tests in ordinary cases of deafness a diagnosis should be made between disease of the middle ear and labyrinth.

Occasionally it happens, although rarely, that the vibrations of a tuning-fork sound one-quarter or one-half a tone higher in one ear than the other. This is probably due to increased tension of the labyrinthine fluids produced by pressure of the stapes, or it may be due to congestion of the labyrinth itself. Only one ear is apt to be affected, and it is an easy matter for the surgeon to determine which one it is by holding the tuning-fork close to his own ear, so that when the patient sings the note heard he recognizes which side is affected.

I have observed this phenomenon in both middle-ear and labyrinthine diseases. In the former the treatment

consists of inflation of the middle ear by means of the catheter, and of appropriate treatment for the nasopharynx, if this region is affected. In labyrinthine disease I have seen it occur in a patient who had a severe attack of influenza. In this case the middle ear was not involved, and the symptoms persisted for a long time.

## CHAPTER III.

### DISEASES OF THE AURICLE.

#### MALFORMATIONS.

MALFORMATIONS of the organ of hearing may exist alone or be associated with malformations of other organs, such as want of development of the eye or side of the face on the same side. There may be congenital excessive development of the auricle, the development of two auricles (polyotia), or so-called auricular appendages. According to Cassells, excessive development is usually limited to the auricle itself, while want of development is apt to occur with defect of development of the external meatus and tympanum, less frequently with defect of the internal ear. There may be entire absence of the auricle, malformation or absence of the different portions of the ear—viz., the lobule, helix, and antihelix. Imperfect development (microtia) is more frequent. The auricle is generally out of place in such cases, and may resemble a cat's ear; the lobule is at times adherent to the skin.

I have reported a case<sup>1</sup> of malformation of the auricle in which I performed a plastic operation for the cure of the deformity, which occurred in a young girl of fourteen years. The auricle was attached somewhat higher than the normal one on the other side, and hung

<sup>1</sup> Archives of Otology, 1890, vol. xix., No. 1.



down as shown in Fig. 38. The hearing distance was considerably affected. The operation consisted in the removal of an elliptical portion of the integument and connective tissue, three-quarters of an inch in width and two and a quarter inches long, from the posterior and upper portions of the auricle, commencing the incision at the beginning of the helix and carrying it

FIG. 38.



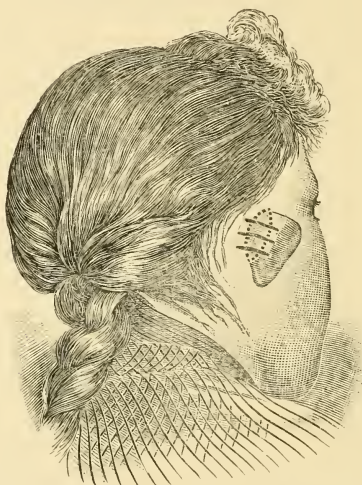

Deformed auricle before operation, showing elliptical incision with sutures in position.

along the fold at the attachment of the auricle almost to the lobule, so as to leave as little scar as possible. The integument and connective tissue having been dissected away, the cartilage was bent back upon itself, but not divided, and the different folds and depressions on the auricle were brought out again by suturing the raw edges of the wound. It was necessary to keep a pad with an elastic band over the ear for a short time.

The result was excellent and the hearing-distance was improved (Fig. 39). This operation can likewise be performed in cases of very prominent auricles. Congenital deformities are, according to Virchow, due to early disturbances in the closure of the first branchial cleft, and are often associated with cleft palate and other forms of arrest of development in the facial bones.

FIG. 39.



Deformed auricle. (After operation.)

A *fistula auris congenita* is a short, blind canal, with a lining of epithelium which secretes a whitish or milky fluid. The orifice is usually visible just in front of or below the tragus, but there is no communication with either the tympanum or the external auditory canal.

### INJURIES OF THE AURICLE.

Injuries of the auricle are not frequently observed by the aural surgeon, as they are more apt to fall into

the hands of the general surgeon. Cuts, bruises, burns occasionally occur, and should be treated according to the usual surgical procedures. A case has been reported in which the entire auricle was bitten off by a horse. Traction on an ear-ring occasionally is the cause of a cleft lobule. The wearing of brass ear-rings at times sets up a severe inflammation of the lobule, and in a case that came under my observation there was intense inflammation, followed by sloughing of half of the lobule on each side. Since foot-ball has become so popular a game, injuries of the auricle are of more frequent occurrence. In stitching an incised wound it is well not to include the cartilage, but simply to carry the sutures through the integument; otherwise there is a liability that necrosis of the cartilage may occur.

### **HÆMATOMA AURIS, OR OTHÆMATOMA.**

An hæmatoma is the name applied to a swelling, of a bluish-red color, which is due to a sudden effusion of blood between the cartilage and perichondrium, and which is usually caused by a sudden blow on the ear, and is of frequent occurrence among boxers. Such a tumor is at times observed among the insane, and formerly it was supposed to be due to ill-treatment. This may have been the case in some patients, but it is more probable that the effusion in such instances is caused by tissue changes in the auricle itself. By severing the restiform body in animals, Brown-Séquard was able to produce a hemorrhage in the auricle. The swelling, when observed immediately after its appearance, is of a bluish-red color, roundish in shape, somewhat hard, but with no distinct point of fluctuation. In some instances it is quite soft to the touch. Othæmatoma

occurring spontaneously is rarely of large size, while in cases due to traumatism the swelling may involve the entire auricle, including both surfaces, and occlude the external meatus, thus producing considerable deafness. Generally, the swelling involves the concha and fossæ of the helix and antihelix, but not the lobule. In othæmatoma due to traumatism there are usually pain, heat, and more or less tenderness. The resulting deformity depends very much on the extent of the hemorrhage and the injury done to the cartilage. Othæmatoma should not be confounded with perichondritis auriculæ, as the former occurs suddenly, and is generally caused by a blow.

As to the treatment, when the swelling is slight, the application of cooling lotions, such as the lead and opium wash, may cause the hæmatoma to disappear. It is much better, however, especially when there is much swelling, to incise the tumor at once and turn out the blood-clots and treat the wound antiseptically. In a case treated recently in this manner the cavity of the tumor was thoroughly washed out with a 1 : 10,000 bichloride solution, and the edges of the wound sutured except at the lowest point, where a small tent of iodoform gauze was inserted. A pad and bandage were applied, with the result that there was little if any deformity. Massage is recommended by some, but should be cautiously used.

#### PERICHONDRITIS AURICULÆ.

This is a term applied to an acute inflammation of the perichondrium, giving rise to a swelling which is generally hot and painful to the touch, of a darkish-red color, and varying much in size in different cases. It

is usually found on the anterior aspect of the auricle, and may close the external meatus, and thus interfere seriously with the hearing on the affected side. If an incision were made in one of these tumors its cavity would be found filled with a thick yellowish fluid, less frequently with pus, and only occasionally are there observed a few red blood-corpuscles. The perichondrium becomes detached from the cartilage, and the latter and the surrounding parts are greatly inflamed, leading to more or less thickening of the tissues, with deformity of the auricle. If an incision is made in the tumor and a probe introduced the cartilage will frequently be found denuded and roughened. The inflammation occasionally has its starting-point in the external meatus, and generally involves the concha and fossa helix, but does not extend to the lobule.

Perichondritis should be distinguished from hæmatoma (1) by the fact that traumatism is not apt to be the cause; (2) in perichondritis the inflammatory symptoms are more severe and the development of the tumor is more gradual; (3) the contents of the swelling are either a clear, thick, syrupy fluid, or purulent, while in othæmatoma there is always blood at first. In the later stages a differential diagnosis becomes more difficult, as an othæmatoma may also contain a clear syrupy fluid or pus. The deformity is quite marked in some cases of perichondritis, although in some few instances it may be but slight. The duration of the disease varies from two to ten weeks. In the early stage the treatment should be entirely antiphlogistic, consisting in the application of cooling lotions, lead and opium wash. Later, the tumor should be incised as soon as fluctuation is detected, and thorough

aseptic precautions should be observed. A pad and pressure bandage will be found beneficial in some cases as well as massage. Some authors advise the use of a hypodermic needle for the purpose of withdrawing the fluid, and afterward injecting into the cavity a solution of tincture of iodine one part, water two parts. After allowing it to remain there for a few moments it should be withdrawn by means of the syringe.

### CYSTS.

Under this heading cases have been reported in which tumors in the auricle have developed without any apparent signs of inflammation. The contents consist of a clear fluid without any flocculi or blood-corpuscles. As for a differential diagnosis between cysts and perichondritis, Hartmann considers that "inflammatory phenomena are altogether absent in cases of cysts, while perichondritis is accompanied with redness, heat, and severe pain. The appearance of the secretion in perichondritis is similar to that in cysts, yet the fluid has an unclean, purulent character from the admixture of pus-corpuscles." Certain changes which predispose to the formation of sanguineous tumors are found in the auricle, especially in the dyscrasic and insane as well as in the aged. Hartmann believes that the process of softening which has been described by different authorities is not only the predisposing cause of hæmatoma, but is also to be regarded as a preliminary stage of simple cyst-formation. Cases of hæmatoma due to traumatism occur quite frequently, however, where there are no changes in the cartilage.



**HYPERÆMIA.**

This is observed in some cases as a result of frostbite or eczema, or other cutaneous diseases ; also in patients of a neuropathic and hysterical temperament, and in those suffering from valvular disease of the heart. Hyperæmia may also be due to the action of heat or cold. The application of poultices may also produce an hyperæmic condition and lead to the formation of small abscesses. As to treatment, the cause should be removed, if possible, by constitutional measures. Locally, the lead and opium wash is to be recommended.

**DERMATITIS.**

Inflammation of the skin of the auricle may be due to the sting of insects, the effects of heat or cold, or to blows, falls, piercing the ears for ear-rings, and mechanical irritation and scalding. The inflammation may be very slight, or severe enough to lead to gangrene. In the early stage antiphlogistic treatment should be employed by applications of cooling lotions.

**ERYSIPELAS.**

According to some writers, erysipelas affecting the auricle may occur as a primary or idiopathic disease from cold or other causes, but more frequently it is due to an extension of the inflammation from the surrounding parts. Leech-bites sometimes cause erysipelatous inflammation, as well as injuries to the walls of the external auditory canal, in persons whose general health is impaired. In the light of modern science, it is now generally admitted that erysipelas is due to invasion by Fehleisen's streptococcus erysipelatis.



Two cases<sup>1</sup> of erysipelas of the auricle and face, occurring as a complication of disease of the ear and secondary to it, came under my observation. In one the patient had an acute suppurative otitis media, and two weeks later the antitragus became tender and inflamed. On the following day the entire auricle was involved in an erysipelatous inflammation, and was twice its natural size. The auditory canal was not involved, but the disease extended over the scalp and face. When the disease first appeared the discharge from the ear became scanty. The patient had a chill at first, and the temperature varied from 100.5° to 104.5°. He complained also of dizziness. In the second case erysipelas of the auricle followed an attack of acute suppurative otitis media and furunculosis of the external meatus. The erysipelatous inflammation spread from the tragus of the left ear to the scalp and face, and involved the right ear as well. This patient had a temperature ranging from 102.4° to 104.6°. In both cases the pulse was slow and full, and the general health was below par. In the second case the erysipelas lasted for a week. It is also probable that erysipelas of the pharynx may spread to the face by means of the Eustachian tube, tympanum, and external auditory canal.

As to treatment, I have seen excellent results follow the administration of drop-doses of tincture of aconite and tincture of belladonna. Locally, the liquor plumbi et opii should be applied.

### FROSTBITE.

If the auricle is frozen the ear becomes yellowish-white in color, and in extreme cases, if actually con-

<sup>1</sup> Archives of Otology, 1887, vol. xvi., No. 2.

gealed, it may be brittle. To restore the circulation in the parts, the patient should be placed in a cool room, and friction should be applied, very gently at first, to the auricle with snow, and afterward with cold water. After the re-establishment of the circulation warmer water may be used. In favorable cases the circulation becomes re-established, but the auricle is apt to be sensitive for some time afterward. Where the auricle has been frozen and proper treatment has not been carried out there may result severe inflammation, such as perichondritis, leading ultimately to gangrene. In the latter case amputation becomes necessary. Redness and burning of the auricle resulting from frostbite should be treated with cooling lotions; when chronic, by the local application of iodized collodion. When the skin is excoriated equal parts of zine oxide and borie acid should be dusted over the parts. When ulcerations occur as well as gangrene, general surgical procedures should be adopted.

### **ECZEMA, ACUTE AND CHRONIC.**

Eczema affecting the auricle is very similar to the disease occurring elsewhere, except that the hearing is liable to be affected, especially when the auditory canal and membrana tympani are involved. The varieties are the erythematous, vesicular, pustular, and squamous. The disease may be acute or chronic, although the former is more usual; it may attack all ages and sexes, but is more frequent among children and females. Eczema occurring about the pinna may be idiopathic or secondary to that occurring about the head or face. In the acute idiopathic variety one or both auricles may be attacked, or the disease may be limited to one

side. The auditory canal may or may not be involved. In the acute stage the ears are usually swollen, the seat of much burning and itching, and covered by vesicles or pustules, which may become dry and thus envelop the auricle with unsightly crusts. The auricle, in consequence, becomes deformed and unshapely; the meatus may be closed by the collection of crusts or through swelling of the parts, and, as a result, the hearing

FIG. 40.



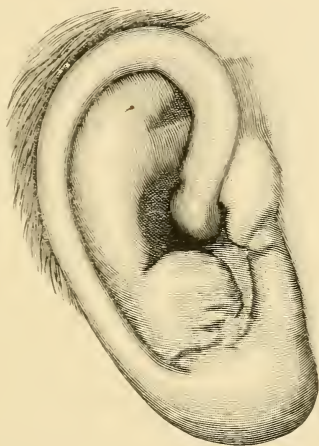

Thickening and deformity of the auricle due to chronic eczema.

becomes impaired, so that a sense of fulness in the ears and tinnitus are often complained of. Painful rhagades may be found behind the ear. In chronic cases the auricle may be considerably thickened, leading to deformity and stenosis of the external meatus (Fig. 40). In children eczema is aggravated by uncleanness, by picking at the ear, by the use of unsuitable head-coverings, by which means the ears are pressed

against the side of the head, thus causing an *eczema intertrigo* through friction of the surfaces. Anything that tends to impair the general health, such as dentition, will act as an exciting cause.

An *artificial eczema* is frequently due to the instillation of improper ear-drops, an excoriating discharge from the ear, the effects of heat and cold, and, especially in children, to pediculi about the head.

In acute *eczema* good results often follow the administration of the fluid extract of *viola tricolor* in x-xx minim doses, especially in young subjects. Particular attention should be paid to the patient's general health. The urine should be examined for albumin or sugar. Diuretics and alkaline waters are required for those of a gouty or rheumatic diathesis. In scrofulous children, cod-liver oil, syrup of the iodide of iron, and the compound syrup of the hypophosphites should be prescribed. In chronic *eczema*, Fowler's solution of arsenic should be administered. Nasopharyngeal catarrh, or middle-ear disease, if it exists, should receive careful treatment, and the condition of the mouth should be noted, to see that there is no dental irritation. As regards local treatment, the officinal zinc ointment will be found all that is required, or the unguentum diachyli of Hebra. The crusts should first be removed, and then the parts well rubbed several times a day with the ointment. When the auditory canal is invaded the crusts and scales should be gently removed with curettes, and then the zinc ointment applied, or, what is better, the canal may be dusted with a powder composed of equal parts of zinc oxide and boric acid. Occasionally it will be necessary to remove the scales from the meatus by syringing; but, if possible, no water

should be used. Should the disease show a tendency to become chronic, especially if there is any thickening, the following ointment will answer well : *Acidi tannici*, ʒj ; *vaselini*, ʒj.—M. In making applications to the external auditory canal, great care should be employed not to injure the *membrana tympani*. Another ointment for a dry and scaly eczema of the external meatus is the following : *Acidi salicylici*, gr. j ; *tr. benzoini*, gtt. ij ; *ung. rosæ*, ʒj.—M.

In such cases benefit will often follow the application of a solution of nitrate of silver, grs. x-xx to water ʒj, or of *acetum cantharidis* ; but in painting the canal with the latter, great care should be exercised not to touch the *membrana tympani*. Ointments containing tar or white precipitate of mercury are occasionally indicated in chronic eczema.

The following skin diseases are also observed at times on the auricle, associated with the same diseases elsewhere on the body—viz., *herpes zoster*, *lupus*, *erythema*, *prurigo contagiosa*, *keloid*, *molluscum fibrosum*, *tinea tonsurans*, for the treatment of which the reader is referred to the standard works on dermatology.

*Ossification of the auricle* as a result of *perichondritis* has been reported, but is of very rare occurrence.

*Deposition of the urates* is noticed occasionally in the auricle of a gouty subject.

### TUMORS OF THE AURICLE.

Under this heading may be mentioned *abscess*, *atheroma*, or *sebaceous cyst*, *fibroma*, *myxofibroma*, *malignant growths*, *dermoid cysts*, *warts*, *papilloma*, *angioma*, *lipoma*, *navus maternus*, *aneurismal dilatation of arteries*, and *cornu cutaneum*.

ATHEROMA, or SEBACEOUS CYST, is due to the blocking of a sebaceous gland and the rapid increase of its contents. It is usually found in the integument just behind the lobule and close to it, or in the lobule itself. The cyst should be removed with its sac entire, if possible. When the sac cannot be dissected out the walls of the cyst should be curetted, so as to remove every trace of the sac as well as any purulent or cheesy matter.

FIBROMA. Cases of fibroma are observed at times, the growth, as a rule, involving the lobule. The disease may affect one or both lobules, and is occasionally due to piercing the ears, and is found quite frequently in the case of negro women. A fibroma is made up of fibrous connective tissue, with an occasional admixture of mucous tissue; it is of a round or globular shape, somewhat movable, and of more or less firm consistency. After total removal the tumor is not apt to recur. I have reported a case of a fibroma<sup>1</sup> affecting the lobule of each auricle in the person of a young lady, aged seventeen, who had had her ears pierced four years previously, and immediately afterward the lobules began to enlarge.

The other growths sometimes noticed in the auricle, and previously mentioned, should be excised, if possible, and treated on general surgical principles. Among the less frequent tumors that are occasionally observed may be mentioned *cyndroma*, or *myxoma cartilagineum*, originating in the cartilaginous meatus, and *enchondroma*, having its origin from the cartilaginous portion of the external auditory canal.

<sup>1</sup> "Tumors of the Auricle," *Annals of Ophthalmology and Otology*, July, 1893, vol. ii., No. 3.

## SYPHILITIC DISEASES.

CHANCRES and GUMMATA have been found on the auricle, but very infrequently.

TUBERCULAR SYPHILIDES on the auricle have been reported, and these may lead to deep ulcerations.

PAPULAR, PUSTULAR, and SQUAMOUS eruptions are observed, but usually in connection with similar eruptions about the scalp and forehead.



## CHAPTER IV.

### DISEASES OF THE EXTERNAL AUDITORY CANAL.

#### MALFORMATIONS.

EXCESSES of development occur among the malformations of the external auditory meatus, such as unusual dilatation and a double condition of the auditory canal. There may be two separate canals, or a blind canal behind the normal one.

Much more frequent, however, are the defects in the formation of the auditory canal, which are usually associated not only with defects of the auricle, but with defects of the middle ear, and frequently with arrest of development of the cranial bones. The canal may be very narrow or absent, with simply a depression where the meatus should exist. The contraction may be bony or membranous, usually the former. The hearing in such cases varies according to the amount of atresia, but even when there is complete occlusion, if the labyrinth is normal on the affected side, there will remain some hearing power.

As to the propriety of operating on such cases, the general opinion is decidedly against any such procedure, unless there is some urgent necessity for the operation, especially if the patient has one good ear. Even when there seems to be every indication that a bony canal exists beneath the integument, the surgeon will often be disappointed if he attempts an operation. When

an operation is performed, a crucial incision should be made through the soft parts down to the bone, and a silver tube should be inserted, to keep the passage open. In such cases there is always difficulty in accomplishing this, as granulations form rapidly and have a tendency *to force* the tube out.

### OTITIS EXTERNA DIFFUSA ACUTA, OR ACUTE DIFFUSE INFLAMMATION OF THE EXTERNAL AUDITORY CANAL.

Acute diffuse inflammation of the external auditory canal may occur as a result of the instillation of improper drops into the ear, and in a case under my observation "St. Jacob's Oil" caused acute inflammation of the external meatus, as well as of the middle ear. Injuries to the canal from scratching it with hair-pins and other such instruments, to relieve itching, frequently cause diffuse inflammation. Sea-bathing is another cause. As an idiopathic disease, I believe this affection to be extremely infrequent, although cases do occur, followed by suppuration, in which the middle ear is not involved. Diffuse inflammation of the external meatus is of common occurrence in cases of middle-ear suppuration, when the discharge is acrid, also in cases of furuncular inflammation of the external auditory canal.

**Symptoms.** In the early stage the *meatus* is greatly congested, especially so about the bony canal and external layer of the drumhead. The cartilaginous portion may in some cases be so swollen that but little of the osseous canal is visible. The external meatus becomes very narrow from the swelling of the tissues, and the dermal layer, being white and sodden from a serous

discharge, peels off, leaving the canal and drumhead extremely red and excoriated. Frequently the dermal layer peels off, and can be removed by syringing in the form of the canal. On microscopical examination of the dermal lining micrococci will be found. After removal of the finger-like tube the canal and drumhead will be found greatly congested and all landmarks of the latter will disappear, so that the boundary between the membrana tympani and canal will be lost.

The *subjective symptoms* are radiating pains, especially when moving the jaw, and when the surgeon makes pressure on the tissues in front of the tragus. In some cases there are tinnitus and dizziness; in others a sense of itching in the canal precedes the inflammation.

The duration of the attack varies from a few days to two weeks, or longer if the disease becomes chronic. The degree of deafness will depend very much on the severity of the inflammation. When the canal is very much narrowed and filled with dermal scales, or the outer layer of the drumhead is swollen, there will be considerable interference with the function of hearing.

Instead of recovery ensuing in due time, there may be several exacerbations, or ulceration may develop on the drumhead, leading to perforation of the membrane from without inward; or ulceration may occur on the osseous canal, and granulations may spring up from the exposed bone. If the disease becomes *chronic*, there is usually a thick, offensive discharge, containing scales of epidermis and pus-cells with micrococci. As the drumhead appears dullish red, difficulty will be experienced in making a differential diagnosis between diffuse inflammation and chronic otitis media purulenta,

especially if there are granulations on the drumhead. There may be granulations and ulcerations on the walls of the canal which may lead to the formation of membranous bands, thus causing atresia of the external meatus.

As a result of chronic diffuse inflammation, there may follow hypertrophy of the cutis or periostitis of the bony meatus, as well as caries and necrosis. In some instances the inflammation may extend to the parotid gland.

**Treatment.** In acute cases in which the inflammation and pain are not severe, a saturated solution of boric acid should be instilled frequently into the ear. When the inflammation is severe, however, the artificial leech should be applied close to the tragus, and drops of a 4 per cent. solution of cocaine should be used, or drops containing liq. Magendie, ʒj; water, ʒj. If the canal becomes very narrow from swelling, free incisions should be made through the skin and periosteum. After the acute symptoms have subsided, especially if there is much discharge, and after removing all pus and scales from the meatus by means of the syringe and curettes, boric acid powder should be insufflated, or a powder containing equal parts of boric acid and zinc oxide. When the disease has become chronic, and especially if there are granulations, alcohol drops (either pure alcohol or diluted one-half with water containing boric acid, grs. xx to ʒj) should be used. In some cases in which granulations arise from bare bone, these should be removed with a sharp spoon and the bone scraped. In other cases the granulations may be cauterized with nitrate of silver fused on the end of a probe, or with chromic acid.

**OTITIS EXTERNA CIRCUMSCRIPTA ACUTA, OR  
ACUTE CIRCUMSCRIBED INFLAMMATION OF THE  
EXTERNAL AUDITORY CANAL, OR FURUNCULOSIS.**

This is quite a common complaint, especially among those who are suffering from impaired health, and it is occasionally observed among diabetic patients. Furuncles, however, are found at times in the case of those who are strong and healthy, but children are usually free from them. Mechanical irritation of any kind may be the exciting cause of a furuncle, such as too frequent syringing, scratching the ear with a hair-pin or some other instrument, to relieve itching of the external meatus. Furuncles may develop during the course of chronic purulent otitis media, or as a result of chronic eczema of the external meatus. There is undoubtedly a micro-organism present to account for the inflammation, most frequently the staphylococcus pyogenes aureus and albus, which, according to Loewenberg, finds its way into the superficial layers or deeper parts of the skin by means of the hair-follicles or glands. The seat of the inflammation is, as a rule, in the cartilaginous portion of the external auditory canal.

**Symptoms.** Pain is a prominent symptom, varying in intensity according as to whether the furuncle is seated in the superficial layer of the cutis or in the deeper parts. The patient usually experiences great pain on moving the jaw and on making slight traction upon the auricle. The pain is generally very severe, and keeps the patient from getting any rest at night. There is usually loss of appetite, and fever may or may not occur. When the drumhead is involved, or when the lumen of the canal is closed by a furuncle,

tinnitus and deafness will be complained of. Another cause of deafness is a blocking up of the meatus with pus and scales. The seat of the furuncle is usually on the anterior inferior wall of the cartilaginous meatus, although there may be several furuncles. When situated on the anterior wall, pain is usually complained of when pressure is made on the tragus. When on the posterior wall, however, there are very often considerable swelling and redness of the tissues over the mastoid process, which is frequently mistaken for mastoid disease if a careful examination of the external auditory canal is not made.

In a case recently seen in consultation, which presented certain symptoms of mastoid disease, the tissues were hard, brawny, and œdematous, not only over the mastoid process, but also in the neck. The cartilaginous canal was slightly red and tender, and its calibre somewhat diminished. No furuncle could be seen. There was some redness of Shrapnell's membrane. The hearing was but slightly affected. The patient was a man, sixty-five years of age, broken down in health, and he had lately had a series of boils on the back of his neck. The hard and brawny tissues behind the auricle were freely incised down to the bone. A few days later a furuncle developed in the cartilaginous portion of the external meatus, proving the case to be one of furunculosis of the external auditory canal.

After from three to five days the furuncle will break down and discharge pus; the more superficial the furuncle the more readily will it discharge into the meatus. Occasionally the furuncular inflammation will subside without bursting. After evacuation of the pus there is usually immediate relief—viz., the pain and other symp-

toms subside. This is not an invariable rule, however, for at times exacerbations occur, and other furuncles follow one another as a result of the invasion of the follicles or glands by the staphylococci. At times there will remain redness of the canal and infiltration of the tissues after the abscess has subsided, and occasionally granulation tissue springs from the opening in the furuncle, which necessitates its removal with the curette or snare.

There is usually no difficulty in making a diagnosis of furunculosis, especially if a probe is used to touch the parts. A polypus is sometimes mistaken for a furuncle, and so is an exostosis, but the latter when touched with a probe will seem hard and bony.

**Treatment.** In the early stage, especially if the pain is severe, the artificial leech should be applied, and in some cases Leiter's coil will be found useful. When the furuncle is deep-seated and very painful, an early and free incision should be made in the abscess, and also in all cases in which fluctuation can be detected, as well as in those in which the abscess has burst spontaneously, but in which the opening is small. After incising the furuncle it is advisable to syringe the external meatus with a 1 : 3000 bichloride solution, and to direct the patient to instil into the ear a warm, saturated boric acid solution frequently during the day. Warm, conical-shaped carbolized poultices incased in gauze sometimes afford great relief.

The patient should be directed to paint the canal with carbolic glycerin (1 : 30), or to instil drops of bichloride or boric acid solution, in order to prevent the bacteria from advancing further. Menthol is frequently used, and also hydrogen peroxide in cases of furunculosis.



Owing to the debilitated and anæmic condition frequently observed among these patients, particular attention should be paid to the general health. When the furuncle first appears it is advisable to give the patient several small doses of calomel, to produce a slight laxative effect. The sulphide of calcium, in one-twentieth to one-tenth grain doses, administered every three hours, has seemed to me to have a most curative effect in many cases. For chlorotic females large doses of iron should be prescribed, and the diet should be a nourishing one. Cod-liver oil and the syrup of the hypophosphites are also useful. After the disappearance of the furuncle the patient will often complain of considerable irritation and itching about the external meatus. To remove this, ointments containing boric acid or white precipitate of mercury should be applied very lightly to the canal.

#### OTITIS EXTERNA HÆMORRHAGICA — HEMORRHAGIC INFLAMMATION OF THE EXTERNAL AUDITORY CANAL.

There seems to be a difference of opinion among otologists as to the significance of hemorrhagic vesicles on the walls of the bony auditory canal. The majority of writers, if they mention the occurrence of these vesicles at all, attach no particular importance to them, considering them for the most part as evidence of middle-ear inflammation. That these vesicles are found in the canal in cases of severe inflammation, no one will deny who has had much experience in the treatment of aural cases. I have likewise seen several cases, which I have reported,<sup>1</sup> in which such effusions of blood

<sup>1</sup> Archives of Otology, 1890, vol. xix., No. 1.

occurred independently of any middle-ear inflammation, and to my mind constitute a hemorrhagic inflammation of the auditory canal. At first there are usually some pain, slight deafness, and tinnitus. On examination there will be found one or more long shaped swellings in the bony canal, usually on its inferior wall and extending to the drumhead on one side and to the cartilaginous meatus on the other. At times a vesicle is seen on the membrana tympani. The vesicle is due to inflammation of the cutis, the dermal layer being raised by the sanguineous fluid. The vesicles are soft when touched with a probe, and are easily punctured. The inflammation, as a rule, reaches its height on the third day, and the duration of the disease is from eight to fourteen days. The walls of the canal become covered with fine white scales. The treatment consists in puncturing the vesicles, evacuating their contents, and, after drying the canal with absorbent cotton on a probe, insufflating powdered boric acid.

#### **OTITIS EXTERNA CROUPOSA—CROUPOUS INFLAMMATION OF THE EXTERNAL AUDITORY CANAL.**

This is a rare disease, in which the meatus and drumhead are covered by a layer of lymph similar to that found in croup occurring in the larynx. It is generally observed as secondary to otitis media or furunculosis of the canal. The exudate is made up of a fine network containing round-cells, nuclei, and epithelium.

**Prognosis.** The prognosis is favorable. The false membrane should be removed by syringing and forceps, and boric acid powder should afterward be blown into the meatus.

## OTITIS EXTERNA DIPHThERITICA—DIPHThERITIC INFLAMMATION OF THE EXTERNAL AUDITORY CANAL.

*Diphtheritic inflammation of the external auditory canal* is most frequently associated with diphtheria of the nasopharynx and middle ear, especially in cases of scarlet fever. Primary diphtheria of the meatus has been described by some writers as developing during an epidemic of that disease in a canal previously excoriated from diffuse inflammation. The exudation, of a dirty-gray color, when removed leaves an excoriated and bleeding surface.

**Prognosis.** The prognosis of diphtheria of the canal alone is apt to be favorable, but diphtheria of the middle ear may lead to serious complications, such as necrosis and loss of ossicles, necrosis of the tympanum and external bony meatus. Great deafness from secondary involvement of the labyrinth may ensue. The glands at the angle of the jaw are frequently enlarged.

**Treatment.** Beside constitutional treatment, including the use of antitoxin, the ear should be frequently syringed with a bichloride solution (1 : 3000), and all scales, etc., removed with forceps. Afterward a powder consisting of equal parts of iodoform and boric acid should be insufflated.

## SYPHILIS OF THE EXTERNAL AUDITORY CANAL.

Syphilitic affections of the canal are generally confined to condylomata, ulcerations, and at times gummata. Condylomata appear like granulations, but are differentiated from them by the existence of syphilitic manifestations on other parts of the body.

Gummata are seldom confined to the external meatus, but attack simultaneously the middle ear. A gumma may lead to deep ulceration and destruction of the concha. Syphilitic nodules make their appearance at times in the meatus and on the drumhead, which may develop into ulcers. If the patient is improperly treated the deep ulceration may lead to stricture of the canal. Beside constitutional treatment, such as the administration of mercury and iodide of potash, the ear should be syringed with a bichloride solution (1 : 3000), and all secretion and scales carefully removed. The lotio nigra, or iodoform powder, should be used. In some cases it will be necessary to cauterize the gummata, if very large, with chromic acid fused on the end of a probe.

#### OTOMYCOSIS—PARASITIC INFLAMMATION OF THE EXTERNAL AUDITORY CANAL.

This is a name given to a parasitic inflammation of the external auditory canal. *Aspergillus niger*, or *nigricans* (see Fig. 41), is the fungus most commonly observed, although there are other varieties—viz., the *aspergillus flavus* and *aspergillus fumigatus*.

**Etiology.** The disease is said to be frequent among the Russians who live in poorly ventilated and damp houses, dampness being favorable to the growth of the fungus. According to some writers, an abnormal secretion in the meatus due to eczema, or a slight discharge in chronic purulent otitis media, favors the growth of the fungus, while others believe that fungous growths are developed after the instillation of oily solutions. Very frequently the cause of the disease cannot be ascertained.

Otomycosis is rarely observed in children or aged persons, but more frequently among the middle-aged, while the poor are more often affected than those in better circumstances.

**Symptoms.** When the superficial layers alone are affected there are but few symptoms, but later, when inflammation occurs, the patient complains of itching

FIG. 41.



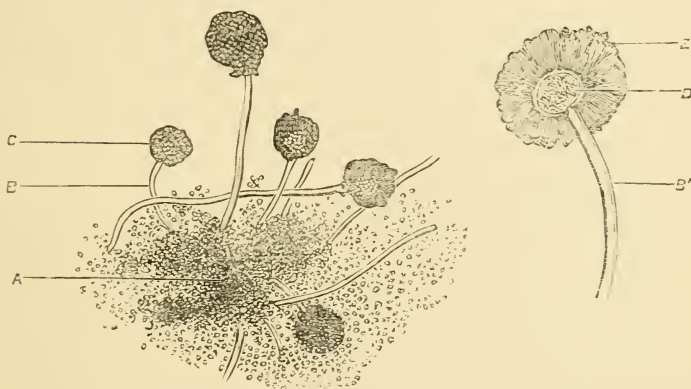

*Aspergillus nigricans.* (POLITZER.)

A. Mycelium covered with numerous fallen spores. B. Hypha. C. Sporangium with ripe spores. B'. Hypha. D. Receptaculum. E. Sterigmata with spores.

and pain, which may be quite sharp in some instances. There are usually some tinnitus and deafness.

**Appearances of the External Meatus.** The canal, especially the bony portion, will be covered with loose scales, which, in the case of the *aspergillus niger* and *fumigatus*, are studded with blackish spots. In cases of *aspergillus flavus* the epithelial scales are covered with mycelium, which appears like a yellowish powder. After removing

the epithelial scales the canal and drumhead are usually found red and swollen. The appearances of the disease are quite characteristic when observed through the speculum; but in order to be sure of a diagnosis a microscopic examination is necessary.

Beside the epithelial scales and network of mycelium, one observes under the microscope cylindrical filaments or fruit-stalks, which are supplied with septa or hyphæ, and which support the fruit-capsule or head of the fungus.

**Prognosis.** The prognosis is favorable when the case is properly treated, but if neglected the disease may continue for a long time, with many relapses, until the fungus becomes exhausted.

**Treatment.** After removal of all scales, etc., from the canal, the ear should be filled with a solution of bichloride of mercury in alcohol (1 : 3000). Absolute alcohol should be used if it does not cause too much burning, and should always be instilled warm. Otherwise water should be added to the alcohol. This treatment should be carried out two or three times a day for several days, and occasionally after this for several weeks, in order to be certain of destroying the fungus. Other solutions which are recommended are 2 per cent. alcoholic solution of boric acid or salicylic acid. Some surgeons prefer boric acid powder instead of an alcoholic solution.

### POLYPI.

Granulations and polypi are found at times in the external auditory meatus, as a result usually of furuncles or of caries or necrosis of the bony walls. For the treatment of such cases, the reader is referred to the chapter on Polypi of the Middle Ear.

### ECZEMA, ACUTE AND CHRONIC.

Eczema of the auricle has been already described, and the reader is referred to that chapter for treatment of the disease affecting the external meatus. Reference has also been made in the same chapter to herpes zoster, lupus, and other skin affections involving the auricle.

In herpes zoster the vesicles may be found not only on the posterior surface of the auricle, and especially the lobule and the parts in front of the tragus, but also on the anterior superior wall of the external meatus. Vesicles have also been found on the membrana tympani.

### SEBORRHŒA.

A seborrhœal condition of the auditory canal is observed at times, when it is apt to be associated with a seborrhœa of the face and scalp. It gives rise to more or less itching, deafness, and tinnitus, especially if the external meatus contains moist scales and seborrhœal fluid. After the scales have been removed the best results will be obtained from the insufflation of boric acid or of boric acid and zinc oxide powder. In some cases ointments containing ammoniated mercury, or the red oxide, are to be preferred, while especial attention should be paid to the patient's general health.

### SEBACEOUS TUMORS.

These tumors are found in the external auditory canal, and should be treated in the same manner as those in the auricle. *Epithelioma* at times attacks the external meatus primarily, but is more apt to spread to the canal from the auricle or face.



### CERUMEN INSPISSATUM, OR INSPISSATED CERUMEN.

Inspissated cerumen is a frequent cause of deafness, and when found in one ear it is very apt to be present in the other one as well, so that it is always wise to examine both canals. Cerumen may remain in the canal for years, and in consequence become as hard as bone. The cause of the accumulation seems to be due, in some instances, to a scaly condition of the walls of the canal, which prevents the cerumen from escaping as it should do. Once it begins to accumulate a plug is rapidly formed. In other cases there seems to be an overabundant secretion of cerumen, especially in persons affected with acne and seborrhœa of the face. Anything which prevents the cerumen from coming out of the orifice, such as atresia of the canal, constriction from swollen tissues or bony growths, or numerous hairs about the tragus, will act as a cause. Another cause is due to the fact that patients frequently try to cleanse the ear by pouring soap and water into the canal, and then attempt to dry the ear with the end of a towel, thus pushing the cerumen further in.

**Symptoms.** Cerumen in large quantities may be present in the external meatus for a considerable period without causing any inconvenience, as long as it does not rest against the drumhead, and provided there is a passage for the transmission of the waves of sound to the membrana. When the canal is closed or the plug falls against the membrana tympani, the patient will then complain of a sense of fulness and deafness. Other symptoms are autophony, or a hollow sound to one's voice like "talking into a barrel;" occasionally, giddi-

ness and vertigo, and hallucinations of hearing. Epileptic attacks have been caused by the presence of hardened cerumen in the auditory canal. When the plug is very large, it may irritate the walls of the canal and give rise to more or less pain. In aged persons the external meatus becomes flattened, so that the cerumen is more likely to accumulate. If cerumen collects and forms a plug it is very likely to recur.

*Laminated epithelial plugs*, or *keratosis obturans*, may be a cause of deafness in some cases, the plugs being due to a gradual collection and accretion of epithelial laminae derived from the external auditory canal. They give rise to the same symptoms as inspissated cerumen.

**Diagnosis.** Frequently a diagnosis can be made with the eye if the auricle is pulled upward and backward. After introducing a speculum, with light reflected from the head-mirror, yellowish or brownish masses will be seen, and by touching the same with a probe a diagnosis of cerumen or epithelial plug can usually be made. Sometimes an error in diagnosis is made where there are numerous stiff hairs in the canal covered with cerumen. It is necessary to push the speculum beyond these hairs. Again, the speculum may be directed against a layer of cerumen on the wall of the canal, or a wad of cotton, or a foreign body may be smeared over with cerumen and be mistaken for a plug, or the canal may be filled with dry cholesteatomatous masses, or dried blood. Tests made with tuning-forks will show increased bone conduction on the affected side, unless the inner ear is affected.

**Prognosis.** When the deafness has come on suddenly, complete restoration of hearing will usually result after removal of the cerumen. One should be

guarded in expressing an opinion, however, before removing the plug, for the case may be complicated by adhesive catarrh or labyrinthine disease.

**Treatment.** When the cerumen or laminated epithelial plug is hard, it should be softened by the instillation of the following drops: Sodæ bicarb., gr. xxv; glycerin., ʒj; aquæ, ʒj. The drops should be allowed to remain in the canal for fifteen minutes before syringing. Frequently the plug is so hard that it is necessary for the patient to use these drops three or four times a day

FIG. 42.



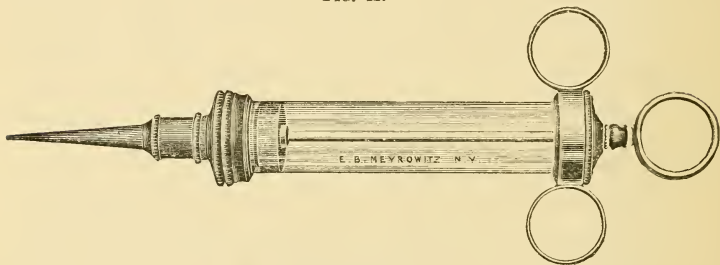

Author's ear syringe.

for several days before the mass can be removed with the syringe. A syringe and warm water (containing in solution a teaspoonful of bicarbonate of soda to the pint) are the best means of removing cerumen. A convenient syringe is the one represented in Fig. 42, and is made of glass, with hard rubber attachments and metallic rings. The hard rubber at each end can be unscrewed and the glass barrel can be kept very clean. The syringe holds about two ounces. The point of the syringe is quite small, to enable the surgeon to direct the stream of water between the wall of the canal and the plug. This is not a safe syringe to place in the hands of the

patient. The soft rubber bulb is generally recommended for patients, or the hard rubber syringe with a large tip.

Before using the syringe, the surgeon should be sure of good illumination, and should direct the stream of

FIG. 43.



water between the plug and the canal at different points, in order to have the return current force the obstruction outward. The ordinary pus basin (see Fig. 43), held against the neck and just below the auricle, makes an excellent basin with which to catch the return flow from the meatus, or the vessel (see Fig. 44) especially

FIG. 44.



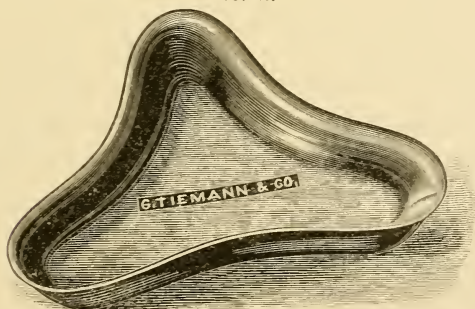

devised for the purpose. A graduated glass vessel, containing a solution of bicarbonate of soda, should be used for holding the clean water, and under no circumstances should the same vessel be used for both pur-

poses. Very little force should be employed in syringing the ear, for fear not only of doing damage to the drumhead, but also on account of the danger of causing vertigo or faintness in the patient. The surgeon should also inspect the ear from time to time, and frequently it will be necessary to remove the plug with curette forceps (Fig. 23) or with blunt curettes, of which there are three sizes. The syringe should always be used, if possible, and only in skilled hands and under good illumination from a head-mirror should curettes or other instruments be employed. After the cerumen has been removed the canal should be carefully dried with absorbent cotton on a cotton-holder, made of aluminium (Fig. 25) with a roughened end, and afterward the ear should be inflated by Politzer's method, as the drum-head will usually be found more or less retracted. Then a piece of absorbent cotton should be inserted in the meatus and worn for the rest of the day. In some cases the walls of the canal may be found excoriated, and in such it will be necessary, after drying the canal, to insufflate some of the boric acid and zinc oxide powder (equal parts). When the plug consists for the most part of layers of epithelium, frequent syringing will often be insufficient, so that it will be necessary to use forceps.

### FOREIGN BODIES.

Foreign bodies found in the external meatus are of every shape and variety. There are :

1. Those that are animate—consisting of various insects—viz., fleas, bed-bugs, cockroaches, etc.

2. Those that are inanimate, such as wads of cotton, pieces of paper, ends of slate-pencils, fruit-kernels, beads, cherry-stones, etc.

3. Those that are liable to swell and become enlarged, as beans, onions, kernels of wheat, etc.

Foreign bodies that do not swell and which do not cause irritation or inflammation of the canal may remain *in situ* for many years without causing any discomfort. Children are much more apt to put foreign bodies in their ears than adults.

**Symptoms.** There is usually more or less disturbance of hearing to almost complete deafness, depending on the size, shape, and position of the foreign body. There may be a sensation of pressure or tension and subjective noises, accompanied by more or less pain, according to the irritation and inflammation of the canal, drum membrane, or middle ear. The most serious symptoms often arise from unskilful attempts at removal of foreign bodies, when the auditory canal is lacerated and the drumhead is injured, and severe inflammation results. There may be certain reflex phenomena, such as pain in the head, vertigo, dizziness, vomiting, and coughing. In one case reported, a persistent cough with vomiting was caused by the pressure of two beans in the auditory canal, while in rare instances attacks of epilepsy have been reported as cured after the removal of foreign bodies.

**Prognosis.** The prognosis is usually favorable except in cases in which attempts on the part of an ignorant person have resulted in serious injury to the canal, drumhead, and middle ear; or in which the foreign body has become wedged in the deeper parts of the canal or middle ear, and severe inflammation has followed; or in which the pus has not found an outlet, and brain complications have developed.

**Treatment.** In regard to treatment much depends on the nature of the foreign body, whether impacted or



not, the length of time that it has been in the ear, and the amount of irritation and inflammation of the parts. The first and most important step for the surgeon is to examine the ear with a speculum and good illumination, and determine for himself, and not rely on the patient's statement as to the presence of a foreign body in the ear, for I have seen serious harm done when this precaution had been neglected and instruments had been unskilfully used. When this unfortunate accident has happened, it will be necessary at first to reduce the inflammation before attempting the extraction of the foreign body. When, however, there is but little, if any, swelling or inflammation of the canal, and the foreign substance is not wedged in, the syringe and warm water are usually all that are necessary to remove the foreign body. The auricle should be drawn backward and upward, while the stream of water is directed between the foreign body and the wall of the canal, and it is well at the same time to incline the patient's head toward the affected side. Some writers advise that the patient be placed in the recumbent position, so that the head will hang somewhat over the end of the table, and in this way the upper posterior wall of the auditory canal will be below the membrana tympani, and thus form with it an inclined plane.

In the case of foreign bodies likely to swell, oil or glycerin should be poured into the canal, and the ear should then be syringed, or after syringing with water the enlargement of the foreign body can be prevented by immediately pouring alcohol into the ear. When the drumhead is perforated or the foreign body has been forced into the middle ear, some writers advise inflation of the ear to assist in the removal of the object.



When an insect has gotten into the ear, it is best to kill it first by instillations of oil, when it can usually be removed by syringing or by means of forceps. Occasionally a very small insect will enter the ear and give great annoyance to the patient, while it may escape the observation of the surgeon. In such cases it is always well to syringe the ear.

When the patient comes for advice, and on examination it is found that the canal has been lacerated by attempts made at extraction, and especially if the foreign body cannot be seen, it is always best to allay the inflammation, if possible, before proceeding to any operation. If serious symptoms develop, such as severe pain and meningeal irritation, the surgeon must decide as to the propriety of an immediate operation. In such cases, where the syringe has failed, it will be necessary to resort to instruments, of which all sizes and shapes have been devised, viz., forceps, blunt and sharp hooks, curettes, loops of wire, scoops, etc. No one instrument is suitable for all cases. It is necessary at times to anæsthetize the patient before resorting to the use of instruments, especially when the body has become wedged in the deeper portions of the canal, and in the case of small children. The forceps shown in Fig. 24 and Fig. 45 are excellent ones. In using them, however, great care should be exercised not to push the foreign body further inward, if it cannot be grasped at once. A bent probe or a curette can frequently be passed around the foreign substance.

An old method of removing foreign bodies, which has been revived, consists in dipping the point of a camel's-hair brush into a solution of glue and touching with it the foreign body, which has previously been

dried, and leaving it there until the brush sticks, and then withdrawing it with the foreign body attached. This method is best adapted to round, smooth substances and to those liable to swell, and also to those cases in which there is no discharge from the meatus, which would prevent the glue from drying. When the membrana tympani is perforated, injections of warm water through the Eustachian tube by means of the catheter

FIG. 45.



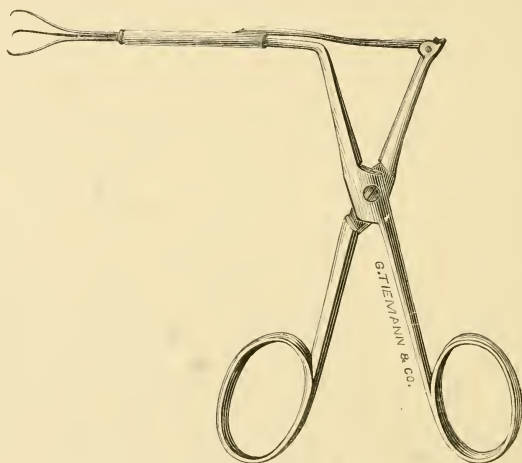

Allen's foreign-body forceps.

will sometimes dislodge a deeply impacted foreign body. The galvano-cautery has been used to divide a foreign body piecemeal, which has become wedged in, before attempting to remove it. Occasionally it becomes necessary to detach the auricle and posterior wall of the cartilaginous canal by making an incision behind the pinna close to the canal, when the foreign body has become impacted in the bony auditory canal or has

been forced into the middle ear. This procedure allows the surgeon much more space for the use of instruments.

Nothing but the syringe and warm water should ever be used by the surgeon, in the case of a foreign body in the ear, unless he understands thoroughly the use of the speculum and head-mirror and has had great experience in the treatment of aural patients.

### **INGROWING HAIRS.**

Hairs from the auditory meatus at times are so thick and long that they may interfere with the hearing, or they may even rest against the drumhead, giving rise to noises in the ear, especially when the patient moves his jaw. Epilation is required in extreme cases.

### **HEMORRHAGE FROM THE EAR.**

Hemorrhage from the ear, beside being due to direct injuries from foreign bodies, may be caused by fracture of the bony canal following a blow on the jaw. Bleeding from the ear, or vicarious menstruation, sometimes occurs in females during the menstrual period.

### **EAR-COUGH.**

This phenomenon is noticed frequently in patients when examination is made of the ear by the introduction of a speculum. Foreign bodies and impacted cerumen in the external meatus have been known to cause severe attacks of coughing. The explanation is that the cough, reflex in character, is due to irritation of the auricular branch of the pneumogastric (which latter supplies the auditory canal).

## ADHESIONS AND CONTRACTIONS OF THE MEATUS —EXOSTOSIS.

Swelling and infiltration of the lining membrane of the external meatus may occur during the course of chronic suppurative otitis media, and in some cases of inflammation of the external auditory canal, and thus lead to contraction of the external meatus. During the course of long-standing suppuration from the middle ear in cases due to diphtheria or syphilis, or to injuries of the canal from instruments or chemicals, cicatricial strictures may result, and give rise to alarming cerebral symptoms, if operative procedures are not immediately undertaken, so that pent-up secretions may escape. When the contraction is due simply to hypertrophy of the tissues from inflammatory infiltration, much may be accomplished by treatment. Attention should first be directed to the cure of the chronic otorrhœa if present, and the infiltration of the tissues will often subside from the use of ointments containing mercury. In the case of strictures, some are circular or annular in shape, and the opening, being as small as a pin's head, may be mistaken by the inexperienced for a perforation in the drumhead. The contraction may in other cases extend from the bony canal to the external orifice of the meatus. Bony strictures are also observed, which are due to periosteal ossification of the walls of the external meatus or to *hyperostoses*. Osseous strictures are often associated with caries and necrosis of the temporal bone, and develop after sequestra have been removed. The deafness in these cases will depend altogether on the condition of the middle ear, and also on the amount of secretion or epithelial scales that are contained behind the stric-

ture. In making a diagnosis of stricture, a careful examination should be made with the probe, to ascertain as to whether it is due to membrane or to bone.

**Treatment.** The most important point in the treatment should be the cure of any otorrhœa or inflammation of the external auditory canal. If the inflammatory hypertrophy does not diminish under such treatment, the contracted parts can be dilated by inserting plugs of absorbent cotton soaked in a carbolic acid or boric acid solution, great care being taken not to leave them in too long at a time, as secretions are apt to be retained behind them. An annular stricture should be excised and further dilated by the use of cotton plugs or the insertion of sponge-tents. If these means fail, laminaria tents are sometimes employed, but as a rule they are too painful. I have in some cases inserted rubber tubing, through which a quill toothpick had been passed, the idea being to prevent collapse of the rubber tube, and thus allow the pus to escape, and at the same time to exert continual pressure against the walls of the external meatus. In all cases in which there is suppuration, as in chronic otorrhœa, the pus should be carefully removed by syringing with a bichloride or boric acid solution before inserting the tube. Hard rubber and silver tubes are also used for the same purpose. When the stricture is osseous very little can be accomplished in the way of dilating the canal except by operation. The latter should never be undertaken unless pus or some other secretion is prevented from escaping, or where there is extensive caries or necrosis. In such cases the auricle should be displaced forward and the lining of the posterior wall of the canal dissected away, to give a good view of the seat of the operation.

Beside *hyperostoses*, already mentioned, *exostoses* are found in the canal. These are new formations of bone, and their structure may be very dense, like ivory, or spongy, or even hollow. They may have very broad bases or be pedunculated, and may exist singly in one or both ears, or may be multiple. I have seen cases in which there were many white nodules situated on the walls of the external auditory canal and close to Shrapnell's membrane. Exostoses may be due to chronic periosteal inflammation of the bony canal as a result of fracture, or may result from chronic suppurative otitis media. Polypi and new cartilaginous growths occasionally ossify. Syphilis, gout, and rheumatism are mentioned as causes of these bony tumors, but, according to my experience, sea-bathing plays a much more important rôle.

**Diagnosis.** By means of the probe the diagnosis can usually be made, as the tumor will be found hard and resisting, and frequently very tender to the touch.

**Treatment.** When the exostoses are small and do not interfere with the hearing-power, and do not prevent the escape of cerumen and other secretion, no operative measures are usually required. A pedunculated growth can easily be removed with the chisel and mallet, but an exostosis with a broad base, of compact tissue, is not easily excised.

When it becomes necessary to operate because great deafness has resulted, or because alarming symptoms have ensued from retention of pus, the auricle should first be displaced forward and the tumor removed by means of the mallet and chisel or gouge, or by the burr, which can be rotated by a motor. The most thorough aseptic precautions should be followed and all instruments thoroughly sterilized.

After the removal of an exostosis the hemorrhage should first be controlled, and then the canal should be filled with a strip of iodoform or boric acid gauze.

The use of mercury and iodide of potash is indicated in all cases in which there is a history of syphilis. Some surgeons recommend painting the exostosis with tincture of iodine, but such treatment is of little if any avail, while there is great danger of causing a severe inflammation of the external auditory canal from its application.



## CHAPTER V.

### DISEASES AND INJURIES OF THE DRUMHEAD AND MIDDLE EAR.

#### MYRINGITIS, ACUTE AND CHRONIC.

THIS as a disease *per se* is denied by many otologists who claim that the middle ear is involved at the same time. In the acute stage the drumhead will be found congested in part only or in its whole extent. In the later stage there is apt to be an effusion of serum in the dermal layer as well as slight effusions of blood, while small vesicles, filled with serum, often develop. As a rule, the dermal layer alone is involved; but in severe inflammation, abscesses sometimes form in the deeper layers of the drumhead, when it becomes much more difficult to distinguish this form of inflammation from acute otitis media.

**Symptoms.** Pain, usually moderate in character, is complained of, although it may be sharp and stinging in severe cases. Other symptoms are a pulsating noise and more or less tinnitus. The disturbance in hearing is usually much less than in cases of acute otitis media, and one is justified in making a diagnosis of acute myringitis when, in spite of more or less swelling or bulging of the membrane, the hearing distance is not materially affected. Frequently, however, the two diseases are associated, or a case beginning as an inflammation of the drumhead is followed by acute otitis media, so that

in many instances it becomes difficult to separate the two. The duration of the disease is usually about four or five days. After the vesicles have burst, the membrana assumes a macerated appearance and the dermal layer peels off, leaving a congested drumhead. In the chronic form there is more or less suppuration, with the formation of granulations or ulcerations on the drumhead, if the disease has run a protracted course.

**Treatment.** In severe cases the artificial leech should be applied, while in the mild form of this inflammation the vesicles burst and recovery generally follows in a few days. The insufflation of boric acid powder is indicated in the latter cases. In the chronic form boric acid alone or combined with zinc oxide (equal parts) should be insufflated, or drops should be instilled, containing zinc sulphate, copper sulphate, or lead acetate, in the proportion of four grains to the ounce. Granulations should be cauterized with nitrate of silver fused on the end of a probe.

### INJURIES OF THE MEMBRANA TYMPANI.

Injuries of the drumhead are usually caused (1) by the introduction of a foreign body, (2) by a blow or explosion producing a sudden condensation of air in the external meatus or tympanum, or (3) by a fracture of the cranial bones, thus involving the drumhead.

Diving, sea-bathing, boxing the ears, the discharge of cannon, and gunshot wounds are frequent causes of rupture; also violent paroxysms of coughing, vomiting, and sneezing. Again, ruptures are often met with when patients have tried to clean the ears with toothpicks and hair-pins, and have pushed them in too far, so that these and other unskilful attempts at the removal of

foreign bodies often cause serious trouble. Rupture of the drumhead has been known to follow a too violent inflation of the ear by Politzer's method, and the exhaustion of the air from the external meatus by the use of Siegle's otoscope when attached to a force-pump. In the cases where rupture occurs from the sudden condensation or rarefaction of air, it will generally be found, on examination, that catarrhal changes have taken place in the membrana tympani, and there is more or less obstruction to the entrance of air through the Eustachian tube.

In direct injuries the point of rupture is most frequently observed in the anterior half of the drumhead, and the size and shape of the rupture or perforation depend to a great extent on the nature of the instrument used. A sharp-pointed instrument is apt to cause a wound somewhat round (see Plate II., Fig. B), with the edges covered by dark red blood, and frequently there is more or less blood in the canal with laceration of the meatus. Inflammation of the middle ear, followed by suppuration, may result from direct injuries. The shape of the rupture produced by indirect violence is, as a rule, gaping, so that the inner wall of the tympanum will be seen. (See Plate II., Fig. C.) This wall will appear reddish-yellow in color, in direct contrast to the bright red hue observed in cases of acute or chronic otitis media. The most frequent seat of the rupture is in the posterior half of the membrana, and the shape of the perforation is usually round or oval, with the long axis of the oval running parallel with the direction of the radiating fibres. There is, as a general rule, but one rupture. When the rupture is due to a fall or blow there may occur at the same time concus-

# PLATE II

1.—Normal Myringotomy Tympanum—p. 142.

2.—Tympanum in advanced stage of inflammation. Congestion of the middle ear and drumhead. Angle of reflection is 34°—p. 142.

3.—Rupture of drumhead due to indurated violence—p. 142.

4.—Acute inflammation of the middle ear. Tympanum in advanced stage of inflammation. Angle of reflection is 34°—p. 142.

5.—Chronic inflammation of the middle ear. Tympanum in advanced stage of inflammation. Angle of reflection is 34°—p. 142.

6.—Acute inflammation of the middle ear. Tympanum in advanced stage of inflammation. Angle of reflection is 34°—p. 142.

7.—Acute catarrh or purulent otitis media. Stage of resolution. Membrana tympani gradually assuming a grayish appearance. Tenuous vessels extending from the periphery to the center of the drumhead—p. 142.

8.—Chronic catarrh of the middle ear. Great enlargement of drumhead with a small, rounded center in which is posterior pole of the malleus—p. 142.

9.—Chronic catarrh of the middle ear. Large, flattened, oval membrane covering the middle ear—p. 142.

## PLATE II.

*A.*—Normal Membrana Tympani.—p. 76.

*B.*—Injury to drumhead from a sharp-pointed instrument. Congestion in Shrapnell's membrane and along the handle of the malleus.—p. 142.

*C.*—Rupture of drumhead due to indirect violence.—p. 142.

*D.*—Acute catarrhal otitis media. Hyperæmic appearance of the membrana tympani in the early stage.—p. 149.

*E.*—Sero-mucous catarrh of the middle ear. Fluid in tympanum seen through transparent membrana tympani.—p. 153.

*F.*—Acute purulent otitis media. Deeply congested membrana tympani. Perforation in the lower anterior quadrant.—p. 158.

*G.*—Acute catarrhal or purulent otitis media. Stage of resolution. Membrana tympani gradually assuming a grayish appearance. Tortuous vessels extending from the periphery to the handle of the malleus.—pp. 149 and 161.

*H.*—Chronic catarrhal otitis media. Great retraction of drumhead, with a chalky deposit, crescentic in shape, in posterior portion.—p. 212.

*K.*—Chronic purulent otitis media. Large perforation. Handle of malleus resting against the inner tympanic wall.—p. 242.

PLATE II.



*A*



*B*



*C*



*D*



*E*



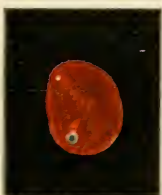

*F*



*G*



*H*



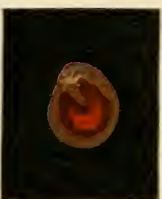

*I*





sion of the labyrinth, with marked deafness, and it is in such cases, as well as in those in which suppurative inflammation of the middle ear has developed, that permanent disturbances of hearing frequently remain after the perforation has healed.

Beside the causes already mentioned, a case<sup>1</sup> has been reported of injury to the membrana tympani from a twig. The patient was walking through the woods when a twig of a branch penetrated the right auditory canal, rupturing the drumhead. In another patient the injury to the ear was due to a pistol-shot wound. The most serious cases are those in which there is concussion of the labyrinth from a fall or blow, and the prognosis in such instances must always be grave, and on account of their medico-legal significance become of great interest to the aural surgeon, who is frequently asked to give expert testimony in court as to the diagnosis and prognosis of such accidents. In order for the surgeon to express an opinion as to whether the rupture is of traumatic origin, it is absolutely essential that the drumhead be inspected immediately after the supposed injury. Just after an injury to the drumhead from a sharp-pointed instrument, as previously mentioned, the edges will be covered with dark red coagulated blood, and if the rupture is large the middle-ear wall will appear yellowish-red. If suppuration has already occurred, it is impossible to make a diagnosis of traumatic rupture. Usually when the perforation has been due to disease of the middle ear, even when of large size, the air gives a sharp hissing sound when forced through the Eustachian tube by the Valsalvian or Politzer methods, while in

<sup>1</sup> Bacon: Transactions of American Otological Society, 1888.

a normal ear which has been ruptured through traumatism, the escaping air gives a broad, deep-breathing sound. Injuries to the drumhead from sharp instruments, as a rule, heal rapidly, if inflammation of the middle ear does not follow.

If suppurative inflammation occurs the disease may become chronic and lead to complications, or the drumhead may be thickened and adhesions take place, or there may be concussion of the labyrinth with or without rupture of the drumhead. In all such cases permanent disturbances of hearing may remain. In cases in which deafness results from a blow or fall, and the drumhead and external meatus appear normal, while there is loss of bone conduction, as shown by the tuning-fork, the surgeon should be very guarded in expressing an opinion as to the cause of the deafness, for in such instances much depends on the answers given by the patient, who may be a malingerer. Tuning-fork tests show that the bone conduction is much diminished or even lost in labyrinthine disease, while the patient is apt to complain of subjective noises, giddiness, deafness, and a dull feeling in the head.

A case<sup>1</sup> has been reported in which a suit was brought for damages on account of an alleged blow on the ear. In this instance the boy was a catarrhal subject, and the hearing was as much affected on one side as on the other.

**Treatment.** It is most important that the instillation of drops and syringing the ear should be carefully avoided in all cases of simple rupture. The patient should be kept quiet and placed on a low diet for a few days, and a piece of absorbent cotton should be inserted

<sup>1</sup> Bacon : New York Medical Journal, December 12, 1888.

in the meatus. When inflammation of the membrana occurs the artificial leech should be applied in front of the tragus (see Treatment of Acute Otitis Media), and, if followed by suppuration, the same treatment should be followed as that indicated for acute suppurative otitis media. When concussion of the labyrinth has occurred, permanent disturbances of hearing and tinnitus will occasionally remain in spite of all treatment. In some cases, nerve tonics containing strychnia sulphate are indicated. Others improve under the administration of iodide of potash and hypodermic injections of pilocarpine. The constant electric current is beneficial in other instances.

A rare form of injury to the drumhead is *fracture of the handle of the malleus*. The lesion may be due to a fall or to a direct injury to the membrana tympani. It is possible to make a diagnosis of this condition if the surgeon can discover a false point of motion in the long handle while the patient inflates the ear by the Valsalvian method.

### OTITIS MEDIA ACUTA, OR ACUTE INFLAMMATION OF THE MIDDLE EAR.

Acute inflammation of the middle ear may be either catarrhal or purulent. Very frequently, however, one disease runs into the other, so that it is extremely difficult in some cases to make any distinction.

### OTITIS MEDIA CATARRHALIS ACUTA, OR ACUTE CATARRHAL INFLAMMATION OF THE MIDDLE EAR.

There are in the first stage considerable hyperæmia and swelling of the lining membrane of the tympanic cavity and of that covering the ossicles and inner sur-

face of the drumhead. There is probably a more or less hyperæmic condition of the lining membrane of the mastoid cells in many, if not all, cases of this disease. After the acute stage there follows more or less exudation of serum and exudation cells. In severe cases there may be ecchymoses. The epithelium lining the middle-ear cavity peels off and becomes macerated. Thick mucus, pus-cells, and numerous red blood-corpuscles are found in the tympanum. In some instances the mucus is very tenacious and stringy, while in others there is a preponderance of pus-cells. This affection is what is commonly called "earache" in children, and some children are especially liable to frequent attacks. It is more often observed during the spring and winter months, when sudden changes in temperature are apt to occur.

**Causation.** This disease most frequently follows a pharyngitis or "cold in the head," or it may be due to long exposure to wet or cold, or sea-bathing; or it may be a complication of the acute infectious diseases, such as measles, scarlatina, whooping-cough, or pneumonia, bronchitis, tuberculosis, puerperal fever, cerebro-spinal meningitis, and syphilis. Another cause is the use of the nasal douche, by means of which water entering the Eustachian tube sets up an acute inflammation. In many instances the same accident follows the pernicious practice of "sniffing up" salt and water for the relief of nasal catarrh.

Teething children are liable to attacks of catarrhal otitis media, which frequently develops into the purulent form with perforation of the drumhead.

Sea-bathing is one of the causes of this disease as well as nasopharyngeal catarrh, or it may be due to the presence of adenoid growths and enlarged tonsils. In sea-

bathing there is a liability that water filling the external meatus may cause an inflammation of the canal or middle ear, while, on the other hand, an acute otitis media may result from water entering the middle ear through the Eustachian tube. Parents should always forbid children to "duck" the head or to dive while bathing, and should always insist that they wear in the ear a piece of non-absorbent cotton-wool.

**Symptoms.** There is a dull feeling or fulness about the ear, or the pain may be sharp and stinging in character and quite severe at night. Infants are liable to scream and to put the hand to the side of the head. Headache is sometimes complained of. The pain frequently radiates about the ear and side of the head, and shoots toward the teeth, and the patient may complain of pain on opening the mouth and when pressure is made just below the lobule. In children, more especially, this form of disease is accompanied by fever, while in rare instances delirium and convulsions are observed. In infants meningitis is sometimes suspected until an examination of the ear reveals the cause of the disease. The pain, though much less severe in acute catarrhal than in acute purulent otitis media, is due to the severity of the inflammation itself, to the pressure exerted on the drumhead by the exudation, or to great retraction of the drumhead.

The Eustachian tube being constricted, the air does not enter the tympanic cavity, but becomes absorbed, so that the atmospheric pressure on the external surface of the drumhead causes considerable retraction and pain.

In the milder cases the pain is of short duration, but in the more severe ones it is apt to continue for several

days, while during convalescence the patient has a feeling of fulness and pressure in the ear.

Tinnitus, or noise in the ear, of a hissing, rushing, singing, or pulsating character, is a source of considerable annoyance to the patient. The deafness in the early stage as well as the tinnitus is due to the intense hyperæmia and to inflammatory exudation. The disturbance in hearing is apt to be more marked during the stage of exudation, but the degree of deafness does not depend so much on the amount as on the seat of the exudation in the middle ear. If both fenestræ in the middle ear are clogged there is apt to be great deafness. A patient frequently complains of autophony—*i. e.*, a muffled sound of his own voice, which is likened to the hollow sound heard when talking with the head in a barrel. Another source of annoyance is the hearing by the patient of the same note double—that is, a tuning-fork when vibrating and held close to each ear will seem a tone or half a tone higher usually on the affected side. This same phenomenon also occurs in labyrinthine disease and in some cases of exostosis.

In children the pain is especially apt to come on during the night, while in the daytime it is not generally so severe. Parents very often attach but little importance to such attacks, and consider that it is not necessary to seek professional advice for a mere earache. Repeated attacks, however, frequently lead to changes in the drumhead and adhesions, and later in life to deafness. There would be far fewer cases of incurable chronic middle-ear catarrh if these children during early life had received proper treatment. The duration of the disease varies from a few days to a week or ten days. There may be several relapses. Much depends



on the general condition of the patient and on the causation.

**Appearances of the Membrana Tympani.** In less severe cases the drumhead appears congested, especially about Shrapnell's membrane and the long handle of the malleus. (See Plate II., Fig. D.) The bony canal may or may not be involved. In severe cases the whole membrane is of a reddish, angry-looking color, and frequently has a gray appearance, on account of the infiltration of the dermal layer. The only landmark, the short process, appears as a red or yellowish-white point. The posterior superior quadrant of the membrane may present a bulging appearance due to inflammatory infiltration. In some cases there may be vesicles and interlamellar abscesses. Bulging and exudation sacs in connection with the tympanic cavity are occasionally observed. In other cases there may be a bulging outward of Shrapnell's membrane or of the posterior inferior quadrant of the membrana vibrans, due to the presence of fluid in the tympanum. The congestion gradually disappears when resolution begins, and the membrana at first assumes a grayish appearance, with small, tortuous vessels running from the periphery toward the handle of the malleus. (See Plate II., Fig. G.) The epidermis peels off from the membrana and bony canal, while the congestion remains longest along the handle of the malleus and in Shrapnell's membrane.

**Treatment.** Acute catarrhal otitis media in children is often due to the presence of enlarged tonsils or of adenoids, so that it is of the greatest importance to make a thorough examination of the nasopharynx in all cases. Usually in young subjects it is impossible to obtain a satisfactory view of the nasopharynx with the



rhinoscopic mirror, a fact which compels the otologist to make a digital examination of this region. With a rubber band on the index finger, to prevent it from being bitten, an examination can readily be made; and, further, while the finger is in the nasopharynx, if adenoid growths are present, and particularly if they are soft and flabby, the surgeon can scrape away some of these tumors with the finger-nail and break them up, so that something can be accomplished at this time. There are many little patients, however, of a nervous temperament whom it is necessary to anæsthetize even when making an examination. In such cases chloroform is to be preferred. (For the further treatment of adenoids, the reader is referred to the chapter on Nasopharyngeal Diseases.) In the first or hyperæmic stage of acute catarrhal otitis media the local abstraction of blood by means of the artificial leech is a valuable method of treatment, and if applied early will often cut short the attack and relieve the pain. The leech should be applied in front of the tragus. (See method of application under Treatment of Acute Purulent Otitis Media.) In children warm water gently poured into the ear will often stop the pain, or the ear may be douched with warm water (containing boric acid, 5j to Oj) every two or three hours. Some surgeons prefer dry heat applied by means of a hot-water bag or a hot bag of salt. In the mild cases the instillation of drops of a saturated boric acid solution will be all that is necessary if careful attention is paid to the condition of the pharynx and nasopharynx.

In children when the Eustachian tube is swollen and the drumhead is very much retracted, a condition of affairs resulting from a nasopharyngeal catarrh, the

treatment should consist in inflation of the middle ear by Politzer's method of catheterization, and the application of astringent sprays to the nasopharynx. After the inflammatory stage has passed, the catheter or Politzer's method should be employed, in order to prevent adhesions, to restore the membrana tympani to its normal position, and to remove any mucus or other fluid from the tympanum. If the disease follows a cold, small doses of calomel should be given, to produce slight catharsis, and aconite should be administered in small and frequently repeated doses. The patient should be kept quiet in the house and given a light diet. Gargles are indicated when necessary, and attention should be paid to the nares as well as the nasopharynx. Instillations of a 4 per cent. solution of cocaine, or of a solution containing liq. Magendie, ʒj; aqua, ʒj, are indicated in some cases. It is always best not to administer opium unless absolutely necessary. Patients who frequently have "colds" should be cautioned against taking large doses of quinine, as deafness is undoubtedly caused by this practice in some instances. Catarrhal subjects should be impressed with the importance of paying strict attention to the general health. They should lead an out-of-door life as much as possible, protect their feet in stormy weather, and should sponge the neck and chest every morning, and follow this up by vigorous rubbing with a coarse towel. Living in overheated rooms is a frequent source of catarrhal disease. If there is bulging of the membrane, suggesting the presence of fluid in the tympanic cavity, the drum-head should be immediately punctured. (See Treatment for Acute Purulent Otitis Media.)

**SUBACUTE CATARRHAL OTITIS MEDIA.**

This is a form of inflammation similar to acute catarrh, except that it is milder in character. There is but little pain and inflammation. The patient is usually subject to frequent attacks, while the tonsils are apt to be enlarged, and the disease is liable to become chronic. This disease is often found among school-children, who formerly were thought to be inattentive. Proper hygienic surroundings, tonics, etc., should be prescribed, and treatment directed to the nares and postnares, in addition to inflation of the middle ear by Politzer's method.

What is commonly called *tubal catarrh* is an inflammation of the Eustachian tube, leading to great retraction of the drumhead. The membrane is usually but slightly congested. As the swelling of the walls of the tube allows but little air to enter the tympanic cavity, the air in the middle ear becomes absorbed, and retraction of the membrana follows. This affection is usually secondary to nasopharyngeal catarrh.

*Seromucous catarrh*, or *hydrops ex vacuo*, is in reality another form of acute catarrhal otitis media. In this affection the faucial end of the Eustachian tube is usually congested and swollen, leading to closure of the tube. Acute inflammation of the nasopharynx is generally the cause of the disease. The drumhead may be slightly congested as well as retracted, and other changes of color will be noticed, depending on the amount of the exudation, the condition of the middle ear, and the transparency of the drumhead. When the tympanic membrane is translucent and there is a seromucous exudation, a line of demarcation between that portion of the middle ear containing air and that containing fluid

will be distinctly seen. The latter portion usually appears greenish-yellow in color and the former darkish-gray. (See Plate II., Fig. E.) When the patient moves his head the line of the fluid will change if it is serum. After inflation of the middle ear, air-bubbles, as rings, will be seen through the membrane if the latter is transparent.

The symptoms generally observed are very slight pain, a sense of fulness or pressure in the ear, tinnitus of an intermittent character, autophony, and a cracking sound in the ear, which latter is probably due to a sudden separation of the walls of the Eustachian tube, and more or less deafness. Tests with the tuning-fork show increased bone conduction on the affected side, unless the labyrinth is involved.

**Prognosis.** The prognosis is generally favorable when the inflammation is due to a cold and the patient's general health is good. The disease in some instances becomes chronic, and may lead to adhesions and deafness.

**Treatment.** When there is fluid in the middle ear, it can sometimes be made to disappear by Politzer's method of inflation or by catheterization. A much more satisfactory method, however, is to puncture the drumhead in its posterior inferior quadrant, and then force the fluid out by inflation or by the use of Siegle's otoscope. Careful attention should be paid to the patient's general health, and treatment directed to the nasopharynx, the nasal passages, and the mouth of the Eustachian tube. Catarrhal patients should be advised to follow the same line of treatment as that recommended in the case of acute catarrhal otitis media. Tonics containing iron and strychnine should be given. Whenever possible, catheterization is preferable to Po-

litzer's inflation. In children, however, and in adults of a nervous temperament, and also in all cases in which there is much inflammation and irritation about the faucial end of the Eustachian tube, Politzer's method should be employed. As to the frequency of inflating the ears, a good rule is to inflate the ear at first every day for several days, then every other day, and less frequently as the condition requires. A method advocated by Politzer, of removing the fluid from the tympanum, is as follows: After the patient has taken a little water in his mouth he is directed to turn his head well forward and somewhat toward the opposite side, a position which causes the pharyngeal orifice of the Eustachian tube to point directly downward. The patient should keep his head in this position for a minute or two, in order to allow the secretion to flow toward the orifice. Air is then forced into the middle ear by Politzer's method. In some instances in which the mucus in the middle ear is tough and stringy, it is necessary, in order to remove the secretion, to make a free incision in the drumhead, and then inject into the tympanic cavity a very weak solution of sodium bicarbonate.

## CHAPTER VI.

### OTITIS MEDIA PURULENTA ACUTA, OR ACUTE PURULENT OTITIS MEDIA.

ACUTE purulent otitis media differs from acute catarrhal otitis media in the greater intensity of the stage of inflammation, and the occurrence of a purulent discharge with perforation of the membrana tympani. In the early stage of the disease there is marked congestion of the tympanic cavity and tympanic end of the Eustachian tube. If the inflammation has extended from the nasopharynx, which is usually the case, the Eustachian tube in its whole extent is more or less congested and swollen. It is probable that the lining membrane of the mastoid cells is likewise congested at the same time in many, if not all, cases of acute purulent otitis media. In some instances there is hyperæmia of the labyrinth with serous exudation. The inflammatory stage is followed by considerable swelling of the lining membrane of the middle ear. The discharge is frequently of a serous character at first, or it may be mucopurulent. Later, however, it becomes decidedly purulent. It may be scanty or very profuse. Acute suppurative otitis media frequently follows the acute catarrhal variety, so that, clinically, the two diseases should be considered as different stages of the same disease—viz., acute otitis media. In cases of tuberculosis there is, as a rule, but little hyperæmia, the mucous

membrane of the middle ear appearing of a pale, red-dish-yellow color, while the discharge or exudation is apt to be thin and watery.

In cases due to *influenza*—and these constitute by far the greatest number—the discharge is at first sero-sanguinolent and very sticky in consistency. In some cases there is more or less blood, and the stage of inflammation is marked by great hyperæmia and swelling of the mucous membrane. These symptoms are so constant that they are very characteristic of *influenza otitis*, while the mastoid cells are very often involved at the same time, and in rare instances the labyrinth is affected.

**Etiology.** Purulent inflammation of the middle ear usually occurs in connection with acute or chronic nasopharyngeal catarrh, and may be due to the same causes that produce acute catarrhal otitis media. Beside the influenza and colds, which are responsible for a great many cases, the exanthematous diseases play a most important rôle in the causation, especially measles and scarlet fever. Other causes are diphtheria, exposure to wet and cold, smallpox, typhus and typhoid fevers, tuberculosis, pneumonia, bronchitis, whooping-cough, syphilis, erysipelas, diabetes, and the puerperal state. Acute suppuration of the middle ear is due at times to operations on the drumhead, such as paracentesis, to blows on the head or ear, or to falls, to the improper use of instruments when attempts are made to extract a foreign body from the external meatus, and to the use of caustic applications. Water occasionally enters the Eustachian tube and middle ear from the nasal douche, and from “sniffing up” salt water and other solutions for the relief of nasal catarrh, and



causes severe inflammation of the middle ear and occasionally of the mastoid cells. During dentition there is apt very frequently to be a purulent discharge, and it is most important in such cases to examine frequently the ears during this period. *Sea-bathing* is another cause of this disease. The drumhead may be ruptured in diving or from the force of a wave striking against the side of the head; or the cold water filling the external meatus may set up an inflammation of the drumhead and later of the middle ear. Frequently, however, I believe that an earache from sea-bathing is due to the fact that water enters the middle ear through the pharynx and Eustachian tube.

Children are more frequently subjects of this disease than adults, and it is observed more often in winter and spring, especially during sudden changes of weather. Children are apt to have both ears affected from scarlatina, measles, or diphtheria.

**Appearances of the Membrana Tympani.** In the first stage of inflammation the drumhead in Shrapnell's membrane is congested, and the hyperæmia extends along the posterior border of the handle of the malleus. The drumhead becomes gradually pinkish in its entire extent, or of a bluish-red and angry appearance, according to the intensity of the inflammation. Ecchymoses or vesicles filled with serum or blood are sometimes observed on the membrana tympani or on the walls of the external meatus. In cases of intense inflammation marked congestion of the bony auditory canal occurs, so that it is difficult to distinguish where the bony wall ends and the drumhead begins. Exudation of serum with swelling of the tissues gives the drumhead a sodden and lustreless appearance. When the epidermis

peels off, the drumhead may be mistaken for a polypus, on account of its smooth, glistening, and red appearance. Bulging of the membrana tympani is observed most frequently in its posterior half, and this may be due to swelling of the tissues or to interlamellar abscesses, or, more frequently, to a collection of fluid in the tympanum. The most frequent seat of the perforation is in the lower anterior or posterior quadrant of the drumhead. It is occasionally, though very infrequently, found in Shrapnell's membrane. When the latter does occur the disease is mostly confined to the attic, exudation of fluid being found about the articulation of the malleus and incus, and in Prussak's space. The appearances of the drumhead in such cases are intense redness in its upper portion, in Shrapnell's membrane, and in the wall of the canal adjacent to it, followed by bulging of the membrana flaccida. If the tissues are not incised at an early date, perforation is apt to result and pus is discharged. The perforation in such cases may heal and the hearing be restored, or adhesions between the ossicles and walls of the tympanum may form and give rise to considerable disturbance of hearing, or the disease may become chronic, when caries of the ossicles is the usual result. In *influenza cases* the drumhead is markedly injected and angry looking, as a rule, and in some cases the perforation has a nipple-shaped projection in the posterior half of the drumhead, out of which the pus escapes with difficulty. Marked pulsation of the fluid will be noticed at this point. In some cases not only the bony canal but the cartilaginous portion is inflamed. Especially is this the case when otitis media results from injuries to the canal and drumhead from the improper use of instruments or caustic

applications. At times the lymphatic glands behind the ear are enlarged. After the discharge has filled the canal the landmarks are not easily made out, so that it becomes necessary to remove the secretion by syringing and by using absorbent cotton on the end of a cotton-holder before the site of the perforation can be discovered. Cases in which the discharge consists largely of stringy mucus are, as a rule, extremely difficult ones to cure.

**Symptoms.** The disease usually commences with intense pain in the ear, of an excruciating and lancinating character, not limited to the ear, but shooting in the direction of the teeth, the neck, and in the occipital, parietal, or temporal regions. The pain is more intense at night than during the daytime. As previously mentioned, perforation may occur without pain in the case of tuberculous subjects. In some persons the pain is not very marked, but such cases are infrequent. The temperature is usually considerably elevated in the case of young children—as high as 105° F. In adults the temperature varies very much, usually from 100° to 102° F. After perforation has occurred the pain, as a rule, becomes much less severe, and at times ceases at once.

In young subjects meningitis is sometimes suspected, on account of a very high temperature, and from the fact that the child puts its hand to the side of the head. In some children the disease is ushered in by a convulsion or severe vomiting. A child that has been screaming with pain, and that has been on the point of a convulsion, will suddenly fall asleep, and the temperature will drop several degrees as soon as perforation has taken place.

Other symptoms complained of are tinnitus, which is described by the patient as being of a roaring, hissing, hammering, or pulsating character. Such noises are probably due to secretion covering the ossicula and fenestræ ovalis and rotunda, or to a hyperæmic condition of the labyrinth, with possibly exudation; giddiness and fulness in the head, and deafness, which may be very slight or well marked, depending on the intensity of the disease, the nature of the secretion, and especially as to whether the labyrinth is implicated or not. After perforation the hearing distance is usually improved. Patients generally hear the watch or acoumeter through the cranial bones. In severe cases of scarlet fever or diphtheria in which the labyrinth is involved, or in which acute earies follows, or in cases of syphilis, this power of hearing the watch or acoumeter will be lost. In Weber's test the vibrations of the tuning-fork are usually perceived better by the affected ear.

**Course and Complications.** Perforation may occur in a few hours, or it may be three or four days or longer before the discharge makes its appearance. Even after perforation has taken place the pain at times is quite severe. In such cases it is probable that the periosteal layer is involved or the mastoid cells implicated.

As a rule, after perforation, all symptoms, such as pain, fulness in the head, and giddiness, are considerably less. The duration of the suppurative stage varies from several days to three weeks, or the disease may become chronic. A cicatrix may or may not mark the seat of the perforation. During the stage of resolution the membrana gradually loses its deep-red color and takes on a grayish-red appearance; the land-

marks gradually reappear—viz., the handle of the malleus and the short process. (See Plate II., Fig. G.) In some cases adhesions form between the ossicula and the tympanic walls, and disturbances of hearing result. Opacities, calcareous deposits, atrophic changes, and thickening of the drumhead are observed in other instances.

Acute purulent otitis media is apt to follow a much more protracted and severe course in those who are debilitated or scrofulous, or who are suffering from one of the exanthematous diseases, diphtheria, bronchitis, etc., than when it occurs in a patient who otherwise is healthy and strong. In cases occurring during the course of scarlatina, diphtheria, measles, and influenza, the inflammation is frequently apt to be of an intense and virulent nature, and unless a free incision is made at an early date in the drumhead, caries of the ossicles and tympanic walls is the result. To emphasize this point, I would refer to a case of scarlet fever that came under my care a few years ago, and in which acute suppurative inflammation of the right ear had already taken place at the time of my first visit. The left ear subsequently became inflamed and painful, when a free incision was made in the drumhead, with the result that the left membrana tympani subsequently healed and the hearing on this side became normal, while in the right ear, in which the perforation had taken place spontaneously, most of the drumhead was destroyed.

Permanent disturbances of hearing occur in cases in which the ossicula are bound down by adhesions, or in which there is an adhesion between the drumhead and middle-ear walls, or in which thickening or atrophic changes or calcareous deposits are observed in the

drumhead. Deafness is often well marked when great destruction of the drumhead and ossicula takes place, and especially when the labyrinth is affected.

Beside caries of the ossicula and walls of the tympanic cavity, as a result of acute suppurative otitis media, other complications that occasionally follow are facial erysipelas, meningitis, pyæmia and septicæmia, thrombosis of the lateral or other sinuses, hemorrhage from the internal jugular vein or carotid artery due to acute caries of the temporal bone, and cerebral and epidural abscesses. I have reported two cases in which erysipelas developed suddenly as a complication of acute purulent otitis media, the disease involving the scalp and face and giving rise to considerable constitutional disturbance. When erysipelas first makes its appearance the discharge from the middle ear becomes much less in quantity or ceases altogether. Erysipelas is undoubtedly due to bacterial invasion of a wound, Fehleisen's micrococcus *erysipelatis*. In both cases referred to the auricle was first affected. I have also reported a case of pyæmia occurring in connection with acute purulent otitis media in which recovery ultimately took place.

That teething is a cause of acute purulent otitis media was clearly demonstrated in the report of a case<sup>1</sup> of a child who came under my observation, and who had very high temperature and symptoms of brain complication. The mastoid antrum was carious, and it was necessary to scrape it with sharp spoons. The disease was undoubtedly due to sympathetic irritation from the cutting of four molar teeth; the child recovered.

<sup>1</sup> Annals of Ophthal. and Otol., January, 1894, vol. iii., No. 1.



When pain persists after the appearance of the discharge, and especially if the temperature is high, such indications generally point to mastoid disease or some other complication.

**Diagnosis.** Before perforation has occurred it is impossible to make a differential diagnosis between acute catarrhal and acute purulent otitis media, as in both diseases the first stage is marked by hyperæmia of the drumhead. As previously mentioned, the hyperæmia is usually more marked and the pain more intense in acute suppurative otitis media. Acute myringitis may be mistaken for acute otitis media. In the former, however, the pain is not so severe, nor is the disturbance of hearing so great as in the latter disease. If there is stringy mucus in the discharge from the ear, one may safely diagnose acute purulent otitis media, as mucus is never present in a case of otitis externa or furuncle of the canal. After removal of the discharge by syringing or by means of absorbent cotton on a cotton-holder, inspection with head-mirror and speculum will usually reveal the seat of the perforation.

In cases in which the latter cannot be seen, on account of the curvature of the external auditory canal, a perforation whistle can often be heard by having the patient try the Valsalvian method of inflating the ear, or by Politzer's method. This will not succeed, however, when there is great swelling of the Eustachian tube, or when the perforation is in Shrapnell's membrane. It must not be forgotten that in some cases of acute purulent otitis media the discharge is almost wholly composed of pus. Malignant disease having its origin in the temporal bone may give rise to great difficulty in the diagnosis during the early stage. I



have reported the case<sup>1</sup> of a woman (see Fig. 46) who complained for some time of pain with tinnitus in the right ear, followed by a slight serous discharge. Facial

FIG. 46.



Case of carcinoma of the temporal bone, giving rise to facial paralysis.

paralysis caused her considerable alarm, so that she sought advice. There was considerable induration of the tissues in front of the ear, extending toward the jaw. The pain became very severe, as is usually the

<sup>1</sup> Archives of Otology, 1888, vol. xvii., No. 1.

case in such patients, an important point to consider, for when it is persistent and cannot be otherwise accounted for, malignant disease should be suspected. This case proved to be a carcinoma, as shown in Figs. 47 and 48. Another case with a similar history also came under my care.

FIG. 47.

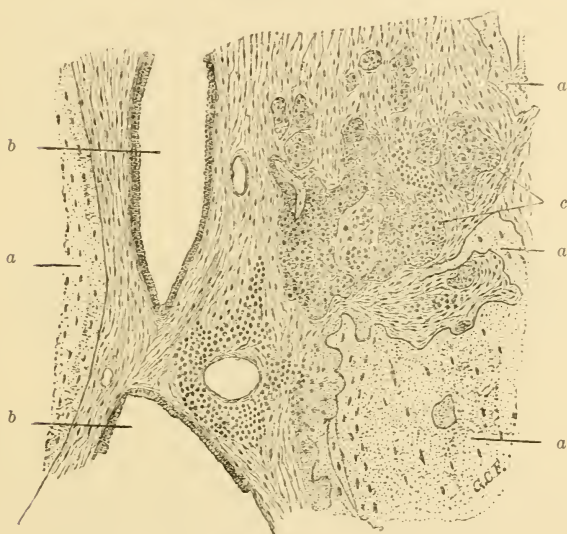

a. Trabeculae. b. Mastoid sinuses. c. Carcinoma.

**Prognosis.** In simple cases of acute purulent otitis media occurring in healthy individuals when due to cold or nasopharyngeal catarrh, the prognosis is good if the case is properly treated. The prognosis is, however, unfavorable in cachectic, scrofulous, tuberculous, and syphilitic patients, also in severe cases of diphtheria, scarlet fever, measles, and typhus fever. In some cases of influenza a favorable prognosis should

not be given. One should consider the following as being unfavorable symptoms—viz., a distressing tinnitus; severe pain, which has been more or less con-

FIG. 48.



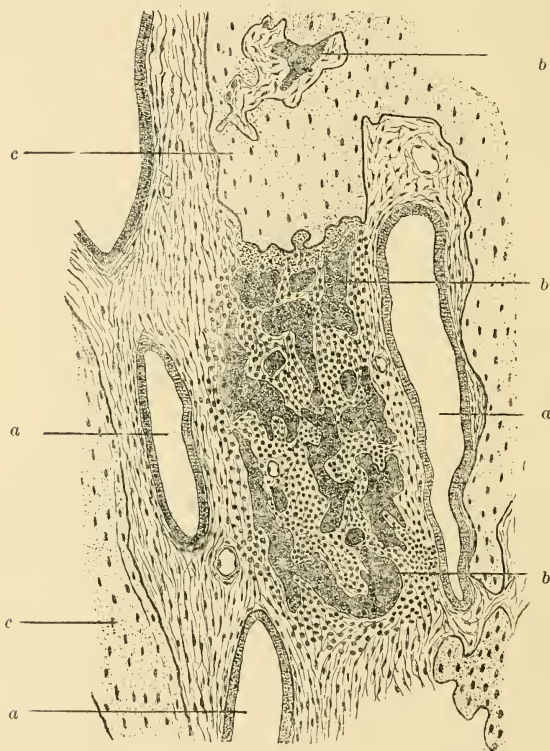

a. Mastoid sinuses. b. Carcinoma. c. Bone trabeculae.

tinuous for several weeks; a profuse discharge, which has persisted in spite of treatment; hemorrhage from the ear, caused in most instances by granulations or polypi; great destruction of the membrana tympani;

symptoms of mastoid disease; swelling of the bony auditory canal; caries of the ossicula and walls of the middle ear; facial paralysis and enlargement of the lymphatic glands in the neck. Facial paralysis sometimes, though very infrequently, manifests itself in simple acute otitis media even when perforation does not occur, but in such the paralysis disappears in a few days.

**Treatment.** In uncomplicated cases the patient should be kept quiet in the house, while in severe cases he should be put to bed and given a light diet. A triturate tablet of calomel, gr. one-tenth, should be ad-

FIG. 49.

Author's scarificator.

ministered every hour for six doses, or until a slight laxative action is produced. Aconite in drop-doses is also a most valuable remedy when there is fever, and especially in cases due to cold. Tincture of pulsatilla, likewise given in drop-doses, is also indicated in cases in which there is a profuse discharge from the nares or nasopharynx, and may be administered alternately with aconite. In the early stage, when there is great hyperæmia, the artificial leech should be applied at once in front of the tragus and close to it. When the mastoid is simultaneously involved, it should be placed behind the auricle just over the antrum or the mastoid tip. By such treatment the disease will, in simple

uncomplicated cases, frequently be cut short, or it will at least run a much less severe course. The artificial leech consists of a scarificator, Fig. 49, and cupping-glass, Fig. 50. The scarificator has seven lance-shaped needles, and the depth of the punctures made in the soft tissues can be regulated by screwing or unscrewing

FIG. 50.



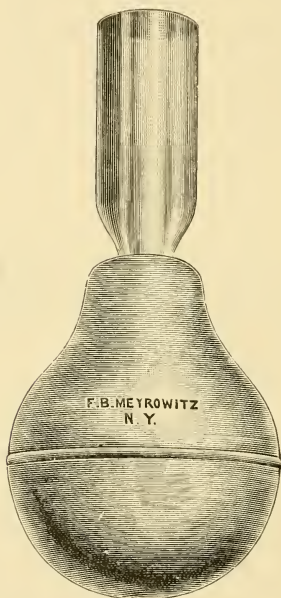

Author's cupping-glass.

the cap on the end of the instrument. The latter being placed in front of the tragus or over the mastoid, according to the indications, the spring is then pulled back and the tissues scarified. The cupping-glass is then immersed in hot water for a few seconds and applied over the bleeding surface. The artificial leech

is much to be preferred to the natural one, for the following reasons :

1. The scarificator and cupping-glass are always at hand, while natural leeches are frequently very difficult to obtain, especially at night. 2. Leeches are very repulsive and disagreeable to most patients, and especially to children. 3. After the artificial leech has been removed the bleeding ceases at once, while with the natural leech it is often difficult to control the hemorrhage. I have known of cases in which alarming hemorrhage occurred after the surgeon left the patient. In the case of children, hot water instilled into the ear often affords great relief, as well as douching the ear every hour or two with a warm boric acid solution. Some patients derive much comfort from the application of dry heat by means of a hot-water bag or hot bag of salt. Drops of a 4 per cent. cocaine solution may be used with benefit, as well as a solution composed of atropiæ sulphate, grs. ij ; boric acid, grs. x ; glycerin, ʒj ; aqua, ʒj. All drops and solutions for the ear should always be warmed.

The condition of the pharynx, nasopharynx, and nares should be noted, and treatment directed to these parts whenever necessary. (See Chapter VII.)

As micro-organisms travel from the pharynx and nasopharynx to the middle ear by means of the Eustachian tube, it is of the greatest importance in cases of measles, scarlet fever, diphtheria, and influenza, to try to prevent the disease from extending to the middle ear. To accomplish this, sprays of boric acid or carbolic acid or bichloride of mercury (1 : 5000) are indispensable, while the ears should be constantly examined for the first evidences of inflammation. As



the micro-organisms in these diseases are apt to cause acute caries, it is very important that the surgeon should make an *early incision* in the drumhead, and not wait until perforation has occurred through ulceration. A *free incision* should be made with a bistoury (see Fig. 51), and *not a paracentesis, as was formerly practised*, the line of incision extending from just be-

FIG. 51.



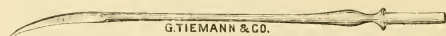

Bistoury for incising drumhead.

hind the stapes to the lower border of the drumhead and close to the bony auditory canal (see Fig. 52). After the membrana has been incised, the object of treatment should be, first of all, to promote the discharge as much as possible by douching the ear with a solution of boric acid 5j to water 5viij, or a bichloride

FIG. 52.



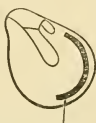

Line of incision.

solution (1 : 3000) ; and, secondly, to try to destroy the micro-organisms. After douching the ear, which in some cases is necessary every hour or two, according to the amount and character of the discharge, it is advisable to insert a strip of boric acid or iodoform gauze down to the membrana tympani by means of a probe, as this procedure helps to drain the ear.



In all cases of acute otitis media due to cold the drumhead should be incised (after the leech has been applied) as soon as any bulging of the drumhead is apparent, as well as in those cases in which pain persists in spite of all antiphlogistic treatment. In other instances in which spontaneous rupture has taken place, and in which the perforation is very small, the latter should be enlarged. In some cases, after incising the drumhead, no discharge will appear for twenty-four to forty-eight hours, while in others it is so thick and tenacious that it is necessary to force it from the middle ear into the external meatus by means of Politzer's method. Great care should be exercised in inflating the ear, especially in the early stage, for fear of increasing the inflammation, and under no circumstances should this be done unless there is a large perforation in the drumhead.

After the more acute symptoms have begun to subside, a saturated solution of boric acid should be warmed and instilled into the ear several times a day after the discharge has been thoroughly removed by syringing or by absorbent cotton on a cotton-holder. Some cases do well under the so-called dry method of treatment, consisting in the insufflation of various powders into the external meatus, principally boric acid. After the canal has been thoroughly cleansed of all secretion and dried as before, boric acid powder is insufflated, by means of a powder-blower, into the external auditory canal, but should never be packed in, as pyæmia has followed from such practice. The dry method should not be employed until after all acute inflammatory symptoms have subsided, and never in cases in which there is a small perforation, nor in

which there is considerable thick and stringy mucus. *Hydrastis canadensis* may be combined with boric acid as follows : A paste is made of boric acid and tincture *hydrastis canadensis*, and the mass, after it is dry, is thoroughly pulverized and mixed again with equal parts of boric acid powder. Astringent solutions are indicated in cases in which the treatment by boric acid solution or powder has not succeeded. For this purpose sulphate of zinc, or sulphate of copper, or acetate of lead in the proportion of three to eight grains to the ounce of water, are generally prescribed.

Injections of warm water through the catheter into the middle ear are recommended by Politzer in cases in which the pain is persistent and does not yield to the usual remedies ; also in which the discharge cannot be arrested by local treatment, and especially in cases in which there is a small perforation (nipple-like) in the *membrana tympani*, and likewise in cases in which the mastoid process is involved. Whenever the mastoid cells are implicated the treatment described in the chapter on Mastoid Diseases should be followed. All polypi should be removed by curettes, the snare, or caustic applications. It is of the same importance to attend to the patient's general health in this disease as in acute catarrhal otitis media. After the perforation has closed, it is advisable at first that the patient wear a small piece of cotton in the meatus, especially during unseasonable weather. The middle ear should be inflated several times a week, and gradually less frequently until the hearing is entirely restored, and the patient should be cautioned to be very careful about exposing himself to draughts and sudden changes in the weather.

## CHAPTER VII.

### ADENOID GROWTHS. ENLARGED TONSILS. DISEASES OF THE NASAL PASSAGES.

As diseases of the ear are so frequently associated with affections of the nasal passages, the nasopharynx, the Eustachian tubes, and the tonsils, it not only falls within the province of the aural surgeon, but becomes his duty to examine most carefully into the condition of these structures and passages as well as to apply proper treatment. When the Eustachian tubes are constricted or the patient is unable to breathe through the nose, owing to some obstruction in the nasal passages or to the presence of adenoid growths in the nasopharynx, so that proper ventilation of the middle ear is interfered with, it is useless for the surgeon to practice repeated inflation of the ears by Politzer's method, with the expectation of effecting permanent relief, without first removing the cause of the occlusion.

Great attention has of late years been paid to the treatment of the nose and nasopharynx, and much benefit has resulted from this practice.

When a patient has been deaf for a considerable length of time and serious changes have taken place in the drumhead, with adhesions, and especially if there is tinnitus, one should be very guarded in expressing an opinion as to the benefit to be derived from treatment of the nasopharynx and nares. Too frequently one

sees patients, the victims of chronic catarrhal otitis media, who have undergone operations on the nose and nasopharynx without any improvement in the hearing.

It is in the more recent cases that one is apt to meet with success, before serious changes have taken place in the *membrana tympani*.

### ADENOID GROWTHS.

To Dr. Wilhelm Meyer, of Copenhagen, is due the honor of having first directed the attention of the medical profession to the great importance of removing adenoid growths in the nasopharynx, especially when their presence interfered with the passage of air through the nose and Eustachian tube.

Others have followed in Dr. Meyer's footsteps, so that, at the present time, the operation of removal of these growths is frequently performed, and with much success. Not only has deafness been the result in many instances from the presence of these growths, but diseases of a nervous character, such as asthma, false croup, as well as malformations of the chest, nose, and throat, have been benefited by their removal.

The examination of the ear should never be considered complete until the nose and nasopharynx have been most carefully examined, more especially in the case of children. In about 74 per cent. of Meyer's cases of adenoid disease there was more or less deafness.

As usually observed, adenoid hypertrophy at the vault of the pharynx is of two varieties. In one there is more or less fibrous tissue associated with the lymphoid mass, while in the second variety it is very scarce. The growths vary much as to size and number. There may be simply a chronic enlargement of the pharyngeal

or Luschka's tonsil, situated at the roof of the nasopharynx, which may fill the space entirely, or the growth may be so small that the surgeon is not justified in removing it. The vegetations may extend from the vault along the posterior and lateral walls of the pharynx, or one large mass or several smaller growths may be found on the posterior pharyngeal wall. The adenoid tissue is, as a rule, bright in color, and bleeds readily when examined with the finger or probe.

**Symptoms.** The expression of the face is exceedingly characteristic of this disease, as well as the manner in which the patient pronounces certain words. There is difficulty in pronouncing sounds of *m*, *n*, and *ng*, so that the patient talks, as it were, "through the nose." As a result of mouth-breathing, the patient presents a stupid and listless appearance; he is anæmic; has drooping eyelids, prominent teeth, and arched palate. He may have what is known as a "pigeon-breast;" he is apt to complain of frontal headache, a feeling of fullness in the nasopharynx, and the sense of smell is impaired. There is apt to be a persistent catarrh with considerable secretion. The nose becomes pinched, and the alæ have a sunken appearance. Snoring is a prominent symptom. As a result of the obstruction to respiration through the nose, deformity of the septum may occur. The appearance of the face, in consequence, may be changed, owing to the imperfect development of the osseous structures of the nose and hard palate. The hearing becomes affected when the normal ventilation and nutrition of the middle-ear tract are interfered with. The mucous membrane at the mouth of the Eustachian tube becomes swollen, as a result of frequent head colds, or the vegetations themselves may

encroach upon the orifice of the tube. In consequence, the patient complains of earache, tinnitus, and impaired hearing, and if this condition of affairs is allowed to continue without treatment, permanent changes take place in the structures of the middle ear, so that the drumhead becomes retracted, adhesions develop, or the drum membrane becomes perforated from a suppurative process. Enlarged tonsils are often observed at the same time, especially in children.

**Causation.** Adenoid hypertrophy is much more frequently seen in children than in adults. In fact, after puberty one meets only occasionally with these growths, although they may be found in rare instances in elderly persons, as well as in infants at birth. Hereditary influences undoubtedly play an important rôle in the causation, as well as residence in damp places. They occur sometimes as a result of scarlet fever, measles, diphtheria, debilitating fevers, scrofula, and hereditary syphilis.

**Diagnosis.** In adults, one can usually make a diagnosis of adenoid hypertrophy by means of the head-mirror and posterior rhinoscopy. With children, however, it is almost always impossible to obtain a satisfactory view of the nasopharynx by such means. The surgeon should make a digital examination, and for this purpose should protect his index-finger with a rubber band, to prevent the child from biting his finger. If the examiner has a long finger-nail and the vegetations are soft and flabby, he can scrape away or break up many of these vegetations, and thus accomplish something at this time.

**Treatment.** In older children who will submit to local treatment, such as the application of chromic acid



or the galvano-cautery, these growths may be removed if they are small and soft. Much may be accomplished by the administration of tonics and alteratives, especially if the general health is impaired. The syrup of the iodide of iron, the syrup of hydriodic acid and cod-liver oil are remedies that are especially indicated. The most satisfactory and efficient method, however, is by the surgical treatment of this condition. There are a certain number of patients, however, who are of a nervous temperament and who are "bleeders," and in whom it is absolutely necessary to use caustics or the galvano-cautery. As regards operative interference, many and various instruments have been devised for this purpose.

Meyer himself used an annular knife, one centimetre in diameter and twenty-one centimetres in length, which he inserted with the right hand between the septum and the spongy bones as far as the nasopharynx. By introducing the left forefinger through the mouth and behind the soft palate until he felt the instrument, he pressed the vegetations inside the ring. By drawing the knife outward the growths were cut off. He further recommended a second method—viz., cauterization with solid nitrate of silver.

In adults the adenoid hypertrophy can be removed without an anæsthetic in many instances, but in children, according to my experience, it is always advisable to use ether or chloroform. Ether is to be preferred as being safer. Whichever one is used, the patient should not be completely anæsthetized, for fear of blood entering the trachea. The instruments that have been most satisfactory in my hands are the Hooper or Gradle forceps, although in some instances the artificial steel finger-nail is used, with good results.



**HOOPER'S METHOD.** The child is placed in a good light and thoroughly anæsthetized and held upright in the lap of an assistant. The operator sitting opposite, after a small-sized mouth-gag has been inserted between the teeth on the right side, removes any mucus that has accumulated in the pharynx. After having made sure of the presence and situation of the growths, the soft palate should be pulled forward and upward by means of a palate-hook held in the left hand. The forceps (Fig. 53) are then introduced, closed, into the nasopharynx, and after feeling the growths with the closed end of the forceps, the blades are opened and the growth is seized and removed by direct traction, or by a twisting motion of the forceps; but force should never be used. If there is difficulty in removing the growth, the blades should be released and another attempt should be made to grasp a smaller portion. The surgeon should examine with his fingers from time to time to see if the nasopharynx is free. The child's head is then held forward so that the blood may flow out of the nose, while the operator scrapes away with the finger-nail of the left hand all ragged edges in the nasopharynx. Although Hooper generally relied on the forceps and finger-nails, he found it necessary in some cases to use other instruments.

The surgeon who operates very frequently will find that he requires different instruments for different conditions, although he may prefer one particular instrument.

In using the artificial nail or steel finger-nail the surgeon should be very careful that it does not come off in the patient's mouth.

**THE RECUMBENT METHOD.** The patient is anæsthetized and placed in a recumbent position on an oper-

ating-table, and a mouth-gag is inserted on the right side of the mouth. The operator, standing on the left

FIG. 53.



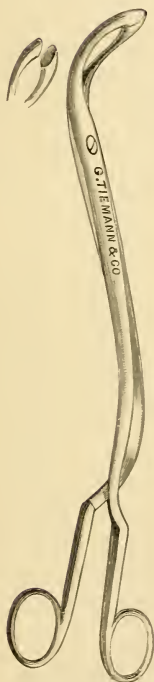

Hooper's forceps.

FIG. 54.



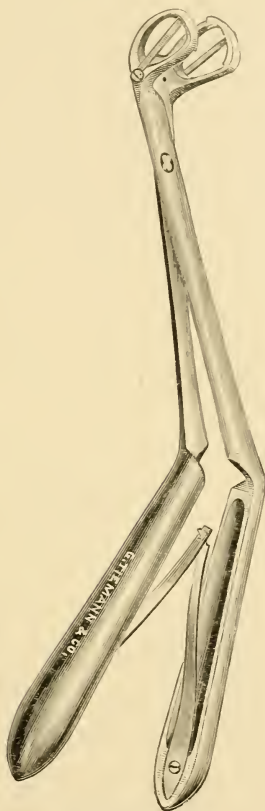

Gradle forceps.

FIG. 55.



Gottstein curette.

side of the patient, introduces the forefinger of his left hand into the nasopharynx, to locate the position of the growth as well as to guide the point of the instrument.

THE GRADLE FORCEPS (see Fig. 54) are admirably adapted for the removal of these growths. They are introduced, closed, and afterward opened, so as to include all of the growth if possible. The patient should be turned to the right side from time to time, to allow the blood to flow out of the mouth and nose. Some blood is swallowed and frequently vomited after the operation. There is less danger that fragments of the growth will fall into the larynx by this method than when the patient is in the upright position. After the operator has satisfied himself that he has removed the growth as thoroughly as possible, he should, for fear of leaving some fragments, either scrape the cavity thoroughly with the *steel finger-nail* or else with the Gottstein curette (Fig. 55.) By means of good illumination the curette is introduced behind the soft palate and kept well forward until the vault is reached. At this point the instrument is pushed firmly backward and then drawn downward over the posterior pharyngeal wall. To control the hemorrhage, the nares should be thoroughly sprayed with ice-water while the patient is in the recumbent position.

The patient should always be prepared for the operation. The evening before a mild purgative should be administered, and he should be given a light diet on the day of operation, and there should be at least four hours' interval between the last meal and the time of the operation.

Cases of severe hemorrhage after operation have been reported, but they are infrequent, and when they do occur are probably due to the hemorrhagic diathesis. On this account it is important for the surgeon to be well informed as to the patient's general condition.

The operation should never be undertaken if the patient has a cold or symptoms of otitis media, for in a case<sup>1</sup> that I reported, in which the operation was performed when the patient was suffering from an acute pharyngitis, not only did purulent otitis media follow, but it became necessary to open the mastoid cells. Great care and gentleness should also be employed when operating, for fear of injuring the mouths of the Eustachian tubes.

After the operation the patient should be watched until the hemorrhage has ceased, and should then be immediately put to bed and kept in a recumbent position for at least twenty-four hours, and for several days should remain quiet in the house. During this time the diet should be a *simple* one. The nares and post-nasal cavity should be sprayed with a Dobell or a mild Listerine solution forty-eight hours after the operation, if necessary.

In some cases a second operation is required, even if all the growth was removed the first time. In other cases, especially in adults, the remnants of the adenoid growth should be cauterized with solid nitrate of silver after cocaine has been used.

If the tonsils are enlarged, it may be necessary to excise them, as well as to perform some operation on the nasal passages, in order that the patient may breathe easily with the mouth closed.

When the child has been in the habit of breathing with the mouth open for a long period of time it may be necessary to apply a bandage, to prevent the jaw from dropping at night, and this should be worn for some little time until the habit has been corrected.

<sup>1</sup> Transactions of the American Otological Society, 1892.

In case of severe hemorrhage, applications of persulphate of iron should be made, or it may be necessary to plug the posterior nares. Great care should be exercised so that the patient does not take cold after the operation. Usually after the operation there is a decided improvement in the hearing, provided the latter has not been affected for a long time and permanent changes have not taken place in the drumhead. Even in cases in which there is a discharge from the middle ear the suppuration generally becomes much less at once. The patient's general health is, as a rule, much improved after the operation. I have seen children who were sickly, poorly nourished, and anæmic show a decided change for the better after removal of these growths. The following case illustrates this point: A boy, aged four and one-half years, weak-minded, poorly nourished, breathes with mouth open and is very restless at night. There has been a discharge from the ear for about two weeks. Under ether an examination of the posterior nares was made with the index finger, and the vault was found filled with adenoid masses. These were removed with the Gradle forceps. There was considerable hemorrhage, which soon ceased. Two weeks later there was a very decided improvement in the child's general appearance, as shown by his breathing and sleeping better, and being in much brighter spirits. The hearing was much improved and the discharge less. His mother was very enthusiastic over the good results of the operation.

It does not follow that improvement in the hearing will take place after the operation without treatment directed to the ear itself, for frequently the drumhead is considerably retracted and bound down by adhesions,

so that it will be necessary to restore the drumhead to its normal position.

### ENLARGED TONSILS.

Enlarged tonsils, or chronic hypertrophy of the tonsils, are undoubtedly an indirect cause of deafness, in that they interfere often with nasal respiration, and by pressure upward prevent the proper ventilation of the tympanic cavity. When removed the hearing-distance is often much increased, but the surgeon should always examine the nasopharynx, for frequently in children adenoid hypertrophy is associated with enlarged tonsils.

Hypertrophy of the tonsil consists of a proliferation of its fibrous stroma, together with an unusual increase of its lymphoid tissue. The proliferation of its fibrous stroma is observed more frequently in cases of long standing.

**Causes.** Enlarged tonsils are frequently due to malnutrition, scrofula, syphilis, tuberculosis, rheumatism, and indigestion. Exciting causes are frequent attacks of acute inflammation from cold, scarlet fever, diphtheria, measles, whooping-cough, and recurring attacks of quinsy sore-throat.

Enlarged tonsils have been observed in children soon after birth. After puberty the tonsils, as a rule, begin to grow smaller, and in some cases resume a normal size and appearance.

**Symptoms.** The symptoms are very similar to those observed in cases of adenoid hypertrophy. The patient is apt to be poorly nourished, has difficulty in breathing with mouth closed, and there is apt to be more or less difficulty in speaking. In some cases the senses of

hearing, smelling, and tasting are impaired. Nervous symptoms are sometimes observed, such as spasmodic cough, chorea, and epilepsy.

**Treatment.** It is advisable to try to reduce the size of the tonsils by internal medication and by local treatment, whenever practicable, before resorting to surgical interference. I think that surgeons are often inclined to operate at too early a date, and in some cases I believe that much can be accomplished without resorting to excision. In some instances cheesy matter can be forced out of the crypts by pressure made on the tonsils. In cases of malnutrition the child should be given cod-liver oil, syrup of the iodide of iron, or syrup of hydriodic acid for some little time before resorting to operative measures. Astringent sprays of ferric alum are often useful, and in some cases chromic acid can be applied by being fused on the end of a probe and the latter passed into the substance of the tonsil at several different points.

In cases of the hemorrhagic diathesis it is necessary for the surgeon to make use of escharotics, especially chromic acid or the galvano-cautery loop, or of the cold wire.

There are various methods of removing the tonsil. Beside cauterization and *écrasement* by means of the galvano-cautery, another method is to excise it with forceps and a probe-pointed bistoury. Some prefer scissors, but such practice has for the most part been abandoned. When the galvano-cautery loop is employed, on account of its being a painful procedure, several drops of an 8 per cent. solution of cocaine should be injected into the substance of the tonsil, to produce local anæsthesia. This can only be done in



the case of adults. Great care should be taken to include the greater portion of the tonsil within the loop end, and this can usually be best accomplished by means of forceps. Traction should never be made upon the loop except when the electric current is passing through it, and the current should be used intermittently.

The most satisfactory method, and that most universally adopted, is tonsillotomy. In the case of young children an anæsthetic is indispensable, and for this purpose ether is undoubtedly the safest, although many prefer chloroform. In order to perform this operation successfully the services of an assistant or trained nurse are absolutely essential. In the case of adults and children old enough to undergo the operation without ether the assistant should steady the head of the patient, who sits in a chair with his back to the light and facing the surgeon. With a head-mirror the operator should throw a good light into the pharynx. The assistant, standing behind the patient, should not only support the head with both hands, but should make pressure with the fingers of each hand immediately below the angle of the jaw over the tonsillar region, so that the tonsil will be more readily grasped by the tonsillotome. In the case of young children in whom it is necessary to use an anæsthetic, the child should be placed on an operating-table, and the same precautions adopted to prevent blood from entering the larynx as in the adenoid operation. A mouth-gag should be inserted after the child is anæsthetized, and while the surgeon throws a light into the pharynx by means of a head-mirror, the instrument should be introduced flatwise, like a tongue depressor, until it touches the pharynx. It is then turned so that the entire tonsil or as much as possible

of it is included within the ring. With the Mackenzie instrument (Fig. 56), the blade is then pushed firmly and steadily through the hypertrophied tissue. The growth usually adheres to the ring, so that it comes



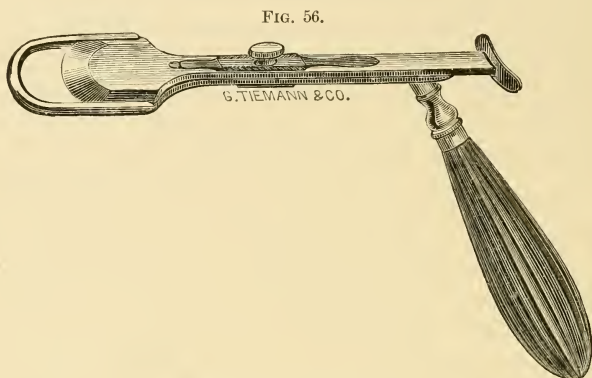

Mackenzie's tonsillotome.

away when the instrument is withdrawn. A fork has been added to this instrument, for fear that the growth might drop into the larynx in cases in which an anæsthetic has been administered. There are several sizes of



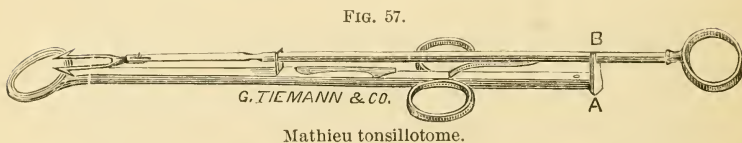

the Mackenzie tonsillotome as well as of the Mathieu instrument (see Fig. 57). The latter I prefer, but the former is more commonly used by operators. With the Mathieu tonsillotome the ring is slipped over the tonsil, and instead of pushing, as in the Mackenzie in-

strument, a cutting blade concealed within the ring is pulled forward. A fork is applied to this, and the growth is pierced by it before excision.

As a general rule, there is but slight hemorrhage after excision, which usually ceases spontaneously. If the bleeding continues, it may be checked by the patient sucking cracked ice or gargling the throat with iced water, or by making applications of persulphate of iron.

In case of severe hemorrhage where several small arteries have been divided, the bleeding may be controlled by torsion of the vessels, or by application of styptics, or by the galvano-cautery. Pressure is sometimes made over the bleeding surface by means of the finger. Venous and capillary hemorrhages are generally stopped by the application of ice or of some styptic.

In alarming cases, in which the hemorrhage is severe, it may become necessary to ligate the common carotid artery, but such instances are exceedingly infrequent. After the operation, the patient should be kept very quiet in the house, and should be given a light diet for several days. It should not be forgotten, however, that secondary hemorrhage may occur a week after the operation, so that this fact should be constantly borne in mind. Milk and beef-tea should be prescribed for the first twenty-four hours. A gargle or spray of boric acid is very soothing, and should be used, or a gargle of permanganate of potash may be substituted.

## EXAMINATION OF THE NOSE.

### ANTERIOR RHINOSCOPY.

The patient should be seated before the surgeon, and by means of a head-mirror and Argand burner, or by

an electric lamp, the anterior nares should be thoroughly illuminated. A speculum with two blades (see Fig. 29)

FIG. 58.



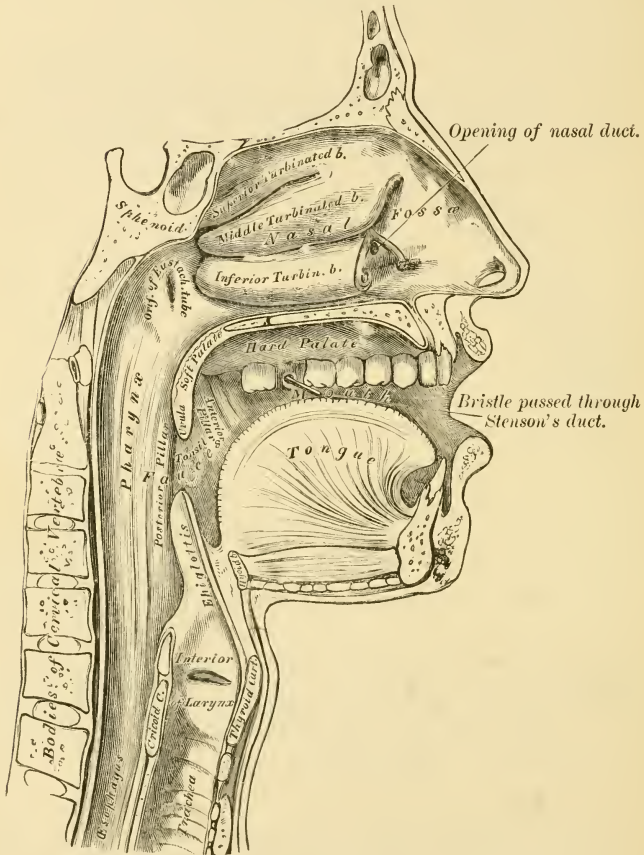

Sectional view of the nose, mouth, pharynx, etc. (GRAY.)

should be introduced, so that one blade rests against the septum, while the other one is pushed upward and out-

ward. The patient's head should then be tilted in different positions, to enable the surgeon to see the different sides of the nasal cavity. When the patient's head is thrown backward, portions of the superior and middle turbinated bones will be brought into view, together with the middle meatus, while with the head inclined forward the anterior portion of the inferior turbinated bone will be seen.

### POSTERIOR RHINOSCOPY.

The patient should be seated before the surgeon and his head slightly thrown back, with the light for illumination placed on a level with his ear. The light is then reflected from the head-mirror into the patient's pharynx and the focal distance determined. The tongue being held down by means of a spatula (see Fig. 59),



Tongue depressor.

the rhinoscopic mirror should be first warmed and introduced, with the mirror surface upward, between the uvula and the soft palate. The patient should be instructed to breathe through the nose, so that there will be as much space as possible between the soft palate and the posterior pharyngeal wall. One should change

the position of the mirror, so as to bring into view the vault of the pharynx, the posterior edge of the septum, the orifices of the Eustachian tube, and the posterior extremities of the turbinated bones.

In the treatment of aural diseases it is important for the surgeon not only to make a thorough examination of the anterior and posterior nares, but to remove nasal polypi, and to perform such other operations as may be necessary to establish proper nasal respiration, and thus thoroughly ventilate the tympanic cavity. Nasal catarrh should receive appropriate treatment by sprays and attention to the general health.

The surgeon should be prepared to prescribe for all cases of acute nasopharyngeal catarrh or acute rhinitis, for aural diseases are very often caused by these affections, especially when due to influenza. In a work of this character it is impossible to do more than discuss in a brief manner the more important diseases of the nose and nasopharynx. The reader is, therefore, referred to the standard text-books on diseases of the nose and throat.

The diseases that are of especial interest to the otologist are chronic nasopharyngeal catarrh (including hypertrophic and atrophic rhinitis), nasal and nasopharyngeal polypi, and deflections of the nasal septum.

### CHRONIC CATARRH.

In this disease there is a parenchymatous swelling of the mucous membrane, which is due to the presence of enlarged bloodvessels, to the infiltration of serum, and to an increase of the connective tissue—hence results hypertrophy. The cavernous tissue on the turbinated bones becomes excessively swollen, and the patient for



a time may be unable to breathe through one side of the nose. In a short time the same side may become pervious, while the other one will be closed.

As a result of chronic catarrh, the posterior extremity of the middle and lower turbinated bones may become so much hypertrophied that the tissue may protrude into the nasopharynx and be mistaken for a polypus. True hypertrophy of the mucous membrane is due more especially to an increase in the fibrous or connective tissue. Increase of the cavernous tissue generally affects the anterior portions of the turbinated bodies.

#### CHRONIC HYPERTROPHIC CATARRH, OR HYPERTROPHIC RHINITIS.

This affection may follow frequent attacks of acute catarrh, or may be due to impairment of the general health, gout, rheumatism, the excessive use of stimulants and tobacco, and hereditary causes. It is very seldom that one meets with a normal condition of the mucous membrane of the anterior and posterior nares. The tendency of the present day is, I think, to operate more frequently than is absolutely necessary. If a number of persons should be examined, who did not even complain of any symptoms referable to the nose or throat, it is probable that evidences of catarrhal inflammation, or spurs on the septum, or hypertrophy of the mucosa covering the turbinated bodies would be found in many instances. There is undoubtedly an excessive inclination to operative interference on the part of many rhinologists, especially when the deafness seems to be due to catarrhal inflammation. Many promises to improve the hearing by operative measures



on the nose have not been fulfilled, for the reason that catarrhal changes have already taken place in the drum-head, and in some instances in the internal ear. A surgeon should not operate on the nose simply because the condition of the mucosa covering the turbinated bodies is not normal, unless the symptoms are such as to warrant interference.

**Symptoms.** There is a certain amount of nasal obstruction owing to swelling of the tissues, but this varies in intensity from time to time, according as to whether the erectile tissue covering the turbinated bodies is involved. The voice may have a nasal twang, while the patient, breathing with open mouth, presents a stupid appearance. The patient complains of a dull feeling in the head, difficulty in smelling and tasting, and sneezes frequently. There is usually a marked hypersecretion of mucus, of either a serous or a viscid character.

An examination reveals an abnormal redness of the mucosa with a certain amount of hypertrophy. The anterior extremity of the inferior turbinated body may be enlarged, or the mucous membrane covering the entire body may be thickened and corrugated. The inferior turbinated body is more frequently affected than the middle one, although the latter may be decidedly enlarged and press upon the septum. By posterior rhinoscopy, one may find the posterior extremities of the middle and inferior turbinated bodies very much hypertrophied, so that when projecting into the nasopharynx the growth may present the appearance of a mulberry-like polypus.

When the stenosis is due to simple enlargement of the erectile tissue, applications of a 10 per cent. solu-

tion of cocaine will cause a marked shrinking of the tissue, while in cases of true hypertrophy cocaine will have but little effect.

**Treatment.** In cases in which there is but slight hypertrophy, much can be accomplished by having the patient spray the anterior nares with Dobell's or Seiler's antiseptic solution. Astringent sprays should be used by the surgeon, and in cases in which there is but slight hypertrophy, the latter can be cauterized with chromic acid. If the hypertrophied mass is sufficiently large so that a loop can be passed around the growth, it should be removed by means of the galvano-cautery. If snaring is inapplicable the flat point of the cautery may be used to destroy the hypertrophied tissue.

The superficial sloughs will fall off in a few days' time or within a fortnight. The application of the cautery or of caustic agents should be repeated until the nose is pervious, but a week or two should intervene between the applications. In the meantime the patient should be careful not to take cold, and should spray the nasal passages with a boric acid solution.

Beside local treatment, which is most important, benefit will also follow from attention to the patient's general health, by correcting any digestive disturbance, and prescribing for any gouty or rheumatic diseases. Change of air to a dry atmosphere should be recommended in many instances.

#### CHRONIC ATROPHIC CATARRH, OR ATROPHIC RHINITIS; OZÆNA.

In this disease atrophic changes occur, so that the nasal passages are usually more pervious than in a normal case. The atrophy, as a rule, is most apparent

in the inferior turbinated body. The nasopharynx and pharynx are apt to be involved as well, and when the hearing is impaired it is usual to find the Eustachian tubes dilated, so that air is easily forced into the tympanum by Politzer inflation or by catheterization. The same atrophic changes may take place in the middle ear and drum membrane, so that the latter may be exceedingly thin. Great care should be used in inflating the ear when this has occurred, for I have seen the membrane ruptured when forcible inflation was practised. There is very little secretion in the nasal passages, and the latter are generally exceedingly dry. When green crusts form which give rise to a very offensive odor, the disease is called *ozæna*. In simple atrophic rhinitis, attention should be paid to the patient's general health, and alkaline sprays, or a spray of albolene, containing 2.5 per cent. each of camphor and menthol, should be used.

In *ozæna* the proper treatment is to remove the crusts as soon as they form, and advise the patient to use daily a spray of permanganate of potash, boric acid, carbolic acid, or some other disinfectant. Some rhinologists recommend sprays of aceto-tartrate of aluminium, or of tincture of iodine. Others advise the insufflation of antiseptic powders, boric acid, iodol, etc., while the application of the electric cautery has been recommended as well as the use of the constant current.

#### CHRONIC NASOPHARYNGEAL CATARRH.

The nasopharynx participates in the same changes as are found in chronic hypertrophic or atrophic rhinitis and chronic pharyngitis.

An examination with the rhinoscopic mirror will

reveal the nasopharynx as being simply hyperæmic, with more or less swelling of the mucosa, and occasionally a swollen condition of the lips of the Eustachian tubes, or there may be a granular condition similar to that observed in granular pharyngitis, or atrophic changes may have taken place.

The usual symptoms are a feeling of fulness and discomfort in the nasopharynx, with an accumulation of mucus which the patient tries to get rid of by hawking or swallowing. At night the patient is apt to complain of a dropping of mucus from the nasopharynx. The above symptoms are observed only in cases in which there is a hypersecretion.

Nasopharyngeal catarrh is a disease that is very prevalent in the United States, especially in the larger cities. It is undoubtedly due to the sudden and extreme changes of temperature that are so common and also in a large measure, I believe, to a fine dust, especially in New York. Persons in impaired health are subject to the disease as well as those suffering from a rheumatic and gouty diathesis. Other deleterious influences are living in steam-heated rooms, the abuse of alcohol and tobacco.

Catarrh of the nasopharynx is often much benefited by removing some obstruction in the anterior nares, so that the surgeon should be sure to secure permeability of the nasal passages in all cases.

The nasopharynx should be sprayed with alkaline solutions in order to remove all secretion. Afterward, astringent sprays should be used, or applications made of nitrate of silver, in simple uncomplicated cases.

Where there is a granular condition, it becomes necessary to use caustics—viz., nitrate of silver or chromic acid, or the galvano-cautery.

In cases of *ozæna* the crusts should be removed and the same treatment followed as when the disease affects the anterior nares.

Some advise scraping the remains of the pharyngeal tonsil, or the local application of the electric cautery after the crusts have been removed.

### NASAL POLYPI.

The mucous polypus is the form of tumor most frequently met with in the nasal passages, and is generally found attached to the middle turbinated body. It is usually of a round and smooth appearance, frequently pear-shaped, and of a bluish-gray color. It may, however, not form a distinct tumor, but simply a fringe, constituting what is called "polypoid hypertrophy." These polypi are, as a rule, bilateral and multiple, and vary in size from a very small pea to a walnut. Beside the mucous polypus, there are other varieties of tumor which are of rare occurrence, but nevertheless are occasionally observed, viz. :

1. A polypoid growth, usually single, reddish in color, and containing fibrous tissue.
2. Papilloma, either single or multiple, which is apt to be attached to some portion of the inferior turbinated body or the adjoining parts.
3. Angioma.
4. Adenoma.
5. Cysts.
6. Osseous tumor.
7. Malignant growth.

**Treatment.** The most successful method of removal of nasal polypi is by means of the cold wire or galvanocautery snares. The surgeon should have thorough

illumination of the parts, and after applying a 10 per cent. solution of cocaine, should examine the nasal passages with a blunt probe. In some cases it is necessary to introduce the finger into the nasopharynx. After removing the polypus with the snare, the root should be cauterized with chromic acid or the galvano-cautery. The older plan of using forceps and torsion is at the present time generally discarded.

It may require several sittings before the patient is cured.

#### POLYPI OF THE NASOPHARYNX.

Polypi found in the nasopharynx are usually of a fibro-mucous character, but occasionally are very hard, and consist of fibrous tissue.

#### FIBRO-MUCOUS POLYPI.

These growths are somewhat firmer in consistency than those found in the anterior nares. They are said to be more frequent in women than in men, and, as a general rule, are attached by a slender pedicle near the borders of the choanæ.

The symptoms are those due to nasal obstruction and pressure on the palate. A bluish growth, quite freely movable, will be seen with the rhinoscopic mirror. The polypus will be distinguished from a true fibroma on account of its color, mobility, and softer consistency. It should not be mistaken for a cyst, owing to absence of fluctuation.

The growth can generally be removed by means of the cold steel wire, which is slipped around the pedicle. Some prefer to use the galvano-cautery, while others consider evulsion by forceps to be a more satisfactory method.

The remains of the pedicle should be treated with chromic acid or the galvano-cautery.

### FIBROMATA.

A fibroma springs from the periosteum and bone, and is most frequently attached to the body of the sphenoid and the basilar process of the occipital bone. It is firm to the touch, of a pale reddish color, and consists of fibrous tissue, round cells, and frequently of dilated vessels. It occurs more often in males than in females, and the development of the growth is not very active after the twenty-fifth year. The tumor is not, *per se*, malignant, but, on account of the destruction to adjacent tissue, caused by its growth, it is of a dangerous character. It may extend into the nasal passages and cause the nasal bones to expand, giving the patient a deformed appearance called "frog-face." Adhesions may take place in the nose and pharynx, whereby its nutrition may be increased. When ulceration follows there is apt to be a fetid discharge. It may extend to the orbit and give rise to exophthalmos. Deglutition and respiration may be interfered with when it projects downward toward the larynx. The cranial cavity may be invaded, and great pain follow from pressure on certain nerves. Deafness results in some cases from pressure on the orifices of the Eustachian tubes.

Exceptional cases occur in which spontaneous cure is established by a sloughing off of the growth. The prognosis is always grave, especially when adhesions have taken place and the patient is suffering from pressure symptoms.

The diagnosis is generally made by posterior rhinoscopy and palpation. A fibroma is hard and firm to



the touch, and usually of a pale or dark red color. It is very important to find out first of all about the attachment of the tumor, in order to decide if the growth can be removed by means of the cold snare or the galvano-cautery loop. When the base is attached to the pharynx alone, the electric loop can be passed around the growth either through the nose or the mouth. Only a moderate degree of heat should be applied when the galvano-cautery loop is used. The galvano-cautery should also be employed to destroy the remnants of the tumor after its removal. Some surgeons prefer the method of evulsion, while the application of electrolysis is recommended by others. When the growth has extended beyond the pharynx, various operative measures have been devised for excising it—namely, an operation performed through the mouth, or through the nose, or through the superior maxillary bone. It is, however, beyond the province of this book to discuss such operations. Besides the growths already mentioned, malignant tumors are occasionally met with.

### DEVIATION OF THE CARTILAGINOUS NASAL SEPTUM.

Deviations of the cartilaginous septum, when of recent origin, are probably due to some blow or fall, while in cases of long standing the cause is probably one of faulty development, congenital in character. The cartilaginous septum may be but slightly deflected, or the nasal passage may be so constricted that the patient can with great difficulty force any air through by an expiratory effort. As one side becomes narrowed the other one is correspondingly dilated.

**Symptoms.** The patient is apt to breathe with mouth open, especially at night. There is obstruction to respiration on one side, so that when the patient is requested to blow through the obstructed side, the nostril on the dilated side being closed, very little or no air will pass through.

By closing the constricted nostril and repeating the same procedure a free current of air is obtained. Other symptoms are : disturbed rest at night, a nasal tone to the voice, epistaxis, and, what is of special concern to the otologist, more or less deafness, or a sense of fulness in the ear, or tinnitus, due to interference with the proper ventilation of the tympanic cavity. The nasal passage being obstructed, it is easy to understand how, by the act of swallowing, the drumhead becomes retracted, and unless this condition is relieved at an early date serious changes are liable to occur in the drumhead, so that a permanent disturbance of hearing results. According to my experience, a very common symptom is a feeling of fulness in the ear, which is very annoying to the patient. It is usually temporarily relieved by inflation of the middle ear, but soon returns. This disease also gives rise at times to headache and reflex symptoms. A diagnosis can readily be made by inspection with a nasal speculum (Fig. 29). The deviated portion is readily seen, constricting the nasal passages, while on the other side the nasal space is unusually dilated. The latter condition will assist the surgeon in differentiating from tumors and exostoses.

Numerous operations have been proposed and performed for relieving this condition, the galvano-cautery being used by some, while the saw has been preferred by others. The operation that seems to me to be most

successful is the one devised by Dr. Morris J. Asch, of this city.

### THE ASCH OPERATION.

The instruments used by Asch are two separators (Figs. 60 and 61), one with a blunt edge and the other

FIG. 60.



Asch's separator, with blunt edge.

FIG. 61.



Asch's separator, with sharp edge.

sharp, to break up any adhesions existing between the septum and the turbinate on the affected side, as also to destroy any posterior obstructions. The scissors (Fig. 62) are of two sizes, powerful instruments, curving out-

FIG. 62.

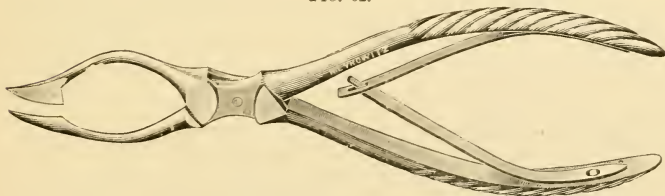

Asch's scissors.

ward from the point of crossing and meeting again in front. Of the blades, one is blunt, while the other is sharp with a triangular blade, the apex of which is at the tip. The other scissors (Fig. 63) are made with the

blades bent at right angles, and are occasionally necessary for those deviations that lie low down on the floor of the nose.

FIG. 63.



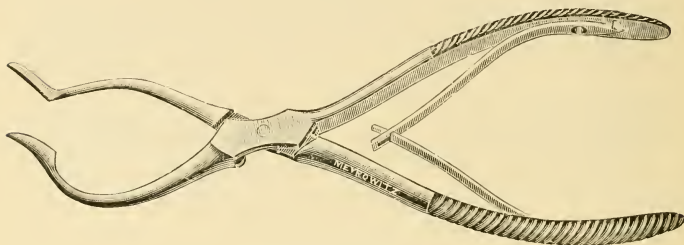

Asch's scissors.

FIG. 64.



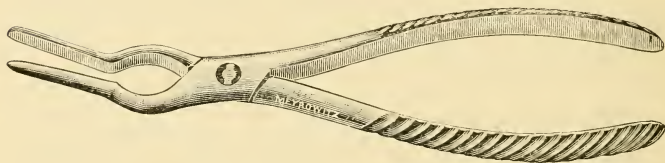

Asch's compressing forceps.

Of two compressing forceps (Fig. 64) one has a long and the other a short beak. Hollow tubes of vulcanite are used (Figs. 65 and 66), which have a slight curve

FIG. 65.

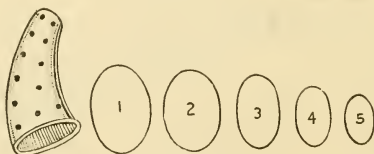

Asch tubes.

on the under surface, in accordance with the normal curve at the entrance of the vestibule of the nose. The tubes are perforated, to prevent them from slipping when in-

serted, and vary in size and shape. The Asch tubes (Fig. 65) are five in number, and the Mayer tubes (Fig. 66) are of six sizes, the latter being more oval and flatter on the sides than the former. These tubes are so constructed that the heat of a sterilizer does not destroy their shape. The patient should be thoroughly anaesthetized, as the local application of cocaine is not sufficient. The nose should be sprayed first of all with an alkaline antiseptic solution. All instruments, etc., should be sterilized. After the patient is completely anaesthetized the cone is removed and is not usually re-applied, as the operation is quickly performed, as a rule.

FIG. 66.



Mayer tubes.

The head should then be drawn backward, so that blood will not enter the larynx, and the table should be so arranged that the surgeon can use either direct or artificial light. Any adhesions existing between the septum and the adjacent mucous membrane are then broken up by means of the blunt separator, which has been introduced sideways on the deviated side. The operator is thus enabled at the time to detect the presence of bony obstructions posteriorly, in which case, and also if the adhesions cannot be broken up, the separator with sharp edges is substituted.

Hemorrhage may occur at this step of the operation, but it is generally controlled by an iced spray or by

pressure made with cotton on an applicator. The open scissors are then introduced parallel to the floor of the nose, the blade in the concavity or dilated nasal passage, while the blunt edge is over the point of greatest convexity. The instrument is next closed, so that the blade cuts through the cartilage into the opposite side. The instrument is then opened and withdrawn, but immediately reintroduced, the direction of the instrument being upward and pointing to the frontal bone, the blade again in the cavity and crossing the line of the first incision at as nearly a right angle as possible, and at its centre. The incisions will thus intersect each other. The second incision is made by closing the scissors firmly. There are, therefore, four segments as a result of the crucial incision, and these are forcibly pushed into the dilated passage by means of the finger introduced into the deviated side. One blade of the powerful blunt forceps is next introduced into each nostril and firmly closed, so as to straighten the septum and force the broken segments to override each other on the concavity. After withdrawal of the forceps, an iced solution is sprayed into each nostril and sterilized tubes introduced into the nose, a closely fitting one on the constricted side and a smaller one on the dilated side, in order to cause equable pressure, this being usually sufficient to control all hemorrhage.

After the patient is placed in bed, cold antiseptic sprays are used every half hour, and iced cloths are applied externally. The tube in the former concave side is withdrawn permanently twenty-four hours after the operation. Twenty-four hours later, the tube on the constricted side is removed and cleansed, while the nose is sprayed and cleansed with cotton applied to applica-

tors, cocaine being used if necessary. The same tube is generally reinserted. The patient at this time is allowed to sit up. During the next three or four days, the tube is removed each day and cleansed, and during this time the nose is cleansed, and the patient is instructed how to extract and reintroduce the tube himself. After this the patient is seen once or twice a week for four weeks, and the tube is finally withdrawn permanently five weeks from the day of the operation. Occasionally the lower segment of the septum remains thickened at the end of this time, and presents the appearance of a spur. This should then be removed by the electro-trephine or galvano-cautery after the parts have been cocainized.



## CHAPTER VIII.

### OTITIS MEDIA CATARRHALIS CHRONICA, OR CHRONIC CATARRHAL OTITIS MEDIA.

THE acute form of catarrh, or frequent attacks of the subacute variety, lead to a chronic inflammation of the middle ear. In the chronic form, after exudation has occurred, adhesive processes in the middle ear are apt to develop, leading to adhesions between the drum membrane and tympanum, rigidity of the chain of ossicles, and ankylosis or fixation of the stapes. It is not necessary, however, that there should be first of all an exudative catarrh before the adhesive process commences, for very frequently the latter starts in as an interstitial inflammation in the mucous membrane of the tympanic cavity, with a simultaneous involvement of the labyrinth. Some writers believe that, in these cases, the same pathological process begins at the same time in both the labyrinth and middle ear. This form of interstitial inflammation with labyrinthine implication should in many instances be classified as a disease *per se*, since it has no connection whatever with the exudative catarrhal process. It has been called "dry catarrh of the middle ear," or "sclerotic otitis media," and usually gives rise to considerable deafness and tinnitus, while the pathological changes are usually most marked about the fenestræ ovalis and rotunda.

In the exudative or moist variety of chronic catarrh the mucous membrane is congested and swollen from infiltration with serum. There is an increase of con-

nective tissue which covers the incus, malleus, and attic, as well as the fenestra ovalis and rotunda. There is more or less thickening and hypertrophy of the lining membrane of the middle ear, due to an increase of round cells and also to new connective tissue formation. At this stage partial resolution may take place through a fatty degeneration of the round cells. The middle

FIG. 67.



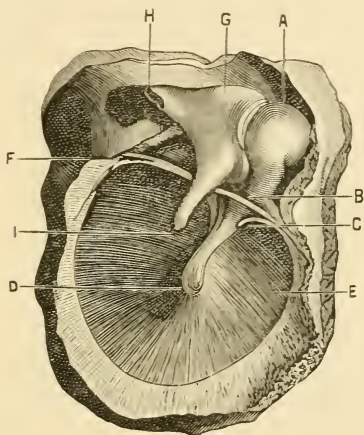

Internal surface of the left membrana tympani. (Enlarged.) (POLITZER.)

A. Head of the malleus. B. Neck of the malleus. C. Tendon of the tensor tympani muscle and anterior fold of the membrana tympani. D. Inferior extremity of the handle of the malleus. E. Anterior portion of the membrana tympani. F. Posterior fold of the membrana tympani and chorda tympani. G. Incus. H. Short process of incus. I. Long process of incus.

ear frequently contains thick mucus. The mobility of the ossicular chain becomes impaired, and in consequence there results more or less deafness, which may be relieved at this time by treatment, especially if adhesions have not already taken place. After cessation of the discharge the mucous membrane loses more or

less of its red color, and becomes pale, although it is still thickened. The different folds of the lining membrane of the tympanum, and the ligaments which bind the ossicles together and to the walls of the middle ear, become rigid and thickened. In some rare instances the mucous membrane undergoes a partial calcification. Adhesions take place between the inner wall of the middle ear and the drumhead by means of bands or striæ. The ossicles may be attached to the tympanic walls, and ankylosis may occur, so that the power of

FIG. 68.



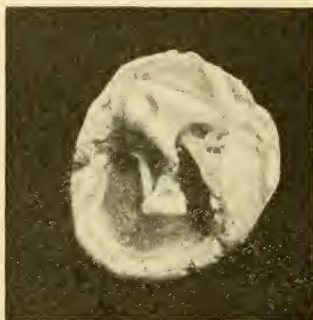

Section showing the inner or mucous surface of the drumhead and ossicles (normal).

vibration of the drum membrane is seriously interfered with. The attic at times undergoes more or less obliteration from the excessive formation of connective tissue and from becoming joined with the ossicles and the inner surface of the drumhead. The conduction of the sound-waves by means of the ossicular chain becomes seriously interfered with at this stage, owing to the formation of such adhesions and the occurrence of ankylosis. The three bones may be ankylosed, or

there may be a separate attachment between each bone and the tympanic wall. Anchylosis between the stapes and fenestra ovalis gives rise to considerable deafness and to serious results. The edge of the foot-plate may be united with the margin of the fenestra ovalis, or the crura may be bound down by adhesive bands or striæ. Such anchylosis may follow an inflammation of the entire tympanic cavity, and be associated with more or less anchylosis of the malleus or incus or both of them. There may be at the same time numerous striæ and bands running through the tympanum, with thickening of the membrane covering the fenestra ovalis. Instead of the entire drum cavity being involved, the disease may be limited to a circumscribed inflammation of the sclerotic or interstitial variety, and confined to the region of the fenestra ovalis. Bony union between the stapes and fenestra takes place in some instances, and when this occurs the deafness is incurable.

Certain changes are observed frequently in the fenestra rotunda, such as thickening and calcification. The changes in the Eustachian tube depend very much on the nature of the disease in the tympanum itself. There is frequently constriction of the tube in the early stage, when the mucous membrane of the tympanic cavity is swollen and filled with round-cells, and before shrinking of the tissues and sclerosis have taken place. There is usually at the same time catarrhal inflammation of the nasopharynx. It is in this stage of the disease, before adhesions have produced fixation of the ossicles and drumhead, that much benefit follows from inflation of the tympanum, and appropriate treatment of the nasopharynx and the mouths of the Eustachian tubes.

In the circumscribed sclerotic form of inflammation,

limited mostly to the neighborhood of the fenestra ovalis, the tube is, as a general rule, normal as to its permeability, although there are occasional exceptions, when there is some constriction. Occasionally the ventilation of the middle ear is interfered with, owing to certain changes having occurred in the muscles of the Eustachian tube. The intra-tympanic muscles are likewise subject to atrophy, fatty or colloid degeneration.

From this description of the pathological changes that are usually observed in this disease, it will be seen that *chronic catarrhal otitis media* is a term that should include cases of *secretive catarrh*, in which there are considerable hyperæmia and swelling of the mucous membrane, followed by the formation of adhesions and ankylosis of the ossicles, as well as cases of *sclerotic or interstitial inflammation*, which is confined to a limited portion of the tympanum, usually the neighborhood of the fenestra ovalis or fenestra rotunda. It very frequently happens that the patient does not seek advice during the first stage, when the surgeon could accomplish very much by treatment, but only comes when adhesions and ankylosis have occasioned more or less deafness, which interferes with his occupation. The tinnitus at this time is often most annoying and distressing.

Heredity plays an important rôle in the etiology of chronic catarrh of the middle ear, and especially in that form of circumscribed sclerotic inflammation, although very often patients who present themselves are unable to ascribe the disease to any such influences. Other causes are frequent attacks of acute or subacute catarrh of the middle ear, chronic nasopharyngeal catarrh, diphtheria, the exanthematous diseases, tuberculosis, syphilis, Bright's disease, anæmia, pregnancy, gout and

rheumatism, residence in a damp climate, sea-bathing, and the excessive use of alcohol and tobacco. Young persons and children are not so frequently affected with chronic catarrh (adhesive form) as the aged and those in middle life. The former are more frequently the subjects of the so-called moist variety of catarrh, which, as a general rule, affects both ears.

As chronic catarrh of the middle ear is usually considered as an extension of the catarrh from the nasopharynx, it is important, in such cases, to thoroughly examine the latter cavity as well as the nasal passages and pharynx. In some instances the patient has much difficulty in breathing through the nose with the mouth closed, owing to an hypertrophic rhinitis, the presence of a spur or polypus, or a deviated septum. In other cases the nasal passage is usually dilated, owing to atrophic changes, and frequently at the same time the Eustachian tube is found in a similar condition. In such individuals inflation of the ear is apt to make but little if any improvement in the hearing-distance, while tests with the tuning-fork often show loss of bone conduction. An examination of the throat in one case reveals a thickened and dull red mucous membrane; in another, the mucous membrane is unusually dry and has a glazed appearance. Then, again, the pharyngeal wall may be studded with small elevations, with enlarged vessels leading to them.

**Appearances of the Membrana Tympani.** The membrana appears dull, lustreless, and more or less opaque. Certain portions of the drumhead may be normal in appearance, or the entire membrana may be thickened and milky-white (see Fig. 69). The opacities vary greatly in shape, being semilunar at times (see Plate II.,



Fig. H), or there may be a peripheral or circular opacity along the lower border of the membrane, which is compared to the arcus senilis of the cornea. Chalky or calcareous deposits, often crescentic in shape, are found at times in front of the handle, although they are also occasionally observed in the posterior segment. Again, there may be chalky spots in both anterior and posterior segments, or a chalky deposit in one portion,

FIG. 69.



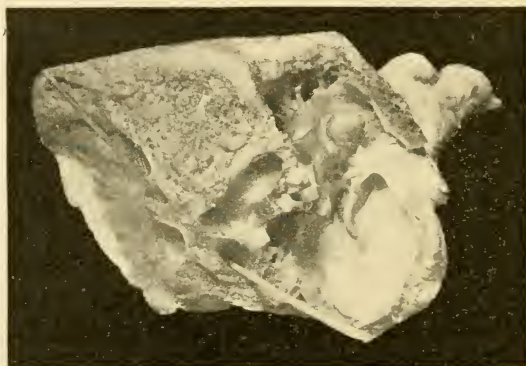

Section of the temporal bone, showing marked retraction and thickening of the drumhead and ankylosis of the ossicles.

while other parts of the membrana are opaque from thickening. The drumhead, beside being milky-white or yellowish, like parchment, may assume a bluish-white appearance or even reddish-gray, the latter color being due frequently to a congested condition of the middle ear, while the drumhead is more or less transparent from atrophic changes. In some instances the membrana becomes very thin, so that the different portions of the middle ear can be clearly seen, as well as



the incudo-stapedial articulation. In such a case the drumhead may be ruptured when forcible inflation of the ear is practised according to Politzer's method. The Eustachian tube is apt to be freely pervious, so that one should always be most cautious in forcing air into the tympanum whenever such conditions are present.

There may be atrophy of the membrane in one portion, while in another portion there is considerable thickening. On account of the retraction of the drumhead, the handle of the malleus appears foreshortened and drawn inward and upward, and especially so when the inferior extremity is adherent to the inner wall of the middle ear, while the short process stands out prominently, as well as the anterior and posterior folds of the membrana (see Fig. 70). The membrana flaccida is apt to be sunken in. There may be deep depressions in the drumhead, where the membrane is attached to the tympanic wall. In consequence of the inward and upward displacement of the long handle of the malleus, the cone of light becomes distorted and frequently very much contracted. In cases of sclerotic inflammation limited to the region of the fenestra ovalis, an important symptom is the appearance of congestion of the promontory, which is seen through the membrana. In this same class of cases, however, there may be simply ankylosis of the stapes, while the drum membrane shows every evidence of being normal.

**Symptoms.** The first symptom to cause annoyance to the patient and make him seek advice, as a general rule, is a *tinnitus* or *subjective noise* in the ear, which, though slight at first, gradually becomes more intense, so that he is often very much disturbed by it, while in

exceptional cases where the patient is of an extremely nervous temperament, and the disease has lasted for a long time, melancholia has followed. Tinnitus, on the other hand, in cases of chronic catarrh, in which there is some secretion, is usually of a transitory character or else absent altogether. In the adhesive and sclerotic varieties, while the noises may be intermittent at first, they generally become continuous as the disease progresses, especially when ankylosis of the stapes with the foramen ovale has occurred. The noises are apt to be most distressing when the weather is damp and muggy, or after the patient has indulged freely in alcoholic drinks, or is mentally fatigued, or otherwise exhausted from some indisposition. They are most likely to be the first premonition of commencing deafness, but this is not the rule, for in some instances the noises and the deafness develop at the same time, while in other cases the first symptom is the deafness. The noises are apt to grow louder as the deafness increases, but they may, on the contrary, become less distressing, and even cease altogether when the deafness becomes profound.

The deafness depends very much on the changes that have taken place in the drumhead, on the extent of the adhesions, and more particularly on the condition of the foramen ovale and foramen rotundum. The hearing often varies at different times of the same day, being more impaired at night, when the patient is fatigued. Change of climate, especially to a high altitude, often causes considerable improvement in the hearing, as long as the patient remains there, to be followed only by loss of hearing when he returns to a damp region again. Other symptoms are a sense of weight, fulness, or pressure in the head, occasional vertigo and giddiness, which

may be permanent, unsteadiness in the gait, with nausea and vomiting. A patient suffering from chronic catarrh of the middle ear at times complains of pain in or about the ear, which is generally due to neuralgia, as this disease is often observed in neurasthenic subjects. Some persons are disturbed by certain sounds, particularly shrill tones, even when the degree of deafness is quite marked (hyperesthesia acustica). The hearing of ordinary conversation, especially at a dinner or reception, when several persons are talking at the same time, is extremely difficult for a patient suffering from chronic catarrh of the middle ear. He frequently hears the higher notes, especially musical ones, extremely well, and this is often the case when the labyrinth is not affected. If, however, the latter is involved, as shown by tests made with the tuning-fork, not only will there be deafness for speech, but also for the watch and acoumeter, and for musical sounds.

The ability to hear better in a noise, more particularly in a carriage or railway train, *paracusis willisiana*, so-called, is a symptom that is quite frequently noticed in this class of patients. A patient under my care can only hear very loud conversation very close to the ear, but she can easily understand every word spoken in an ordinary tone of voice when she is riding in a railway train. In cases in which the auditory nerve is affected without involvement of the middle ear this phenomenon is not observed. Some otologists believe this symptom to be due to an increased excitability of the auditory nerve brought about by the concussion, while another explanation (Politzer) is "that the improvement in hearing is due to the movement of the inflexible auditory ossicula, so that they are placed in a more favor-

able condition for the conduction of the waves of sound, and that at the same time the endings of the auditory nerve are set in vibration, producing an increased sensibility." Although this symptom is undoubtedly due to middle-ear catarrh, it may be observed in patients in whom the labyrinth is secondarily involved, for it is noted in cases in which the bone conduction is normal as well as in those in which the bone conduction is impaired or lost. It is generally considered an unfavorable symptom.

When left to nature the deafness generally increases, so that eventually the patient has great difficulty in hearing at all. Some cases progress slowly, others very rapidly. If the patient is subject to frequent head-colds the disturbance of hearing is apt to increase quite rapidly, also in cases in which the labyrinth is suddenly involved, or in which the patients are suffering from some exhausting disease, such as syphilis or tuberculosis. Profound deafness is not very frequent. After steadily growing worse for a number of years, the disturbance of hearing may remain quite stationary for a time. When the disease is confined mostly to the region of the fenestra ovalis, the tinnitus is apt to be troublesome for some years before the patient really knows that he is deaf. Occasionally the deafness is limited to one ear, but this is only for a time, because when the previously normal ear becomes involved, the deafness progresses very rapidly, as a rule.

**Diagnosis.** Inspection of the drumhead reveals the existence of chalky deposits or a thickened condition of the drumhead. On the other hand, the surgeon may find atrophic changes. The membrane is more or less retracted, with prominence of the short process and of

the anterior and posterior folds. The cone of light is distorted. By making the patient try the Valsalvian experiment, as well as by using Siegle's otoscope, one can observe the mobility of the drumhead. By such means the atrophic portions bulge outward when the air in the canal is exhausted, while the adherent portions remain stationary. By means of the diagnostic tube, when the ears are inflated, the permeability of the Eustachian tubes can be determined. When the labyrinth is not involved, the bone conduction, as shown by Weber's and Rinné's tests, is better than the aerial conduction, and the higher tuning-forks are better heard by aerial conduction than the lower ones. If the disease is complicated with marked labyrinthine involvement, then the lowest tuning-forks are heard by aerial conduction, while the bone conduction is very much impaired or even lost.

The probe can also be employed to advantage in order to determine as to whether the membrana is adherent to the tympanic wall or not.

**Prognosis.** Much depends on the patient's general health and condition, as well as on the changes that have taken place in the middle ear and labyrinth. The prognosis is much less favorable in those insidious forms of sclerotic catarrh limited to the neighborhood of the fenestræ, and particularly when the labyrinth is involved, than in cases in which the catarrh is of the so-called moist variety. When a patient comes for advice who has had a continuous, subjective noise for several years, and which he likens to the sound of escaping steam, and moreover if the Eustachian tubes are pervious, and inflation by Politzer's method and the use of Siegle's otoscope do not produce any change for the

better in the hearing distance, the prognosis in such cases as to any permanent improvement is extremely unfavorable. Such patients are apt to be neurasthenic or hypochondriacal, and frequently inherit some tendency to deafness. The prognosis is much more favorable when the tinnitus and deafness show even a slight improvement after inflation of the middle ears. If the disturbance in hearing has come on very gradually, the chances are that the patient will not be profoundly deaf, even if he receives no treatment whatever. On the other hand, if the patient has suddenly become hard of hearing, and there is a continuous subjective noise which is not modified in any way by treatment, and particularly if the labyrinth is involved, the probability is that the disease will advance rapidly, and the prognosis is bad, particularly if the patient is suffering from some constitutional disease, such as syphilis, anæmia, or tuberculosis. A patient's occupation also has considerable to do with the prognosis. Gout and rheumatism play a very important part in this disease, for one meets with chronic catarrh of the middle ear very frequently in such patients. Subjective noises, which sound to the patient like escaping steam, or are pulsating in character, and which are continuous and have existed for a long time, are unfavorable symptoms. On the other hand, if the noise is intermittent, or if the surgeon is able to arrest it even for a short space of time, and at the same time cause a slight improvement in the hearing-distance, the chances of some permanent improvement are fairly good.

The question often arises as to what is the duty of the otologist in cases just mentioned, in which the prognosis is unfavorable—namely, as to whether the sur-



geon should hold out any hope to the patient of any improvement. It is possible for the surgeon to determine, in a very short time, whether the hearing is likely to be improved by treatment, and until the patient has been seen at least two or three times, and the middle ears have been inflated, the prognosis should be a guarded one. If at the end of this time there is any improvement in the hearing-distance or the subjective noise, the treatment should be continued. On the other hand, if there is no change whatever, the patient should be informed of the fact that treatment is not likely to be of much if any benefit; but, as the disease is likely to progress steadily, it is advisable that he should receive regular treatment for a period of six weeks at a time during the spring and fall, in order to arrest if possible the progress of the disease. He should in the intervals consult the surgeon if there is any change for the worse in the symptoms. As previously stated, many of these patients are extremely nervous in temperament and require some encouragement as well as treatment directed to their general condition. Otherwise, if told that the disease is incurable and that treatment is useless, such patients become very despondent, and the deafness is liable to become much worse. They need, therefore, some moral support, and should be under the supervision of the otologist, who should not only see them occasionally, but should also encourage them by stating that possibly the disease may be arrested. Iron and strychnine and the hypophosphites are remedies to be prescribed in many instances.

**Treatment.** The treatment of chronic catarrh of the middle ear should be so directed as to obtain free ventilation of the middle ear, and the restoration of the



membrana tympani to its normal position if possible. Catarrh of the nasal passages and nasopharynx should receive appropriate treatment, while if there is any obstruction in the anterior nares or nasopharynx it should be removed if it interferes with the entrance of air into the middle ear. The mouths of the Eustachian tubes should be inspected, and their permeability tested by Politzer's method of inflation or by catheterization. (See chapter on Diseases of the Nose and Nasopharynx.) In the so-called secretive or moist form of catarrh, particularly if of short duration, and if attended with more or less swelling of the Eustachian tube, considerable improvement will follow the injection of air into the tympanic cavity. According to my experience, the catheter is much more efficacious for this purpose than the method of Politzer, while the improvement is much more marked. Inflation in cases of adhesive catarrh is not followed by the same improvement as when the disease is of the secretive or exudative variety. The surgeon, when forcing air into the tympanum, should at first use but little force, either by Politzer's method or by the use of the catheter, for, if the tube is very dilated and the membrane flaccid, rupture of the latter may follow when too much pressure is used. In those cases in which the tubes are freely pervious, and improvement in the hearing does not follow inflation, there is no object in continuing such treatment. Instead of using air alone through the catheter, certain vapors are to be preferred, more particularly the mixture of chloric ether and iodine (Blake). This consists of tincture of iodine, gtt. xv; chloroform, spir. vini rectif., āā 5ss. Five or six minims of this solution should be dropped into the Politzer bag through the hole in the

side, which is then covered by the thumb, when the bag is compressed. The catheter, before introduction, should be connected with the Politzer bag by means of a piece of rubber tubing at least a foot long, and then should be warmed and smeared over with vaseline. It is important for the surgeon to determine, by means of the diagnostic tube, the exact condition of the Eustachian tube. When the vapor is forced into the ear, the patient usually experiences a cool and pleasant sensation. In some instances, the hearing distance is decreased immediately after this procedure, but is improved several hours afterward. When the ears are inflated by Politzer's method, and it is desirable to use the vapor just mentioned, a glass inhaler should be attached to the Politzer bag. A few drops of the mixture should be poured on some absorbent cotton placed in the inhaler. Some surgeons recommend to their patients the use of a large inhaler in which chloride of ammonium or other fumes are generated. After filling the nasal passages and nasopharynx with the vapor, they are directed to perform the Valsalvian experiment. The principal objection to this method is that the patient is apt to inflate the ears too frequently, and thus eventually produce a relaxed condition of the membrana tympani. Vapors of sal ammoniac, acetic acid, turpentine, the different balsams, as well as hydrogen gas and iodide of ethyl, are also used. Beside vapors, some otologists recommend the injection through the catheter of various solutions into the middle ear.

Politzer has seen "favorable results follow in a series of cases from the injection of five or six drops of a 2 per cent. solution of pilocarpine." The catheter is first introduced and fastened by means of a clamp. A small

syringe containing the solution is warmed, and a few drops are then injected into the catheter. By means of the Politzer bag the solution is forced into the middle ear. Liquid vaseline (Ch. Delstanche) or albolene is sometimes used in the same manner as the pilocarpine solution.

Some benefit follows from the use of albolene containing 2 per cent. of pilocarpine. If a few drops only are injected into the middle ear, there is not likely to be any discomfort to the patient. As the hearing immediately after the injection is frequently made temporarily worse, it is better to vary the treatment by simply forcing air through the catheter every other time. It is occasionally advisable to treat such a patient every day for a week or ten days, but, as a general rule, it is better to inflate the ears not oftener than three times a week. The patient should discontinue treatment after six weeks' time, and have a period of rest. After the first two weeks it may be necessary to catheterize the ears but twice a week. A very mild solution of bicarbonate of soda is recommended by some otologists, and is not likely to cause much irritation of the mucous membrane of the tympanic cavity. Solutions of borax, bichloride of mercury, iodide of potash, which are recommended by some, are contraindicated, since they are liable to cause considerable reaction.

Siegle's otoscope and the "rarefacteur" or "masseur" of Delstanche are useful instruments in many cases, and especially where there are recent adhesions and retraction of the drumhead. It is possible to rupture the drumhead as well as to cause ecchymoses and inflammation, if too much force is employed when the

air is exhausted, so that the surgeon should always inspect the membrana while using such an instrument. In cases in which there are atrophic changes, as shown by bulging outward of certain portions of the drumhead when the ear is inflated, one should be very cautious when trying this method of treatment, for the membrane may be rendered more flaccid without the accomplishment of anything else.

Lucae has devised a pressure probe, consisting of a probe with a cup-shaped cavity on the end, which is applied directly over the short process. Gentle and intermittent pressure is made on the ossicles by means of this instrument, which moves on a spring. Although considerable increase in the hearing-distance and a change for the better in the noises often follow its use, such improvement is not apt to be of a permanent character. With the same object in view, various electrical instruments have been invented, by means of which vibrations are conveyed directly to the ossicular chain through a speculum constructed for the purpose. Although opinions differ as to the benefit derived from such treatment, these instruments should be given a fair trial. Patients are often advised by their physicians to make use of the Valsalvian method of inflation, and as a result, there is a liability that the drumhead will become very much relaxed.

In certain cases in which there is probably a relaxation of the tensor tympani as well as of the malleo-incudal capsular ligament, and the corresponding attachments, such as would favor a separation of the malleo-incudal articulation, Blake employs a *rubber spring*, which he introduces into the canal, and applies directly to the neighborhood of the short process, and

which acts as a support to these relaxed parts. In a paper on this subject, he reports a case of a musician whose hearing in the right ear was normal, while in the left ear there had been in childhood a suppurative process and a subsequent perforation in Shrapnell's membrane, which was dry at this time. The hearing of the left ear was about two-thirds of the normal hearing. He had had a series of head-colds during the past winter, accompanied by a sense of fulness in the left ear, which had led him to practice the Valsalvian inflation frequently for the sake of the relief it afforded. Three days before his visit he had noticed, while practising on the violin, that when the head was bent forward and to the left, as is often the custom in the rendering of more delicate passages, the tones of the violin sounded dull in the left ear, and there was a definite loss of timbre perception. When the head was raised, this disability disappeared, to recur immediately on the lowering of the head to the position mentioned. An examination showed the membrana tympani to be intact, except that there was a small dry perforation in Shrapnell's membrane. The testimony of the patient was corroborated by tests made with tuning-forks and high musical instruments. There was considerable movement of the membrana tympani outward when the ear was inflated, such as would favor a separation of the malleo-incudal articulation "within such limits as would permit the passage of the larger sound-waves of the medium and lower tones, but would result in the loss in transit through the articulation of the motion incident to the shorter sound-waves of the qualitative overtones." Blake says "that any mechanical arrangement which would bring about a more natural adjust-

ment of the malleo-incudal articulating surfaces, and would maintain them in that position long enough to allow the relaxed tissues to normally contract, would not only relieve the patient of his recent embarrassment, but would probably have more permanent beneficial effects." Such pressure on the short process was effected by means of a strip of thin, elastic rubber tissue 3 mm. in width and 12 mm. in length, which, being seized at the two ends with angular forceps, was carried into the ear under good illumination, with the convex portion of the resultant ellipse in contact with the short process, when, the two ends being released from the grasp of the forceps and allowed to spring outward against the walls of the canal, a pressure was exerted upon the short process. With such support to the relaxed parts, it was found that the head could be placed in any position without impairment in hearing for overtones, and the patient was enabled to resume his professional work. Blake has made a change in the preparation of the rubber strip, from the fact that the freshly cut ends of the rubber were found to adhere under the pressure of the forceps, thus preventing the springing apart of the ends when released. The ends should, therefore, be cut, one at an angle and the other on a curve, the curved end being placed toward the posterior wall of the canal and the convex surface of the rubber strip; secondly, that portion which was to be brought into contact with the malleus was lightly smeared with vaseline before introduction. It was found that absorption of the vaseline produced a partial vacuum beneath the rubber, and resulted in so close an adherence of the latter to the skin that the beneficial effects of the spring were of much longer duration.



In some cases, where there is a considerable relaxation of the membrana, Blake substitutes the *paper dressing* (see page 263).

The use of the rubber strip is of benefit in cases of circulatory tinnitus marked by a relaxation of the drumhead and the malleo-incudal joint, as shown by the report of such a case. The treatment must be long continued in many instances in order to get any permanent results, while the adjustment of such mechanical appliances must always be a matter of more or less experiment. A slight change in adjustment may bring about a very decided improvement.

### NARROWING AND STRICTURE OF THE EUSTACHIAN TUBE.

The Eustachian tube may be constricted through swelling of the mucous membrane, or by the formation of connective tissue, which leads to contraction and stricture. The constriction of the canal is usually the result of chronic catarrh, but may be due to the pressure of a growth in the nasopharynx, and is generally situated in the cartilaginous canal, although osseous growths in the bony canal may lead to stricture of this portion. The presence of a stricture is usually diagnosed by means of the auscultation tube when Politzer's method or catheterization is attempted. Under such conditions no sound is likely to be heard, or else there is a sharp, hissing or whistling sound. There is usually considerable deafness with a distressing tinnitus, a disagreeable sensation of fulness or heaviness in the head, and occasionally dizziness.

In cases of constriction of the tube due to swelling of the mucous membrane, an attempt should be made to



relieve this condition by treatment directed to the nasopharynx, and by inflation of the middle ear through the catheter. When the stricture is not overcome by such measures, bougies should be tried, and for this purpose those made of silkworm-gut, covered over with lacquer and conical in shape, are the best, or, if they have not sufficient resisting power, whalebone bougies, well polished, rounded, and conical-shaped, should be substituted. The bougie should be dipped in liquid vaseline and inserted through a good-sized silver catheter as far as the bony portion of the Eustachian tube. A mark should be made on the bougie so that the surgeon can know the distance that it has been introduced. Care should be taken that the point of the bougie does not injure the drumhead. The instrument should be left in position five to ten minutes. In some cases Politzer uses catgut bougies that have been soaked in a solution of nitrate of silver, while in others he prefers a thin rubber capsule (that is, when the constriction is due to swelling of the mucous membrane), which is attached to the top of the catheter by a thread. By forcing air through the catheter the capsule is inflated. It is claimed by some that by means of electrolysis the calibre of the tube is frequently restored. As a general rule, the results obtained by the measures just described are not very promising, so that they have been discarded by many otologists. In some cases the use of the bougie increases the deafness and the subjective noise, while in other cases, even after the successful dilatation of the Eustachian tube, no improvement follows. Great care should be exercised not to lacerate the tissues when passing the bougie, for fear of inducing surgical emphysema, especially when subsequently inflating the ear.

In rare instances the point of the bougie has been broken off in the Eustachian tube, so that the possibility of this accident should be borne in mind.

**Operative Treatment.** Ever since the time of Sir Astley Cooper various attempts have been made by surgeons to maintain a permanent opening in the drum-head, or else to excise one or more of the ossicles for the cure of the deafness and subjective noises. *It may be stated in general terms that such operations, performed for the cure of chronic catarrhal otitis media, have been unsuccessful,* although in a very few instances considerable improvement has followed. Many cases have been made *very much worse* by operative interference, and the statement made by some otologists, that the operation of excision of the ossicles will not make matters worse, even if it is not followed by some improvement, *is incorrect.* In a case which seemed to be an ideal one for the removal of the malleus and incus, as these ossicles were bound down by adhesions, the operation was not followed by any improvement to speak of, but, instead, a distressing tinnitus developed. A very nervous patient who submitted to an operation of excision of the entire drumhead, together with the malleus and incus, was assured that the deafness would not be more marked, even if no improvement followed. On recovering from the effects of the ether, the hearing was found to be much worse, and at the present time she cannot even hear with the aid of a conversation-tube. The hearing-distance in the other ear has also decreased very much, as a result of the operation, a phenomenon that is often observed in such cases. Numerous complications have followed the performance of excision of the drumhead and ossicles, such as purulent otitis

media, mastoid empyema, and burrowing abscess of the neck, etc., so that these accidents should always be borne in mind when a patient seeks advice as to the propriety of such an operation.

Cooper and others obtained brilliant results at first by making an artificial opening in the drumhead, but were obliged to abandon the operation, because the aperture soon became closed by newly-formed connective tissue, and the deafness was the same as before. At first, as suggested by Cooper, a portion of the drumhead was excised. This was followed by an operation devised by Wreden, in which he excised a portion of the long handle of the malleus. Later, an attempt was made by means of nitrate of silver, sulphuric acid, and the galvano-cautery to produce a permanent opening. Such openings are apt to close very soon, and although the hearing-distance may be increased and the subjective noises lessened for the time being, while there is an opening in the drumhead, nevertheless, when the latter closes, both noises and deafness may be very much worse. The object of making an artificial opening is for the relief of deafness and distressing tinnitus in cases in which the ossicles are bound down by adhesions ; when the membrana is very much thickened or filled with calcareous deposits ; when there is a stricture of the Eustachian tube which cannot otherwise be overcome ; also in exploratory operations (to be described more fully), as well as for the purpose of mobilizing the ossicles, especially the stapes. As the object of such an operation is to allow the sound-waves to strike against the foot-plate of the stapes and reach the labyrinth immediately, it stands to reason that such an operative procedure will be unsuccessful when there is ankylosis

of the stapes, or thickening and calcification of the membrane of the foramen rotundum, or implication of the labyrinth. The operation should not be considered for a moment unless there is excellent bone conduction. Politzer has devised an eyelet of gutta-percha for insertion in the artificial opening, but it has been found impossible to keep this in place.

When the drumhead is very much retracted, the long handle foreshortened, and the posterior fold stands out prominently, and there is also considerable deafness, with loud subjective noises, which it is impossible to

FIG. 70.



Handle of malleus foreshortened; anterior and posterior folds of the drum-head very prominent.

relieve by other treatment, Politzer recommends *section of the posterior fold of the membrana tympani* (see Fig. 70). The incision is usually made just behind the short process, by a small knife, rounded at its point and especially adapted for the purpose.

#### DIVISION OF THE TENSOR TYMPANI MUSCLE.

Tenotomy of this muscle, the object being to allow the drumhead to regain its normal position, and thus relieve the increased pressure within the labyrinth, was first performed by Weber-Liel, although Hyrtl had

previously suggested such an operation. In cases in which retraction of the drumhead is due to this cause alone, such an operative procedure is indicated, but, unfortunately, these instances are infrequent. One is much more apt to find not only shortening of this tendon, but also adhesions in the tympanic cavity, with a shrinking of the folds of the mucous membrane and of the ligaments.

In order to divide this tendon, an incision is first made in the drumhead either in front of or else behind the handle of the malleus, preferably in the latter position. An instrument (see Fig. 71) curved on the flat is then introduced through this opening for a distance of at least 3 mm., the tenotome being directed below

FIG. 71.



Gruber's tenotome.

the tendon of the tensor tympani. By depressing the handle so that the point of the instrument is pushed upward, the tendon is generally divided when the blade is withdrawn. The results obtained by this operation have not been successful, as a general rule, so that it has been practically abandoned, as cases have been reported where considerable increase of the deafness has followed its performance.

Kessel, in 1871, advocated the removal of the drumhead and excision of the malleus and incus, and since that time surgeons in this country and Europe have recommended different operations of a similar character, for the relief of extreme deafness, vertigo, and tinnitus aurium in cases of chronic catarrhal otitis media. Some

otologists excise the incus alone, while the latest operation to attract attention has been the removal of the stapes, or *stapedectomy*. In cases of suppurative otitis media of a chronic nature, in which the malleus and incus are carious, surgeons are agreed as to the propriety of removing these bones on general surgical principles, and the benefit derived from such an operation has been clearly proven. In cases, however, of chronic non-suppurative inflammation of the middle ear, in which there is obstruction to the sound transmission through the chain of ossicles, owing to thickening of the mucous membrane of the middle ear, adhesions, and ankylosis, *such an operation as removal of the drumhead with the malleus and incus is uncalled for if there is bony ankylosis of the stapes*. As Blake has expressed it, "the stapes holds the key to the situation," and it is undoubtedly true that, in many cases which have been followed by improvement after excision of the malleus and incus, this change for the better has been due to mobilization of the stapes. Kessel further removed the columella in birds without causing disturbance of the co-ordination, and demonstrated the fact that escape of the perilymph did not cause permanent impairment of hearing. Operations for the purpose of mobilizing the stapes have been advocated by different surgeons ever since Kessel, in 1875, reported a case in which he practised "circumcision" of the stapes, after dividing the tendon of the stapedius muscle. He further expressed an opinion that still further improvement would have followed had the stapes been extracted and a membrane been allowed to form in the foramen ovale, which would have vibrated more readily than the stapes that had been mobilized. Blake has reported a series



of cases in which he removed the stapes, the various steps in the operation being as follows: "The ear to be operated upon should be first carefully tested as to its hearing-power, both by aerial and bone conduction, and with due reference to the possibility of sound transmission, either by aerial or bone conduction, to the other ear. The external auditory canal should be cleansed of cerumen and loose skin, and then washed with a weak bichloride solution on a cotton-tipped probe and stopped with antiseptic cotton until the time of the operation." The instruments used are a paracentesis needle, a small angular knife for the division of the articulation of the incus and stapes, a small blunt hook, and a pair of light but strong angular forceps, to which may be added a small rectangular knife, to be passed between the incus and the stapes, after division of the joint, and a pair of very fine, straight-tipped forceps for the removal of a portion of the bone if fractured in the attempt at extraction. The surgeon should be provided with a number of cotton-tipped probes, a bowl containing a solution of bicarbonate of soda, also vessels containing a saturated solution of boric acid in alcohol, and a 4 per cent. solution of cocaine. The instruments should be thoroughly sterilized, and the hands of the operator scrubbed and rendered aseptic. Before using the instruments they should be dipped in the alcohol and boric acid solution. If possible, the operation should be performed under conditions of local anaesthesia, so as to "permit of the conscious and undisturbed co-operation of the patient." Just before the operation a few drops of a 4 per cent. solution of cocaine are injected into the middle ear through the Eustachian catheter. The patient is placed in a high-backed chair, his head being



firmly held by an assistant. An incision is then made (see Fig. 72), "beginning at a point midway between the short process and the tip of the long process of the malleus and close to the manubrium, then extending upward along the posterior ligament of the short process and following the periphery to a point posteriorly on a line with the tip of the manubrium." A large flap falls downward and outward, leaving an unencumbered opening with free access to the subsequent field of operation. Any bleeding from the edges of the cut is controlled by the application of the sterilized cocaine solution. The hearing should be then tested and the operation continued, by dividing the tendon of the

FIG. 72.



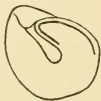

stapedius muscle with the short curved knife or an angular one, "a larger angular knife being subsequently passed behind the incus to ensure separation." At times it is advisable to remove the incus at this step in the operation.

By means of a probe and blunt hook, after testing the hearing, one can then decide whether the stapes shall be mobilized mechanically by dividing the folds in the niche, or by circumcision, or whether it is better to extract it. If the former has been decided upon, the region of the fenestra ovalis should be painted with cocaine, and an instrument, similar to the one devised by Kessel or Politzer, should then be introduced between the crura and the lower wall of the niche, and an

incision made from right to left. If this is not followed by decided improvement, an attempt should be made to stretch the adhesions between the anterior and posterior crura and the walls of the niche.

Before extracting the stapes, it should be mobilized. A blunt hook, curved very slightly backward, is then passed behind the head and between the crura, either from below upward or in the opposite direction. The resistance offered when traction is made varies in different cases. At the moment of removal, however, the *pulse* often becomes *slower* in frequency, but is occasionally accelerated, and at times there is some *vertigo*. Hemorrhage sometimes follows division of the stapedius muscle, but this can usually be controlled by a cotton-tipped probe. Sterilized cotton or gauze should then be inserted in the meatus, and the patient kept quiet for a few days. *The results following extraction of the stapes* have been decidedly *unsatisfactory*, and the *operation of stapedectomy* has been generally *condemned*. Of twenty-one cases reported by Blake, in only three was there any appreciable improvement following the operation, and in but two of them was this gain sufficient to be of material advantage. On the other hand, cases have been reported by other observers in which *alarming symptoms* have been due to this operation, such as *intense vertigo*, *facial paralysis*, and *deafness*. Before resorting to mobilization or excision of the malleus and incus, or removal of the drumhead, every other method of treatment should first be tried, while operative measures should never be considered if there is labyrinthine disease. Moreover, the surgeon should explain to the patient the possible *dangers* of any operative procedure, and he should never make promises as to any perma-

nent improvement in either the deafness or subjective noises. If the patient clearly understands the situation and is anxious and willing, under these circumstances, that an operation on the membrana tympani should be performed, the surgeon should first of all do an "exploratory tympanotomy," by making an incision in the drumhead exactly similar to the one already described (see Fig. 72) in the operation of stapedectomy. Thus the area of the tympanum is exposed at a point where surgical access to it is most desirable, while an incision made at this point affords a stiff flap, the edges of

FIG. 73.



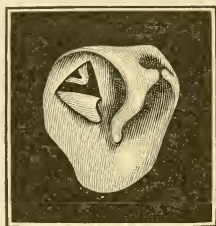

Triangular incision in the posterior-superior quadrant for exposing the articulation of the incus and stapes. (POLITZER.)

which can be brought together and held in position by a paper dressing until the healing, which is usually complete in three days, has been effected. The formation of a cicatrix opposite the niche in the posterior superior segment is also avoided. Another method of exposing the articulation of the incus and stapes is shown in Fig. 73.

In some persons it is necessary to administer an anæsthetic; but, if possible, the operation should be done by injecting a few drops of cocaine into the middle ear through the Eustachian tube or else by the following

method, described by Blake as follows: "In a series of experiments on the progressive growth of the dermoid coat of the membrana tympani, made several years since, it was found that the movement outward from the centre of the membrane at the tip of the malleus toward the superior and posterior periphery was slowest in the inferior third of the posterior segment (A) (see Fig. 74), more rapid in the middle third (B), and most rapid in the upper third (C), and that the rate of movement, as shown by small pieces of paper pasted upon the membrane, bore a proportionate relation to the corresponding degree of vascularity of the three sections mentioned; while a recent series of tactile exami-

FIG. 74.



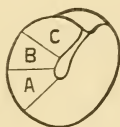

inations shows that the sensitiveness of the posterior segment of the membrana tympani has the same relative correspondence, and therefore that an incision begun opposite the round window causes increasing pain as it is extended upward and forward along the periphery." A preliminary incision 2 mm. in length is first made close to the posterior periphery, opposite the round window, and to this a 2 per cent. solution of cocaine should be applied. After waiting a minute, the cut should be extended upward in the direction already described, and cocaine should again be applied as before. By this method the incision can gradually be extended, without much if any pain, to a point opposite the centre

of the posterior ligament of the short process. Tests of hearing should now be made, so that the surgeon can determine as to the advisability of further operative procedure. He may decide to divide the tendon of the tensor tympani and mobilize the malleus, or he may divide adhesions which bind the malleus and incus to the walls of the tympanum, or he may mobilize the incus or stapes, or he may conclude to excise the malleus or incus, or both of these. *Operations performed under the most favorable circumstances, although followed by temporary improvement at times, do not offer much hope to the patient, if he is a sufferer from chronic non-suppurative otitis media.* Surgeons generally are opposed to any radical operation on the membrana tympani or ossicula in this disease.

### OTALGIA.

In this affection, an examination made with the head-mirror and speculum will show an absence of every sign of inflammation of the auditory canal or drumhead. The pain is usually referred to the ear, but it is reflex, and most frequently due to the irritation caused by the presence of decayed teeth. It may also arise from some laryngeal irritation.

The pain may be localized in the external or middle ear, being due to an affection of the sensory nerve or nerves supplying the ear, the most frequent causes of such neuralgia being hysteria, cold, inflammation of the nerve-trunks, and pressure on them from tumors of the brain or from caries and necrosis of the temporal bone. Ootalgia is at times connected with neuralgia of the fifth nerve. Neurasthenic patients who have chronic catarrhal otitis media occasionally complain

of pain over the mastoid process which is neuralgic in character.

### CLICKING TINNITUS.

This is an objective form of noise which is often audible to the surgeon as well as to the patient. In some instances it can be heard a few feet from the patient, while in other cases it can be detected only with the aid of the diagnostic tube. This clicking noise, which has sometimes a metallic sound, can at times be produced at will by the patient, but it is not generally under his control. It is an infrequent form of tinnitus which may cease at times, only to return again. The opinion is held by some otologists that the noise is due to spasmodic action of the tensor tympani or stapedius muscles. It is more probable that it is caused by a spasmodic contraction of one or more of the palate muscles, whereby the mouth of the Eustachian tube is opened and shut, particularly if the mucous membrane is sticky from the presence of mucus. The treatment consists in relieving the catarrhal condition and the administration of tonic remedies, especially strychnine.

## CHAPTER IX.

### OTITIS MEDIA PURULENTA CHRONICA, OR CHRONIC PURULENT OTITIS MEDIA, OR CHRONIC SUPPURATIVE INFLAMMATION OF THE MIDDLE EAR.

THIS disease is one of the most important ear affections that can claim the attention of the otologist, and is very frequently met with among the poorer classes, owing to neglect of treatment, for there is on the part of a great many persons a strong superstition, as it were, against "checking any discharge from the ear," for fear that some serious disease will attack some other part of the body. Beside, the advice is often given to patients who are suffering from this affection that they will "outgrow" the discharge, so that, as a result, the surgeon often finds great destruction of the drum-head, a carious condition of the ossicles and temporal bone, and occasionally some intracranial complication. Of 234 patients suffering from chronic purulent otitis media, large granulations or polypi were found in the middle ear or external meatus in twenty-four cases, the discharge being of long duration, offensive in character, and associated with more or less caries of the ossicula and walls of the tympanum. Among the most frequent causes, beside cold and influenza, were scarlet fever, diphtheria, whooping-cough, measles, teething, meningitis, tuberculosis, nasopharyngeal catarrh, and adenoid growths.

Since scarlet fever, measles, diphtheria, and the influenza are responsible for most of the cases of acute as



well as of chronic purulent otitis media, it is of the greatest importance that the ears should be frequently examined during the course of one of these diseases. Prompt and early treatment will often effect a cure. Neglect of treatment, or "letting the ears take care of themselves," results, as a rule, in chronic purulent otitis media, with caries of the ossicula and other complications.

If a free incision is not made and proper drainage from the middle ear established in a case in which muco-pus is contained within the tympanum, there is then great danger, especially in the exanthematous diseases, that the acute inflammation will become chronic. The pus, not having a free exit, forms caseous masses in the attic and antrum, leading frequently to inflammation of the mastoid cells.

**Anatomical Appearances.** The mucous membrane of the middle ear becomes much thickened, due to infiltration with round cells and to the enlargement of the bloodvessels and the formation of new ones. The epithelium frequently changes its character, so that, instead of being ciliated, it becomes epidermal, the epidermis extending from the external meatus into the tympanum. The mucous membrane is usually of a deep red color, and granulations are often found on its surface, while in the deeper layers the lymphatic vessels are usually enlarged.

As a result of chronic suppuration, beside granulations and polypi that frequently develop from the mucous membrane, one notices connective tissue bands that bind together the drumhead and ossicula to the walls of the middle ear. These new formations are permanent, as a rule. In some cases there are ulcera-

tions in the middle ear, as well as a carious condition of the ossicles and tympanic walls.

There may be a small perforation of the drumhead, or the loss of substance may be extensive, so that a mere rim of the membrana tympani remains. The drumhead may or may not be considerably swollen or thickened, with hypertrophy of the dermal layer. There may also be calcareous deposits between the layers or an excessive development of connective tissue. After cessation of the discharge, the perforation either remains open or else is closed by thin cicatricial tissue, which frequently adheres to the wall of the middle ear. When a rim of membrane remains in the upper part of the middle-ear cavity, the long handle of the malleus usually rests against the inner tympanic wall. (See Plate II., Fig. K.) The tympanic end of the Eustachian tube is generally swollen, and the glands are enlarged, so that the calibre of the tube is frequently diminished. Occasionally, however, but very infrequently, the tube is dilated.

**Symptoms.** If there is a free exit for the pus, the patient does not usually complain of any pain. If, on the other hand, there is an obstruction to the escape of pus, which is due to the presence of granulations or polypi, and if there is caries of the temporal bone, not only severe pain occurs, but unpleasant symptoms are complained of, such as oppression and a feeling of fullness in the head and ear. The pus may be prevented from escaping on account of a small perforation, or there may be inspissated masses in the tympanum. Obstruction to the escape of pus may also give rise to vertigo, nausea, vomiting, a staggering gait, great tinnitus, facial paralysis, and, in extreme cases, choked

disk and retinitis. In such cases, when free drainage has been established and all granulations have been removed, these symptoms will disappear, unless the labyrinth has become involved or some intracranial complication has developed. Tinnitus is not usually so troublesome in chronic otorrhœa as in chronic catarrhal otitis media.

The deafness varies very much in the same individual, depending largely on the amount of secretion, the extent of the swelling of the mucous membrane, and also as to whether the Eustachian tube is patent or not. In some cases, especially of scarlet fever, diphtheria, typhoid fever, and syphilis, the deafness is very great. This is occasionally due to implication of the labyrinth, or to the ossicles being bound down by adhesions, or to ankylosis of the ossicula. As the mucous membrane is apt to be more swollen during damp and cold weather, the hearing is usually better when the atmosphere is warm and dry. The deafness is sometimes more marked after cessation of the discharge, a phenomenon which is probably due to the fact that the newly-formed connective tissue bands are more tense after the suppuration has stopped, since the hearing often is markedly improved when the discharge reappears and the connective tissue becomes relaxed.

Bone conduction, as a rule, is excellent in chronic otorrhœa, as shown by Weber's and Rinné's tests, except when the labyrinth is implicated.

**Character and Amount of the Discharge.**—The secretion from the ear varies very much in its character and amount, being thin and watery in some cases and thick and stringy in others. At first, when the inflammation has become chronic, and before granulations or

polypi have formed or the bone has become necrotic, the discharge is apt to be yellowish, laudable pus. It is usually more copious in children than in adults. In some cases in which there is a nasopharyngeal catarrh, there are long strings of mucus, which occasionally have to be removed with forceps from the meatus. These cases are often obstinate to treatment. The discharge may also be of an acrid nature, so that the external meatus and auricle are apt to be considerably excoriated.

When blood-corpuscles are mixed with the discharge, it generally denotes the presence of granulations or polypi. The discharge varies in color from a light yellow to a greenish hue. When, however, it is brownish and has a fetid odor, the chances are strongly in favor of the existence of caries or necrosis of the middle ear or antrum, or possibly of the mastoid cells. A profuse discharge is significant of mastoid inflammation.

**Appearances of the External Auditory Canal and Membrana Tympani.**—When the ear is examined with a head-mirror and speculum, more or less secretion will be found in the external meatus or middle ear, or crusts, due to dried secretion, will be adherent to the inner end of the canal or drumhead. When the secretion is profuse, the dermal layer of the drumhead and external auditory canal will appear macerated, on removal of which the parts beneath will have a red and glistening appearance. One notices exostoses at times on the walls of the bony auditory canal, and the calibre of the latter may be considerably diminished if granulations on its wall coalesce and form bands. In order to secure a good view of the external meatus and drumhead, it is abso-

lutely necessary, first of all, to syringe the ear and remove all secretion and moisture by means of absorbent cotton applied on a cotton-carrier. Boric acid or bichloride of mercury should be used in the solution. The next step in the examination, after inspecting the external meatus, is to note carefully the condition of the drumhead, as well as the site and extent of the perforation. The latter is most frequently found in the anterior inferior quadrant, although it is often observed in the posterior superior quadrant. The perforation may be extremely small, or the entire drumhead may be destroyed, the latter condition being frequently met with in severe cases of scarlet fever and diphtheria. The hole is usually round or oval, but may be semilunar, kidney- or heart-shaped. There may be two or even three openings in the same membrana tympani, but one perforation is the rule. The kidney- or heart-shaped orifice is found generally in the lower part of the drumhead, with the long handle of the malleus dividing it in the centre. When there is considerable loss of substance the handle of the malleus will be in contact with the inner wall of the tympanum. In cases in which the perforation is extremely small, a diagnosis can be made by having the patient try the Valsalvian method, when a small drop of pus will be seen exuding through the aperture, or, by means of the diagnostic tube, the surgeon will be able to hear a perforation-whistle, when the patient inflates the ear by the Valsalvian method, or the surgeon forces the air through by Politzer's method or by catheterization.

When the perforation is a large one the middle ear appears of a deep red color, except in tubercular cases, when it is pale. As the Eustachian tube is frequently

dilated in these cases, a solution syringed into the ear may pass quite readily into the nasopharynx. When there is great loss of substance in the posterior half of the membrane, the incus and the incudo-malleal articulation come into view, and occasionally the foramen rotundum and the stapes in the foramen ovale. After cessation of the discharge, the inner wall of the tympanum often becomes of a whitish-gray color. The drumhead, or whatever remains of it, varies in color from grayish to a dull red. When there is an unhealthy discharge the membrana appears thickened, and the edges of the perforation are red and granular. After cicatrization has taken place, the margins of the orifice gradually become thinner and assume a normal appearance, and frequently become attached to the inner wall of the middle ear, in which case the hearing-power is usually decreased.

#### PERFORATION IN SHRAPNELL'S MEMBRANE.

A perforation in the membrana flaccida is occasionally overlooked, owing to the fact that there may be another perforation in the membrana vibrans. It is most important to remember in this connection that in about 70 per cent. of all cases there are certain folds or reduplications of mucous membrane, horizontal in position, in the upper part of the normal cavity, which interfere with the proper drainage of the tympanic attic. Beside these folds in the neighborhood of the attic, there are others irregularly placed about the round window and stapes, and still others, but principally striæ, very near the mastoid antrum. There are cases in which great congestion and swelling of these folds



take place, in which all communication with the mastoid cells is cut off. An examination of such a case will reveal an otherwise normal membrana vibrans, except that there is great congestion in Shrapnell's membrane and along the handle of the malleus. Such inflammation is occasionally observed in patients who are suffering from nervous exhaustion. The pain is apt to be very severe, and follows a feeling of fulness in the ear. The proper treatment consists in a free incision along the upper border of the drumhead from the short process carried backward and sufficiently deep to divide the layer of vessels that assist in forming the inner manubrial plexus. When the patient performs the Valsalvian experiment, or the surgeon inflates the ear by Politzer's method, the air does not, as a rule, pass through a perforation in the membrana flaccida.

The danger of inflammation in this portion of the drumhead consists in the fact that there is great difficulty in draining the attic, and, as the pus is likely to decompose rapidly, the result is that caries of the ossicles is liable to follow, with more or less loss of hearing. Unless a *free incision* is made at an early date in the drum membrane, the inflammation may extend to the antrum and mastoid cells, or a carious opening may occur in the thin plate of bone forming the roof, and give rise to epidural abscess or to a temporo-sphenoidal abscess, as happened in a case of mine, to which reference is made in the chapter on Brain Abscess. In a certain number of cases, perforation of Shrapnell's membrane is the result of a general purulent otitis media, the inflammation ceasing in the tympanic cavity, but remaining obstinate in and about the attic. The



perforation may be a small one, or the entire membrana flaccida may be destroyed. As a result, loss of bony substance takes place, so that a considerable portion of the attic is disclosed. Granulations or small polypi are frequently found in this region. If the discharge is checked the movement of the ossicula is much hampered, frequently by thickening of the folds of mucous membrane and by adhesions.

**Diagnosis.** In making a diagnosis of perforation, it is always important to touch with a probe the different parts of the drumhead and middle ear, not only to see if a carious spot can be found, but also, when cicatrices of the drum membrane have taken place, to determine whether there is adherence of the cicatrix to the bony wall. In this connection, Siegle's otoscope will also aid in determining this point. With the probe the surgeon can frequently decide as to whether there is ankylosis of the ossicles, and whether the small bones are bound down by connective tissue bands. The disturbances of hearing are apt to be very marked in such cases, and especially when connective tissue is found about the fenestræ rotunda and ovalis. Connective tissue bands sometimes become calcareous or ossified, in which case the degree of deafness becomes extreme.

**Prognosis.** The deafness, after cessation of the discharge, frequently remains stationary. In other cases the degree of deafness progresses steadily, which is due to increased rigidity of the newly-developed connective tissue or to ankylosis of the ossicles, or possibly to involvement of the labyrinth. As long as there is a discharge from the ear the patient should be impressed with the importance of having the ear properly cared for, since neglect of treatment is likely to lead to some

dangerous complication. The state of the general health is to be especially considered in regard to the prognosis. The latter is much more favorable when the disease occurs in a person of good health than in one suffering from tuberculosis, syphilis, the exanthematous diseases, diphtheria, typhus and typhoid fevers.

Unfavorable symptoms are a profuse discharge of long standing, and especially if it has a fetid odor, continued pain, narrowing of the external meatus, drooping of the posterior upper wall of the external auditory canal, a brownish discharge from the admixture of blood-corpuscles, the presence of cheesy masses in the discharge, and granulations and polypi.

**Treatment.** To properly treat the ear, it is of the first importance (1) to remove thoroughly all secretion from the tympanum and external meatus; (2) to establish as perfect drainage as possible; (3) to check the discharge and bring about cicatrization of the perforation. One should, first of all, syringe the ear with water that has previously been boiled or that contains boric acid in solution (10 grs. to 5j), or carbolic acid (2 per cent.), permanganate of potash (5 per cent.), or bichloride of mercury (1 : 3000). The latter is indicated in all cases in which micro-organisms are present in the discharge, especially those found in cases of scarlatina, diphtheria, or influenza. There is one precaution that should be taken in regard to the use of bichloride of mercury in chronic otorrhœa, which is, that great care should be used in the case of children and also in all individuals in whom the Eustachian tube is dilated, for in such the solution is apt to enter the nasopharynx. It is well, therefore, in order to avoid this accident, to use but little force, and also to

incline the patient's head toward the affected side. The ear should never be forcibly syringed, for fear of causing vertigo. After all secretion has been syringed out, the external meatus and middle ear should be dried as thoroughly as possible by means of absorbent cotton on a cotton-holder. The cotton should be gently pushed down to the membrana tympani and rotated, in order to absorb the secretion. When the perforation is large the purulent discharge can frequently be forced out of the middle ear by means of Politzer's method of inflation, or by the use of the catheter, or it can be removed through exhaustion of air by means of Siegle's pneumatic speculum. Another method consists in forcing a stream of water, containing common salt or boric acid (grs. x to 5j), through the Eustachian catheter and middle ear, especially if there are accumulations of caseous or cholesteatomatous masses in the tympanic cavity. The syringe can be attached to the catheter by means of soft rubber tubing.

When the discharge is profuse, the ear should be syringed or douched at least three or four times a day ; otherwise, less often. It is difficult for the patient to syringe his own ear satisfactorily. When intrusted with a syringe, the best one is that made of hard rubber, with a large blunt point. A soft-rubber bulb-syringe is also a perfectly safe one.

After thorough removal of all secretion, the next step in the treatment consists in the instillation of astringent solutions containing either zinc sulphate, copper sulphate, or lead acetate, three to eight grains to the ounce of water, with the addition of a drachm of glycerin. The solution should always be warmed first, as cold is apt to cause pain or dizziness. When the perforation

is small the solution will frequently not enter the tympanum, unless the head is held to one side and the ear is inflated by the Valsalvian or Politzer methods, thus allowing the fluid to pass in when the air-bubbles escape. As thorough drainage is essential, it is much better, when the perforation is small and the discharge profuse, to enlarge the orifice by incising it. When this has been done, solutions can be more thoroughly applied to the middle ear. A solution that is especially beneficial in uncomplicated cases is one containing boric acid, grs. xv; zinc sulphate, grs. viij; glycerin, ʒj; water, ʒj.—M. The solution should be instilled into the ear several times a day. When zinc sulphate does not seem to check the discharge, then copper or lead should be substituted. If the perforation is large, and the surgeon can see the patient frequently, the so-called dry treatment is generally much more satisfactory than the use of drops. Frequent syringing of the ear often keeps up the discharge in many cases, so that it becomes necessary to resort to the so-called dry method, which consists in the insufflation of boric acid or some other powder into the middle ear, after the secretion has first been most carefully removed by syringing and the use of absorbent cotton on a probe. Finely-powdered boric acid should be blown through a speculum into the middle ear by means of a powder blower. The powder should never be packed in, for fear of preventing the escape of the pus, and thus inducing septicæmia. Beside boric acid, other powders are frequently used, such as iodoform, especially in cases of caries or syphilitic diseases, or boric acid and iodoform mixed in equal parts, or equal parts of boric acid and zinc oxide. Iodol is sometimes substituted for iodoform, but it is

not as efficient in its action. The ear should be cleansed and the powder insufflated once a day, and less frequently as the discharge becomes diminished in quantity. Occasionally, after several insufflations of powder, the discharge ceases. The dry treatment is not indicated, as a rule, when there is considerable mucus or when the perforation is small. After the canal has been filled with powder a piece of aseptic absorbent cotton should be placed in the meatus.

When granulations have formed and the mucous membrane is considerably swollen, great benefit will follow the *instillation of alcohol* into the canal. Being a stimulant, as well as an antiseptic, its use is particularly indicated in cases in which the discharge contains cheesy masses. Soft granulations shrivel up and frequently disappear, while the alcohol forces its way into the various bony cavities. Pure alcohol should not be used where there is acute congestion or any symptoms of mastoid tenderness, and as it frequently causes severe pain, it should always be diluted with water at first and gradually increased to its full strength. The alcohol drops should be used at first two or three times a day, and gradually less often as the discharge becomes less. It is well to combine boric acid with the alcohol in the proportion of grs. xv to ʒj. When the secretion has a bad odor, iodoform or iodol should be substituted for the boric acid. It is generally considered best not to carry out this method of treatment when caries exists.

In cases in which there is a swollen condition of the mucous membrane, nitrate of silver (grs. x-xx to water ʒj) is sometimes used to advantage. The secretion in the ear should be first removed by syringing, and then application made to the middle ear by means of cotton

on a cotton-carrier. The contraindications to its use are the presence of large granulations, a small perforation of the drumhead, and caries of the temporal bone. To prevent the discoloration of the skin of the meatus, which is likely to follow its use, the surgeon should make an application of a solution of iodide of potash to the walls of the canal.

It is impossible, however, to tell at a first examination just what plan of treatment should be followed. After trying the dry method, a change to the instillation of astringent solutions, or of alcohol, will frequently bring about excellent results, and *vice versa*.

### THE WICK TREATMENT.

This method consists in the introduction of a strip of boric acid or iodoform gauze, or a long, wick-shaped piece of absorbent cotton, into the external auditory canal down to the perforation in the drumhead. The gauze or cotton-wick should be changed several times during the day, if saturated with discharge. It is obviously necessary to syringe away all secretion and to dry the canal and middle ear, if possible, before introducing the gauze or cotton-wick.

When granulations spring from the drum membrane or the cavity of the middle ear, which do not shrivel up under the alcohol or dry methods of treatment, and especially in cases in which the mucous membrane of the tympanum is studded with numerous excrescences, which give it a granular appearance, it then becomes advisable to destroy these granulations by means of caustics or by the galvano-cautery, or by scraping them away with a sharp spoon or curette.

Caustics should not be applied except in those cases



in which the granulations can be easily seen, while great care should be exercised not to touch the external meatus with the caustic solution. The application of liq. ferri sesquichloridi is sufficient in some instances to cause the granulations to disappear. The solution should not be used again until the eschar has come away.

Nitrate of silver or chromic acid, fused on the end of a probe, is indicated in some cases, and particularly the acid, which penetrates more deeply into the tissues, but which causes more pain. Before touching a granu-

FIG. 75.



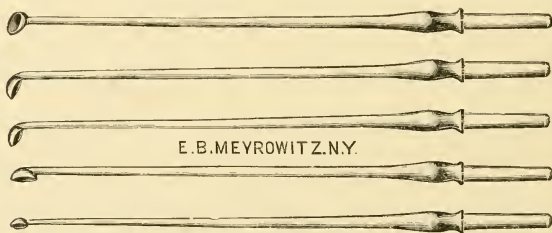

Poltzer's sharp spoons.

lation with chromic acid the mucous membrane should be swabbed with an 8 per cent. solution of cocaine.

Some prefer the galvano-cautery. It gives rise to more pain at the time of its application, but the granulations are more thoroughly destroyed, while there is usually no reaction. Scraping the granulations away with a sharp spoon (see Fig. 75) is one of the best methods, and instruments of different sizes and shapes have been devised for removing not only granulations on the drumhead or tympanic walls, but also those on the ossicles and in the attic. The walls, when carious,



can also be scraped at the same time, a procedure which often hastens the cure.

When the perforation is in *Shrapnell's* membrane, the first indication for treatment is to drain the attic, and if the perforation is a small one, it should be enlarged so as to enable the surgeon to wash out the attic and Prussak's space with a canula and middle-ear syringe (Fig. 76). For this purpose a 1 : 3000 bichloride solution is the best, or a solution containing carbolic acid. After thorough removal of all secretion or caseous

FIG. 76.



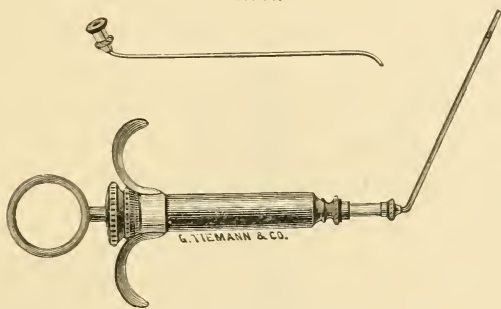

Blake's middle-ear syringe.

masses, astringent solutions containing zinc, copper, or lead should be injected into the attic by means of the middle-ear syringe, or alcohol and boric acid, or alcohol and iodoform, should be substituted according to the indications. Finely-powdered boric acid is sometimes insufflated through a slender canula.

But little force should be used in syringing, as the patient is likely to complain of considerable vertigo. The apparatus (Fig. 77) devised by the late Dr. J. Hewitt is an admirable one for washing out the attic, and especially so after removal of the ossicles. The

tubes are of glass and can readily be kept clean. By having a long piece of tubing attached to the bulb, the latter can be placed on the floor and compressed by the foot, so that both hands of the surgeon remain free.

If after several weeks' treatment by means of instillation of drops and the use of powders the discharge remains the same and the odor is fetid, the surgeon should then remove the carious ossicles and scrape the attic. It is in the surgical treatment of these cases, in which the

FIG. 77.



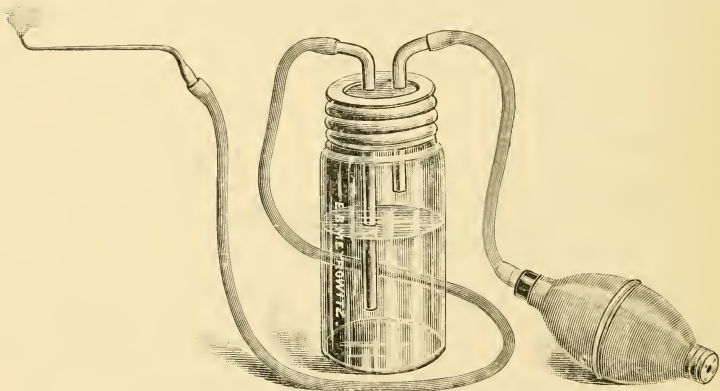

Hewitt's apparatus for washing out the attic.

suppuration is kept up by a carious condition in the upper portion of the middle ear and the antro-attic and walls of the middle ear, that one is apt to obtain very brilliant results. When the suppuration is limited to the upper portion of the tympanum, a cure can undoubtedly be effected in a certain number of cases by excision of the carious ossicles and by scraping and curetting the attic. In most instances there follows an improvement in the hearing.

There are, however, a large number of cases of long-standing suppuration where removal of the ossicles does not go far enough, and where it is much better to cut down on the antrum from behind the auricle and perforate the bone with chisels and mallet. Beside excising carious ossicles, one can by this means reach the antrum much more readily, and thus remove any cheesy matter, which so often collects in this cavity.

After such an operation, viz., excision of the ossicles, the discharge does not cease at once in the majority of cases. It is usually necessary to continue the treatment previously described—namely, washing out the attic with the middle-ear syringe and using solutions and powders—before a complete cure is established.

The operation of removal of the hammer and incus is indicated not only in cases of perforation of Shrapnell's membrane, in which the secretion has persisted in spite of long-continued antiseptic treatment, but also in those cases of chronic otorrhœa in which there is but a rim of membrane left in the upper part of the tympanic cavity, and in which there is evidently some obstruction to the escape of the pus, which, becoming stagnant in the attic, causes caries of the ossicula and attic walls. Where cholesteatomatous masses form in the attic the operation is likewise indicated.

**Operation.** The external auditory canal should first be syringed with a bichloride solution 1:3000, and afterward carefully dried with absorbent cotton applied on a cotton-holder. All instruments used should be thoroughly sterilized. As the operation is a painful one, it is usually best to anæsthetize the patient, although in some adults, who are not of a nervous temperament, cocaine may be locally applied. An incision should

then be made in the drumhead along its upper border close to the bony wall, and the attachments of the mal-

FIG. 78.



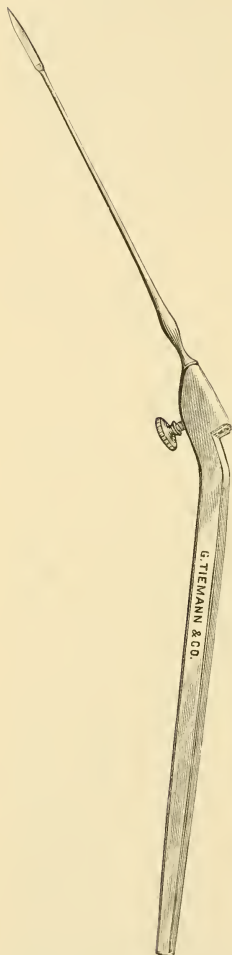

Author's knife for incising the membrana tympani and for dividing adhesions.

FIG. 79.

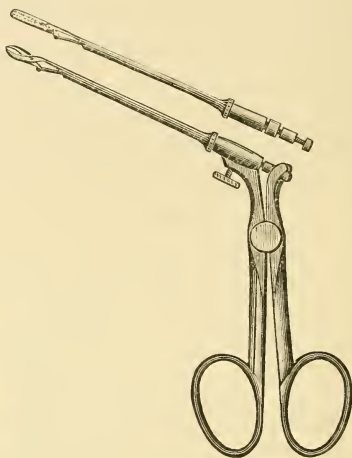

Politzer's forceps.

leus, the ligaments, and the tensor tympani muscle carefully divided with a knife, as represented in Fig. 78. There is usually considerable hemorrhage, which impedes the progress of the operation. Syringing with hot water will frequently control this. If not, the canal should be plugged with strips of iodoform gauze and the operation suspended for a few moments. The blood should be wiped away frequently with absorbent cotton on cotton-holders, so that the sur-

geon can see the different steps of the operation. The head of the malleus should be disarticulated from the incus and then seized with a pair of forceps (see Fig. 79) and removed. When there are adhesions, these must be divided before attempting to extract the hammer. To remove the incus is a more difficult matter. If the long process can be seen it should be seized with a pair of forceps, after the connection between the incus and stapes has been divided by a knife. When this is impossible, an incus-hook should be carefully introduced in the upper part of the tympanic cavity behind the incus, and

FIG. 80.



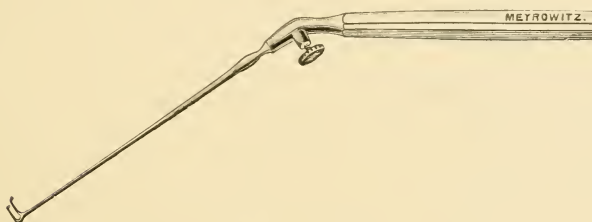

Hewitt's incus hook.

the latter should be pulled downward and forward. An instrument that is well adapted for this purpose is the incus-hook devised by the late Dr. J. Hewitt, shown in Fig. 80. The hook is passed upward behind the incus, and then brought directly outward and downward. The incus is more apt to be carious than the malleus, and frequently the incus cannot be found. After excision of the ossicles, the attic should be carefully curetted to remove all granulation tissue, great care being taken not to injure the facial canal and nerve. The external meatus should then be syringed with bichloride solution, and a strip of iodoform gauze pushed down to the

middle ear, and a piece of absorbent cotton inserted outside of this.

Beside removal of the carious ossicles and scraping of the tympanic cavity, it is advisable in some cases in which there is caries of the bony wall just above and bordering on the perforation in Shrapnell's membrane, to remove this with a sharp spoon or by means of a pair of forceps especially designed for this purpose.

### ATTENTION TO THE GENERAL HEALTH.

When the discharge from the middle ear has been checked (in cases of chronic suppurative otitis media), a child previously pale and anæmic often assumes a healthy appearance, so that it is important first of all to arrest the discharge, and particularly to remove all caseous masses, which, if absorbed, may lead to tuberculosis. I have seen the health of a tuberculous patient greatly improved after the removal of softened bone and cheesy masses from the mastoid cavity. It becomes the duty of the aural surgeon not only to arrest the discharge and to improve the hearing, but also to inquire most carefully into the patient's general health. Errors of digestion should be corrected. Strumous children should be given cod-liver oil, syrup of the hypophosphites, or syrup of the iodide of iron. Many patients suffering from chronic otorrhœa are broken down in health, or sufferers from tuberculosis or syphilis. Change of climate is often desirable, especially for those who are afflicted with catarrh.

The surgeon should never fail to examine carefully the nasopharynx, especially in children, to see if there are adenoid growths or enlarged tonsils.

Proper treatment of the nares and nasopharynx is

indicated in all cases whenever required, by means of sprays, by the removal of spurs on the septum, etc. (See chapter on Nasal Diseases.)

### ARTIFICIAL MEMBRANA TYMPANI.

Yearsley, in 1848, recommended the application of a ball of cotton to a drumhead that had been partially destroyed, for the improvement of the hearing-distance, while in 1852, Toynbee gave to the profession the arti-

FIG. 81.



Toynbee's artificial drum membrane.

FIG. 82.



Artificial membrana tympani for use in practice among the poor. (POLITZER.)

ficial drum membrane which bears his name (see Fig. 81). It consists of a round disk of thin rubber about 6 mm. in diameter, attached at the centre to a piece of wire, by means of which the artificial drum membrane can be introduced in the canal and properly applied.

Politzer has devised another form of membrane, consisting of a piece of rubber 1 em. long, which is cut from the side of an India-rubber tube 2-3 mm. in thickness. The lower end, being perforated, is fixed to a moderately strong wire (see Fig. 82). This appli-



ance, being inexpensive, is especially adapted for use among the poor.

A very simple device for improving the hearing consists of a piece of rubber tubing, which should be cut off to correspond to the length of the external auditory canal, and so rounded at the inner extremity as to rest against the remnant of the drumhead.

Hassenstein has invented a pair of forceps for grasping a finely-rolled, wick-shaped piece of wadding.

Ch. Delstanche uses a ball or roll of cotton which has been twisted about a thin wire, and which the patient can be taught to make for himself. Toynbee's membrane is seldom used at the present day, as its application seems to cause irritation of the external meatus and of the drumhead, and, beside, patients often complain of a disagreeable noise in the ear while talking or eating. The cotton ball or wick, on the other hand, can be used even when there is slight moisture, as this will be absorbed by the wadding. The borated cotton, or cotton soaked in astringent solutions, or smeared over with vaseline, can be used according to the condition of the middle ear.

The patient should be instructed by the surgeon to introduce the artificial membrane by means of Hassenstein's forceps, or other instruments adapted for the purpose, and he will soon become very proficient in applying the membrane to the exact spot at which the hearing is improved.

The first application of an artificial membrane may not be followed by improvement, so that the surgeon should make several attempts before deciding as to whether it is indicated or not.

Different views have been expressed by surgeons as

to the mode of action of the artificial membrane, some holding that it is simply necessary to close the perforation, while others believe the improvement in hearing to be due to the pressure exerted against the remnant of the drumhead and ossicles. The latter view is probably the correct one, as the improvement in the hearing often follows when pressure is made just over the stapes. The artificial membrane should be tried in all cases in which local treatment has failed to improve the hearing-distance. It should never be used in the case of children or when there is much if any discharge. It is contraindicated when it causes irritation or inflammation or any dizziness.

As the artificial drum membrane is liable to cause a certain amount of irritation, it should be applied and left *in situ* for an hour or so at first, and the time gradually increased each day. The cotton must be changed as often as it becomes saturated with any discharge, and in such cases the ear should be syringed and dried before it is reapplied.

After the patient has learned the mode of application of the membrane he will be able to change it frequently himself. It is often advisable for him to do this each day.

In a case of permanent perforation of the drumhead, cicatrization of the same may at times be brought about by touching the edges with nitrate of silver fused on the end of a probe, or by scarification of the drum membrane, while incisions made near the opening occasionally produce a similar result. Another procedure (Blake) consists in the application of a disk of paper a little larger than the perforation to be covered.

Ordinary writing-paper is used for this purpose, because (1) any desired thickness can easily be procured,

and (2) the sizing, used in finishing the paper, when moistened is sticky enough to make the paper adhere to the membrana tympani. Such a disk is best introduced by means of a probe tipped with cotton and dipped in water, so that the paper adheres to the moistened cotton until it comes in contact with the membrana tympani. The disk of paper should then be firmly pressed into position by a cotton-holder tipped with dry cotton. The paper dressing is useful in only a limited number of cases, viz., those in which the perforation is small, and the inflammation has subsided, and there has been cessation of the discharge, the external surface of the drumhead having resumed a normal condition. It can also be applied to advantage in cases of rupture or mechanical injury, the paper dressing keeping the edges of the wound in apposition. Such a disk of paper will remain *in situ* until either the perforation (a small one) becomes closed or until some slight discharge from an inflammatory process washes it away.

In cases in which the defect in hearing seems to be dependent on a relaxed cicatrix, as shown by increased impairment of hearing when the cicatrix bulges out, and by an improvement when it returns to its position again, an attempt is sometimes made to bring about contraction of this relaxed tissue by means of multiple incisions made in the cicatrix with a fine needle.

There is usually more or less disturbance of hearing, not only during the course of the suppuration, but also after cicatrization has taken place. Improvement of hearing follows in some cases from the use of Siegle's otoscope, or, better still, Delstanche's masseur, especially when the deafness is dependent on adhesions that can

be broken up by the rarefaction or condensation of air in the external meatus. The pressure probe (Luce) is useful in other cases, although the improvement in hearing, that at times is very marked, does not as a rule continue. The probe consists of a round cup-shaped disk which is attached to a long handle, and which works on a spring. The disk is placed usually on the short process, and intermittent pressure is made on this spring.

#### **DIVISION OF ADHESIONS. EXCISION OF OSSICLES.**

As the result of adhesions due to chronic purulent otitis media, permanent disturbances of hearing remain; also, occasionally, distressing tinnitus or vertigo, unless relieved by an operation.

The ossicles may be so bound together and to each other that nothing but a radical operation will afford any relief. No definite promise should be made to the patient as to any permanent improvement in the hearing or the tinnitus or vertigo, but it may be stated, as a general rule, that when the bone conduction is better than the aerial conduction, and the ossicles are bound down by adhesions, as a result of chronic suppurative otitis media, the hearing is generally improved by an operation. The nature of the adhesions should first be determined by means of Siegle's otoscope and a probe. With a suitable knife, band-like formations between the handle of the malleus and the incus and stapes should be divided, as well as adhesive bands between the ossicles and tympanic walls. In some cases the hearing shows a permanent improvement, while in others it is but temporary. If division of adhesions and mobilization of the stapes are followed only by a

temporarily improved condition, and the patient is willing to undergo a further operation, then the malleus and incus should be excised. The different steps in this operation have already been described. (See pages 236 and 257.)

### CHOLESTEATOMA AND EPITHELIAL MASSES IN THE TYMPANIC CAVITY.

During the course of chronic suppurative otitis media there are found at times in the secretion masses of epithelial cells, not only in the external meatus, but also in the middle ear. The patient may not suffer any particular discomfort, and these epithelial scales may be found in the discharge for years. If, however, there is any hinderance to the escape of the pus, these masses often form a large plug and give rise to considerable pain and pressure symptoms, such as vertigo and vomiting. If not removed they lead to ulceration of the bone or to an intracranial complication. When the disease is limited to the attic, there being a small perforation in Shrapnell's membrane, caries of the ossicula is apt to occur, or the disease is likely to extend to the brain through the tympanic roof.

The term cholesteatoma is applied generally to a collection of epithelial cells, round or polygonal, arranged in concentric layers, and mixed with fat-globules and crystals of cholesterin. Sometimes the whole mass is covered by a pearly, shining membrane.

There is a great difference of opinion among pathologists as to the formation of these masses, some maintaining that a cholesteatoma in the temporal bone is of heteroplastic formation, while others consider it to be a retentive tumor. Still others believe these scales to be

formed in the external meatus and to extend through a perforation into the middle ear and antrum. As opposed to this latter view, it may be stated that a case of cholesteatoma of the tympanum has been reported without any evidence of suppuration of the middle ear or perforation of the drum membrane. Such cases are extremely infrequent, however, as cholesteatoma is usually observed in cases of chronic suppurative otitis media.

A cholesteatoma may be found in the middle ear, antrum, or mastoid cells, the latter being the most frequent seat of the disease. In some cases the cholesteatoma is of small size, while in others it is very large, leading to more or less destruction of bone from pressure and absorption, or there may be extensive caries. The middle ear, antrum, and mastoid are sometimes transformed into one large cavity, or there may be considerable destruction of the margo tympani, or of the posterior and superior bony walls of the external meatus.

The symptoms vary according to the size and nature of the collection of scales. There is generally a feeling of fulness or heaviness, or there may be considerable pain, headache, and vertigo. The cholesteatomatous masses either escape through the perforation, or they are apt to extend to the antrum and mastoid cells, and to lead to mastoid disease or some intracranial complication, so that an operation becomes necessary. The pus not being able to escape may give rise, through absorption, to septicæmia or pyæmia, or meningitis may follow, or cerebral abscess, or sinus phlebitis, or severe hemorrhage from erosion of the lateral sinus or carotid artery.

It is very important to make an early diagnosis of cholesteatoma, as the disease is a destructive one, and



radical treatment is required at an early date if one is to establish a cure. The diagnosis can only be made with certainty when the surgeon can see masses of epithelial cells either in the external meatus or else protruding from a perforation in the drumhead. Fistulous openings occur in the bony meatus in some cases. When there is a considerable discharge of epithelial scales from the middle ear, associated with pain in the mastoid process, it is probable that the latter is involved, and an immediate operation is indicated.

**Treatment.** If there is a large opening in the drum membrane and the cholesteatomatous masses are not excessive, an attempt should be made to wash out the tympanum with a bichloride solution by means of the middle-ear syringe (see Figs. 76 and 77). When the perforation is small and is in Shrapnell's membrane, it should be enlarged and the attic irrigated in the same manner. This plan of treatment should not be continued for a long time unless decided improvement ensues, on account of the complications likely to develop. If the patient complains of pain or dizziness, and the cholesteatoma is in the antrum or mastoid process, the operation of opening the antrum and cells should be performed at once (see chapter on Mastoid Diseases), so that the cholesteatomatous masses can be reached and scraped away with curettes. If the ossicles are found carious they should be excised and the attic curetted, great care being taken not to injure the facial nerve. In certain cases, when the disease is limited to the middle ear, attic, and antrum, Stacke's operation is indicated. This operation is described in the chapter on Mastoid Diseases.



## CHAPTER X.

### GRANULATIONS AND POLYPI—CARIES AND NECROSIS OF THE TEMPORAL BONE.

#### GRANULATIONS AND POLYPI.

GRANULATIONS should be considered under the same classification as polypi, for they are observed generally in connection with chronic otorrhœa, and, beside, a granulation may develop into a polypus. Occasionally, granulations as well as polypi appear during the course of an acute purulent otitis media; but, as a general rule, they are the result of long-continued suppuration from the middle ear, with or without caries. Large flabby granulations frequently conceal a carious spot either in the bony auditory canal or in the tympanic cavity, or a carious ossicle may be embedded in granulation tissue. Polypi are generally attached to the mucous membrane of the tympanum, less frequently to the wall of the external meatus and membrana tympani. Cases have been reported in which polypi have been found in the tympanic cavity without perforation, but such instances are extremely infrequent. When attached to the external meatus the most frequent site is the posterior superior wall of the bony canal close to the membrana tympani. There may be a perforation in Shrapnell's membrane with a polypus protruding through the opening. Polypi are found simultaneously in the middle ear, on the drumhead, and in the exter-

nal auditory canal. They vary greatly in size, being at times extremely small, or sufficiently large to fill the external auditory canal and to protrude from it. The external meatus is liable to be enlarged by the pressure of the growth. A polypus may be attached by a slender pedicle or by a broad base. There may be but a single one, or there may be several. They vary in shape, being either smooth and club-shaped, or they resemble a raspberry, and have a nobbed and glandular appearance. They are bright red frequently, but when exposed to the air they generally lose their color and become pale and pinkish.

Four varieties of polypi are usually described, viz.:

1. Mucous polypi.
2. Fibromata.
3. Myxomata.
4. Angiomata.

The most frequent varieties are the mucous polypi and fibromata. Myxomata are very rare.

1. *Mucous polypi* are more frequently observed than any of the others, and histologically are identical with polypi found in the nares and nasopharynx. They are formed of a delicate and loose stroma of areolar connective tissue, in which are enclosed round-cells and occasionally a few spindle-shaped cells. These polypi contain numerous bloodvessels, and generally have an irregular surface, due to their papillary and glandular structure. Cysts, considered by some as retention cysts, are found in these polypi. The epithelium on the inner surface is usually of the cylindrical or ciliated cylindrical variety, while that covering the surface exposed to the outer air is pavement epithelium.

A soft or mucous polypus may gradually become

transformed into a fibroma by the bloodvessels becoming obliterated and by the cellular elements becoming changed into spindle-cells and connective tissue fibres.

2. *Fibromata*. A fibroma is covered with pavement epithelium, and is composed of connective tissue with

FIG. 83.



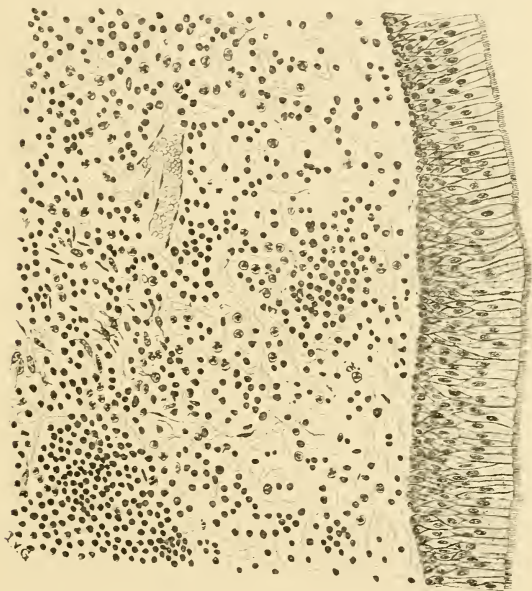

Section of mucous polypus.

spindle-cells interspersed in its meshes. It has fewer bloodvessels than a mucous polypus, and in consequence is paler in color, and does not bleed so readily when touched with a probe. It is of a firm consistency, but does not contain cysts and tubular glands. It is usually attached to the periosteal lining of the tym-

panum or external meatus, and its growth is much slower than that of a mucous polypus.

3. *Myxomata*. Myxomata are observed very infrequently. Histologically, the tumor consists of a multiple layer of pavement epithelium for its external covering, into which flat papillæ project. The stroma is of an homogeneous gelatinous tissue, and contains spindle- and star-shaped cells. There are also round, granular cells with a round nucleus similar to lymph-corpuscles.

4. *Angiomata*. These polypi are very vascular, and consist of a network of blood-spaces which seem to take the place of capillaries. The blood enters these spaces directly from the arteries, and thence goes to the veins and back into the general circulation. When examined under a microscope, the growth is found to consist of bloodvessels connected with a large and irregular central cavity containing fibrous connective tissue.

Although a polypus in the external meatus, as a rule, has its attachment to the osseous wall, it occasionally happens that a large polypus springs from the cartilaginous canal, especially if there is a sinus at that point leading to carious bone.

A granulation or polypus often develops in the auditory canal from a point where a furuncle has existed. A polypus sometimes contains osseous deposits.

**Symptoms.** When granulations or polypi do not interfere in any way with the drainage from the middle ear, there may be no other symptoms except that the discharge contains a little blood. On the other hand, if a polypus prevents the pus from escaping, the patient is apt to complain of a feeling of pressure and heaviness in the head, dizziness, and tinnitus, nausea, vomiting, and even epileptiform symptoms. In extreme

cases, paralysis of one side of the body and anæsthesia of the extremities are due to the presence of polypi. The secretion, by being forced back into the antrum, may become stagnant, so that cheesy masses are formed, the result being caries and necrosis, or mastoid disease, and possibly an intracranial complication. In the report<sup>1</sup> of a case of chronic purulent otitis media occurring in a young man, twenty-four years of age, the symptoms complained of were nausea, vomiting, unsteadiness in the gait, and marked deafness. There was facial paralysis of one side, and both auditory canals were filled with granulations. After removal of all granulations and polypi, so that there was free drainage from each ear, there was a marked improvement in the patient's general health, appetite, etc., a decided change for the better in the hearing, and a disappearance of the vertigo and unsteadiness in gait. The facial paralysis eventually disappeared. Occasionally, but very infrequently, a polypus is cured by spontaneous shrivelling. Polypi sometimes come away in the discharge spontaneously as a result of the growth becoming turned on its axis and the blood-supply being interfered with. Sometimes granulations coalesce, leading to constriction of the meatus and retention of secretion.

**Diagnosis.** In order to make a diagnosis of a granulation or polypus, it is first of all necessary to remove all secretion by syringing. Then the canal should be dried by means of absorbent cotton on a cotton-carrier. The surgeon should be careful to distinguish a granulation or polypus from a bulging drumhead, from which the dermal layer has come away, or from an exostosis,

or a malignant growth (epithelioma or sarcoma). With a good illumination and a probe, one can distinguish an exostosis by its being very hard and immovable, and frequently very sensitive to the touch.

An atheroma or sebaceous tumor of the external meatus, although of very infrequent occurrence, might be mistaken for a polypus. In order to decide the point of attachment of a polypus, the probe should be passed around the growth until the point has been determined. A large granulation or polypus projecting from the external auditory canal has at times the appearance of a furuncle, but a probe introduced into the canal and passed around the growth will aid one in making a diagnosis.

Where the growth is malignant a diagnosis can only be made with certainty when a section of the tumor has been examined under the microscope. One of the most important symptoms, however, is pain, which is usually very severe.

**Prognosis.** The prognosis depends very much as to whether the polypus is attached to the external meatus or tympanic cavity, and also as to whether there is caries of the ossicles and bony walls of the external meatus and middle ear. It is frequently difficult, even with a probe, to determine the point of attachment of a polypus, and in some cases this cannot be ascertained until a portion at least of the growth has been removed. Cases are much more favorable where the polypus is attached to the external meatus, unless associated with caries of the bony wall.

It is stated by some that the appearance of the tumor will aid one in determining the point of its origin — viz., that a red, raspberry-like tumor with an irregular sur-

face springs from the middle ear, but a smooth and pale growth has its point of attachment to the external auditory canal.

**Treatment.** The treatment of granulations is best accomplished by means of (1) curettes or sharp spoons ; (2) caustic applications ; (3) galvano-cautery ; (4) astringent solutions and alcoholic drops.

The speediest and most satisfactory method of removing granulations from the middle ear or external meatus is by means of curettes, sharp spoons, or the so-called ring-knife. The canal should first be cleansed of all secretion and carefully dried, and then a few drops of a 4 to 10 per cent. solution of cocaine instilled warm into the ear. After a few moments the canal

FIG. 84.



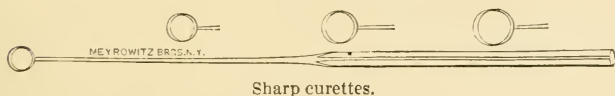

should again be dried and the granulations carefully removed. In the case of children, it is usually advisable to administer ether or chloroform, as it is next to impossible to keep the head still during the required manipulation. Sharp spoons (see Fig. 75) of different sizes and shapes can all be fitted in the handle for the purpose of removing granulations on the tympanic walls, the external meatus, or the drumhead. Sharp curettes (see Fig. 84), of which there are three sizes, as well as the ring-knife of Politzer, are better adapted to certain cases. The latter instrument can be slipped over a granulation, especially when it is attached to the wall of the external meatus. The knife is then withdrawn quickly, by which means the growth is excised



so as to come away on the concave surface of the ring. There are two sizes of the ring-knife, the larger one being 3 to  $3\frac{1}{2}$  mm. in diameter, while the smaller one is from  $1\frac{1}{2}$  to 2 mm.

After removal of the granulations, it is further necessary to cauterize the root or base with nitrate of silver or chromic acid, or to instil into the ear alcohol drops, the latter, however, being contraindicated when there is caries or necrosis. When the patients are of a nervous temperament, it is frequently impossible to scrape away the growth by means of instruments. In such cases the application of caustics should be tried. For this purpose various remedies have been proposed. For small granulations, a drop of tincture of chloride of iron should be applied to the growth, or the latter should be touched with nitrate of silver fused on the end of a probe, the instrument being first heated red-hot in an alcohol lamp, and then dipped into some powdered nitrate of silver. This plan of treatment is advisable, especially when small granulations are attached to the middle-ear cavity or the drum membrane. Chromic acid is a much better caustic, as it penetrates more deeply into the tissues than nitrate of silver. It is important, however, that this acid should only be applied to the polypus itself, and that great care should be exercised not to touch the drumhead or wall of the external meatus, otherwise severe inflammation is apt to follow. A probe should be heated and plunged into powdered chromic acid. The polypus should not be cauterized a second time until the slough has come away. If the acid occasions much pain, the polypus should be swabbed with cotton soaked in boric acid solution, and afterward dried. It is often

advisable to blow into the ear a small amount of boric acid powder after the cauterization.

*Galvano-cautery.* The galvano-cautery is particularly adapted to the removal of large granulations.

The use of alcoholic drops has been described in Chapter IX. These may be employed with excellent results in the case of small granulations, especially when they are soft and flabby. In some cases great benefit will follow the insufflation of equal parts of zinc oxide and boric acid powder. The same powder is often used after granulations have been excised with instruments.

FIG. 85.



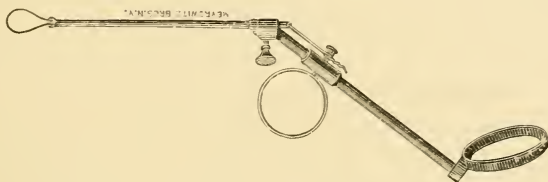

Blake's polypus snare.

**Treatment of Polypi.** Whenever a polypus is large, and particularly if it has a pedicle, the best method of removing it is by means of Blake's snare. The instrument (Fig. 85) consists of a metal canula through which a loop of wire is drawn. Instead of having both ends of the wire wound around and fastened to a slide-ring, as was formerly in vogue, there is substituted a cleat, around which one end of the wire should be securely fastened; on the side of the shaft is a similar cleat to secure the other end of the wire. When fastened in this manner, it is evident that by making traction on the slide-ring the wire loop in process of withdrawal through the canal will, instead of merely constricting

the growth, have a distinct cutting motion which will greatly facilitate the removal of the more resisting polypi. Both ends of the wire can, however, still be fastened to the cleat on the slide-ring if the surgeon so desires. The finest malleable wire or a very fine silver or brass wire is to be preferred. The instrument, moreover, is so constructed that the handle, slide-ring, and canula can be removed, and the shaft made available as a handle for a paracentesis knife or for curettes or sharp spoons. There is also a small canula which is particularly adapted for the purpose of excising small polypi in the tympanum. Before attempting to snare a polypus, the canal should be carefully syringed with a bichloride solution, 1 : 3000, to remove all secretion, and then carefully dried. Cocaine solution, 10 per cent., should then be instilled warm into the ear, and after a few moments the surgeon should make out with the probe the point of attachment of the polypus. It requires considerable practice and skill to apply the loop of wire about the growth. The removal of the latter may be followed by considerable hemorrhage, which can be controlled by tamponing the canal with styptic cotton. After the larger portion of the growth has been excised in this way the surgeon will then be better able to make out the point of its attachment, the condition of the tympanic cavity, and also as to whether there are other polypi or not.

When a polypus is found protruding from a small perforation in the drumhead, it is often advisable to enlarge the opening first before making an attempt to excise the tumor.

A method formerly in vogue, but now generally discarded as being unscientific, is avulsion by means of

forceps. The operation consists in seizing the polypus with a strong pair of forceps, and by twisting and pulling the growth is removed. If attached to the auditory canal, this procedure is not attended with danger, but if arising from the tympanic cavity or drum membrane, great damage may be done by forcible extraction. Curved scissors will be found useful for snipping off a polypus growing from the external meatus. After snaring off the polypus, the root should be cauterized with chromic acid or nitrate of silver, and a strip of iodoform or boric acid gauze should be pushed down to the drumhead. Repeated cauterization should be performed until the growth is entirely destroyed, and in the meantime any discharge from the ear should be treated as described in Chapter IX.

Beside astringents and powders, which can be used in some cases after removal of the growth, the *alcohol treatment* is often indicated. This method is useful not only for the purpose of shrivelling up the roots of the polypi and granulations on the membrana tympani and in the external auditory canal, but also in those cases in which the polypi are situated in the tympanic cavity, and in cases of exostosis of the external meatus where the growth cannot easily be reached.

In a great many persons of a nervous temperament, as well as in children, it is impossible to use the snare or other instruments unless an anæsthetic is administered. In a great many individuals it is impossible to lay down rules for any particular plan of treatment. After excising a polypus with the snare, it may be necessary to complete the operation with a ring-knife or sharp spoon, especially if the bony walls of the external meatus or tympanic cavity are carious. The

galvano-cautery is highly recommended by some surgeons where the polypus is large and is of the hard or fibrous variety, and when the snare or other instruments cannot be used. It has the advantage over caustic remedies in that its action is more rapid and thorough, while the pain is but momentary, ceasing immediately after the cauterization.

### **CARIES AND NECROSIS OF THE TEMPORAL BONE.**

In acute purulent otitis media, where pain is a prominent symptom, there is probably more or less inflammation of the periosteal lining of the bony meatus and middle ear. This is apt to be the case when the disease is due to scarlatina, measles, diphtheria, tuberculosis, syphilis, or influenza, and unless vigorous antiphlogistic measures are adopted during the early stage (see Chapter VI.) caries and necrosis of the temporal bone are apt to follow. When acute otitis media passes into the chronic form, and proper drainage has not been established for the escape of the pus, polypi and strictures of the external meatus may develop, the secretion is apt to become stagnant, and, as a result, decomposition takes place, so that ulceration of the tissues follows and the bone becomes carious, especially if the patient has scrofula, tuberculosis, or some other cachexia. The point of caries may be a small one, or there may be extensive destruction of the temporal bone. The micro-organisms are not so apt to attack the compact bony tissue as the pneumatic and diploëtic varieties, and the disease is more likely to involve the mastoid cells and the posterior superior wall of the external meatus than the other portions of the temporal bone, although it must not be forgotten that the disease may affect the

tympanic roof and give rise to meningitis, or to an extradural or temporosphenoidal abscess, or, starting in the mastoid cells, the destructive process may lay bare the lateral sinus and cause thrombosis of the sinus or an abscess in the cerebellum. Cases have occurred in which the disease has extended to the labyrinth and given rise to symptoms suggestive of an abscess in the cerebellum—viz., nausea, vomiting, vertigo, tinnitus, facial paralysis, great pain, and a staggering gait. In such a case, where the pulse was slow and the patient complained of vertigo, vomiting, severe headache, and deafness, on opening the mastoid antrum a carious condition of the semicircular canals was found, which accounted for all these symptoms. In still another case which came under my care, and in which a diagnosis of “probable cerebellar abscess” was made from the following symptoms—viz., vomiting, a staggering gait, with a tendency to fall toward the right side, double choked disk and retinitis—all these alarming symptoms disappeared when the foul-smelling pus and granulations were removed from the external auditory canals and free drainage was established. There was considerable caries of the tympanic cavities as a result of the chronic suppuration.

Still another case of extensive caries of the temporal bone due to chronic otorrhœa occurred in a man, thirty years of age, who was under my care, and who eventually died of a temporosphenoidal abscess. The drum-head was destroyed almost entirely, and there was extensive caries of the inner wall of the middle ear and anterior bony wall of the external meatus (Fig. 86). The case is more fully referred to in the chapter on Intracranial Complications. At the post-mortem ex-



amination, a large carious opening in the middle cranial fossa was found involving the glenoid fossa. As a result of caries and necrosis, large cavities may be found in the temporal bone. When chronic otorrhœa has existed for some time, and especially when there has been caries of the tympanic walls and ossicula, one

FIG. 86.



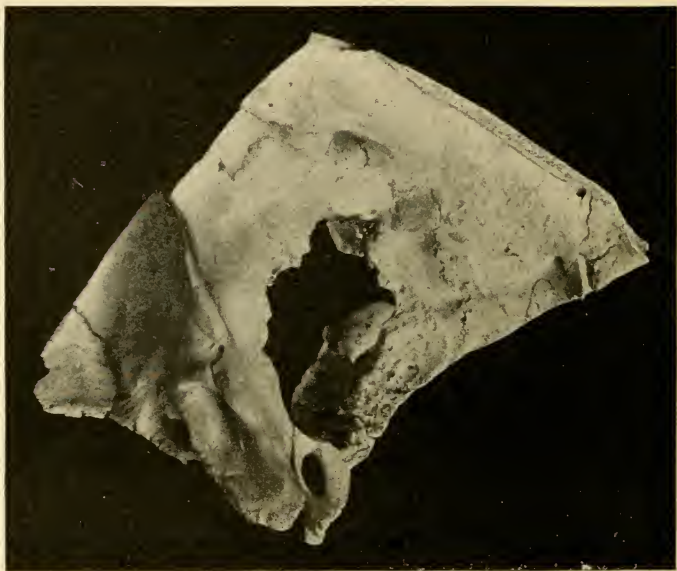

Large carious opening in the middle cranial fossa.

finds very frequently a sclerosed condition of the mastoid process, which is as hard as ivory. Unhealthy granulations often conceal carious bone, the mucous membrane being generally ulcerated and in an unhealthy condition, while the ossicula are also carious. Caries of the ossicles may occur independently, the disease



being limited as a rule to one bone, generally the incus. Frequently the body of the incus and head of the malleus are carious. The malleus and incus are frequently found embedded in a mass of granulations. Caries of the handle of the malleus is not often observed, and it is seldom that the malleus alone is involved. The foot-plate of the stapes generally remains *in situ*, although the head and crura may be destroyed. If the foot-plate comes away, and the labyrinthine fluid escapes through the foramen ovale, profound deafness is apt to follow. A patient may have fairly good hearing, even when the drumhead and the malleus and incus have been destroyed, provided there is no fixation of the foot-plate of the stapes.

**Symptoms.** Pain is one of the most important symptoms, and it is apt to be very severe and continuous, although in tubercular subjects the disease may occur without pain. The pain is sometimes due to retained secretion, but more frequently it is caused by inflammation of the periosteum or of the bone itself. Other symptoms are tinnitus, vomiting, vertigo, insomnia, elevation of temperature with occasional chills, and increased pulse-rate. The discharge is quite characteristic, being generally increased in quantity, foul-smelling, and containing some blood-corpuscles, and occasionally gritty particles of necrosed bone. The external meatus is generally filled with granulations which bleed easily. The remaining rim of the drumhead is swollen and red in appearance, while, if the antrum is invaded, there may be a bulging of the posterior upper wall of the external meatus. After syringing the canal and drying it with absorbent cotton, the probe is the most valuable instrument for determining the existence of

caries. The bony walls of the meatus are sometimes carious, while abscesses form in the soft tissues about the ear, or over the mastoid, or below the auricle. Occasionally, there is an abscess above the pinna, but rarely in front of it. The pus may force its way into the external auditory canal through one of the fissures of Santorini, or it may break through the soft tissues about the auricle, or it may force a passage to the nasopharynx and give rise to a retropharyngeal abscess. As a result of the formation of abscesses, various fistulæ are found, either in the region of the mastoid, or above, in front of, or below the auricle.

*Facial paralysis* is another symptom of caries of the temporal bone, and may occur as a result of an inflammatory exudation in the sheath of the nerve. There may or may not be caries of the Fallopian canal. When the latter takes place, it does not necessarily follow that there will be facial paresis. The paralysis may or may not be permanent, depending largely on the extent of the inflammation. As a result of paralysis, there may be conjunctivitis of the same side with ulceration of the cornea.

**Prognosis.** When there is good drainage for the secretion and the patient is otherwise in good health, the prognosis is much more favorable than when it occurs in individuals suffering from some exhaustive disease. The destructive process may be limited to the attic and tympanic roof, or it may extend to the dura and brain; while, on the other hand, there may be extensive disease of the temporal bone leading to the formation of a large sequestrum without fatal result.

Caries and necrosis may terminate in recovery with or without much loss of bone substance, or various com-

plications may ensue—viz., meningitis, brain abscess, sinus thrombosis, septicæmia, pyæmia, hemorrhage from the internal carotid artery or internal jugular vein.

As a result of deep seated caries large sequestra may be formed, including a portion or even the whole of the labyrinth. The outer wall of the mastoid process is occasionally exfoliated (see Figs. 87 and 88).

The auditory canal should first of all be syringed with antiseptic solutions, and as perfect drainage as

FIG. 87.



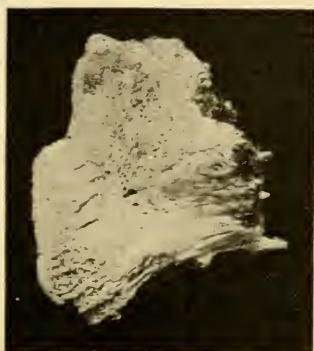

Sequestrum consisting of the outer wall of the mastoid process.

FIG. 88.



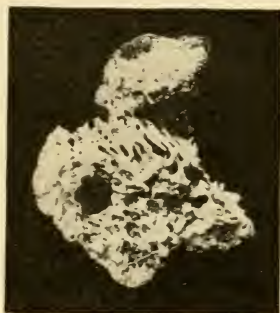

Sequestrum consisting of a portion of the mastoid process.

possible established by means of curettes and sharp spoons. In the case of fibrous strictures of the meatus, very small rubber tubing, through which is passed a quill toothpick, may be used, the quill keeping the tube pervious for the escape of the pus, while the rubber exerts elastic pressure on the walls of the meatus. Sometimes caseous masses in the middle ear are rapidly forced out and the pain is relieved by syringing with a warm boric acid solution through the Eustachian

tube. When the earies is superficial, excellent results follow in many cases from the injection of Villate's solution.<sup>1</sup>

Dilute sulphuric acid, 1 in 3, is instilled into the ear by some surgeons as well as dilute nitric acid ( $\frac{1}{2}$  per cent.) for the purpose of dissolving the carious particles. Such treatment can only be of a temporary character. Whenever possible, the carious bone should be scraped, and any loose sequestra removed. Scraping of the bone is indicated only when the disease is superficial, and when performed great care should be exercised not to penetrate the labyrinth if the inner tympanic wall is in a carious condition. The surgeon should likewise be careful not to injure the Fallopian canal and cause facial paralysis, nor to penetrate the middle cranial fossa through the tympanic roof. After such an operation on the bone, the auditory canal and middle ear should be syringed with bichloride solution, and powdered iodoform, or iodoform and borie acid insufflated. Borie acid gauze and absorbent cotton should then be inserted in the meatus.

When a sequestrum has formed, it should be grasped with suitable forceps, and extracted through the external auditory canal, if possible, but very little force should be employed. In some cases when the sequestrum is large, it can be crushed or broken by means of forceps. In other cases, especially when the disease is extensive, it is much better to cut down on the mastoid, making the incision close to the auricle and down to the bone. The auricle can then be displaced forward, and the cartilaginous canal separated from its

<sup>1</sup> Villate's solution : Sulphate of copper, sulphate of zinc, of each 15 parts ; solution of subacetate of lead, 30 parts ; vinegar, 200 parts (Bartholow).

attachment, in order to allow more space for the operator. If the disease is extensive, it may be necessary to enter the antrum and cut away the posterior superior bony wall, and make one large cavity of this portion of the temporal bone (see Stacke operation).

**General Treatment.** While local treatment is of especial importance, attention to the patient's general health should never be neglected. As the disease is apt to occur in those who are debilitated, it is highly important to prescribe a good nourishing diet, if possible, and plenty of out-of-door life. Cod-liver oil, the hypophosphites, and syrup of the iodide of iron are particularly valuable in the case of tuberculous or strumous children. Iron, quinine, and strychnine are indicated in anæmia, while iodide of potash should be given if the cause can be traced to syphilis.

**Treatment of Facial Paralysis.** Large doses of potash iodide are recommended by some in the early stage when the bone is first inflamed. Counter-irritation over the mastoid by means of iodine ointment is advised by others. The discharge from the ear should be properly treated, and any carious bone removed. After the inflammatory symptoms have subsided, electricity should be tried. If the muscles do not respond to the faradic current, galvanism should be substituted. Frequently no improvement follows until after some weeks have elapsed.

## CHAPTER XI.

### DISEASES OF THE MASTOID PROCESS.

BEFORE entering into a consideration of the diseases of the mastoid process and their complications, it is necessary to consider the anatomy of the temporal bone as well as its position in relation to important structures, such as the large bloodvessels, the dura mater, and the brain.

The temporal bone consists of a squamous, petrous, and mastoid portion. Ossification of the temporal is developed by ten centres—viz., six for the petrous and mastoid portions, one for the squamous and zygoma, one for the tympanic plate, and two for the styloid process. Inflammatory changes of a destructive character are more apt to take place in the petrous and mastoid portions than in the squamous and tympanic. During the first years of life the points of union between these different portions are very vascular, and at times are not firmly united, so that inflammatory products, especially tubercle bacilli, can easily break through these vascular walls and give rise to a collection of pus in the soft tissues behind the auricle, a condition of affairs which is of quite frequent occurrence in scrofulous children.

In the child the external auditory canal is as large in proportion as in the adult, except that in the former the canal consists almost wholly of cartilage, while in the adult it is bony for two-thirds of its length.



In the infant at birth there is an incomplete ring with two tubercles, one in front and one behind ; these tubercles approximate one another in the lower wall of the meatus at the glenoid fossa, and form a foramen which does not become closed until the fifth or sixth year of age. This aperture, however, sometimes re-

FIG. 89.



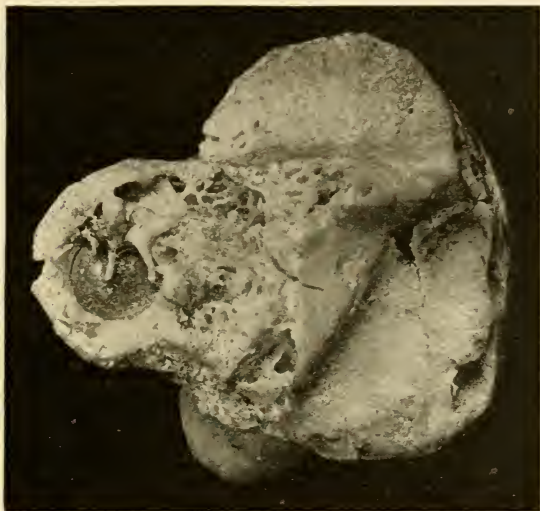

Section of bone showing the inner or mucous surface of the drumhead ; also the articulation of the head of the malleus with the body of the incus contained within the attic.

mains open permanently, or it may be covered by thin fibrous tissue, and, as it is in close proximity to the parotid gland, it is easy to understand how inflammation may extend from the external meatus to the parotid gland, or *vice versa*. During an attack of mumps the drumhead is frequently congested, and in some cases the labyrinth is affected as well.



The tympanum communicates with the Eustachian tube in front and the mastoid antrum and cells behind. The drumhead forms the greater part of its outer wall. Beneath the floor of the tympanum, and separated from it by bone, is the jugular fossa posteriorly, and the carotid artery anteriorly. In the upper portion of the

FIG. 90.



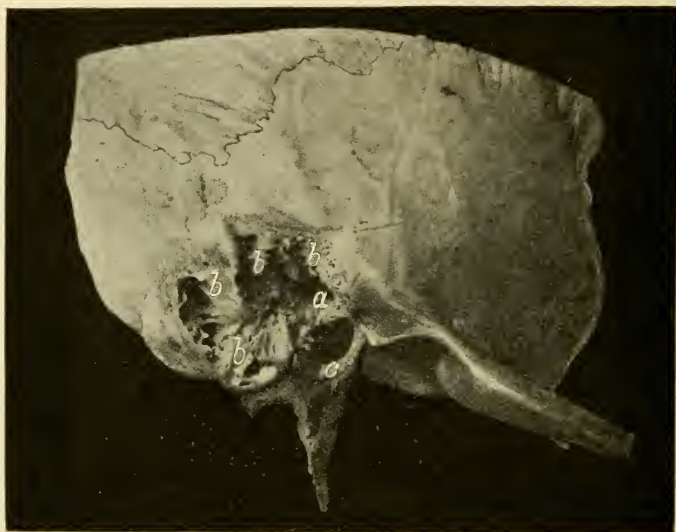

*a.* Antrum. *b b b b.* Mastoid cells. *c.* External osseous meatus.

tympanum is the attic (Fig. 89), containing the articulation of the head of the malleus with the incus; the attic opens posteriorly into the mastoid antrum (Fig. 90) and the latter into the mastoid cells. The tegmen tympani, or roof of the middle ear, consists of a very thin plate of bone upon which rest the dura mater and brain. In some cases there are defects in the tegmen

tympani, which are covered over with fibrous tissue, so that in acute otitis media the inflammation may extend directly to the dura, and give rise to meningitis or brain abscess. In cases of fracture of the temporal bone the tympanic roof may be involved, symptoms indicative of such being escape from the meatus of blood and cerebro-spinal fluid.

There are many veins, and they have an important bearing, since inflammatory products are occasionally carried by them to the large sinuses and to the brain itself. Of considerable importance is the mastoid vein, which proceeds from the sigmoid sinus directly through the skull externally, and, joining a large vein from the occipital region, passes to the deep cervical vein, which ultimately unites with the vertebral. The course of this vein is not constant, however. The mastoid vein may become involved when a thrombus is found in the sigmoid sinus. The veins from the tympanum empty partly into the middle meningeal, partly into the sigmoid sinus, and partly into the superior petrosal sinus. The mastoid veins, as a rule, enter the sigmoid sinus. Too much stress cannot be laid upon the importance of remembering the position and relation of these veins one to another, as will be seen in a later chapter on intracranial complications.

When the chorda tympani nerve is injured, as may happen from a blow or fall, there will be occasionally observed a loss of the sense of taste in the anterior two-thirds of the tongue on the side affected. The facial nerve may be paralyzed in its course through the middle ear from injury due to an operation, or from disease of the middle ear, or the facial paralysis may be of central origin. As a result of such paralysis conjunc-

tivitis occurs, and occasionally ulcerations on the cornea, the patient being unable to close the eye. The sense of smell is impaired. The patient has difficulty in mastication, the food collecting between the cheeks and gums on the affected side. Taste is affected through the chorda tympani. The patient is unable to whistle. In paralysis of the facial due to a central lesion, the patient can generally close the affected eye, and the muscles of the face are much less affected, while the chorda tympani is not involved. In children, the wall of the canal for the facial is extremely thin, and occasionally there is a small opening in this wall, so that facial paralysis is of more frequent occurrence in children than in adults. It is important to remember the course of the Fallopian canal, for the surgeon is likely to injure the nerve during operations on the mastoid as well as when excising carious ossicles. The facial canal, in its course through the upper parts of the tympanum, lies just above the foramen ovale and directly behind the attic and antrum, so that the surgeon must avoid the inner and anterior wall of the antrum. After removing carious ossicles, great care must be exercised in scraping the attic. The patient's face should be constantly watched, to see that there is no twitching of the facial muscles. Even when this precaution has been taken, facial paralysis has occurred, as the muscles will probably not respond to stimulation when the patient is completely under the influence of an anæsthetic. In early life the mastoid process is but slightly developed, and consists principally of the antrum, which is large and very near the surface of the skull. The ossicula in the infant are of almost the same size as in the adult.

The mastoid cells in adult life vary very much as to

size, and from anatomical investigations it is known that no two processes are exactly alike. The cells in

FIG. 91.



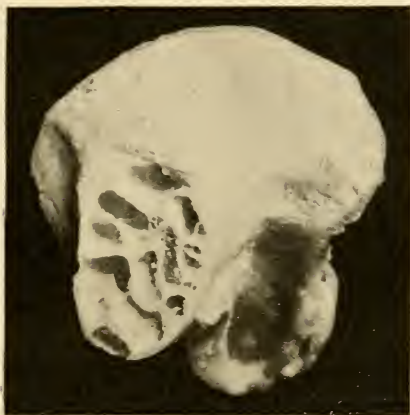

Pneumatic mastoid process.

FIG 92.



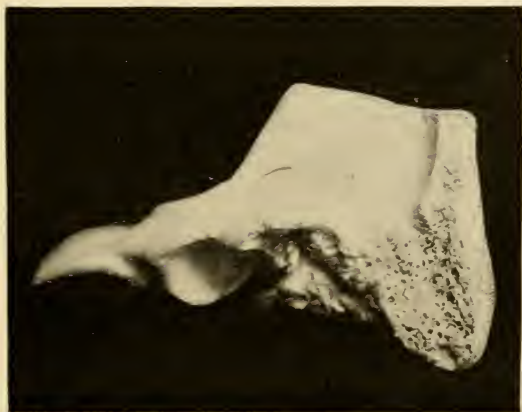

Inner surface of a diploëtic mastoid process, with the groove for the sigmoid sinus lying just above the cells.

one case may consist of large air spaces, which communicate with one another, as in Plate I., the so-called pneumatic mastoid process, or they may be arranged as in Fig. 91 ; or the mastoid process (Fig. 92) may be composed of small-celled diploë and osseous tissue filled with fatty substances ; or the mastoid process may be sclerosed. The pneumatic mastoid process is generally larger than either the diploëtic or sclerosed varieties. In some cases the mastoid is composed partly of pneumatic cells and partly of diploëtic tissue. According to my experience, in cases in which the external wall of the mastoid process is small, and especially when the lower portion is poorly developed, the lateral sinus is more likely to run closer to the antrum than in those cases in which the mastoid is filled with large air-cells. In such, moreover, great care should be taken not to injure the sinus when opening the mastoid antrum. The bony wall between the mastoid cells and the sigmoid sinus is very thin, and in some cases there are defects in the bone that are filled in with fibrous tissue.

In the child there is an opening found in the petrous bone on its posterior surface, the fossa subarcuata, lying between the external auditory meatus and the groove for the superior petrosal sinus. It terminates in a series of cells just beneath the superior semicircular canal. It is usually of small size in the adult, and oftentimes closed. Soon after birth this canal gradually fills up with more or less bony tissue, so that eventually it is but a small sinus, even if it exists at all. It is of importance, because when present inflammation may extend from the mastoid cells to the brain, as a vein enveloped in dura mater passes through it. The mastoid antrum, in the child just after birth, is covered

by a much thinner layer of bone than in the adult, so that pus makes its way much more readily to the external surface of the skull. The mastoid process does not assume the typical shape until the child is about three years of age. The mastoid antrum is the point that the surgeon should always expose when operating for mastoid disease, especially when some intracranial complication has occurred, for it is here that most pathogenic processes have their origin.

### MASTOIDITIS EXTERNA.

#### PRIMARY ACUTE INFLAMMATION OF THE MASTOID PERIOSTEUM.

Primary inflammation of the mastoid cells, without involvement of the tympanic cavity, is rare, although such cases do occur and have been reported, the congestion first appearing in the periosteum covering the mastoid, or else in the cell spaces of the mastoid itself. The causation of *mastoid periostitis* is frequently obscure, but it may be due to cold, injury, or extension of the inflammation from a furuncular condition of the external meatus. The hearing in such cases is generally normal, as no changes are apt to take place in the drumhead. There may be a slight congestion of the posterior bony wall of the external meatus. The auricle is apt to stand out prominently, while the tissues over the mastoid are painful to the touch, red, and œdematous. The pain is apt to be severe in some cases, and there may or may not be considerable fever. . When one or more furuncles have formed in the external meatus, the inflammation may extend to the soft tissues about the ear, and especially in the mastoid region, so that the parts



are very tender and œdematous, with the auricle standing out prominently. The beginner is very likely to mistake this condition for disease of the mastoid process, but the presence of a furuncle in the canal will give the surgeon a clue as to the causation. It is possible, however, in severe cases of acute otitis media, for the periosteum over the mastoid process to be affected, especially in strumous subjects. Unless a free incision is made down to the bone, there is a liability that the latter will become involved, and the inflammatory process extend to the mastoid cells. The disease may run its course in a few days, and subside rapidly, or suppuration may take place. The abscess may open into the external meatus through one of the incisuræ Santorini. As a result of periostitis, the superficial layers of bone underneath may become necrosed unless an incision is made through the periosteum down to the bone. In the early stage of this affection the artificial leech should be applied, followed by the Leiter cold coil. If these measures do not afford relief, a free incision should be made through the soft tissues over the mastoid down to the bone. If the bone beneath has become carious, this should be removed with chisels and gouges.

### MASTOIDITIS INTERNA.

#### PRIMARY ACUTE INFLAMMATION OF THE MASTOID CELLS.

Cases have been reported from time to time, and undoubtedly occur, in which the mastoid cells are primarily involved. The disease may be due to cold, trauma, syphilis, or the influenza, or may develop spon-



taneously. The micro-organisms of influenza or the diplococcus pneumoniae may be found in this disease, as well as other microbes. The symptoms are pain in the region of the mastoid, which, though slight at first, usually becomes very severe and throbbing. This is followed by tenderness on pressure over the mastoid bone, and if the pus makes its way through the bony wall, fluctuation will be detected in the soft parts, and the auricle will stand out prominently. In this affection the disease may reach its height in a week or ten days, and the inflammation subside without suppuration, or an abscess may form which may perforate the outer cortex after several weeks of suffering. There is always danger that the inflammation may extend to the sigmoid sinus if pus forms and it is not evacuated.

As in periostitis of the mastoid, so in this disease the hearing is usually unaffected. It is difficult to make a differential diagnosis between primary mastoiditis and mastoid periostitis, except that in the former the pain is deeper seated. If a subperiosteal abscess has already developed it will be impossible to tell whether the mastoid cells are implicated or not, until a free incision has been made down to the bone and the latter has been examined for a sinus. It is always well in such cases to open the cells to see if pus has already formed.

**Prognosis.** The prognosis is usually favorable in simple, uncomplicated cases. The surgeon should be guarded in expressing an opinion, however, when the disease exists in a syphilitic or cachectic individual.

**Treatment.** The treatment of this disease is similar to that for acute mastoid inflammation occurring secondarily to acute purulent otitis media.

ACUTE INFLAMMATION OF THE MASTOID CELLS  
OCCURRING IN CONNECTION WITH ACUTE SUP-  
PURATIVE OTITIS MEDIA.

Inflammation of the mastoid cells occurring secondary to acute otitis media is the form most frequently observed. The disease is apt to start in the nasopharynx, and to extend by the Eustachian tube to the tympanum, and thence through the antrum to the mastoid cells. The inflammation of the cells may follow an acute catarrhal or acute suppurative otitis media, or occur as a result of chronic purulent otitis media, frequently of long standing. Mastoid disease developing in connection with chronic purulent inflammation of the middle ear will be described separately.

Acute inflammation of the mastoid cells may follow long exposure to wet or cold. Other causes are the exanthematous diseases, diphtheria, tonsillitis, bronchitis, typhus and typhoid fevers, tuberculosis, syphilis, the influenza, the use of the nasal douche, and "sniffing up" salt and water for the relief of nasal catarrh. It is probable that in almost all cases of acute otitis media the mucous lining of the mastoid cells is simultaneously involved. The diploëtic mastoid cells are not affected as often as the pneumatic variety. In some pneumatic processes the opening from the antrum into the cells is large. If, however, the opening is small, or it becomes occluded through swelling of the mucous membrane, the escape of pus is prevented, and the discharge, being forced back, forms an abscess.

Since the influenza made its appearance in this country some ten years ago, there have been, according to my experience, many more cases of mastoid dis-

case than ever before. It is only a few years ago that but twelve, or at most twenty cases of this disease were recorded in the annual report of the New York Eye and Ear Infirmary. In the report for 1896 there were 135 mastoid operations, while for 1897 the number had increased to 161. Formerly, it was the exception for the mastoid cells to be simultaneously involved in a case of acute otitis media. During the past few years this condition of affairs has been very frequent. A patient will have a sudden severe earache, which is followed in a few hours by a bulging of the drumhead and symptoms of mastoid inflammation. Of twenty cases that came under my observation recently in private practice, all had acute otitis media. In seventeen there was acute inflammation of the mastoid cells, and in seven it was necessary to open the mastoid process. In ten, recovery took place without operation. Of these, the drumhead was punctured in six cases. In one of them—viz., that of an infant, several months old, in whom alarming symptoms developed suddenly, suggesting a meningeal complication—puncture of the drumhead gave speedy and marked relief.

**Symptoms.** The most prominent symptom is pain in the mastoid process, which is apt to radiate in different directions—upward in the temporal region and downward and forward toward the teeth. Great pain is felt on percussion of the bone, or when firm pressure is made. The pain on pressure is usually limited to the region just over the mastoid antrum or to the middle and lower thirds, especially at the tip. Sensitiveness to pressure does not necessarily signify that the bone is diseased at that particular point, so that it is always important to make a careful examination of the

entire mastoid process during an operation in this region. In some cases pus forms in the mastoid cavity with very little, if any, pain. This sometimes happens when the disease occurs in connection with tuberculosis or influenza. As mastoid disease is frequently observed during the course of scarlatina, diphtheria, and the other infectious diseases, it is most imperative for the surgeon to make a *free incision in the drumhead* at an early date. An abscess in the mastoid cells, occurring secondarily to acute purulent otitis media, is more apt to be located in the middle and lower thirds than in the upper third. Other symptoms of mastoid inflammation are : increase of surface temperature of the affected side ; bulging of the posterior and upper portions of the drumhead, with drooping of the adjacent soft parts of the external meatus ; after perforation has occurred, the appearance of a nipple-like process, at the extremity of which is found a minute opening, and profuse discharge from the ear. The temperature may vary from  $99.5^{\circ}$  to  $104^{\circ}$  or  $105^{\circ}$  F. As a rule, in simple uncomplicated cases it is lower in adults than in children. A patient with extensive caries of the mastoid cells and with a carious opening into the cranial cavity may have a temperature but slightly above normal, so that a comparatively low temperature does not necessarily signify that the case is not one of considerable gravity. Young infants frequently have a temperature of  $105^{\circ}$ , while in adults one is much more apt to find the temperature below  $100^{\circ}$  F., even when extensive mastoid disease exists. Great surprise is often expressed by the general practitioner that there can be any serious disease with such a low temperature. I have never seen a case of acute inflammation of the mastoid cells without some elevation of

temperature, and I look upon this symptom as having a very important bearing on the diagnosis. If a patient is under observation who has had an acute purulent otitis media for at least a week or ten days, and an examination reveals a bulging of the upper wall of the auditory canal and drumhead, and there is pain on pressure over the mastoid antrum or tip, and, further, if there is some rise in temperature, frequently very slight, and especially if there is a profuse discharge, these symptoms, taken together, are very characteristic of mastoid inflammation. The condition of both mastoid processes should always be compared, because in some persons pressure made over the normal mastoid causes pain, especially in hysterical subjects. Bulging of the upper and posterior portion of the drumhead and drooping of the adjacent cutaneous lining of the external meatus are, to my mind, absolute symptoms of mastoid involvement, and I believe that in such cases it is always necessary to perforate the mastoid cells. It was formerly taught that œdema and redness of the tissues behind the ear, with prominence of the auricle, were evidences of mastoid disease. Surgeons have frequently waited for these symptoms as well as for the appearance of fluctuation. An operation should never be deferred till such a late stage, as valuable time may be lost by so doing. The fact must not be overlooked that redness and œdema over the mastoid, and tenderness on pressure, occur in cases of furunculosis of the external meatus. An examination of the auditory canal will exclude this.

A case of varicella, or chickenpox, was lately brought to my attention by the family physician on account of certain symptoms suggestive of mastoid disease. The

patient, a young lady of seventeen, had an attack of chickenpox, and at the same time complained of severe pain in the ear and over the mastoid process. She had a temperature of  $101\frac{1}{2}^{\circ}$  F. The external auditory canal was swollen, so that it was impossible to obtain a good view of the drumhead. The tissues over the mastoid were very tender to the touch, and cedematous. The hearing-distance, however, was normal, and a careful inspection of the inflamed tissues showed the cause to be due to the presence of papules beneath the skin.

Acute inflammation of the mastoid cells may terminate in recovery without the formation of an abscess, but what happens more frequently, pus forms and carious destruction of the bone results, so that after weeks of suffering a large sequestrum may be found. In influenza cases, rapid destruction of bone is the rule, so that it is imperative in such to open the cells very early. The pus may force its way through the tympanic roof, and give rise to meningitis or brain-abscess, or may cause destruction of the thin plate of bone covering the sigmoid sinus, and cause thrombosis, or perforation may take place at the mastoid tip (Bezold), thus allowing the septic matter to burrow beneath the deep fascia, and give rise to septicæmia and pyæmia, or to a post-pharyngeal abscess.

In the pneumatic mastoid process, where the cells are large and the outer cortex thin, the pus is more likely to force a passage externally and form a subperiosteal abscess than in the diploëtic and sclerosed processes. In the latter, according to my experience, the tendency is for the pus to escape through a carious opening in the tympanic roof, and give rise to an extradural abscess or an abscess in the brain-substance itself.



*Facial paralysis* is observed in some instances as a result of disease of the mastoid process itself as well as of injury inflicted by the surgeon during the operation. In a child, one and one-half years of age, in whom facial paralysis made its appearance before operation, the mastoid cells were found extensively diseased, so that it was necessary to remove considerable bone in all directions. Although the prognosis as to recovery from the paralysis in such cases is usually considered unfavorable, steady improvement followed the application of electricity, although the facial muscles did not respond for some time to the electric current. In this case an abscess had formed over the mastoid process. This was incised and a sinus was found, with the probe, leading down to the antrum and tympanum. Such abscesses behind the auricle are frequently observed in children who are strumous or tuberculous, and the disease in some cases is more marked in the antrum than in the middle ear itself. In young children, as previously mentioned, the different portions of the temporal bone are not united except by fibrous tissue, so that purulent secretion can easily force its way through, especially as the outer wall of the antrum is particularly thin. The pus escapes through a carious opening in the external wall of the antrum or else through the masto-squamosal suture, and as the periosteum is not so firmly adherent in a direction upward over the squamous portion as downward toward the tip, the subperiosteal abscess is generally situated above and behind the auricle, with the latter standing out prominently. As such an abscess is more frequently seen in cachectic subjects than in those who are healthy, there is apt to be very extensive caries, not only of the mastoid antrum,



but also of the squamous portion of the temporal bone. In an infant operated upon but a short time since there was a large subperiosteal abscess with extensive caries extending to the middle cranial fossa. The pus had undoubtedly burst through the antrum while the drum-head was not even perforated and but slightly congested, showing that the disease was confined principally to the antrum. The surgeon should always in such cases, after making a free incision in the soft parts, make a thorough examination with the probe for carious bone, as in most cases it will undoubtedly be found.

Some portions of the temporal bone are more frequently attacked by caries and necrosis than others. As to frequency, the different portions are involved as follows: 1. The mastoid process. 2. The antrum and tympanic roof. 3. The bony wall of the tympanum covering the sigmoid sinus. 4. The posterior bony wall of the external meatus. 5. The floor of the tympanum, including the posterior wall of the canal for the carotid artery. Lastly, the petrous portion, including the bony labyrinth.

The various bacilli and cocci (monococci, diplococci, streptococci, and staphylococci) found in the mastoid antrum, reach this cavity, as a rule, by means of the Eustachian tube. It is possible, however, for a purulent discharge in the ear to escape into the nasopharynx and cause a pneumonia, or if swallowed the patient may have a foul-smelling diarrhœa. The streptococcus pyogenes and the staphylococcus aureus are frequently found, not only in the purulent secretion from the middle ear, but also in cases of brain-abscess, suppurative leptomeningitis, and thrombosis of the sigmoid sinus, especially when the thrombus has become dis-

integrated. Occasionally one discovers the presence of the staphylococcus pyogenes albus and citreus, the bacillus pyogenes fœtidus, and the diplococcus pneumoniae of Fraenkel. According to my experience, when streptococci are present, the inflammation is apt to be of a severe type and to resist the ordinary treatment, while complications are likely to follow. In a case recently seen in consultation the acute otitis media followed an attack of tonsillitis. Both mastoid processes were involved, and the sigmoid sinus was thrombosed on the right side. Streptococci were found in the discharge. The case terminated fatally.

It is advisable to examine microscopically the pus from the tympanum and to have cultures made, since much information can be obtained in this way as to the probable severity of the disease and as to the prognosis. A short time ago a patient was under my care who had an acute purulent otitis media in consequence of an acute nasopharyngeal catarrh. As there was considerable prostration, which was out of all proportion to the symptoms, the temperature being but slightly above 99° F., a culture was made and the Löffler bacillus was found. On the following day a fibrinous cast was discharged from the tympanum through the perforation.

**Prognosis.** The prognosis is generally favorable in a simple uncomplicated case if the disease is of recent origin. When occurring in connection with influenza, typhus fever, scarlatina, measles, tuberculosis, and diphtheria, on account of the rapid destruction of the bone, which frequently takes place, the prognosis becomes more grave, particularly if the disease has existed for a long time. In ten days' time, particularly if the patient has diphtheria, scarlet fever, or influenza, the entire

mastoid process may be filled with pus, and with a carious opening into the posterior or middle fossa. Frequently in cases of mastoiditis where streptococci are present, the surgeon will find the sigmoid sinus embedded in pus and granulations, even when the disease has existed for a short time and the symptoms have not been indicative of any gravity. It is not always possible to tell whether the brain or the sigmoid sinus is implicated before the operation is performed, so that, until the condition of the mastoid cells has been investigated, the surgeon should be guarded in his opinion as to the prognosis.

**Treatment.** If the surgeon is fortunate enough to see a case of acute inflammation of the mastoid cells in the first stage before pus has formed, the artificial leech should be applied at once in two or more places on the mastoid bone, and especially just over the antrum and over the tip. It is advisable at the same time to make a *free incision in the drumhead* (see Fig. 52), along its posterior border from a point nearly opposite the stapes down to the lowest point of the membrane, especially if there is any fluid within the tympanic cavity. For this purpose a large knife should be used (see Fig. 51), and in the location just mentioned, in order to drain the attic and antrum, if possible. The day has gone by for using a small paracentesis needle. After the patient has been put to bed the Leiter coil (see Fig. 93) should be adjusted and kept in place for at least forty-eight hours before being removed. The cold generally relieves the pain at once, but if left on for too long a time it may mask other important symptoms. The coil consists of a malleable plate which can be so moulded as to fit any mastoid process. Ice-water, by the siphon

principle, passes through this coil by means of rubber tubing attached to the coil. The upper tube connects with a basin containing water and a large piece of ice, while the lower basin catches the water which has passed through the coil and the other tube. The best manner of arranging these basins is to place one on a level with the patient's head and the other about six

FIG. 93.



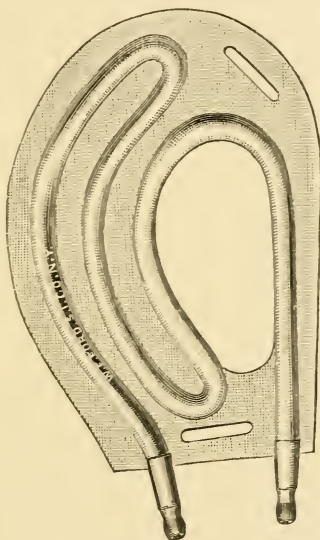

Leiter coil.

inches lower. In this position the water is thus prevented from flowing too quickly through the tubes. I cannot too strongly protest against the frequent use of blisters for just these conditions, a practice which is not only pernicious, but which tends to aggravate the disease. Many a case of mastoid disease that has come under my care has been due to the application of a

blister behind the ear, for the relief of an acute otitis media. After the soft parts behind the ear have been inflamed by such measures, it is almost impossible to make a diagnosis of mastoid disease. If, instead of recommending blisters or poultices, the physician would apply a leech, and if the pain were not relieved by it, and the drumhead were bulging, would make a free incision, there would be fewer cases of mastoid disease under the care of the otologist. By means of the treatment here outlined, it is possible to relieve the pain in many cases, and to abort the disease if the case is a simple uncomplicated one. This plan of treatment is, however, less successful in cases of mastoiditis occurring in connection with scarlatina, influenza, syphilis, and tuberculosis. When the mastoid cells are involved during the course of one of the exanthematous diseases, influenza, or diphtheria, the surgeon should first of all make a free incision in the drumhead (see Chapter VI.), and if the inflammatory symptoms do not disappear quite rapidly under the above-mentioned treatment, the mastoid cells should be opened early, otherwise there is likely to be a rapid destruction of bone. After the drumhead has been incised, it is well to douche the ear at first with a saturated boric acid solution every hour or so, according to the amount of the discharge and the degree of pain present. In cases due to scarlatina, diphtheria, or influenza, it is better to use twice a day a solution of bichloride of mercury (1 : 3000). The patient should be kept in bed for some time, even after the acute symptoms have passed off. It is well to give calomel in small doses at the commencement of the disease, until slight catharsis is produced. Tincture of aconite is also a valuable remedy in the inflammatory

stage. Chloroform or nitrous oxide gas should always be administered when incising the membrana tympani, and especially should this be done in the case of children; but chloroform should be used most cautiously, however, and only in such quantity that the patient will not feel pain when the incision is made.

In a case under my care, in which the acute otitis media occurred during an attack of measles, the temperature suddenly rose to  $104^{\circ}$  F. There was inflammation and bulging of both drumheads, together with tenderness on pressure over the antrum and lower third of the mastoid process on each side. Incision of each drumhead and the application of the Leiter coil, with frequent syringing of the auditory canals, was the treatment employed. After incising the membranæ tympani, the temperature fell to  $100^{\circ}$  F. The patient recovered without operation.

In a child of eleven, who had a sudden attack of grippe and tonsillitis, followed by earache on the left side and inflammation of the mastoid process, the temperature was  $103^{\circ}$  F. There were tenderness on pressure over the middle and lower thirds of the mastoid and bulging about Shrapnell's membrane. In spite of the treatment, which consisted in the application of leeches, incision of the drumhead, and the use of the ice-bag (see Fig. 94), the mastoid symptoms became more marked, and the temperature rose to  $106.2^{\circ}$  F. It was necessary to open immediately the mastoid cells and to remove granulations and softened bone. The temperature varied from  $104.2^{\circ}$  to  $105.2^{\circ}$  F. At this time evidences of pneumonia were discovered. Two days later the temperature began to decline gradually, and perfect recovery followed. Another case under treat-



ment was very similar to the preceding one, in which the first symptom was a severe earache. The drum-head was incised. The temperature remained high, the symptoms of pneumonia were detected. The child recovered. When the temperature remains elevated after the mastoid cells have been opened, one can be fairly confident that some complication exists, possibly a pneu-

FIG. 94.



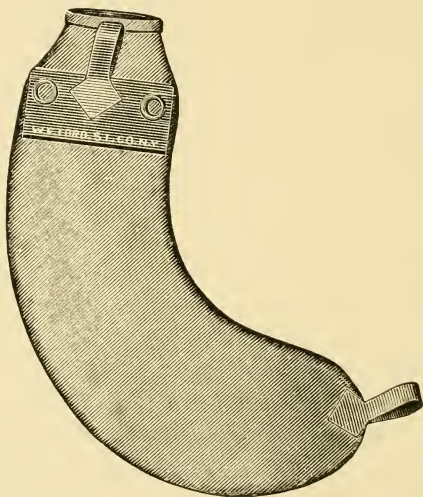

Author's ice-bag for application over the mastoid process.

monia, or thrombosis of the sigmoid sinus, or other intracranial disease. There are cases, however, in which the temperature remains high after operation, and in which the cause is undoubtedly due to septic absorption. This is especially the case where considerable pus has been found in the mastoid cells, and where the temperature has been considerably elevated some days before the operation. I have several times been inclined to



perform some further operation in certain cases in which the temperature had not come down soon after opening the mastoid cells. It is always advisable to abstain from administering antipyretics in cases of mastoid disease or other complications, because it is most important for the surgeon to make a diagnosis at a very early stage, and to operate immediately in case of some brain complication, if he wishes to meet with success. If it is desirable to reduce the temperature, it is better, especially in the case of children, to resort to sponging the body with alcohol and water. If the rise in temperature is due to the presence of pus, it is important for the surgeon to find this out as soon as possible.

During dentition children are very apt to have attacks of acute suppurative otitis media, and occasionally the mastoid process becomes secondarily involved. In a case<sup>1</sup> of acute suppurative otitis media, which was characterized by high temperature and symptoms of brain implication, and in which it was necessary to remove carious bone from the mastoid antrum, the patient recovered, but the causation of the disease was most obscure until four molar teeth made their appearance.

Inflammation of the mastoid cells may follow the unskilful attempt at removing adenoid vegetations. Such a case was under my observation, and it is surprising that similar instances are not more frequent, when one considers how roughly the operation is occasionally performed, and how often the orifices of the Eustachian tubes must be lacerated. The case reported<sup>2</sup> was that of a young woman, twenty-four years of age, who complained of a sore-throat. She was told by her

<sup>1</sup> Bacon : *Annals of Ophthalmology and Otology*, Jan., 1894, vol. iii , No. 1.

<sup>2</sup> Bacon : *Transactions of the American Otological Society*, 1892.

physician that she had adenoids, and on the following day he excised the growths. She soon afterward had an attack of earache, followed by mastoid inflammation. This case illustrates two most important points: First, that all operations should be done with as much gentleness and skill as possible, and, secondly, that an operation for the removal of adenoids should never be undertaken until all acute symptoms have subsided.

It is important in this connection to refer to a complication that is an extremely infrequent one—viz., the so-called *white erysipelas* affecting the scalp. In a case<sup>1</sup> of a young woman who had an acute suppurative otitis media followed by mastoid disease, the cells were opened and the entire bony contents removed with granulations. The temperature, instead of falling, gradually became higher, reaching 104.4° F. Later the patient had a chill, lasting twenty minutes, and vomited. It was noticed that the scalp near the wound was œdematous, tender to pressure, but not pinkish in color. The tenderness and œdema gradually extended over the scalp, while the discharge from the ear and wound was much diminished in quantity. The temperature in a few days became normal, and the patient made an excellent recovery. Another point of interest in the case was the fact that before the operation the urine was found to contain a large amount of sugar, which disappeared, however, before the patient left the hospital. Several urinary examinations were made afterward, but no sugar was found. The case before the erysipelas developed presented symptoms characteristic of septic absorption. The so-called white erysipelas has been

<sup>1</sup> Revue de Laryngologie, d'Otologie, et de Rhinologie, No. 8, 1895.

known to affect the eyelids, the scrotum, the prepuce, the vulva, and the inferior extremities of persons who are enfeebled by disease. The glycosuria seemed to be of nervous origin and due to reflex action.

**Indications for Operation.** It is undoubtedly true that some cases of simple uncomplicated inflammation of the mastoid cells do recover spontaneously if left to nature alone, while, on the other hand, it must not be forgotten that lives have been sacrificed because the operation of opening the cells had been deferred too long. As the operation is a comparatively safe procedure, if performed under aseptic conditions, I think that where we are at all in doubt, one should always err on the safe side, and open the cells at once. I would not, however, be understood to make light of the operation of perforating the mastoid, because it should never be undertaken by one who does not thoroughly understand the anatomy of the temporal bone, and who has not had considerable experience in treating aural diseases.

If, under the use of antiphlogistic measures and the Leiter coil the pain rapidly subsides, while the discharge becomes less and the symptoms generally improve in a few days, the temperature showing no evidence of septic absorption, then the chances are that an operation will not be necessary. On the other hand, if the pain persists and the temperature remains high after the appearance of the discharge, and especially if the latter is profuse, and inspection of the drumhead shows it to be bulging in its upper and posterior quadrant, with drooping of the adjacent soft tissues of the external meatus, and, moreover, if there is considerable deafness with pain on pressure over the mastoid process,

these symptoms, taken together, should make the surgeon decide upon an immediate operation.

It is not safe to delay operation in cases of mastoid disease caused by the influenza, scarlatina, measles, diphtheria, or where there are streptococci present in large numbers in the discharge from the ear. Experience has shown that complete destruction of the bony cells and perforation of the inner wall can take place, in such cases, in an incredibly short space of time, without the usual well-marked symptoms of mastoid disease. In a patient, fifty years of age, who was under observation a short time ago, and who had been treated for two weeks for an acute purulent otitis media, with tenderness over the mastoid cells, it was deemed best to open the cells, owing to the fact that there was a profuse discharge, which did not yield to treatment, as well as a temperature slightly above normal, which persisted, and tenderness on pressure just over the apex of the mastoid. In this case the cells were entirely destroyed, and there was a large carious opening over the lateral sinus. The patient was up and about, and did not complain of pain in the mastoid, except when firm pressure was made over the tip. This latter symptom is a most valuable one, and should never be lost sight of in arriving at a diagnosis. Undoubtedly, in the near future, otologists will be more ready than ever to make cultures from the pus in purulent otitis media, for considerable information can be obtained in this way as to the prognosis and treatment.

**Operation.** Before undertaking an operation either for mastoid disease or one of the complications arising from it, the surgeon should first of all find out about the patient's general condition. A thorough urinary

analysis should be made and the patient's heart and lungs examined. On the day of the operation the patient should have nothing but liquid food, and even this should be forbidden for at least three hours before taking the anæsthetic. If possible, a laxative should be administered the evening before, followed by some mineral water in the morning.

Ether is to be preferred, on account of its being undoubtedly a safer anæsthetic than chloroform. In short operations, however, chloroform can be used if carefully

FIG. 95.



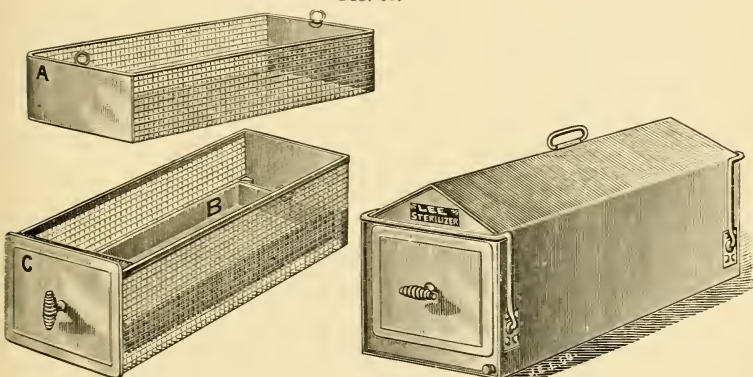

Sterilizer.

administered. The ether should be given by a thoroughly competent assistant, who should attend to this duty alone, and thus relieve the surgeon of this anxiety.

All instruments should be thoroughly sterilized, and for this purpose the sterilizer, Fig. 95, is a very convenient one. The blades of the scalpel should be dipped in a boiling 5 per cent. carbolic solution, or in absolute alcohol. The hands of the operator and of his assistants should be thoroughly scrubbed with soap and

water by means of a nail-brush, and afterward washed with bichloride solution, 1 : 3000.

The instruments used in a mastoid operation are the following : One narrow and one broad scalpel, artery forceps, periosteal elevator, dressing forceps, gouges and chisels, a mallet with lead filling, rongeur forceps, sharp spoons (four sizes), retractors, grooved directors, probes, catgut ligatures, needles and silk sutures.

FIG. 96.



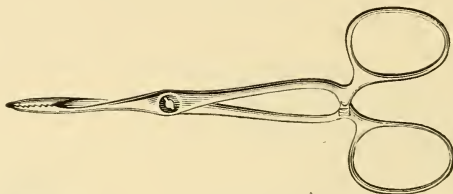

Artery forceps.

FIG. 97.



Poltizer's periosteal elevator.

The hair of the patient should be shaved within a radius of about three inches of the auricle. The parts thus shaven should be scrubbed with soap and water, and afterward washed with a solution of bichloride of mercury, 1 : 3000. The external meatus should be syringed with a warm bichloride solution, then dried and filled with a narrow strip of iodoform gauze. The head should then be wrapped with a towel, previously soaked in bichloride solution and wrung out, and fastened with a safety-pin. Similar towels should be laid over the patient's neck and shoulders. After these



precautions have been taken, the auricle being gently pulled forward by an assistant, an incision should be made by the surgeon, just behind and close to the auricle, from the extreme tip of the mastoid to a point just above the upper border of the auricle. The soft parts and periosteum should be divided, and the latter pushed aside by means of the periosteal elevator. Hemor-

FIG. 98.



Chisels and gouges. (SCHWARTZ'S.)

rhage should be controlled by means of the artery clamps and by pressure. The entire surface of the bone should then be carefully examined for a carious spot or sinus, and, if found, an opening at that point should be made into the cells by means of a gouge and mallet. A large gouge should be used at first, and all the diseased bone carefully removed with sharp spoons. The surgeon



should endeavor to reach the antrum, knowing that the latter is just above and behind the external meatus.

FIG. 99.



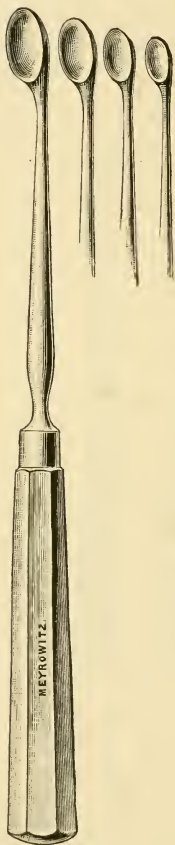

Sharp spoons.

FIG. 100.



Macewen's burrs.

Great care should be taken in scraping the antrum for fear of injuring the facial nerve.

Macewen uses burrs (Fig. 100), which can be rotated by means of an electric motor (Fig. 18). He prefers them to chisels and gouges. They are excellent instruments when carefully handled; but when considerable bone is to be removed and the operation is to be performed as quickly as possible, the surgeon can work more rapidly with chisels, gouges, and rongeur forceps.

If there is no sinus evident, nor a soft spot of bone, the surgeon should first of all chisel an opening into the antrum and establish communication with the tympanum. A guide for this operation is the spina suprameatum, a point about one-quarter of an inch below the linea temporalis. The bone should be removed at this point and the instrument directed downward, forward, and inward in order to reach the antrum. The entire external wall of the antrum should be removed. Small pieces of bone should be cut away at a time, and the parts carefully inspected by means of good illumination. A probe or director should be constantly used to see if an opening has been established into the antrum. The sharp spoon will also be found very useful in this step of the operation. As a general rule, the bone should not be entered at a depth greater than five-eighths or three-quarters of an inch, for fear of injuring the facial nerve or external semicircular canal. There is also danger of wounding the lateral sinus and dura mater in either the posterior or middle cranial fossa, unless one uses the chisels carefully and in the direction already mentioned.

The opening in the bone should be cone-shaped from without inward. After establishing a communication with the antrum and attic, the surgeon should then turn his attention to the other portions of the mastoid,

remembering that in some acute cases the pus is mostly limited to the middle portion, while in others it is found in the tip, with granulations and softened bone. In some instances the sigmoid sinus will be found exposed and bathed in pus and covered with granulations. In scraping away the granulations it is an easy matter to wound the sinus. A thorough examination should be made of the tip, to see if it is perforated, for in some cases pus may burrow down the neck beneath the deep fascia. If an abscess has already formed in the tissues just about and below the tip, it should be freely opened and the pus evacuated. The tympanic roof should be examined to see that a carious opening does not exist. All softened bone, granulations, etc., should be thoroughly removed by means of sharp spoons, and the mastoid cavity thoroughly irrigated with a 1 : 3000 bichloride solution. If possible, the surgeon should try to force some of the solution through the antrum and the external meatus. A small perforation in the drum-head should be enlarged. The cavity in the bone should then be packed with narrow strips of iodoform gauze, and afterward several sutures may be taken in the upper and lower angles of the wound to diminish the size of the opening. Larger strips of iodoform gauze should then be placed about the ear, so as to cover the wound and the auricle, and outside of this bichloride gauze, while the whole should be covered with a layer of absorbent cotton and bandaged. It is frequently advisable to change the outer dressings on the following day, if they have become saturated and stiffened so as to be uncomfortable to the patient. Unless the patient has more or less fever, with pain, the packing in the mastoid itself should be left in place for

at least two or three days without being removed. If the iodoform gauze is left *in situ* too long, it may become adherent to the bone cavity, and cause bleeding when removed. After the first dressing the gauze, when repacked, should be loosely applied, so as to allow the cavity to fill up as rapidly as possible with granulation tissue. Several days should elapse between the dressings, if possible, for frequent syringing with antiseptic solution has a tendency to prevent the granulations from growing. After the operation the patient usually experiences great relief, and the temperature, if elevated, becomes lower. The discharge from the ear is usually much diminished in quantity or ceases altogether. The time before cicatrization takes place varies from two to six weeks. It is longer frequently in cachectic or scrofulous individuals. If all of the carious bone has not been completely removed a second operation becomes necessary. When granulations are exuberant they should be cauterized with a solid stick of nitrate of silver. Silver drainage-tubes, iron nails, rubber tubing, etc., should never be used for purposes of drainage, as iodoform gauze is to be preferred.

In some cases, if the antrum has not been opened and there is no communication with the middle ear, and the disease is limited to the middle ear or lower third, and especially if the inflammation occurs in a pneumatic mastoid process and is near the external surface, the surgeon may allow a blood-clot to form, and he may close up with sutures the entire wound, provided, however, that every trace of disease has been thoroughly removed with sharp spoons. If the patient should complain of pain, or there should be a rise of temperature, the wound should be immediately reopened and

treated by packing it with iodoform gauze in the *usual way*.

As to the treatment of an abscess behind the auricle, frequently observed in the case of scrofulous children, it is not sufficient to make an incision and evacuate the pus, for it must be remembered that the purulent matter has forced its way, in all probability, either through the outer wall of the antrum or through the petroso-squamosal suture, and that in such a condition of affairs considerable carious bone undoubtedly exists. The child should be etherized and a long incision made behind the auricle close to the bone, and the condition of the antrum and cells carefully investigated.

**Diet.** After the operation it is desirable to keep the patient quiet in bed for a few days at least, until the temperature becomes normal and the patient feels inclined to sit up. While there is any elevation of temperature the diet should be a light one, consisting for the most part of milk and beef tea. After a week's time, if the temperature is normal and the case progresses favorably, I frequently allow a hospital patient to go home and be treated as an out-patient, impressing upon him the importance of remaining in-doors during inclement weather.

**Attention to the General Health.** Particular attention should be paid to the general health, especially when the patient is cachectic or scrofulous. In the latter case cod-liver oil, iron, strychnine, or the hypophosphites are indicated, while syphilitic or tubercular subjects should have appropriate constitutional treatment. This is a subject of the greatest importance, for in many instances local treatment alone avails but little if attention to the general health is neglected.

**MASTOID DISEASE OCCURRING IN CONNECTION  
WITH CHRONIC PURULENT OTITIS MEDIA.**

Very often, during the course of chronic otorrhœa, the ossicles are carious, while the antrum is apt to be filled with purulent material, and, in some instances, the entire antrum and mastoid process may contain cholesteatomatous masses, or there may be within the bony cavity cheesy matter, softened bone, or granulations, or tubercular material. In other cases the mucous lining may be very much thickened, so that the cells are obliterated, while in still other instances the granulation tissue contained in the cells may turn into bone, so that the mastoid process becomes wholly or in part changed into dense osseous tissue as hard as ivory. There may be a circumscribed caries of the mastoid process, or it may be very extensive, leading to various complications. For instance, a patient recently came to my clinic who had had a discharge from the ear for ten months. He complained of pain and tenderness over the mastoid process, especially the tip. A leech was applied, which gave some relief. He returned in a few days, and there were evidences of slight facial paralysis on the same side as the ear inflammation. He was immediately admitted to the hospital, and, under ether, great destruction of bone was found, with the mastoid cells filled with pus and broken-down tissue. The lateral sinus was exposed, and there was a large carious opening in the tympanic roof. This was enlarged, and considerable pus escaped from the middle fossa. The boy recovered. This case goes to prove the statement previously made that a patient may have extensive caries and necrosis of the mastoid process, with very few symptoms.



The most frequent cause of mastoid disease in connection with chronic purulent otitis media is some interference with the drainage from the antrum or middle ear, so that the pus collects in the mastoid process and forms caseous material.

Constriction of the external meatus, the formation of polypi, granulations, a small perforation in the drum-head, suppuration limited to the attic with perforation in Shrapnell's membrane, and cholesteatomata may cause mastoid disease. Various micro-organisms in the discharge from the middle ear or tubercle bacilli may give rise to mastoid inflammation. Other causes are cold, injury, and the various diseases mentioned in the etiology of acute mastoid disease.

**Symptoms.** The symptoms are very similar to those mentioned in connection with acute mastoiditis, especially when occurring as a result of cold or retained secretion ; but when eburnation of the bone takes place, this process may be gradual and extend over a period of years, so that there are very few if any symptoms.

The external auditory canal is frequently found very much constricted and filled with retained secretion, the latter being foul-smelling and sanious, especially if granulations or polypi are present and there is carious bone. A cholesteatoma may exist for years in the antrum without giving rise to serious trouble until some inflammatory symptoms arise.

Although during the course of a chronic purulent otitis media there may at stated intervals be attacks of pain in the mastoid process, which do not lead to abscess, it is well to bear in mind the fact that serious complications are liable to develop at any moment, such as sinus thrombosis, meningitis, brain abscess, perfora-



tion of the mastoid tip, septicæmia, pyæmia, etc., unless operative measures are undertaken at an early period. In tubercular cases there may be great destruction of bone without any well-marked symptoms of pain. In such cases it was formerly considered inadvisable to operate. Experience, however, goes to show that removal of carious bone and tubercular material is often followed by marked improvement in the patient's general health, and such an operation should always be undertaken, provided the patient's general condition is satisfactory.

If left to nature, perforation of the external bony wall of the mastoid takes place in some cases, an abscess forming in the soft tissues, which ruptures and leaves one or more sinuses leading to carious bone. The external cortex is the most frequent seat of perforation, although the pus may force a passage through in other directions.

In Fig. 87 a sequestrum,  $\frac{3}{4}$  in. by  $\frac{3}{4}$  in., is shown which was removed by operation. It consists of the greater part of the external wall of the mastoid of a boy, aged two years, who had had a recent attack of measles. The right ear had been discharging for a month, and an abscess had broken behind the ear, which gave great relief to the pain.

**Diagnosis.** The diagnosis can be made if there is pain on pressure over some portion of the mastoid, with constriction of an external meatus, retention of pus, and the presence of granulations. In cases of cholesteatoma it is more difficult to decide, because frequently the pain is slight; while, on the other hand, in osteosclerosis the pain is often quite severe.

**Prognosis.** A guarded prognosis should always be given when the patient is debilitated, tuberculous, or

cachectic, or there are extensive caries and necrosis of the temporal bone or some intracranial complication.

**Treatment.** Whenever symptoms of mastoid disease are at all well marked in a case of chronic purulent otitis media, the first object of the surgeon should be to see that there is good drainage from the middle ear. All granulations or polypi should be carefully removed from the canal, so that one can see the drumhead or what remains of it. At times, especially when the pain in the mastoid is due to inflammation itself, and not to the retention of pus or cholesteatomatous masses, antiphlogistic measures will be sufficient; but, as a general rule, it is much more advisable to open the mastoid antrum, for with only slight symptoms a patient may develop some intracranial complication, and it is not prudent to wait long before operating.

If only a rim of the drumhead remains (see Fig. 101), while the ossicles are carious and the disease seems to be limited mostly to the attic and antrum, it is undoubtedly true that in some instances a cure can be established by excision of the drumhead and ossicles, and by curetting and washing out the attic and tympanic cavity with antiseptic solutions through a middle-ear canula. The same holds true of cases in which the perforation is in Shrapnell's membrane and the pus is pent up in the attic.

When the attic contains cholesteatomatous masses it is always advisable to open the antrum, for the surgeon can never be certain of the extent of the disease until he has explored the mastoid cells. On perforating the outer cortex of the mastoid he may find complete destruction of the entire mastoid cavity.

The surgeon should always operate whenever there are sinuses in the mastoid region leading to carious bone, or when the posterior bony wall of the meatus is diseased.

In certain cases in which the mastoid becomes eburnated and the cells have disappeared, great relief will

FIG. 101.



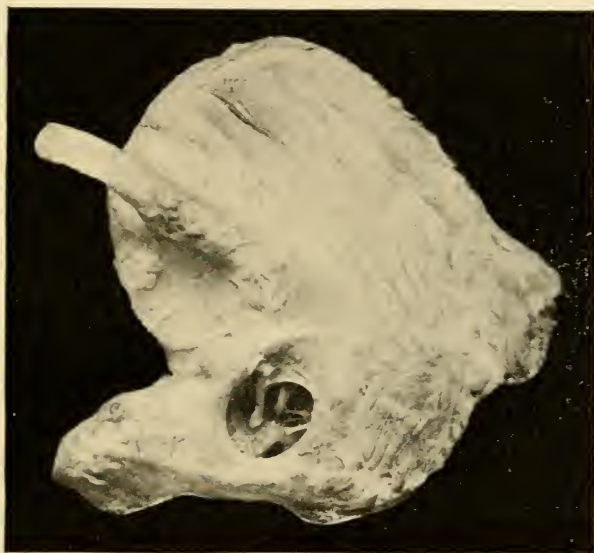

Drumhead almost entirely destroyed. Rim of membrane left in the upper portion. Ossicles bound down by adhesions. Long handle of malleus attached to inner wall of middle ear.

follow the chiselling away of portions of the mastoid process, and especially an opening communicating with the antrum.

In chronic mastoid inflammation it is always advisable to enter the antrum, and thus be able to wash it

out, together with the middle ear, through the opening behind the auricle. In a pneumatic or diploëtic mastoid process one should investigate the entire bone, from the antrum down to the tip, being careful not to injure the sigmoid sinus, which occasionally runs very close to the antrum in a sclerosed or diploëtic mastoid process. If the operation is carefully done under aseptic conditions, and the patient's general health is fairly satisfactory, the operation is generally successful. In cases of diabetes, when the disease is in an advanced stage, the operation is one of more or less gravity, but should be undertaken when the patient's life is in danger from extension of the inflammation to the brain.

The same instruments are used as in the operation for acute mastoid disease, and the same solutions. The incision is identical with the one recommended previously, so that the entire mastoid process can be inspected.

In cases of *osteosclerosis* it is generally sufficient to chisel away sufficient bone to reach the antrum and establish drainage with the middle ear. Such a procedure generally relieves the pain, which is so distressing to the patient.

One should, of course, be most careful not to injure the sigmoid sinus, which may be exposed and covered over with granulations, or the facial nerve, or the dura itself.

Instead of the disease being limited to the mastoid process, the surgeon may find that the posterior bony wall of the meatus or the walls of the tympanum are carious. With the object of removing the outer wall of the attic and the posterior superior bony wall of the meatus, surgeons have devised different methods of

operation—the idea being to expose entirely the tympanic cavity and remove all carious bone. This procedure—viz., removal of the posterior superior bony wall and outer wall of the attic—is indicated in cases in which there is extensive caries involving the attic and antrum, the middle ear or bony meatus, and especially where there are cholesteatomatous masses or numerous granulations or polypi which impede the drainage from the tympanic cavity.

**KÜSTER'S METHOD.** The auricle is first detached from its insertion, and displaced forward. An incision is made close to the pinna and behind it, as in the mastoid operation, from the tip of the mastoid to the commencement of the helix. The tissues are divided down to the bone, and the periosteum pushed aside so that the posterior superior portion of the meatus is exposed. The cartilaginous meatus is then, by means of a periosteum elevator, carefully pushed away from its posterior superior attachment, being pulled downward and forward. The further steps in the operation depend very much on the extent of the carious bone. If the disease is limited to the outer wall of the meatus it may be necessary to remove this alone by means of small chisels or the sharp spoon, or the surgeon may think best to open the antrum in the usual way, and afterward to cut away the posterior superior wall of the external meatus to the tympanum. One should be careful to avoid the facial nerve, which lies, however, in the deeper portion of the posterior wall. A small gouge or cutting forceps is best adapted for removing the bone. The necrotic malleus and incus should be excised, and, if necessary, almost the entire mastoid process, antrum, middle ear, and external meatus can

be transformed into one large cavity. This operation is particularly indicated in cases of cholesteatoma.

The wound is then irrigated with bichloride solution and packed with iodoform gauze. A drainage-tube is introduced into the external auditory canal to keep the cartilaginous meatus in position, and the auricle is replaced. When the wound behind the ear is a large one, it is well to pack it with gauze and allow it to granulate up from the bottom. If, however, the posterior superior wall alone has been removed, the iodoform gauze can be inserted through the external meatus, and the wound behind the auricle closed by sutures.

STACKE OPERATION. Stacke divides his operation into three steps :

1. Incision through the soft tissues.
2. Removal of the cortex of the suprameatal triangle and the posterior bony canal, and the extraction of carious ossicles, with curetting of the tympanum, aditus, and antrum.
3. Construction of the flap from the membranous canal and its application to the walls of the bony canal, antrum, etc.

The various steps in the operation are performed as follows : An incision is made through the soft tissues, following closely the attachment of the auricle, and extending from one centimetre below the mastoid tip upward to a point a little above and forward of the superior border of the external auditory meatus ; the lower two-thirds of the incision is made directly down to the bone through the periosteum ; the upper third extends through the skin only down to the fascia of the temporal muscle. This muscle and fascia are then drawn aside and an incision made through the perios-



teum underlying them and bordering upon the superior margin of the bony meatus. The periosteum of the anterior flap is then elevated and drawn forward until the suprameatal triangle and posterior wall of the bony canal are plainly exposed, this procedure being simplified at times by cutting away a few fibres of the sternocleidomastoid muscle at the tip, so as to afford greater room. This stage of the operation is completed by separating the membranous canal from its bony attachments and by pulling it outward. A retractor is then introduced and the soft parts are pulled forward so that the bony structures, including the tympanic ring, are readily seen.

The second step consists in cutting the tensor tympani muscle and extracting the malleus, if it is visible, through the canal; then the tympanic ring is cut away in the superior posterior quadrant and the attic opened, a probe being passed upward and backward into the antrum while the overlying cortex and remainder of the posterior bony wall are removed with a chisel. The probe acts as a guard to ensure the safety of the facial nerve. By such means the antrum, attic or aditus, and tympanum are converted into one large continuous space, which must be thoroughly curetted for the removal of granulations and all soft carious spots in the contiguous walls.

The third step in the operation consists in a horizontal incision being made in the vertical meridian of the membranous canal above and extending from the tympanic ring, the entire length of the canal, outward to the concha. A second incision is now made, beginning in the concha, where the first one terminates, and running at right angles to it downward and backward in the canal, thus making a nearly four-cornered flap, which is crowded backward and upward so as to cover as much



as possible of the denuded bone, and at times partly covering the exposed wall of the antrum. Antrum, aditus, and tympanum are now packed with gauze, without any irrigation, and the skin of the upper half of the flap closed with sutures, the lower half being covered with antiseptic gauze and bandaged.

The object of the subsequent treatment is to secure, if possible, a smooth epidermal covering of the large cavity made in the bone. Granulations form upon the raw surface of the bone, and when they become exuberant should be cauterized with nitrate of silver or the galvano-cautery. The epidermis should advance from the sides and cover the entire surface.

Stacke keeps the patient in bed for seven or eight days. The outer dressings may be removed earlier, but the deeper dressings are not changed until the eighth day. The dressings after this are changed more frequently, and finally are dispensed with when it is apparent to the surgeon that the epidermis has covered more or less of the excavation.

**SCHWARTZE-STACKE OPERATION.** Schwartz's operation differs in several important points from the method advocated by Stacke. In the first place, Schwartz does not believe in separating the entire membranous canal from its bony attachments and in pulling it out, provided the calibre of the canal is not abnormally narrow. He leaves the anterior wall attached to the bone, in order to prevent subsequent necrosis and the formation of a sequestrum in the external meatus. He introduces a slender retractor and pulls the soft parts forward, thus gaining a sufficient amount of space. Then he opens the mastoid antrum first of all, starting from the outer surface of the mastoid process in the usual way, and he

proceeds from this point to complete the operation, instead of cutting the bone from within outward, as Stacke suggests—viz., by beginning the operation in the attic and then passing a probe upward and backward into the antrum as a guide for entering the latter cavity.

Schwartz does not believe in the use of the Stacke protector, for the reason that it is likely to injure the tegnum tympani. He recommends, on the other hand, a broad chisel, and considers that with short and careful blows of the hammer there is little danger of injuring the stapes, which usually lies embedded and protected in the swollen mucous membrane.

He advises the use of a sublimate solution (1 : 1000), not only during the operation, but later in the changing of the dressings whenever there is any noticeable fetor. He also recommends the syringing of a sterilized salt solution through the Eustachian catheter into the middle ear in those cases in which there is caries about the tympanic opening of the Eustachian tube. If there is no fetor, however, he does not irrigate the wound, but simply dusts over it some iodoform powder. He does not close the mastoid wound at all immediately after the operation, believing that the packing with gauze cannot be successfully accomplished through the external auditory canal alone.

Schwartz does not change the first dressings till the sixth day, unless the patient has fever, or a discharge from the wound, or else complains of pain. If, on the other hand, the surgeon has decided to close the mastoid wound immediately after the operation, he should not allow the dressings to remain unchanged longer than three days, for fear that the retained secretion may force open the sutures.

As iodoform gauze tends to irritate the tissues and to favor the growth of exuberant granulations, it should be used only in the first dressings. Otherwise he prefers simple sterilized gauze, and when the epidermis begins to form he advocates the use of aristol powder, to protect the newly formed skin. He discontinues the tampons and allows the mastoid wound to close through cicatricial contraction, when the epidermis has already extended over the greater portion of the antrum, aditus ad antrum, and middle ear.

In order to prevent the occurrence of stenosis and the growing together of exuberant granulations, the latter should be destroyed with a knife especially constructed for the purpose or by means of the galvano-cautery. Great care must be taken to keep the aditus and antrum open in order to secure good drainage.

Schwartz believes that the employment of the lead-nail is preferable to the packing of the wound with gauze in many cases, because the latter method is extremely painful, and since the treatment must be kept up for weeks, this is an important consideration, especially in the case of children. On account of the severe pain experienced in changing the dressings, it is often advisable to moisten the tissues with a 20 per cent. solution of cocaine.

Various modifications of these different operations have been suggested and practised by different surgeons. The best method of operative procedure, however, is to first cut down on the mastoid process and lay bare the antrum, and then decide, according to the indications, just what operation is best adapted to each individual case, the object being to remove all carious bone without doing injury to the facial nerve.

## CHAPTER XII.

### INTRACRANIAL COMPLICATIONS.

#### **BRAIN ABSCESS. THROMBOSIS OF THE SIGMOID AND OTHER SINUSES. LEPTOMENINGITIS.**

As a result of chronic purulent otitis media and mastoid inflammation, and, occasionally, of acute purulent otitis media, the thin roof of the tympanum or antrum is liable to be perforated through osseous erosion, and in consequence there follows either a collection of pus in the middle cranial fossa between the bone and the dura—an extradural abscess—or else an abscess forms in the temporo-sphenoidal lobe. When erosion takes place in the bony wall of the mastoid process, which lies over the sigmoid sinus, a collection of pus usually forms about the sinus, while the latter becomes surrounded with granulation tissue; or a thrombus forms in the sigmoid sinus itself, or else an abscess is developed in the cerebellum.

Before erosion takes place the tympanic roof or inner wall of the mastoid process becomes very thin and of a dark color. The minute veins are often thrombosed, and, owing to the ulceration of the bone, granulations are thrown out from the external surface of the dura or from the wall of the sigmoid sinus, as the case may be, which is nature's method of resisting the further advance of the disease. Absorption of the carious bone takes place at the same time. One should be very care-

ful, therefore, in the removal of polypi from the tympanic cavity, especially when the disease has existed for a long time, for fear of wounding the dura, which rests on the tympanic roof. In the same way, the sigmoid sinus can easily be injured by scraping away softened bone and granulations in operations on the mastoid process. After removing granulation tissue from the dura mater one is apt to find the latter considerably thickened (see Fig. 103). Granulation cells and a plastic material are often found which project upward into the brain substance and become adherent to the pia mater, so that the veins and lymphatics of the pia are liable to be affected. Very small thrombi are undoubtedly carried by the smaller branches of the cerebral arteries which supply the temporal lobe, and in this way give rise to cerebral abscess. The morbid products may also reach the brain tissue by means of the perivascular sheaths. Occasionally it is impossible to find any aperture in the bone, although the latter may be very much discolored.

Cases have been reported, especially in children, in which infective processes have reached the dura from the middle ear by means of the petro-squamosal or other sutures, and in such the vessels have been thrombosed. In tubercular disease the entire petrous bone may become carious and nothing remain of it except a thin shell, and in consequence of such disease, tubercular meningitis may develop. When erosion of the bone takes place, either through the tympanic roof or through the inner wall of the mastoid, the patient may have a suppurative leptomeningitis, together with an extradural or cerebral abscess. The roof of the tympanum may be eroded at the same time that the sigmoid sinus is

involved, and, as a result, there may be an abscess in the temporo-sphenoidal lobe, together with an infective thrombus in the sigmoid sinus. When these complications are all present in one case, there is great difficulty in making a diagnosis. The plate of bone separating the sigmoid sinus from the mastoid cells is extremely thin, so that erosion of the bone is very apt to be observed at this point. The bone first becomes discolored and softened, and then granulations are thrown out. A collection of pus is found either between the sinus and the bone or behind the sinus, in the direction of the occipital bone. The walls of the sinus become thickened and a thrombus forms, the presence of which may not give rise to any immediate mischief; while, on the other hand, in an incredibly short space of time the patient may have most serious and alarming symptoms of sinus thrombosis. If left to nature, the wall of the sinus may become softened so that a minute perforation takes place. Hemorrhage does not follow, because the vessel is generally occluded both above and below the aperture. By means of the cerebellar veins the infection extends to the cerebellum, or emboli may be carried to the cerebellum through the smaller cerebellar arteries and their perivascular sheaths. As a general rule, however, there is direct contact between the sigmoid sinus and the cerebellar abscess, and the infective processes extend from the dura in the same manner as in the case of an abscess in the temporo-sphenoidal lobe. In extremely rare instances the pathogenic processes reach the cerebellum from the tympanic cavity through the internal auditory meatus along the sheath of the auditory or facial nerve. Beside an extradural abscess, or an abscess in the temporo-sphenoidal



lobe or cerebellum, there may be an abscess formed between the dura and pia mater, which may become circumscribed through adhesions ; in consequence of which there may be inflammation and possibly ulceration of the brain tissue, with softening. The pus may escape through a perforation in the membranes of the brain on to the outer surface of the dura or through the roof of the tympanum.

As a general rule, when an abscess has formed in the temporo-sphenoidal lobe, there will be found an opening at the base of the brain which communicates with it, so that abscesses occurring in this portion of the brain are generally caused by direct extension from the seat of the disease—a point to be remembered, for, in operating, the surgeon should always try to reach the seat of the infective process.

### CEREBRAL ABSCESS.

Under this heading should be included (1) extradural abscess, (2) intradural or cerebral abscess—(a) *cerebral*, and (b) *cerebellar*.

#### EXTRADURAL ABSCESS.

As already mentioned, the pus in an extradural abscess may be found between the dura mater and tympanic roof or about the sigmoid sinus after the infective process has extended from the mastoid cells. Frequently, when operating for mastoid inflammation, the surgeon finds a carious opening just over the sinus, even when the symptoms were only those indicating mastoid disease.

A boy, ten years of age, who came to my clinic, had a careworn expression, cold hands, a rapid and bound-



ing pulse, and a temperature of 103° F. He had no distinct chill, but on the preceding day had felt chilly sensations. He gave a history of an occasional discharge from both ears for several years, and for the preceding three days had severe pain in the left mastoid process. He heard the watch only by contact. There was a distinct swelling over the left mastoid, with a point of fluctuation just over the antrum. The mastoid cells were opened, and pus and softened bone were removed from the entire process. The sigmoid sinus was not involved. A probe was introduced into the middle cranial fossa through a carious opening in the tympanic roof. The incision was carried upward, and the bone cut away with rongeur forceps and chisels, so as to expose the dura and evacuate the pus. While the temperature was quite high in this case, it does not follow that this is the rule, for frequently there is but little if any fever. A short time ago a patient came under my care who had a temperature but slightly above normal. He had had a chronic purulent otitis media of some years' duration. He consulted me on account of a sudden pain in the mastoid on the same side. He also had slight facial paralysis. An immediate operation was performed, and not only were the mastoid cells filled with softened bone and pus, but there was a large carious opening through the tympanic roof. This opening was enlarged and the pus evacuated. Recovery followed. It must not be forgotten that a leptomeningitis or phlebitis of the sigmoid sinus may complicate a case of extradural abscess.

**Symptoms.** There are no distinct symptoms by which the surgeon can make a diagnosis of extradural abscess before operation, for, as previously mentioned,

osseous erosion in the tympanic roof or in the thin plate of bone covering the sigmoid sinus is frequently only discovered at the time of opening the cells. One must remember that such an accident is liable to occur, especially when streptococci are present in the discharge, or the patient has tuberculosis or one of the exanthematous diseases. Most cases of extradural abscess occur in connection with chronic purulent otitis media. It may be stated, however, that cases have been observed in which erosion has taken place during an attack of acute otitis media. One may suspect the existence of an extradural or subdural abscess when the discharge suddenly becomes less or ceases altogether, and the patient shows signs of meningeal irritation. A fatal result may follow from basilar meningitis or abscess of the brain.

**Treatment.** The same incision behind the auricle should be made as in the operation for mastoid disease. If an opening has occurred in the tegmen tympani or tegmen antri, the incision in the soft tissues should be carried upward and curved forward around the upper border of the auricle, thus displacing the latter forward so that the surgeon will be enabled to cut away the bone with forceps and chisels, and thus have an opportunity of exploring the middle cranial fossa and of removing all carious bone. A narrow strip of iodoform gauze should be inserted through this opening and the wound allowed to fill up with granulation tissue. The mastoid cavity should be treated in the manner already described (see chapter on Mastoid Diseases). The surgeon should never inject any solution into the cranial cavity unless he is certain that there is no opening in the dura. The edges of the wound should be washed with a saturated boric acid solution.

## INTRADURAL OR CEREBRAL ABSCESS.

Abscesses of the brain occurring as a result of middle-ear inflammation are usually found in either the temporo-sphenoidal lobe or the cerebellum. Cases of extradural abscess are much more frequently observed than

FIG. 102.



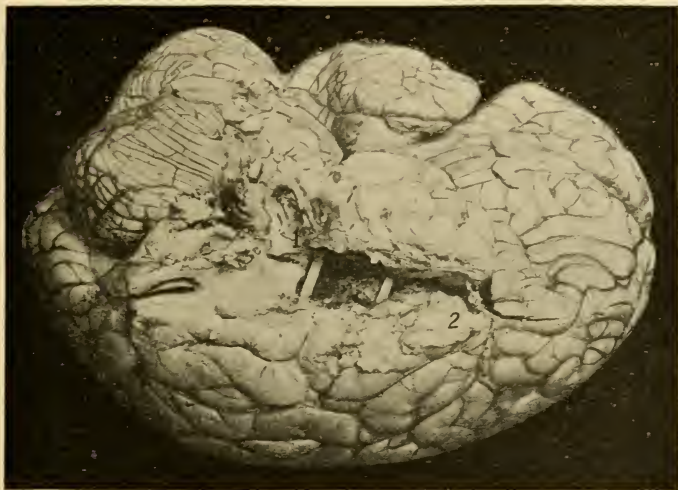

1. Primary abscess cavity connected with sinus in tympanic roof. 2. Secondary abscess cavity in temporo-sphenoidal lobe. Both abscess cavities found free from pus at autopsy.

abscesses either in the temporo-sphenoidal lobe or cerebellum. Cerebral abscess almost always occurs in connection with chronic purulent otitis media, although a case<sup>1</sup> of temporo-sphenoidal abscess has been reported which followed acute otitis media (see Fig. 102). In

<sup>1</sup> Bacon : Archives of Otology, 1896, vol. xxv., No. 3.

this case the disease was mostly limited to the attic, the acute otitis media being of only eight weeks' duration. Several incisions were made in Shrapnell's membrane, which not only gave exit to a few drops of pus, but afforded, at the same time, great relief to the patient. He finally consented to enter the hospital and receive proper treatment, but only after serious symptoms had

FIG. 103.



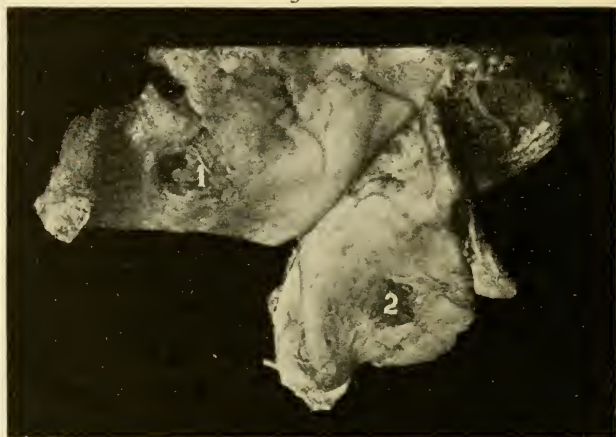

1. Carious opening in tympanic roof. 2. Thickened dura turned back, but when in position covers carious opening.

manifested themselves. An operation was performed and an abscess in the temporo-sphenoidal lobe evacuated. He died, however, two hours after the operation, apparently from shock (see Fig. 104). At the post-mortem a carious opening was found in the tympanic roof (see Fig. 103), with thickened dura over it, and a small sinus in the latter leading to a small cerebral abscess cavity, which was empty. Another abscess

cavity was found at the inner half of the third temporo-sphenoidal convolution (Fig. 102). This cavity was also free from pus, as it had been evacuated at the operation. There was probably some connection between the two abscess cavities, although none could be detected with a probe. In three cases<sup>1</sup> of abscess in the temporo-sphenoidal lobe and one in the cerebellum in which an operation was performed, all were due to chronic purulent otitis media.

**Symptoms.** The first stage of abscess is usually marked by irregular symptoms, such as irritability, pain, nausea, or vomiting, and frequently the discharge from the ear becomes scanty or stops altogether. The occurrence of a change in a patient's disposition—viz., a talkative person becoming morose, or *vice versa*—is another symptom of importance. The patient frequently complains of chilly sensations. As the disease progresses the cerebration becomes dull and the patient appears stupid and restless. When pus has formed in the brain the most important symptoms are a distinct lowering of the pulse-rate and a temperature either slightly above normal or subnormal (see Fig. 104). There are exceptions to this rule, for in a case<sup>2</sup> of temporo-sphenoidal abscess reported by me the pulse was rapid and the temperature very high, with marked fluctuations, so that thrombus of the lateral sinus was suspected (see Fig. 105). The patient was a young man, thirty-two years of age, who had had a chronic otorrhœa on the left side for at least fifteen years, as a result of measles. He received no treatment to speak of during

<sup>1</sup> Bacon : New York Eye and Ear Infirmary Reports, January, 1897.

<sup>2</sup> New York Medical Journal, August 15, 1896.

this time, until his family physician was suddenly sent for. He had at that time a temperature of 104° F.,

Fig. 104.

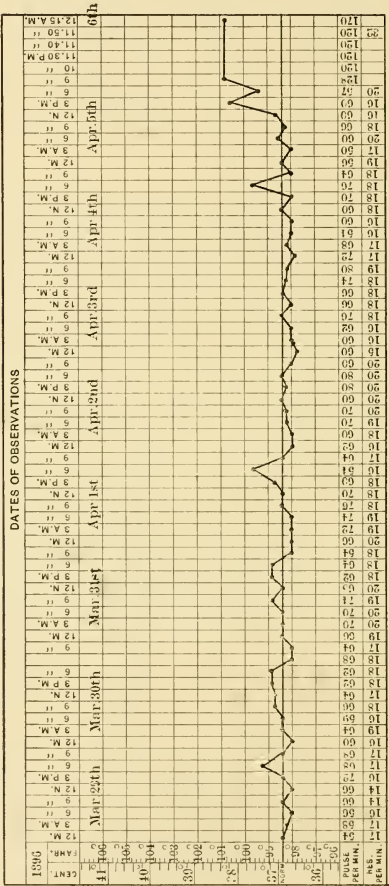

Temperature-chart of a typical case of abscess of the brain without complications, following acute purulent otitis media.

an intense headache, and marked pain in the ear. Later he had a severe convulsion lasting twenty min-



FIG. 105.



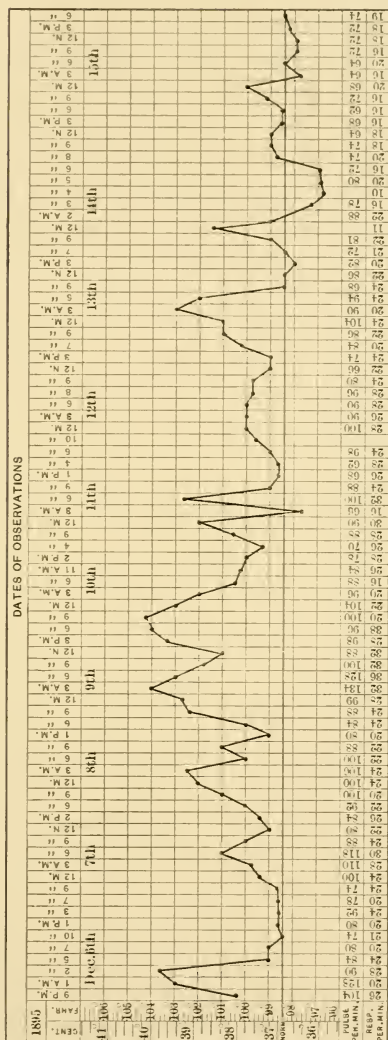

Temperature-chart of an uncomplicated case of abscess in the temporo-sphenoidal lobe, as a result of chronic suppurative otitis media. Course of the temperature very unusual, suggestive of sinus thrombosis.



utes, with violent muscular twitchings and frothing at the mouth. He also had chills.

The symptoms were characteristic of sinus thrombosis. At the operation, however, the sinus was found normal, but there was a large abscess in the temporo-sphenoidal lobe. The case proves that, exceptionally, a patient with a cerebral abscess may have chills, a high temperature as well as convulsions, so that a differential diagnosis between abscess of the brain and sinus thrombosis becomes extremely difficult.

When aphasia develops in a patient with a chronic purulent otitis media of the left side, it is fairly certain, if the patient is right-handed, that there is a collection of pus in the temporo-sphenoidal lobe. This symptom is of the highest diagnostic value—*optical aphasia*, so called and described by different writers. The patient, when shown an object, knows it, but is unable to name it; but he is able to recognize and understand its name, and will often describe the object. He can sometimes name the object if allowed to handle or smell it. In the case referred to, where the temperature was high, the patient had well-marked aphasic symptoms. Beside the difficulty of naming an object, he could not at once or very readily call to mind the appearance of the object. Starr has called this symptom *visual amnesia*, and says “it is due to a suspension of function of an association tract lying in the temporo-occipital lobes and occupying the white matter deep under the cortex. It lies in a position in which it is almost inevitably affected by abscess of the temporal lobe developing after otitis media. In left-handed persons it will occur in abscess of the right side.” Severe headache is also an important symptom. Inflammation of the optic nerve may or may not

be present. It is more frequently observed in cases of cerebellar than of temporo-sphenoidal abscess. The mastoid cells are often found to be dense and like ivory in cases of cerebral abscess. This seems to me an important point, for in such the pus is likely to perforate the tympanic roof, and thus cause an extradural abscess or an abscess in the temporo-sphenoidal lobe. Percussion of the skull on the affected side frequently causes pain, and Macewen has called attention to the fact that there is a difference in the percussion note on the side of the head in which the abscess is located. Other symptoms sometimes noticed are digestive disturbances, increase of reflexes in the limbs of the side opposite to the abscess, a difference in the size of the pupils, and facial paralysis.

In *cerebellar abscess* the most characteristic symptoms, beside slow pulse and low temperature, are severe headache, nausea, vomiting, vertigo, a staggering gait, and facial paralysis. Facial paralysis may be due to pressure on the nerve in the pons. It must be remembered that the nerve may be affected in its course through the middle ear. I have seen a case in which the pulse was slow and the patient had vertigo, vomiting, deafness, severe headache, etc., so that a diagnosis of cerebellar abscess was made. When the antrum was opened the semicircular canals were carious, which fact accounted for the symptoms. It is very important to examine thoroughly the external auditory canals in all cases of suspected cerebral abscess; for instance, in the case of a child who was brought to my clinic a short time ago, and who had characteristic symptoms of cerebellar abscess, including choked disks with retinitis, removal of granulations from the middle ears, with the estab-

lishment of proper drainage, effected a cure. The choked disks and retinitis disappeared.

I have reported a case of cerebellar abscess<sup>1</sup> in which I not only removed a button of bone at point *G*, Fig.

FIG. 106.



*A.* External auditory meatus. *B B'*. Reid's base-line running from lower margin of the orbit through the centre of the external auditory meatus. *C.* Trephine opening,  $\frac{3}{4}$  inch in diameter, to expose temporo-sphenoidal abscess, centre-pin of trephine being placed  $1\frac{1}{4}$  inches above the centre of the external bony meatus. *D.* Point at which the mastoid antrum should be opened. *E E'*. Position of sigmoid sinus. *F.* Trephine opening,  $\frac{3}{4}$  inch in diameter, for exposing sigmoid sinus, centre-pin of trephine being placed at a point 1 inch behind and  $\frac{1}{4}$  inch above centre of external bony meatus. *G.* Trephine opening for cerebellar abscess, centre-pin being placed 2 inches behind and  $\frac{1}{4}$  inch below centre of external bony meatus.

106, having first laid bare with chisels the sigmoid sinus, but I also trephined the skull at point *C*, to investigate the temporo-sphenoidal lobe and the upper wall of the

<sup>1</sup> American Journal of the Medical Sciences, August, 1895.



PLATE III.



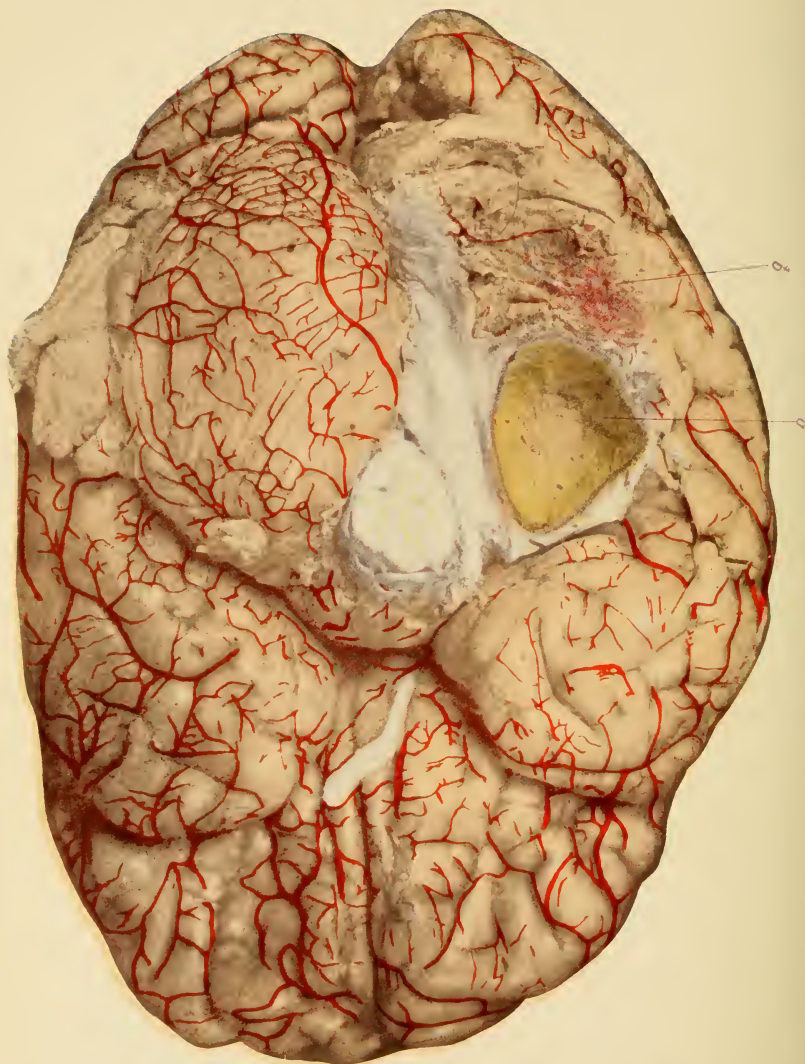

Abscess of cerebellum secondary to chronic suppurative otitis media. The right cerebellar hemisphere has been divided and the lower half removed, exposing the abscess cavity and its wall (*a*) and the area of hemorrhagic softening posterior to the abscess (*b*).

tympanic cavity. The case was that of a male, aged thirty-one years, who had had a purulent discharge from the right ear for five years. When admitted to the hospital the prominent symptoms were nausea, vomiting, and vertigo. The vertigo was not only present when lying down, but was much more marked when he tried to stand. He also complained of severe pain in the head. He had a staggering gait from the first, with an inclination to fall toward the left. Other symptoms were facial paralysis (right side), œdema of the right optic nerve, slow pulse, and a temperature but slightly above normal. At the autopsy an abscess was found in the right cerebellar hemisphere (see Plate III.).

Other symptoms of cerebellar abscess sometimes observed are: slowing of the respiration; Cheyne-Stokes respiration; repeated yawnings; slowness of cerebation and general apathy; irritability and intolerance of light; delirium; rigidity of the neck and retraction of the head; clenching of the teeth from rigidity of the muscles; nystagmus; motor or sensory paralysis. If the medulla is affected at a point low enough, the paralysis may be unilateral and on the same side as the abscess. If, however, the pons is more involved on the side of the abscess, the paralysis will be apparent on the opposite side.

When there is a cerebellar abscess together with sinus thrombosis, there may be rigors or chills, with high temperature and tenderness along the course of the jugular vein, if that vessel is affected. Suppurative leptomeningitis is another complication which may occur and thus render the diagnosis more difficult. Diffuse leptomeningitis gives rise to high temperature (without remissions which are characteristic of infective



sinus thrombosis), a rapid pulse, general irritability, and with the special senses very acute.

In 1888 an operation for cerebral abscess following disease of the ear was performed by Dr. Robert F.

FIG. 107.



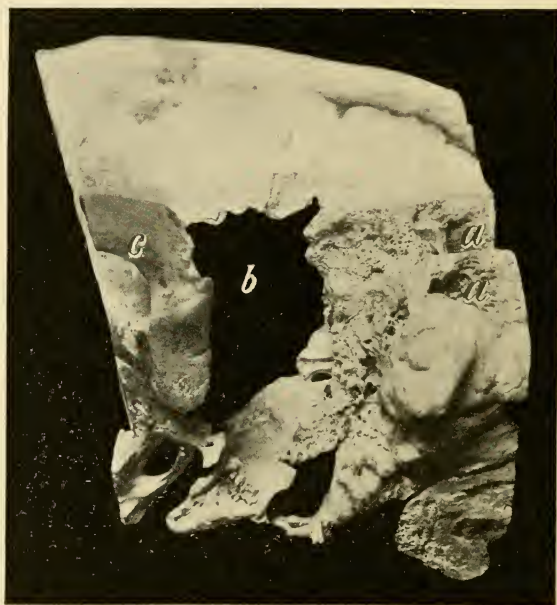

Left temporal bone of a patient who died of cerebral abscess.

*a, a.* Openings in the sclerosed mastoid process, made with chisels. *b.* Large carious opening leading into the middle cerebral fossa. *c.* Zygoma.

Weir and myself. The patient<sup>1</sup> was under my care at the New York Eye and Ear Infirmary for chronic suppurative otitis media, with extensive necrosis of the temporal bone. He had had a purulent discharge from

<sup>1</sup> Transactions of the American Otological Society, 1888.



the ear for the preceding two years. The mastoid process was opened in two different places (see Fig. 107), and was found very dense, but it did not contain pus. Subsequently an abscess was located in the temporo-sphenoidal lobe and the pus was evacuated. The patient's condition improved somewhat for a time, but he passed into a comatose condition. The immediate cause of death was secondary hemorrhage from a vessel in the brain.

When not interfered with by operative measures a cerebellar abscess terminates, as a rule, in death. The patient may gradually pass into a comatose condition, while the pus from the abscess escapes on to the surface of the brain or bursts into the ventricles. When the pus reaches the surface of the brain a new inflammatory action is set up, leading possibly to acute leptomeningitis. As a result the temperature becomes high and the pulse rapid. Other symptoms are vomiting, great restlessness, rigidity of the limbs, great weakness, and clonic spasms. When the pus suddenly bursts into the ventricles the patient's condition changes at once. The temperature rises suddenly to  $104^{\circ}$  or  $105^{\circ}$ ; the pulse becomes very rapid; the respirations are increased in frequency; muscular twitchings occur, followed by convulsions, coma, and death.

Abscesses have become encapsulated and remained quiescent for years without giving rise to serious trouble, but such instances are extremely infrequent. Cases have been reported also in which abscesses in the temporo-sphenoidal lobe have drained through a carious opening in the tegmen tympani, and the pus has escaped through the external meatus. A cerebellar abscess has also been reported where the pus forced its way through

a carious opening in the sigmoid groove, the sinus having been destroyed. Occasionally, but very rarely, an abscess may drain in this way and be followed by recovery.

One should never for a moment anticipate such a result, for the time to operate successfully is at an early date, before the patient has passed into a comatose condition.

It is frequently very difficult to make a differential diagnosis between cerebral abscess, sinus thrombosis, and meningitis, as at times one or more of these diseases may occur in the same case.

It is impossible to know the percentage of recoveries of brain abscesses, for, as a rule, all successful cases are reported, but the same cannot be said of unsuccessful ones. Of ninety-two cases of abscess reported to July 1, 1895, by Koerner, fifty-one recovered. Of 139 cases of sinus thrombosis, including some that have not been recorded as yet, ninety-five terminated in recovery, so that the surgeon is fully justified in operating. An exploratory operation whereby the dura is exposed and a needle introduced into the lateral lobe of the cerebellum or temporo-sphenoidal lobe is attended with but little risk to the patient if aseptic precautions are carefully followed out.

**Treatment.** In all operations on the mastoid antrum and cells, and when opening the cranial cavity, the most thorough antiseptic precautions should be followed. Towels should be soaked in bichloride of mercury solution, 1 : 3000, and then wrapped about the head and shoulders. The hair should be shaved about the ear for a considerable area. The mastoid region and the surrounding parts should then be scrubbed with soap and water, and afterward with pure alcohol, or sulphuric

ether, or bichloride solution, 1 : 3000. The ear should be thoroughly syringed with bichloride solution, 1 : 3000, and then carefully dried and a strip of iodoform gauze pushed down into the meatus. All instruments should be sterilized. The blades of the scalpels can be dipped into absolute alcohol, and carbolic solution, 1 : 20.

The surgeon should first of all open the mastoid antrum (see Fig. 90) and make this the starting-point of the operation, for it is in this cavity that the micro-organisms exist, and where they rapidly fructify as long as the soil is fertile. Antiseptics injected into the middle ear do not reach them. Beside scalpels and retractors, it will be necessary to have a mallet, gouges, and chisels of different sizes, a periosteal elevator, forceps for controlling hemorrhage, rongeur forceps of different sizes, probes, and exploring needles. After removing all cheesy matter and granulations from the antrum, and excising the ossicles if carious, the condition of the tegmen tympani and tegmen antri should be investigated. If a sinus is found leading to the middle cranial fossa it should be enlarged, and pus, if present (extradural abscess), evacuated. The surgeon should examine the condition of the dura before injecting any solution into the extradural cavity. The latter cavity can be safely washed out with a saturated boric acid solution, provided no opening exists in the dura which leads into the pia mater or brain itself. It is best to do but little irrigation for fear of disseminating the morbid products. The cavity should be dusted over with equal parts of boric acid and iodoform, and iodoform gauze should be inserted into the wound, so that it may fill up with granulation tissue. When pus is seen to ooze from an opening in the dura, or one has reason to suspect a tem-

poro-sphenoidal abscess, the surgeon should extend the previous incision (for exposing the antrum) in a direction upward and then forward around the upper border of the auricle, thus dividing the temporal artery. The hemorrhage from this is easily controlled by means of a ligature. Another incision can be made in a direction upward and backward, and the flaps dissected so as to give the surgeon plenty of room. If the bone just above the external meatus is not too dense it should be cut away rapidly with large chisels and bone forceps, and the opening enlarged so that the dura can be thoroughly exposed. In some cases, especially where the bone is very dense or the patient is in such a condition that it is necessary to explore the temporo-sphenoidal lobe as rapidly as possible, a disk of bone should be removed with a trephine, the centre-pin of the trephine being placed at point *C*, Fig. 106, a distance of an inch and a quarter above the centre of the external bony meatus. The trephine opening should be at least three-quarters of an inch in diameter. It is probable that most abscesses in this region are the result of inflammation extending from disease of the antrum. It is, therefore, best to attack the abscess cavity at this point in order to secure the best possible drainage. From this region, also, an exploring needle may be introduced into the temporo-sphenoidal lobe if brain abscess is suspected. The instrument devised by Horsley is better adapted for this purpose than the exploring needle, as it consists of two blades, resembling an ear speculum, which can be separated after introduction, thus allowing the surgeon a view of the abscess cavity. The blades can be pushed gently through brain tissue without the use of a knife, until at least the capsule of the abscess is reached. I

have been in the habit of using a needle at least one-twelfth of an inch in diameter. The pus is likely to be very thick, so that a smaller one is useless. After the abscess cavity has been detected a free opening should be made in the dura with a scalpel, and if possible the surgeon should make the incision in the brain tissue with a director for fear of injuring some blood-vessel. A free incision can, however, be made in the temporal lobe with a scalpel if the bloodvessels are carefully avoided.

Cerebral pulsation may not be evident if the abscess is small and deeply seated. There may, however, be entire absence of pulsation even if the abscess is near the surface and the dura protrude through the bony opening. After making an opening down to the abscess, great care should be exercised in evacuating the pus and sloughs. If possible, the little finger should be introduced to remove the sloughs, or a Volkmann's spoon may be used if great care is taken and light is thrown with a head-mirror into the abscess cavity. The surgeon should endeavor to remove all the sloughs, otherwise the cavity is likely to refill with pus. The cavity should then be most gently washed out with a boric acid solution or a 1:100 carbolic solution by means of a double canula, the tube carrying away the fluid from the abscess cavity being a little larger than the other one. But little force should be employed in syringing, otherwise great damage may be done to the brain tissue. After washing out the abscess cavity, strips of iodoform gauze should be loosely packed in for the purpose of draining it. These may have to be changed every day at first, but later less frequently. Under such frequent dressings, boric acid gauze should be substituted for

fear of the toxic effect of iodoform. In the case of an acute abscess, or when all septic matter has been removed, an absorbable decalcified chicken-bone drainage-tube can be introduced and stitched to the skin, so as to keep it in position. Outside of the abscess the wound, after aseptic irrigation, should be covered first by several layers of iodoform gauze, and on top of this a pad of bichloride gauze. Outside of this a thick layer of absorbent cotton should be placed and the whole bandaged.

After several days, in the case of a chronic abscess, when the walls have become firm, a 1 : 5000 bichloride solution can be injected into the abscess cavity to advantage. In a case of mine which recovered, and in which streptococci were found, great improvement ensued after using a bichloride solution.

In the case of a cerebellar abscess, it is always advisable to first expose the sigmoid sinus, as the latter is frequently thrombosed. A horizontal incision should be made in the soft parts and carried backward so as to give the surgeon plenty of room not only to lay bare the sinus, but also to cut away with rongeur forceps the bone lying to the outer and external aspect of the sinus, and reach the abscess in that way. Otherwise the treatment is identical with that already described (abscess in the temporo-sphenoidal lobe).

If the bone is very dense, and for any reason it becomes necessary to explore the cerebellum for an abscess without first investigating the sigmoid sinus, the following method of procedure should be followed: A button of bone should be removed with a trephine (see Fig. 106) by placing the centre-pin of the instrument at a point, *G*, a distance of two inches behind and one-quarter of an inch below the centre of the external auditory



meatus. As shown in the same figure, Reid's base line extends from the lower margin of the orbit through the centre of the external auditory meatus. The directions which were formerly given for exposing the sigmoid sinus by means of the trephine were to remove a button

FIG. 108.



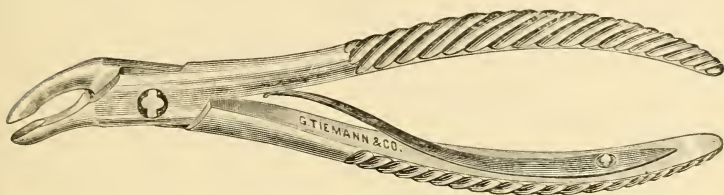

Author's rongeur forceps.

of bone by placing the centre-pin of the trephine at point *F*, a distance of one inch behind and one-quarter of an inch above the centre of the external meatus.

### THROMBOSIS OF THE SIGMOID AND OTHER SINUSES.

Before describing the symptoms of sinus thrombosis, it is important to review in a general way the gross anatomy of the brain, particularly as to its venous supply.

The superior cerebral veins collect the blood from the upper portions of the cerebrum, and after anastomosing with one another and the inferior cerebral veins empty into the superior longitudinal sinus. The inferior cerebral veins enter the lateral, cavernous, and superior petrosal sinuses. The middle cerebral vein, after being joined by branches from the frontal and temporo-sphenoidal lobes, pours its blood into the cavernous sinus.

The *sigmoid sinus* is a continuation of the lateral sinus, and is that portion which lies in the sigmoid groove.



FIG. 109.



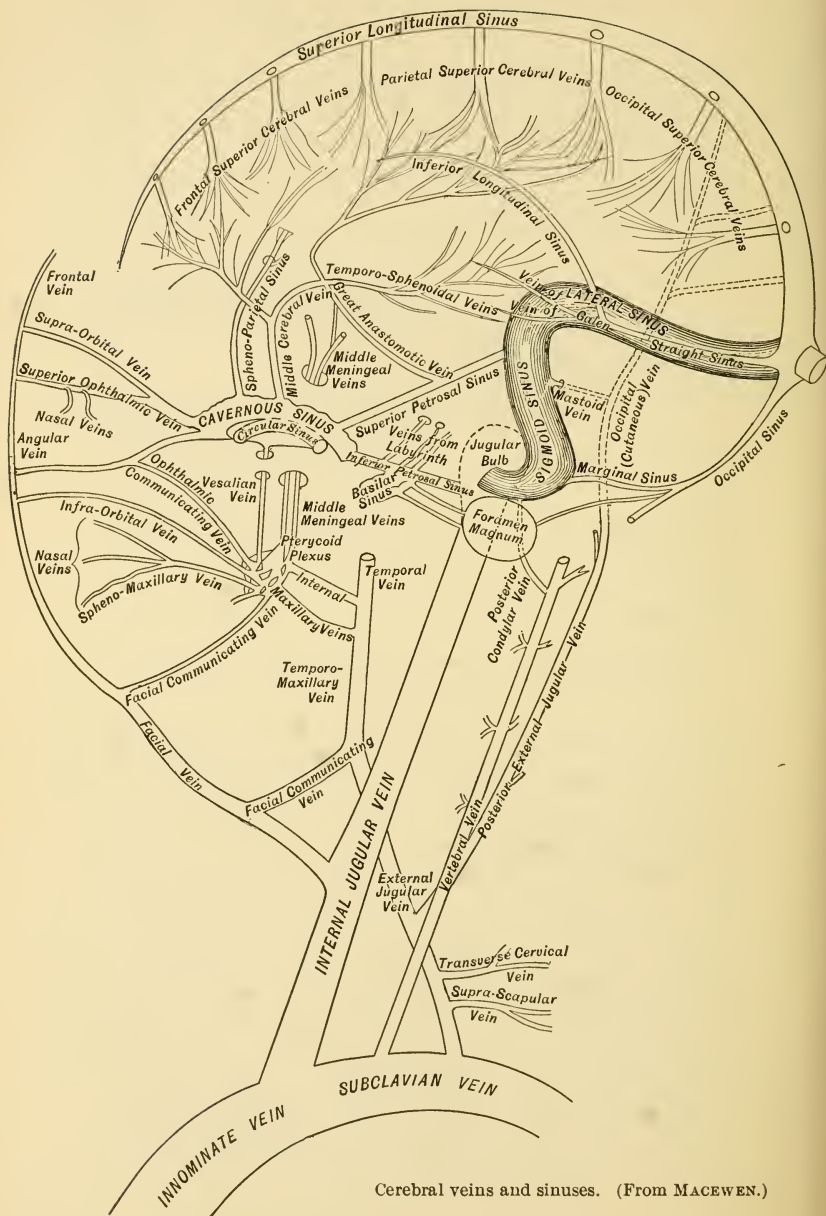

Cerebral veins and sinuses. (FROM MACEWEN.)

It is joined by the inferior petrosal sinus and forms the *internal jugular vein*. The sigmoid sinus receives blood from the superior petrosal and occipital sinuses, also from the superior longitudinal and straight sinuses by means of the lateral. The lateral and sigmoid sinuses, together with the internal jugular vein, are of especial interest to the aural surgeon, for it is in these vessels that a thrombus is most frequently found when the middle ear and mastoid cells are involved, although the other sinuses that are in communication with them are liable to be affected, especially the superior and inferior petrosals.

Small veins from the mastoid cells and tympanum also enter the sigmoid sinus, more especially at that point called the knee or the anterior convexity of the sinus. A *mastoid vein* joins the sigmoid sinus at its posterior aspect, and is frequently thrombosed when the former is involved. A thrombus forming in the sigmoid sinus may not only extend to the petrosals, but even to the cavernous sinus as well. Although not constant, there is a communication between the vessels of the external portions of the skull and the sigmoid sinus by means of the mastoid and posterior condylar veins. The latter connect the sigmoid sinus with the vertebral veins and the deep veins in the posterior part of the neck.

**Lymphatics.** The lymphatics in the scalp enter the mastoid, parotid, and occipital lymphatic glands. Some of the lymphatics of the face are superficial and others deep. The deeper ones terminate in the internal maxillary glands, while the superficial ones join the submaxillary and parotid lymphatic glands.

The lymphatics within the cranial cavity are situated in the pia mater and choroid plexus, taking their exit

from the cranial cavity along the internal carotid and vertebral arteries and internal jugular vein, and join the deep cervical glands, so that the latter glands are liable to be enlarged when there is some irritation or inflammation within the cranium. Being deeply seated, they are liable to escape detection.

From this brief review of the anatomy it will be possible to understand more readily the pathology and symptomatology of sinus thrombosis.

A thrombus may be *primary or marasmic*, as well as *secondary or infective*. The marasmic is said to occur almost always in the longitudinal sinus, very seldom in either the lateral or cavernous sinuses. It is observed in the very young or in the aged, and is generally developed during the course of some wasting disease, such as chronic diarrhœa, pneumonia, tuberculosis, and carcinoma. The heart's action becoming weakened and the blood being thickened, there is a tendency for coagulation to occur.

It is the *infective* or inflammatory thrombus that concerns the aural surgeon, and which is due to the presence of a pathogenic micro-organism, and the sigmoid sinus is most frequently affected on account of its anatomical relation to the temporal bone, more especially the mastoid cells. Infective thrombosis is seldom observed in children and aged persons. It may be due to fractures of the skull, scalp-wounds, anthrax affecting the lips, mouth, or orbital or nasal cavities, and erysipelas of the face and head. Middle-ear disease and mastoid inflammation are the most frequent causes. The thrombosis is due to the presence of some pathogenic micro-organisms, such as the staphylococcus, the streptococcus, or the pneumococcus. They may exist alone or together

in the same case. Experience teaches that the streptococcus is the most virulent and gives rise to serious symptoms. The infection may be due to direct extension of the inflammation in the bone to the sinus walls themselves, whereby they become inflamed and thickened and a thrombus forms in the interior of the sinus. There may, however, be fissures in the tympanic roof or antrum through which the infection travels, or small veins in the bone, joining with the sigmoid, become thrombosed and convey the morbid products in this manner. The most frequent cause, however, is by direct contact with the diseased bone.

When the sinus is first affected the endothelium becomes swollen and desquamates, and coagulation takes place. The deposit of fibrin may be limited to one side of the wall (parietal clot), or the whole circumference of the vessel may be involved (obstructing thrombus).

After this the clot, as a rule, breaks down so that pus is formed, and, being filled with micro-organisms, the latter are likely to be carried into the general circulation. Ulceration may take place on the wall of the sinus, but hemorrhage does not usually follow, because the thrombi formed above and below this point are firm enough to prevent the escape of blood. The infective material may also be carried by the tributary veins in the neighborhood of the thrombus into the general circulation. In some cases a partial re-establishment of the current takes place through the thrombus, by which means the pathogenic material is swept into the general blood current. Another way in which general infection takes place is by the escape of morbid products through the sinus walls into the surrounding parts, so that

another focus of infection is established whereby micro-organisms are carried into the circulation through the perivascular spaces and congested vessels.

It is probable also that the pyogenic micro-organism may give rise to general infection through absorption by means of the lymphatics. The streptococcus is most frequently found in the lymph vessels. As a result of thrombosis of the sigmoid sinus the same phenomena frequently occur in the internal jugular vein, especially its upper portion, as well as in the superior petrosal sinus and the anterior and posterior condylar veins.

When a thrombus forms within the sinus certain changes take place in its walls, owing to a peripheral exudation of plastic material which would tend to strengthen the weakened wall if the tissue should become changed into connective tissue. The same, if it occurred on the wall next to the brain cavity, would also help to prevent the occurrence of leptomeningitis through the formation of firm adhesions between the dura and membranes. Unfortunately, such is not the rule, as the plastic material is apt to break down and increase the dangers of infection. When, through ulceration of the sinus wall, an opening occurs, the pus may find its way through the mastoid foramen and form an abscess in the tissues in the posterior portion of the mastoid process. As a result of infection of the posterior condylar veins an abscess may develop beneath the deep fascia in the posterior cervical triangle. In consequence of involvement of the visceral layer of the sinus, acute leptomeningitis is the rule, although in some instances the meningitis becomes localized.

When the thrombus breaks down, the bone in its vicinity becomes of a dark brownish or greenish color,



very much softened and eroded. The discoloration or pigmentation is so marked in some instances that the course of the lateral or sigmoid sinus becomes stamped on the cerebellum itself. When the thrombus disintegrates, the infective particles are generally transmitted first to the small vessels in the lungs, so that infarctions occur, and as a result there may be an infective pneumonia or gangrene. The pleura, pericardium, brain, kidneys, or liver may also be affected in the same way, or an abscess may form in the cerebrum or cerebellum as a result of thrombosis from extension of the infective processes.

Instead of disintegration of a thrombus, the latter in rare instances becomes organized, and in such cases the same reparative inflammation takes place as in other organs of the body.

When the infective process has been slight, the obliteration of the sinus may be established at that point by means of fibrous tissue, as the result of the formation of granulations on the walls of the sinus and adjacent dura, which penetrate into the sinus itself as well as the surrounding bony tissue. Such granulations tend to prevent the entrance of infective material into the sinus.

**Symptoms.** The symptoms should be divided into (1) local and (2) general or systemic.

1. *Local.* A profuse discharge from the ear often becomes diminished in quantity. Pain is generally present, being slight in some instances, while in others it radiates over the side of the head and is excruciating. As the mastoid cells are usually affected at the same time there is more or less pain when pressure is made on the different portions of the mastoid process, and



especially in the neighborhood of the sinus and over that point where the mastoid vein enters the skull.

Œdema of the superficial tissues about the mastoid tip, extending to the region of the mastoid vein and also to the upper portion of the posterior cervical triangle, with tenderness on pressure over this area, is another symptom of importance, although the same condition of affairs exists in uncomplicated mastoid disease, especially when perforation has occurred at the mastoid tip (Bezold perforation).

When the thrombus has extended to the cavernous sinus and the ophthalmic vein has become engorged, there is likely to be a certain amount of œdema of the eyelids on the corresponding side.

The enlargement of both superficial and deep cervical glands is a symptom that cannot be relied upon. In some cases it is present, but absent in others. When the mastoid vein has not become involved, and the thrombus is located in the lower portion of the sigmoid sinus, there may be an over-distention of the mastoid vein. In some instances it has been noted that the veins on the other side of the head were more dilated than usual, owing to an increased pressure. Not only is there tenderness on pressure in the upper third of the posterior cervical triangle, but also very frequently along the course of the internal jugular vein, especially in its upper portion when the latter has become involved. This is, however, one of the later symptoms. The patient is apt to have an anxious and pallid appearance, with beads of perspiration standing out on the face and forehead.

As a result of infective thrombosis, the tissues in the cervical region become œdematous and filled with a

plastic exudation, which is liable to break down and form a large abscess, unless the source of the infection is removed. Abscesses occurring in the later stages are observed at times under the deep cervical fascia, along the course of the internal jugular vein, in the deeper portions of the upper third of the posterior cervical triangle.

Neuroretinitis is noticed in some cases, more especially in the later stages, but is not a constant symptom.

FIG. 110.



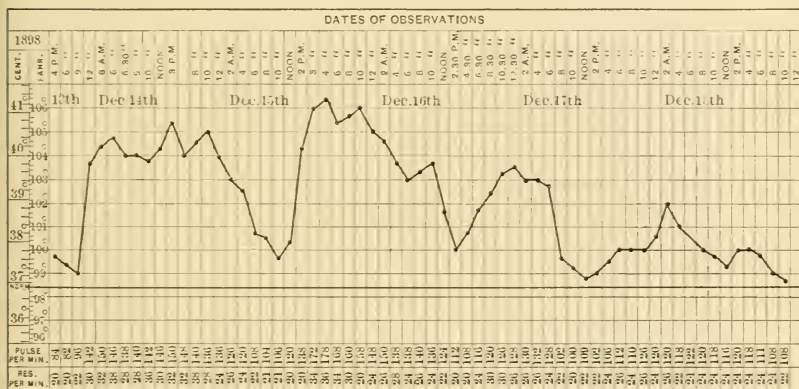

Temperature-chart of a case of infective thrombosis of the sigmoid sinus, due to acute purulent otitis media.

2. The *general* symptoms are more or less pain in the mastoid region radiating about the side of the head, a chill followed by a sudden rise in temperature to  $105^{\circ}$  or  $106^{\circ}$ , nausea, vomiting, vertigo, and constipation. In the late stages there is apt to be diarrhœa, which is due to septic poisoning.

When a patient suffering from a purulent otitis media, and especially if there are symptoms of mastoid disease,

has a sudden chill, followed by a rise in temperature, (see Fig. 110), the indications point to the formation of a thrombus, provided a careful examination of the patient's general condition has been made and other diseases can be excluded. There are apt to be marked remissions in the temperature, the latter falling frequently to  $99^{\circ}$ , but only to rise again. Rigors occur either early in the disease or may be a late manifestation, and are accompanied by profuse perspiration. The pulse and respiration are generally accelerated during the course of the disease, becoming markedly so during the late stage before a fatal termination. The patient generally retains consciousness up to the end, provided there is no meningitis or brain abscess. In only 30 per cent. of uncomplicated cases has loss of consciousness been noted. The tongue is apt to be coated, and the breath has a disagreeable fetid odor. When general systemic infection has taken place, and the disease progresses unfavorably, there are certain symptoms that predominate, namely, pulmonary, abdominal, or meningeal, according to the organs affected.

In the case of a young girl, aged nine years (see Fig. 110), who was admitted to the New York Eye and Ear Infirmary December 13, 1898, a thrombus, which was partly broken down, was found in the sigmoid sinus eleven days after the first symptoms of acute otitis media developed. Eight days before coming to the hospital she complained of severe pain in the right ear, and was unable to sleep at night. When examined there was marked redness and swelling of the tissues over the mastoid process, with a decided drooping of the soft parts of the posterior superior wall of the canal. There was decided bulging of the

drumhead, but no perforation. On December 13th the drumhead was freely incised and the mastoid cells were opened and found to contain pus. The sigmoid sinus was uncovered so that it could be opened subsequently if further symptoms pointed to thrombosis. As the temperature rose to  $106.2^{\circ}$  two days later, and there had been a high temperature with marked remissions since the operation, an operation for sinus thrombosis was performed on December 16th. A free incision was made in the sigmoid sinus and a large thrombus was removed. The blood current was re-established from the upper end of the sigmoid sinus, but from the lower end, toward the bulb, the blood flowed but slowly even after a curette had been passed well down to the bulb. Although the lower end of the thrombus contained a drop or two of pus, it seemed better not to prolong the operation by ligating the internal jugular vein on account of the patient's condition, but to wait for twenty-four hours. As the patient was decidedly better on the following day, no further operation was performed. The patient recovered.

When the lungs are implicated the first symptoms are dyspnoea and cough, with more or less localized pain in the chest. These localized areas of pain are due to infarctions. On examining the chest twenty-four or forty-eight hours later one will hear moist râles. The expectoration consists of rusty sputum, containing bacteria, and of a very fetid odor. Gangrene of the lung follows, with extensive disintegration. Death in such cases is due to exhaustion. In the abdominal type the disease is likely to be mistaken for typhoid fever. The symptoms are great weakness, loss of appetite, coated

and dry tongue, diarrhœa of a fetid character, and delirium. Rigors are infrequent.

The meningeal type is less frequently noted than the pulmonary or abdominal, and, when present, is usually associated with one of the preceding forms. Cephalalgia and vomiting are marked symptoms. The meningitis is due to the infective thrombosis, or may occur as a complication. Other symptoms are high temperature ; agitation ; considerable excitement ; tonic and clonic contractions of the face, neck, and upper extremities, or paresis ; squint ; retraction of the head and neck ; delirium in the later stages. Rigors are apt to develop when purulent leptomeningitis occurs as a complication. When the leptomeningitis extends to the spine there are, in addition, shooting pains in the spinal region, great prostration, and a feeling of tight-cord around the waist or girdle pains. The patient gradually falls into a comatose condition, although the mind is clear in the early stages.

**Diagnosis.** The difficulties in making a diagnosis of sinus thrombosis frequently arise from the complications that are likely to develop, such as meningitis or cerebral abscess, or both. In a simple, uncomplicated case, in which a patient with purulent otitis media has chills, high temperature with remissions, a rapid pulse, vomiting, and while there is more or less œdema about the mastoid tip, extending upward and over the exit of the mastoid vein and in the upper third of the posterior cervical triangle, a diagnosis of sinus thrombosis is comparatively certain. The surgeon should not wait for symptoms denoting disintegration of the thrombus and general systemic infection, as the success of the operation depends almost wholly on its early performance.

Still, cases do recover where the operation has been deferred until a late stage, but such do not offer much hope.

**THE TIME TO OPERATE.** This is a question that has been much discussed by surgeons, and, although opinions differ, the sentiment of the majority is certainly in favor of an immediate operation in a case of sinus thrombosis, as soon as the surgeon is sure of the diagnosis. Except in very rare instances, unless an operation is undertaken to remove a thrombus, a fatal result must be expected. The earlier the operation is performed the better the chances of success.

Another point in the operation about which different views have been entertained is the question as to the advisability of ligating the internal jugular vein. Those who are opposed to ligation contend that many cases have recovered without tying the vein ; that infarctions may be carried into the lungs by the other internal jugular vein, and that, as it is extremely difficult in many cases to find the vein, owing to the infiltration of the tissues, the procedure adds much to the gravity of the operation.

While it is undoubtedly true that minute infective particles can be swept into the circulation, in spite of ligation of the internal jugular vein, the general opinion is in favor of tying the vein in all cases in which the sinus contains putrid material, pus, or a disintegrated thrombus, as well as in those cases in which the presence of a thrombus in the internal jugular is evident from the cord-like induration felt along the border of the sternomastoid muscle. A thrombus may form in the sigmoid sinus in an incredibly short space of time. I have recently seen a case in which thrombosis occurred as a



result of acute otitis media of only ten days' duration, due to the presence of streptococci. I have also, during the past winter, had under my care a boy of eight who developed an acute otitis media as a result of tonsillitis. When called to see him two days later, a free incision was made in the drumhead. There were symptoms of mastoid disease at that time. At first there was an improvement, but on the third day, after incising the drumhead, the temperature gradually rose to 104.2° F. (rectal), pulse 140. At this time the boy did not complain of pain, but was stupid and inclined to sleep. Under ether an incision was then made behind the auricle, the mastoid cells were exposed from the antrum to the tip, and softened bone removed with granulations. Very little pus was found. The bone was softened, especially in the direction of the jugular bulb, and there was considerable œdema about the mastoid tip and in the direction of the upper third of the posterior cervical triangle. On exposing the sigmoid sinus it appeared to be normal. A temporary improvement followed, but the temperature soon rose again to 104.2° F. (rectal), and two days later, just one week after the beginning of the attack, the boy had a chill lasting about twenty minutes, followed by a temperature of 103.4°, and later 104.4° F. The patient was very drowsy and stupid, and had a rapid pulse. It was decided best to open at once the sigmoid sinus. The sigmoid groove was cut away so that the sinus was exposed for at least an inch and a half. A soft clot was adherent to the walls of the sinus near the bulb and was removed with a curette. The circulation was re-established at both ends of the sinus, and the latter was plugged with strips of iodoform gauze, and the wound

bandaged. The boy recovered. The case is mentioned to show that, even in patients suffering from acute otitis media, thrombosis of the sigmoid sinus may occur in an incredibly short space of time, and that one must be constantly on the alert for such a complication, especially when the temperature remains high after incision of the drumhead and the presence of streptococci has been demonstrated.

Another case<sup>1</sup> which recently came under observation was a child of four years, who had symptoms of sinus thrombosis, with a temperature of 105° F., due to a mastoid inflammation of both sides. In this patient the infection was caused by pneumococci. The boy had an attack of earache first on one side and later on the other.

A free incision was made in each drumhead, and for a short time there followed improvement. Both mastoid processes were involved, and it became necessary to remove softened bone and granulations. The temperature immediately fell, and recovery followed. At the time of each operation the sigmoid sinus was exposed, so that, if necessary, a thrombus could be removed if the patient had further symptoms characteristic of such a complication.

**Prognosis.** If the diagnosis is made at an early stage, and the operation undertaken at once, the chances of a successful result are fairly good, provided the patient's general condition is satisfactory. When septic poisoning has developed, although the chances of a favorable result offer but little hope, one should, nevertheless, remove the source of infection at once.

<sup>1</sup> Transactions of the American Otological Society, 1898.

**METHOD OF OPERATION.** The first step in the operation consists in making the usual incision behind the auricle for exposing the mastoid cells. The antrum should first be freely opened and its contents thoroughly removed. The tympanic roof should be explored for a carious opening. To uncover the sinus, the surgeon should make a second incision through the soft parts at a right angle to the incision already made for the mastoid operation, and this should be carried backward so that the flaps can be dissected away from the skull. After having removed all mastoid cells, the sigmoid groove can generally be seen in position. The bridge of bone between the sinus and the antrum should be carefully removed. The sinus in some instances lies very close to the antrum, so that if the latter is first opened and the bone is chiselled away layer by layer in a direction directly backward, the anterior knee of the sigmoid sinus will come into view, or if the bone is softened just over the sigmoid groove in the middle portion of the mastoid process, the vessel may be laid bare at that point.

The sinus should be exposed to view for at least one inch in order to give the surgeon an opportunity to determine the existence of a thrombus, and also to enable him to control the hemorrhage, if necessary. The condition of the sinus wall should be noted, whether thickened or covered with granulations or not. If the latter are present they should be carefully scraped away, so that the sinus walls can be thoroughly inspected, while with a probe one should examine to see if a sinus leads to a cerebellar abscess or not. If a thrombus is present, the sinus will appear unusually prominent, and, by palpation, it will seem firm and

dense. The sinus may or may not pulsate. It was formerly thought that if pulsation was noted there could be no thrombus, but such a statement is erroneous. If an exploring needle is introduced, its point should be directed both upward toward the torcular and also downward toward the bulb. The needle may show the presence of serum, pus, a disintegrated clot, or even blood. The withdrawal of blood does not necessarily indicate the non-existence of a thrombus, because the latter may be very soft (parietal), and there may be a stream of blood running through the centre of the vessel.

If, after exposing the sinus, the surgeon is still in doubt as to the presence of a thrombus, it is much wiser in many instances, provided the patient's condition is satisfactory, to postpone any further operative interference for at least twenty-four hours, because by inserting a hypodermic needle a perfectly healthy sinus may become infected. The only certain method of determining as to the existence of thrombosis is to make a *free incision into the sinus wall*.

If the surgeon determines that there is pus or a disintegrated clot in the sinus, or the thrombus has extended into the upper third of the internal jugular vein, as shown by the presence of a cord-like feeling along the sternocleidomastoid muscle, he should, before incising the sinus, ligate the internal jugular vein below the thrombosed portion, and the facial vein should be tied as well.

If it has been decided not to ligate the internal jugular vein, then an incision should be made in the long axis of the sinus, and all obstructions should be removed at once by means of sharp curettes. One

should first of all introduce the curette toward the torcular and re-establish the current in this direction. By means of a gauze tampon applied directly at this point, and held in position by means of the finger, the walls that have been incised being folded inward, the hemorrhage can be easily controlled. The curette should then be passed downward toward the bulb, and the current re-established as in the upper portion of the sinus.

If the blood cannot be made to flow, one should at once tie the internal jugular vein, provided the patient's general condition is such as to warrant further operative interference. Reference has already been made to a case of sinus thrombosis (see page 367), in which the internal jugular vein was not ligated, owing to the condition of the patient. On the following day there was marked improvement, and no further operation was necessary. If, however, the flow has been re-established, a gauze tampon should be applied to control the hemorrhage, while the wound should be dusted over with iodoform and boric acid, 1 : 4, and the whole bandaged.

It is unnecessary to state that the same aseptic precautions should be carried out as in operations for mastoid disease or cerebral abscess.

The dressings should not be changed for several days if the patient's general condition shows a decided improvement.

After an operation on the brain the patient is likely to suffer considerably from shock, so that the pulse becomes weak and rapid. Beside the use of strychnine, digitalis, nitro-glycerin, the inhalation of oxygen, and the administration of other remedies, the injection into the rectum of the *normal saline solution* is to be particularly recommended in just such conditions. In

extreme cases intravenous injections of the saline solution are necessary.

*The Intravenous Injection of the Normal Saline Solution.* An excellent solution for intravenous injection is the following one, which is recommended by Hare :

Calcium chloride	.	.	.	.	.	.	0.25
Potassium chloride	.	.	.	.	.	.	0.1
Sodium chloride	.	.	.	.	.	.	9.0
Sterilized water	.	.	.	.	.	.	1000 c.cm.

The vein into which the salt solution is usually injected is the median cephalic vein. The skin of the patient's arm is uncovered and scrubbed with soap and water, and then washed with a solution of bichloride of mercury (1 : 3000). After a bandage has been tightly applied around the upper arm so as to bring into prominence the median cephalic vein, the skin is dissected away from the vein, and the latter laid bare for the space of an inch or an inch and a half. The surgeon should then apply a small bull-dog clip to the proximal end of the exposed vein in order to keep the lower part of the vein distended with blood. A ligature should then be applied to the distal extremity of the exposed portion and tied. A second ligature should be passed under the vein, but should be left untied.

The surgeon should then divide with a pair of scissors the distended vein between the clip and the ligature which has been tied, and should then insert a glass canula into the opening in the vein. The ligature around the vein which was not tied should then be bound around the canula to hold it in position. It is well, before inserting the canula, to immerse it in the saline solution in order to prevent the blood from coagulating on its tip. A piece of rubber tubing three



or four inches long is attached to the exposed end of the canula. By means of a pipette the rubber tubing and glass canula are filled with the saline solution until all the air has been displaced.

In order to prevent the introduction of air into the vein the surgeon should first allow the solution to flow from the irrigator through the rubber tubing connected with it. A glass tip, attached to this rubber tubing, is then inserted into the other tube. The solution should be allowed to enter the vein very slowly, and the irrigator should not be held higher than three feet above the patient's arm. The amount injected is usually about a quart.

A very few moments after the solution enters the vein the patient's pulse usually becomes slower and has more volume, while the respirations are less hurried. The fever, if present, is apt to be less. In a few moments, however, the patient may have a severe chill with a full and rapid pulse. In an hour or two later there should be marked improvement in the patient's general condition.

Great care should be taken to have the irrigator warm as well as the saline solution. The temperature of the latter should be 101° F.

The life of the patient is often saved by the timely injection of the normal saline solution, particularly after the operation for sinus thrombosis.

### LEPTOMENINGITIS.

There are two varieties of leptomeningitis, the *serous* and the *purulent*, the latter being more frequently observed as a complication of ear disease than the former.

Leptomeningitis is a disease which, starting in the arachnoid, may spread very rapidly until the entire subdural and intraventricular spaces are involved, as well as the pia, and at times the superficial portion of the brain. The cerebro-spinal fluid becomes increased in quantity, and the sheaths of the spinal and cerebral nerves are often implicated. This form of inflammation is much more serious and fatal than either thrombosis of the sigmoid sinus or cerebral abscess, and is in consequence much more dreaded by the surgeon.

IN SEROUS LEPTOMENINGITIS there is at first a hyperæmia, which is followed by exudation of serum, in which are often found some flakes of fibrin and at times a few leucocytes. There may be such a rapid accumulation of serum as to give rise to serious pressure symptoms, the ventricles becoming greatly distended. At times acute serous leptomeningitis is localized. If a disk of bone is removed from the skull in a patient suffering from this disease, the arteries and veins will be found large and full, and the pia swollen and infected, while clear fluid will be contained within the arachnoid mesh-work. After making a trephine opening and reflecting the dura, there may be so much fluid that the meshes of the arachnoid protrude and form a hernia of the membranes which are filled with fluid.

PURULENT LEPTOMENINGITIS. In this disease, which may be due to embolism, there is at first hyperæmia and serous exudation, followed by marked dilatation of the veins. The latter at times contain granular coagula. The perivascular spaces are also filled with an exudation of leucocytes. At first the exudation is limited to the arachnoid, as well as the spaces and clefts in the pia mater ; but it is liable to extend to the un-

derlying brain substance, which becomes soft and moist, while the ventricles are filled with sero-pus. When the base of the brain becomes involved, the disease is likely to affect the spinal cord.

**Symptoms.** Headache is usually the first symptom, which may be localized at first, but which eventually extends over the entire head. Other symptoms are restlessness, insomnia, photophobia, hyperæsthesia of the cutaneous nerves, pupils contracted and responding but little to light, abdomen retracted, pulse full and bounding and accelerated, high temperature, and optic neuritis. In the later stages the patient is dull and stupid, and convulsions, at first confined to the muscles of the face and extremities, become general. The pupils are dilated and often unequal, while the pulse becomes slower, owing to the cerebral pressure. In the last stages paralysis occurs, the patient passes feces and urine involuntarily, the respirations are increased in frequency, the pulse is very rapid, the patient becomes comatose, with symptoms of general paralysis, and death follows.

The course of this disease may be extremely rapid, or death may not occur for weeks.

**Diagnosis.** Symptoms suggestive of meningitis are occasionally observed, more especially in children, which are often due to the retention of pus in the middle ear or external auditory canal, so that a diagnosis of this disease is extremely difficult in the early stage. It is only when paralysis occurs and there are optic neuritis and other characteristic symptoms that the surgeon can be sure of the diagnosis. This disease is occasionally associated with thrombosis of the sigmoid sinus (see Fig. 111) or cerebral abscess, or with both, so that

when these complications occur a diagnosis is extremely difficult.

FIG. 111.



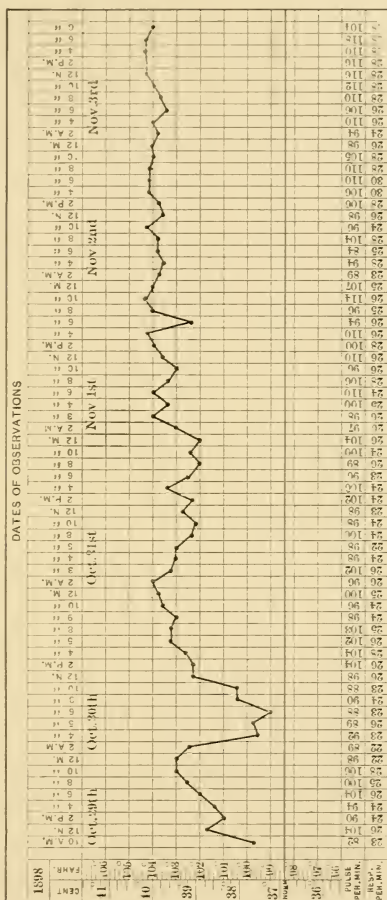

Temperature-chart of a fatal case of chronic suppurative otitis media followed by sinus thrombosis and suppurative leptomeningitis.

**Prognosis.** Although this disease is generally fatal, the prognosis is not necessarily hopeless, for cases have recovered, especially after operation.

**Treatment.** As infective meningitis occurring in this connection is usually due to an extension of the disease from the middle ear or mastoid cells to the meninges, it is important first of all to open the antrum and explore the tympanic roof when there are symptoms of infective meningitis of the middle cranial fossa, and to remove all purulent secretion between the bone and the dura or pia mater. If the symptoms point to involvement of the base of the brain and spinal cord, the thin plate or bone covering the sigmoid sinus should be cut away and the posterior cranial fossa investigated. In cerebro-spinal meningitis, after making an incision in the dura, the pus, if fluid, may flow for some time.

It is always well in doubtful cases in which the symptoms are grave and point to intracranial involvement to make a thorough investigation of the antrum and tympanic roof, as well as of the sigmoid sinus, for if the operation is carefully performed the danger to the patient is slight, while the local depletion and relief of the tension, especially in a case of serous leptomeningitis, may lead to complete recovery.

### PYÆMIA.

Septicæmia and pyæmia are complications that are liable to occur in connection with suppurative otitis media whenever septic material is absorbed, whether in disease of the middle ear, antrum, or mastoid cells, or in thrombosis of one of the sinuses or of the internal jugular vein. In cases of perforation of the mastoid tip, whereby the pus makes its way beneath the deep fascia, unless evacuated at once there is great danger that absorption will take place and give rise to blood-

poisoning. If septic particles are carried into the circulation from a disorganized clot, infarctions occur in the lungs as well as other organs, and fatal pyæmia is usually the result. This demonstrates the importance of always removing every source of infection whenever the mastoid, antrum, or cells are involved. Some authorities advocate the internal administration of creosote and bichloride of mercury, but such treatment is usually of little avail. Pyæmia is not always fatal, for in a case<sup>1</sup> of acute purulent otitis media following mastoid disease which came under my care not only were the lungs affected, but collections of pus were opened in different parts of the body. The case was that of a young man, aged twenty-three years, who had an acute attack of earache followed by a profuse discharge. He developed mastoid disease, but disappeared from observation for several days. He returned suddenly and complained of having had an attack of nausea, vertigo, and chilly sensations. The mastoid cells were immediately opened and found full of pus. He subsequently had chills, high temperature with sudden remissions, sweating, and became much emaciated. He eventually recovered. The case was one in which the pus, after breaking through the mastoid tip (Bezold perforation), burrowed beneath the deep fascia in the neck.

<sup>1</sup> Bacon : Transactions of the American Otological Society, vol. iii., Part iv. 1885.



## CHAPTER XIII.

### DISEASES OF THE SOUND-PERCEIVING APPARATUS.

DISEASES of the sound-perceiving apparatus are usually classified as primary or secondary affections, the former being much less frequently met with than the latter. Among the earlier writers many cases were called "nerve deafness" which should have been recorded as affections of the middle ear, but in the light of our present information there are comparatively few cases of primary disease of the internal ear. Affections of the internal ear may develop idiopathically or be due to severe cold, blows, falls, sunstroke, or to such diseases as malarial fever, typhus and typhoid, scarlatina, syphilis, measles, diphtheria, influenza, leucocythæmia, Bright's disease, diabetes, mumps, and locomotor ataxia. Chemical changes in the blood of general diseases produce disturbances in the auditory centres or in the expansion of the auditory nerve in the labyrinth. Secondary changes take place in the labyrinth from inflammation of the middle ear, but it must not be forgotten that the same cause may produce affections of the middle ear as well as of the labyrinth and the auditory nerve, or that the sound-perceiving and the sound-conducting apparatus may be simultaneously involved. This is especially the case in those insidious forms of adhesive catarrh which lead to ankylosis of the stapes. In cases of acute inflammation of the middle ear, owing

to the anastomosis between the vessels of the tympanum and labyrinth, the latter may become congested, and, as a result, ecchymoses and serous infiltration of the membranous labyrinth may follow, with increase of the intra-labyrinthine pressure. When this occurs the patient may complain of deafness, giddiness, vertigo, nausea, vomiting, tinnitus ; and the ability to hear the tuning-fork by bone conduction may be considerably impaired or even lost. In some cases there is an hyperæsthesia of the auditory nerve. In diphtheritic affections the labyrinth may become involved from the entrance of micro-organisms, and in chronic purulent otitis media followed by caries and necrosis the internal ear is liable to be involved. Pathogenic micro-organisms, the streptococcus, the staphylococcus, and the diplococcus of pneumonia may invade the labyrinth from the cranial cavity by means of the aquæductus vestibuli and aquæductus cochleæ. In consequence of such invasion there is liable to be a rapid destruction of the connective tissue, or there may be a new growth of connective tissue and bloodvessels leading to bone formation, or the micro-organisms may cause thromboarteritis and phlebitis. The auditory nerve is more frequently affected by general diseases than the other nerves of special sense, and certain drugs, such as quinine and salicylic acid, as well as the excessive use of tobacco, may give rise to subjective noises and to deafness if used in large doses or continuously.

In certain diseases of the brain and spinal cord, especially epidemic cerebro-spinal meningitis, and in consequence of cerebral tumors, disturbances of hearing are due to pressure on the internal auditory nerve or to the extension of inflammatory products from the cranial

cavity to the labyrinth and auditory nerve trunk. In affections of the brain and medulla the nuclei and roots of the auditory nerve may be involved, and deafness thus produced. Disturbances of hearing are observed at times in diseases of the liver, kidney, uterus, stomach, and also in anæmia and marasmus. Other causes of internal ear disease are aneurism of proximate blood-vessels and malignant growths beginning in the temporal bone. Fracture at the base of the skull may produce temporary or permanent deafness, with or without hemorrhage from the ear, followed by a serous discharge. Artillerymen and boilermakers are especially liable to nerve deafness, on account of the loud sounds to which they are constantly exposed.

Progressive disease affecting the auditory nerve trunk is seldom confined permanently to one ear, for, sooner or later, the other is likely to be involved. As the root-fibres of the auditory nerve on one side extend into the external auditory nucleus on the other, degenerative processes of one internal auditory nerve may attack the centre and stem of the nerve on the opposite side.

In some affections of the internal ear the deafness comes on very suddenly. Especially is this the case in cerebro-spinal meningitis, syphilis, Ménière's disease, as well as in consequence of falls and blows. Beside giddiness, deafness, vomiting, and loss of hearing by bone conduction, the patient often complains of disturbances of equilibration, which are at times so marked, as in Ménière's disease, that the patient is unable to stand without support. Beside the causes already mentioned, it is undoubtedly a fact that hereditary influences play an important rôle, and also that a sudden mental disturbance, such as fright, may give rise to

an affection of the internal ear through a sudden disturbance of the circulation of the labyrinth.

Children are more frequently the subjects of disease of the internal ear than adults, for the reasons probably (1) that they are more prone to the exanthematous diseases and cerebro-spinal meningitis, and (2) in children the communications between the cranial cavity and the middle and inner ears, and also between the tympanum and labyrinth, are more direct than in adults, so that inflammatory products are more liable to be carried from the cranial cavity and the middle ear to the labyrinth. Very young children, or the aged, are more frequently the subjects of labyrinthine disease than those of middle age.

In diseases of the auditory nerve the hearing is not so subject to marked fluctuations as in middle-ear disease. If the deafness due to a nerve lesion does not become worse, it is apt to remain about the same from day to day, although impaired health, bodily fatigue and worry, as well as over-indulgence in the use of tobacco and alcohol, tend to aggravate the disease.

**Prognosis.** The prognosis is, as a rule, unfavorable, although very much depends on the causation, the intensity, and the duration of the disease. In recent syphilitic disease much can be accomplished by general constitutional treatment and by the hypodermic injection of pilocarpine, and undoubtedly in many cases in which there is serous and possibly small-celled infiltration, permanent restoration of hearing may follow. On the other hand, it is proved by clinical observation that deafness often remains after extensive effusion of blood has taken place in the labyrinth, with the invasion of the various cocci, and especially where there is extensive

caries or necrosis of the temporal bone. In order to make a differential diagnosis between middle-ear and internal-ear affections, it may be stated, as a general rule, that

1. In diseases of the inner ear, low-toned tuning-forks are heard better than the higher ones by aërial conduction, if any fork is heard at all ; while in disease of the middle ear, if the nerve is not affected, the reverse is true—*i. e.*, the higher forks are heard better.

2. In disease affecting the labyrinth or internal auditory nerve, the bone conduction becomes very much impaired or lost, as shown by Rinné's or Weber's tests (see chapter on Examination of the Ear). In the case of a person with normal hearing, a vibrating tuning-fork should be placed on the mastoid process, and the surgeon should be notified by a signal from the patient when he ceases to hear the sound. If the fork is then held close to the meatus, it will still be heard several seconds longer. In middle-ear or external-ear diseases the tuning-fork will be heard much longer when placed on the mastoid than when held close to the meatus. In a case of deafness in which the labyrinth is involved the bone conduction becomes much impaired or lost altogether. Notes of a low pitch are, as a general rule, heard better than high ones. In consequence, the watch is not heard as well as the voice.

Other important instruments for testing the hearing are the acoumeter, the Galton whistle, and König's rods. When the acoumeter is not heard by bone-conduction there is a reasonable certainty that the internal ear is affected. It must not be forgotten, however, that diminished bone-conduction is frequently observed in cases of adhesive catarrh of the middle ear as a result

of secondary implication of the internal ear, or of intralabyrinthine pressure.

If a patient presents himself suffering from considerable deafness of recent origin, and if an examination shows that the drumhead is normal and the Eustachian tube pervious, it is presumable that the case is one of disease of the auditory nerve. It is often difficult for the surgeon to differentiate between a middle-ear affection, in which there are symptoms of vertigo, dizziness, and tinnitus, and an affection of the brain itself. The same symptoms observed in labyrinthine disease may occur in disease of the central nervous system. In the latter there will be such other symptoms as choked disk, paralyses, loss of sensation of one or both sides of the body, and diminished or increased tendon reflexes.

### HYPERÆMIA OF THE LABYRINTH.

Hyperæmia of the labyrinth is likely to occur in a severe case of acute purulent otitis media, especially if due to scarlatina, diphtheria, or other acute exanthematous diseases. It is also observed in cases of tumor of the brain in which there is an obstruction to the escape of blood from the inner ear, and in patients suffering from other general diseases, such as typhoid or typhus fevers, cerebro-spinal meningitis, and in cerebral congestion accompanying diseases of the lungs or heart. It follows the administration of certain drugs, such as nitrite of amyl, quinine, and salicylic acid. Unless the hyperæmia is of a temporary character there may be pigment exudations in the labyrinth, or the membranous labyrinth may become thickened. The symptoms in the acute stage of hyperæmia are vertigo,



giddiness, vomiting, inability to walk steadily, tinnitus, and a feeling of fulness about the ears. Very often it will be noticed, on examination of the ear, that there is a slight congestion of the vessels along the handle of the malleus and of the bony canal adjoining the drumhead.

It is very difficult to make a differential diagnosis between hyperæmia of the labyrinth and of the brain centre, owing to the similarity of the symptoms. The treatment depends altogether on the cause. The patient should be kept quiet and put on a simple and wholesome diet. If occurring in connection with congestion of the brain, cold applications should be applied to the head. Small doses of calomel, to produce watery evacuations, are also useful. When the drumhead is simultaneously injected, the local abstraction of blood from the ante-auricular and mastoid regions is indicated, as well as the application of the Leiter coil.

### **ANÆMIA OF THE LABYRINTH.**

This affection is observed in cases of general anæmia and chlorosis after great loss of blood, or there may be some obstruction to the blood-supply of the labyrinth, due to the pressure of a tumor, an aneurism, or there may be atheromatous changes, etc. In a case of great loss of blood, followed by anæmia of the labyrinth, the symptoms are deafness, extreme tinnitus, faintness, vertigo, nausea, and vomiting.

As to treatment, this should be directed to the cause. When the disease is chronic, iron should be given, while a change of air is often advisable.

### HEMORRHAGE INTO THE LABYRINTH.

Slight extravasations of blood occur in the labyrinth as a result of disease or of fracture at the base of the skull, or such extravasations may be due to concussion of the skull or to extensive necrosis of the temporal bone. When due to disease, the walls of the vessels may be weakened by atheromatous changes or by intense hyperæmia during the course of scarlet fever, diphtheria, mumps, smallpox, pernicious anæmia, diabetes, and other diseases.

### INCREASED PRESSURE OF THE LABYRINTHINE FLUID FROM DISEASE OF THE TYMPANUM

As already mentioned, vertigo and disturbances of equilibration are prominent symptoms of labyrinthine disease. In cases, however, of middle-ear disease, or those in which a plug of cerumen presses against the drumhead so that the foot-plate of the stapes is forced inward and the pressure of the labyrinthine fluid is increased, the patient often complains of more or less vertigo. The membrane of the foramen rotundum should, under normal conditions, by bulging outward compensate for the pressure exerted upon the foot-plate of the stapes. It is possible to explain the occurrence of the vertigo as being due to unusual pressure from the labyrinthine fluid on account of congestion of the blood-vessels or to the fact that the membrane covering the foramen rotundum does not bulge outward, owing to thickening having occurred from catarrhal changes.

A patient came under my care a short time since who complained of severe vertigo. He was unable to leave

his room for several days on account of the severity of the attack. The history was that he had had a plug of inspissated cerumen removed from the ear by syringing a few days previously, and that since then he had been troubled with severe dizziness. He was a man of fine appearance and of excellent health. An examination was made of the urine, heart, lungs, etc., as well as of the fundus of the eyes. Nothing was found to explain the vertigo except the condition of the ear, there being slight retraction of the drumhead and catarrhal changes. Inflation by Politzer's method daily for several days effected a cure. In syringing the ear at times the patient will complain of sudden vertigo, and occasionally fall from the chair, owing to faintness. Such a phenomenon is undoubtedly due to sudden pressure exerted on the foot-plate of the stapes.

Aural vertigo is occasionally induced by the presence of a polypus which is attached in the neighborhood of the stapes. When this occurs, the patient often complains of a sense of fullness in the ear, with a distinct subjective circulatory tinnitus. The vertigo may be so severe that the patient is unable to maintain an erect position. The removal of such a polypoid growth must be performed most carefully, as the necessary manipulation is apt to cause increased vertigo and accompanying nausea.

### OTITIS INTERNA, OR INFLAMMATION OF THE LABYRINTH.

Inflammation of the lining membrane of the bony labyrinth, as well as of the membranous labyrinth, may be either *primary* or *secondary*, the former being extremely infrequent. The secondary form, as a rule,

follows inflammation of the middle ear, and is liable to occur as a result of diphtheria, scarlatina, tuberculosis, or extensive caries and necrosis of the temporal bone. In such cases the labyrinth may be filled with pus, while the walls of the membranous labyrinth become thickened and ecchymosed.

Chronic inflammation of the labyrinth, though extremely infrequent, does occur, and, as a result, there is an increase of connective tissue with hyperostosis and calcareous deposits. The sacculæ and ampullæ become thickened, and finally there may follow atrophy of the membranous labyrinth and disappearance of the organ of Corti.

It is extremely difficult to make a diagnosis of acute inflammation of the labyrinth, for the symptoms, which are generally noticed in children, are quite similar to those observed in meningitis followed by recovery, except that in the former the disease comes on very suddenly, and the more serious symptoms last for about a week. The child is apt to have fever, more or less congestion of the face, vomiting, delirium, deafness, vertigo, convulsions, and coma.

### MENIERE'S DISEASE.

Ménière's disease is an affection of the semicircular canals, even extending into the vestibule. It was first described by Ménière, of Paris, as being due to an effusion of blood or an acute exudation into the semicircular canals. A great many cases of aural vertigo, which are due to the presence of a plug of cerumen in the external meatus or to disease of the middle ear, give rise to many symptoms of this disease and are errone-

ously classified as Ménière's disease. The name of Ménière's disease, however, should be limited to those cases in which there is a sudden effusion of blood into the semicircular canal, followed by deafness, giddiness, great tinnitus, vertigo, a staggering gait, nausea, and vomiting. The patient may have some premonitory symptoms, such as those already mentioned, or may fall suddenly to the ground from loss of consciousness, which is followed in a short time by great pallor of the face, cold perspiration, extreme deafness, and tinnitus, with an inclination to vomit and more or less vertigo on trying to walk. The disease is not confined to those who are in poor health, but it may attack strong and healthy individuals, who previously had not suffered from any ear disease. Occasionally, a patient may have some premonitory symptoms, such as slight dizziness, tinnitus, and some deafness, before the more serious symptoms manifest themselves.

The cause of the disease is very obscure, some observers attributing it to excessive heat of the sun. The deafness is usually very marked, so that the patient can only hear very loud sounds close to the ear. The watch and acoumeter cannot be heard by contact. Bone-conduction, as shown by tests with the tuning-fork, is very much impaired or lost altogether. If an examination of the ear is made at the time, the drumhead will usually be found normal, as well as the Eustachian tube. Even after the patient has recovered from the vomiting and the unconsciousness, the giddiness, and staggering gait may persist and be very slow in disappearing, so that it may be some time before the patient can walk without a cane, and he is apt to incline his body to the affected side in walking. The disturbance

of hearing generally remains, although there may be some improvement, while the tinnitus is often most distressing. The milder attacks of this disease are sometimes mistaken for biliousness, but a careful consideration of the symptoms already mentioned should make the differential diagnosis comparatively easy. Ménière's disease is sometimes suggestive of disease of the brain. In the latter, however, there are generally symptoms denoting paralysis of other spinal or cerebral nerves, but it must not be forgotten that giddiness, vomiting, nausea, and tinnitus are symptoms quite characteristic of brain affections. I have already referred to a case of chronic purulent otitis media (in the chapter on Intracranial Affections), in which the patient had all the symptoms of a cerebellar abscess, giddiness, vomiting, a staggering gait and choked disk, but who finally recovered after proper drainage of the middle ears had been established by scraping away all granulations from the external meatus. A positive diagnosis can only be made of Ménière's disease if the surgeon knows that the patient, before the attack, had normal hearing, and, further, that an examination of the ear made a short time afterward shows the Eustachian tube to be pervious and the drumhead normal.

**Prognosis.** In cases of long standing the prognosis as to the deafness is unfavorable, and it is only in recent cases that one can hope for even a little improvement.

**Treatment.** The treatment should consist in the use of cold compresses to the head and the application of the Leiter coil about the ear. Calomel in small doses should be given to produce slight catharsis. Sinapisms should be applied to the back of the neck and the calves of the legs. The patient should be kept abso-



lutely quiet in bed and given a very light diet. Some observers recommend iodide of potash, while others, particularly Charcot, have found much benefit from the administration of quinine in rather large doses. Bromide of potash, and dilute hydrobromic acid in fifteen-drop doses, are of service in relieving the giddiness.

The best results seem to be attained from the injection of five or six drops of a 2 per cent. solution of pilocarpine through the catheter into the tympanum, or from the hypodermic injection of the same remedy and in the same strength. This treatment should be continued for a period of at least four weeks, and injections should be made hypodermically or the solution used through the catheter every other day during this time. The surgeon should be very cautious with this drug and should follow the directions already given (see Chapter VIII.).

Electricity is of but little service in this disease, and should never be used in the early stage for fear of increasing the tinnitus and giddiness. Especial attention should be paid to the patient's general health, particularly if there is a gouty or rheumatic diathesis. Tonics are indicated in cases where the general condition also demands them.

### MUMPS.

Although disease of the middle ear may occur as a complication of mumps, as shown by the usual appearances of inflammation of the drum membrane, there are a certain number of cases in which the labyrinth is either primarily or secondarily involved. As a general rule, only one ear is implicated when the disease affects the labyrinth. The diagnosis is made from the occur-

rence of sudden deafness with impairment or loss of bone-conduction, as shown by tests made with tuning-forks. Tinnitus is also a troublesome symptom at times. Much can be accomplished by the use of hypodermic injections of pilocarpine if the case is seen at an early date. As a general rule, however, these patients do not come to the aural surgeon for treatment until the deafness has existed for a long time. The application of a blister behind the ear is of benefit in some cases.

### SYPHILIS.

Syphilis affecting the labyrinth does not generally develop during the secondary stage when the skin is covered by an eruption or there is a throat affection, but is more apt to be observed during the third stage or even several months or years after the first inoculation, when no signs of syphilis can be discovered on the body. There may be a middle-ear catarrh or purulent inflammation at the same time. In many cases of syphilitic ear disease great thickening of the drumhead takes place, and fibrous bands are found within the tympanic cavity. In recent cases it is possible that there is a plastic exudation in the labyrinth, but this is not certain. In a later stage the following abnormal appearances have been found, viz., condensation of the periosteum of the vestibule, fixation of the foot-plate of the stapes, and great infiltration of the different portions of the membranous labyrinth.

The deafness, as a general rule, comes on very suddenly, and is attended with considerable tinnitus. Pain is not usually complained of, but there are frequently more or less vertigo and disturbances of equilibration.

An examination shows that the Eustachian tube may or may not be involved, according as there are throat symptoms. The drumhead is frequently found very much retracted, opaque, and thickened. The deafness is in most cases profound, and is more apt to affect both ears than one alone. The disease being confined mostly to the labyrinth, the watch and acoumeter are frequently not heard at all. While tests with tuning-forks show a very much diminished or even absent bone-conduction, low tones are much better heard by aërial conduction than high ones.

**Diagnosis.** A diagnosis is difficult in many cases unless there is a syphilitic history or there are evidences of the disease in other parts of the body, particularly the eye or the teeth. The suddenness of the attack is a suspicious point ; but it must not be forgotten that the deafness may come on quite gradually.

Hereditary syphilis is, I believe, much more frequent in children than is generally supposed. There may be middle-ear disease at the same time that the labyrinth is involved. Other symptoms characteristic of syphilis are opacity of the cornea from interstitial keratitis, and peculiar changes in the teeth, Hutchinson's "pegged teeth," so-called. Autopsies made in the case of newborn children who were syphilitic have revealed more or less suppurative otitis media, with thickening of the drumhead and adhesions. There was more or less pus in the vestibule, the organ of Corti was destroyed, while the labyrinth was hyperæmic and contained effusions of blood.

**Prognosis.** The prognosis is, as a general rule, unfavorable, especially in the case of congenital syphilis and when the disease has existed for quite a period of

time. It is only in the recent cases that one can hope for much improvement, and even in such, very often, there is but little change for the better. This does not mean that there should not be carried out a prompt and energetic treatment which must be kept up for some time.

**Treatment.** The treatment depends very much as to whether there is any manifestation of the disease in other parts of the body. In some cases it is advisable to use mercury in addition to the iodide of potash. In prescribing the former, I generally advise using inunctions behind the ear over the mastoid process. The best results will generally be obtained from hypodermic injections of a 2 per cent. pilocarpine solution, gradually increasing the dose from four or six drops until the patient experiences the physiological effect of the drug. Great care should be taken in its administration on account of its depressing action.

### BOILERMAKER'S DEAFNESS.

The deafness observed in the case of boilermakers, who are subject to the incessant hammering inside of boilers, is due to an affection of the labyrinth. It has been suggested that there may be some loosening of the articulating joints of the ossicula from the loud vibrations, but from all the cases that have come under my observation, tests made with tuning-forks have demonstrated the fact that there was impaired bone-conduction, showing that the disturbance of hearing and tinnitus were not due primarily to middle-ear inflammation, although in these patients one frequently finds evidence of catarrhal changes in the membrana tympani.

There is very little that can be done in the way of treatment. If the disease is not far advanced, a change of occupation may occasion considerable improvement in the hearing.

### **ACTION OF CERTAIN DRUGS.**

The continued use of certain drugs, such as quinine and salicylic acid, for a long time and in large doses, undoubtedly causes disturbances of hearing and tinnitus that may in some cases be permanent. It is supposed by some that the action of quinine upon the ear is similar to the effect produced on the retina, viz., anæmia. The common practice of "aborting a cold" by the administration of large doses of quinine is, in my opinion, an exceedingly bad one, and much injury to the hearing has been brought about by such treatment, especially in those who inherit a tendency to deafness and who are sufferers from more or less middle-ear inflammation.

### **PRIMARY DISEASE OF THE BONY LABYRINTHINE CAPSULE.**

Politzer,<sup>1</sup> under this heading, has described a disease which was formerly supposed to be a form of chronic adhesive otitis media, but which, from numerous autopsies, he has proved to be due to a "circumscribed disease of the bony labyrinthine capsule," and, as a result, there is formed a neoplastic bony tissue which gradually takes the place of the normal bone, and, finally, closing the foramen ovale, produces anchylosis of the stapes.

<sup>1</sup> Archives of Otology, 1894, vol. xxiii. p. 255.

At times the disease attacks the greater portion of the capsule, so that this same neoplastic tissue involves the foramen rotundum and extends toward the cavity of the labyrinth. Most of the patients observed by Politzer were totally deaf, and in only one case was bone-conduction for a loud-ticking watch retained. The age varied from fifty-five to fifty-eight years, and the appearances of the drum membrane were such as are generally observed in the case of old people, viz., thickening of the drumhead with opacities, and, in some instances, atrophic changes. Beside the deafness, other symptoms noted were persistent tinnitus, which in some cases ceased when the deafness was profound, while in others it persisted; occasional sensations of pain of a tearing nature; dull and heavy feelings in the head, and vertigo. The sensations in the head and vertigo might have been due to the advanced ages of the patients. The disease could not be attributed to any particular cause, although gout, syphilis, and heredity probably played an important rôle.

Politzer believes that this disease exists much more frequently than one is justified in assuming from the cases already reported, and, further, that it may produce serious deafness in young subjects. The treatment is very unsatisfactory, but Politzer is of the opinion that if a diagnosis can be made at an early period before the deafness is marked, the disease may be prevented from becoming any worse by the administration of large doses of iodide of potash, which should be kept up for a year or more, with stated intervals, when the drug should be discontinued. Any operations looking to the excision of the stapes should not be considered for a moment.



## DEAFNESS DUE TO OLD AGE.

After middle life the ability to hear the notes of a Galton whistle or of the König rods becomes lessened, so that in testing the hearing power of persons of advancing years one must make some allowance for the age of the patient. The otologist is frequently consulted by very old persons who complain of inability to hear conversation, although otherwise they enjoy excellent health. Upon making an examination of the drumhead it will very likely be found thickened, retracted, and opaque, and in some cases atrophic, with evidences of implication of the labyrinth and auditory nerve. Very little encouragement should be given to such patients, for the prognosis is usually unfavorable.

There may, however, be another cause for the impaired hearing, namely, *collapse of the cartilaginous meatus*, so that the anterior and posterior walls touch each other and leave but little space for the entrance of sound-waves. I have improved the hearing of such patients by introducing small silver tubes especially constructed for this purpose.

## DISEASES AFFECTING THE AUDITORY NERVE.

Diseases affecting this nerve are, as a general rule, due to secondary causes, such as meningitis, cerebrospinal meningitis, aneurism of the basilar artery, when there is apt to be more or less congestion of the neurilemma of the nerve. In purulent meningitis, and when there are extensive caries and necrosis of the temporal bone, the nerve is likely to be inflamed and infiltrated.

Atrophy of the auditory nerve results from diseases

of the brain and cerebellum, and occurs in certain cases in which tumors of the brain press upon the nerve, the latter disappearing altogether in some instances ; also from affections of the spinal cord, especially locomotor ataxia.

### NEW-GROWTHS AFFECTING THE INNER EAR.

New-growths affecting the labyrinth and auditory nerve generally have their origin in the cranial cavity or the middle ear. Cases have, however, been reported of primary sarcoma and of neuroma of the auditory nerve. The new-growths that are most frequently observed in the external meatus and tympanum which involve the petrous bone and inner ear are the epitheliomata and sarcomata.

### HYPERÆSTHESIA ACUSTICA.

Occasionally in neurasthenic or highly nervous individuals, or those recovering from a long illness, certain sounds give rise to painful sensations in the ear. This same phenomena is observed also in certain forms of sclerosis of the middle ear and in acute and chronic diseases of the middle ear and labyrinth. It is a curious fact that such patients are often extremely deaf.

## CHAPTER XIV.

### DEAF-MUTISM.

DEAF-MUTISM may be congenital or acquired—*e. g.*, due to some disease affecting the ear soon after birth. Heredity is one of the most frequent causes, as well as consanguineous marriages. In many instances of congenital deaf-mutism the hereditary tendency is traceable to some forefather, although occasionally children are born deaf who present no hereditary history whatever.

Acquired deaf-mutism is usually due to some intracranial or general disease, such as meningitis, hydrocephalus, cerebro-spinal meningitis, injuries of the auditory nerve from falls or blows, scarlatina, measles, typhus and typhoid fever, diphtheria, mumps, inflammation of the labyrinth, and syphilis. It is occasionally impossible to tell whether a case of deaf-mutism in an infant is congenital or acquired, for until the child is a year old the defect in hearing is not noticed, so that the parents often believe that the child had good hearing up to a certain age, but that the deafness came on suddenly.

Anatomical investigations show that congenital deafness is due to some arrest or defect in development of the temporal bone, such as bilateral atresia of the external auditory canal, imperfect development or absence of the tympanic cavity, defects in or bony closure of the

fenestra rotunda, ankylosis of the stapes, and arrest of development of the labyrinth or auditory nerve.

In acquired deaf-mutism, the principal anatomical changes are constriction of the external auditory canals of both sides occurring in early life, which usually is due to a severe attack of diphtheria or scarlatina in which there has been a purulent inflammation of the middle ear, followed by extensive caries and necrosis of the temporal bone. Other causes are the formation of adhesions with ankylosis of the ossicula, and certain changes in the labyrinth and auditory nerve from the general diseases already mentioned. A baby brought to my observation a short time ago, although he had learned to say a few words, had gradually lost all power of speech and hearing. On closely questioning the mother, it was ascertained that the child had had a fall from a baby carriage some months previously.

Children are, as a rule, apt to be dumb if the deafness comes on during the first three or four years of life, and even later. If the child is bright and intelligent, and has already learned to read, dumbness may be prevented if the parent or guardian shows very watchful attention.

Children who lose their hearing after seven years of age are scarcely ever dumb. In testing the hearing of a child that is deaf and dumb the surgeon should stand behind the child, where he cannot be observed, and then either clap his hands or blow a shrill whistle or trumpet. If the child hears any sound whatever he will naturally turn his head in the direction from which it comes. By some expression of the face the child will often demonstrate to the surgeon whether he hears low or high tuning-forks when they are placed on the mas-

toid process and other portions of the skull. If it seems certain that some perception of sound exists, the surgeon should test each ear separately to see if the patient hears vowel sounds and speech.

**Prognosis.** As to the prognosis, it is more favorable in congenital deaf-mutism than in the acquired form. Occasionally, but very infrequently, some improvement occurs in the case of congenital deaf-mutism, while in profound deafness which has followed an attack of scarlet fever, diphtheria, or some intracranial disease, a change for the better is seldom observed.

**Treatment.** If, in a case of deaf-mutism, the drum-heads are retracted, thickened, and present other changes of a catarrhal character, or the Eustachian tubes are constricted so that the air does not easily enter the tympanic cavities, the surgeon should inflate the ears by Politzer's method or by catheterization, while the same general treatment should be carried out as has been indicated in the chapter on Chronic Catarrhal Otitis Media. If the external auditory canals have become very much contracted from suppurative inflammation of the middle ear, which has been due to scarlet fever or diphtheria, an attempt should be made to dilate the canal and to treat the case on general surgical principles according to the indications.

When the labyrinth has become involved, owing to cerebro-spinal meningitis or some other disease, the patient should be given strychnine or other nerve tonics, and strict attention should be paid to the patient's general health. Iodide of potash is indicated in some cases, especially of a syphilitic character. Pilocarpine is a remedy that should be tried if the patient's general

health is good and the deafness has been acquired and is due to labyrinthine disease.

It is most important to administer this drug very cautiously, on account of its depressing action on the heart, and for a period of at least six weeks. In a case<sup>1</sup> of extreme deafness in an adult, caused by typhoid fever, in which the patient was unable to hear the voice through a speaking-trumpet with one ear, it was necessary to give pilocarpine hypodermically for a period of six weeks before any marked improvement took place. It is wiser to discontinue the treatment for a few days should the patient become very weak.

### INSTRUCTION AND EDUCATION OF DEAF-MUTES.

There are two methods or systems by which deaf-mutes are educated, one the so-called French system of instruction, consisting in an artificial finger-alphabet, with a series of signs and gestures, and the other the pure oral or German method, which consists in the employment of articulate speech and lip-reading. At the International Congress held at Milan in 1880 it was the unanimous opinion that the German method was the better one, and at the present time lip-reading or speech-reading is generally taught not only in Europe but also in the United States, to the exclusion of the sign language.

The German method necessitates great skill and patience on the part of both teacher and pupil. In order to become proficient in lip-reading, it is first of all necessary that the child possess ordinary intelligence and normal vocal organs. A child who is a congenital



deaf-mute should be at least seven years of age before such instruction is begun, and, in order to be able to understand and communicate perfectly with others, this teaching should be continued for seven or eight years.

Some deaf-mutes are taught to speak very distinctly, while with others it is almost impossible to understand what they say. As it is difficult for the deaf-mutes to modulate the voice, there is often an unpleasant harshness of speech.

The French system is occasionally employed in the case of deaf-mutes who are deficient in intelligence and who cannot master the oral method. It is often impossible to teach lip-reading to those who have been deaf for many years and who are accustomed to using signs.

When a child has suddenly become deaf from some general disease, such as scarlet fever or diphtheria, it is important for the patient himself to read aloud for an hour or two each day in order not to lose the art of speech. For all who have recently become deaf, and who cannot be cured by treatment, whether children or adults, an attempt should be made at once to teach lip-reading, provided, of course, the child is old enough. When speech has once been acquired it is much easier to instruct the patient than when the deafness is congenital.

The German method, or the science of lip, speech, or expression reading, consists in teaching the deaf-mutes to watch the lips and tongue as well as to produce first of all the simple articulate sounds, and eventually the more complex ones.

After being instructed in all the sounds necessary to the language, the pupil is then taught how to form

words, and the meaning of such words is conveyed to the child by means of pictures, models, etc. The use of signs should be prohibited, for otherwise the pupil will not be apt to master the German method, since the former is much easier to learn than the latter and requires much less patience and perseverance on the part of the patient. The general education of the child should be carried on at the same time. An intelligent and observing pupil soon learns to notice not only the movement of the lips, but also the position of the tongue, the general shape of the mouth, and the facial expression. He also watches the brow expression, the twinkle in the eye, and the involuntary movement of the head.

A great many persons of a neurasthenic temperament, and who are quite deaf, owing to chronic catarrhal otitis media, and who consequently are unable to take part in general conversation, occasionally become morose and despondent. These unfortunate patients, after receiving instruction in lip-reading or speech-reading, are often enabled to resume business and to become again useful members of society, while the feeling of despondency and isolation gives place to renewed interests and ambitions.

#### **EAR-TRUMPETS AND OTHER AIDS TO HEARING.**

Ear-trumpets are of service in certain forms of deafness, more especially when due to chronic catarrh of the middle ear, in which the drumhead and ossicular chain are present. In those cases in which the labyrinth is affected and the function of the auditory nerve is completely destroyed, an ear-trumpet is generally useless.

As the object of the hearing instrument is to collect the sound-waves and conduct them to the auditory apparatus, it stands to reason that the efficiency of the instru-

FIG. 112.



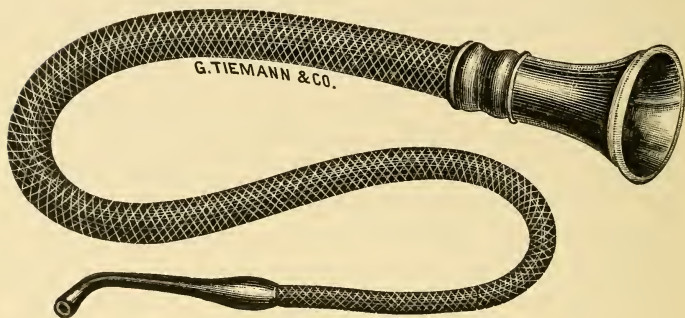

Conversation-tube.

ment depends on the surface by which the sound-waves are collected and reflected to the drumhead.

When two persons desire to carry on a conversation, the best instrument for this purpose is the "conversa-

FIG. 113.



Ear-trumpet.

tion-tube" (Fig. 112), consisting of a tube about four feet in length, with a bone tip at one end for insertion into the external meatus, while at the other end there

is a mouth-piece, shaped like a cup. In talking into the mouth-piece the person speaking should hold the mouth close to it, and should at first speak in an ordinary tone of voice, for loud sounds spoken through the tube are sometimes distressing to the patient and cause giddiness.

For the purpose of hearing at great distances various trumpet-shaped instruments have been devised (Fig. 113). As the external meatus occasionally becomes irritated from inserting the conical end in the canal, an otophone has been constructed (Fig. 114) whereby this

FIG. 114.



Otophone.

annoyance is prevented. The sound-waves in this instrument are transmitted through a rubber disk which is tightly stretched. Very small trumpets are useless, as well as the various tubes which are introduced into the canal. There is an exception to this rule, and that is in the case of a collapsed meatus, a subject already referred to. In aged persons the walls of the meatus sometimes collapse, so that it is difficult for the sound-waves to be transmitted to the drumhead. In such cases a silver tube is useful in holding the walls of the meatus apart. Rhodes' audiphone consists of a flexible, fan-shaped plate of vulcanite which has been lacquered

and which has a handle attached. By pressing the upper border of the instrument against the upper incisor and canine teeth, a curved surface is presented, with the convexity forward. The sound-waves are collected by the audiphone and carried through the teeth and bones of the skull to the internal ear. This instrument has a very limited use, and is never recommended unless the patient has a good set of teeth.

Politzer has devised an instrument the "principle of which depends upon the vibration of the cartilaginous plate of the auricle being transmitted by an elastic sound-conductor to the membrana tympani." It consists of a narrow drainage-tube, 4 to 5 mm. long and 2 mm. thick ; one end, which is clipped, being brought into contact with the drumhead, while the other end, which lies in the concha, is in contact with the cartilage of the auricle. The effectiveness is increased by having a round rubber plate near its outer end. The instrument is of most benefit in cases of middle-ear catarrh when the membrana tympani is flaccid, but is useless in cases of rigidity and ankylosis of the ossicula.

## INDEX.

- A**BSCESS of brain, 335  
 cerebellar, 347  
 cerebral, 341  
 extradural, 338  
 intradural or cerebral, 341  
 subdural, 337  
 temporo-sphenoidal, 344  
 Acute circumscribed inflammation of the external auditory canal, 116  
 diffuse inflammation of the external auditory canal, 113  
 Adenoid growths, 173  
 causation of, 176  
 diagnosis of, 176  
 symptoms of, 175  
 treatment of, 176  
 Adenoids, excision of, causing hemorrhage, 180, 182  
 followed by mastoid disease, 181  
 improvement in hearing after, 182  
 removal of, steel finger-nail for, 180  
 Alcohol treatment in chronic purulent otitis media, 252  
 Allen's foreign-body forceps, 134  
 Ampulla, 57  
 Anæmia of labyrinth, 388  
 causes of, 388  
 symptoms of, 388  
 treatment of, 388  
 Angiomata, 272  
 Annulus tympanicus, 35  
 Antihelix, 32  
 Antitragus, 32  
 Antrum, disease of, excision of ossicles in, 326  
 guide for opening the, 319  
 mastoid, 43  
 Aphasia, 346  
 Aquæductus cochleæ, 59  
 Fallopii, 43  
 vestibuli, 56  
 Artery forceps, 316  
 Artificial leech, 167  
 Asch's compressing forceps, 202  
 operation, 201  
 scissors, 201, 202  
 separators, 201  
 tubes, 202  
 Atheroma of auricle, 110  
 Attic, 43, 45, 158  
 acute inflammation of, 158  
 Attollens aurem muscle, 32  
 Attrahens aurem muscle, 32  
 Auditory canal, external, 112  
 diseases of, 112  
 eczema of, 125  
 foreign bodies in, 130  
 furunculosis of, 116  
 herpes zoster of, 125  
 inflammation of, acute circumscribed, 116  
 diffuse, 113  
 chronic diffuse, 114  
 croupous, 120  
 diphtheritic, 121  
 malformation of, 112  
 operation for, 112  
 normal appearance of, 76  
 polypi of, 124  
 sebaceous tumors of, 125  
 seborrhœa of, 125  
 syphilis of, 121  
 nerve, 62  
 diseases affecting the, 400  
 causes of, 375  
 Auricle, 31  
 abscess of, 109  
 atheroma, 109



Auricle, blood-supply of, 36  
 congenital deformities of, 97  
 cysts of, 103  
 deformity of, from chronic  
   eczema, 107  
 deposition of urates in, 109  
 dermatitis of, 104  
 dermoid cysts of, 109  
 description of, 31  
 eczema of, 106  
 erysipelas of, 104  
 erythema of, 109  
 fibroma of, 110  
 frost-bite of, 105  
 function of, 63  
 herpes zoster of, 109  
 hyperæmia of, 104  
 injuries of, 99  
 keloid of, 109  
 lupus of, 109  
 malformations of, 97  
   operation for, 98  
 malignant growths of, 109  
 molluscum fibrosum of, 109  
 myxofibroma of, 109  
 nervous distribution of, 37  
 ossification of, 109  
 porrigo contagiosa of, 109  
 sebaceous cyst of, 110  
 syphilitic diseases of, 111  
 tinea tonsurans of, 109  
 tumors of, 109

**BISTOURY** for incising drum-  
 head, 170

Blake's Eustachian catheter, 86  
 middle-ear syringe, 255  
 operating otoscope, 73  
 paper disks, 263  
 polypus snare, 277  
 rubber spring, 223  
 tuning-fork, 94

Blood-clot in mastoid disease, 321  
 -supply of auricle, 37  
   of external meatus, 37  
   of tympanum, 47

Boilermaker's deafness, 397  
 causes of, 397

Boucheron's speculum, 73

Brain, abscess of, 341  
 causes of, 341

Brain, abscess of, course of, 351  
 diagnosis of, 352  
 pathology of, 335  
 prognosis of, 352  
 symptoms of, 343  
 treatment of, 352  
 venous supply of, 358  
 Brunton's otoscope, 71

**CANAL**, external auditory, 34  
 Carcinoma of temporal bone,  
 164

Caries of posterior bony wall of  
 external meatus, 328

Carotid artery, 290

Catarrh, 190  
 chronic, 190  
   atrophic, 193  
     danger of forcible inflation  
       in, 194  
     treatment of, 194  
 hypertrophic, 191  
   causes of, 191  
   symptoms of, 192  
   treatment of, 193  
 nasopharyngeal, 194  
   causes of, 195  
   symptoms of, 195  
   treatment of, 195

Cat's ear, 97

Cerebellar abscess, 347  
 pathology of, 337  
 prognosis of, 351  
 symptoms of, 347, 349  
 treatment of, 356

Cerebral abscess due to acute otitis  
 media, 341  
 facial paralysis due to, 349  
 percussion of skull in, 347  
 with chills and high temper-  
 ature, 345

fossa, middle, large carious  
 opening in, 282

Cerumen inspissatum, 126  
 diagnosis of, 127  
 prognosis of, 127  
 symptoms of, 126  
 treatment of, 128

Cholesteatomatous masses in the  
 attic, 326

Chorda tympani nerve, 45

- Chronic diffuse inflammation of  
 external auditory canal, 114  
 Clicking tinnitus, 239  
 Cochlea, 57  
   cupola of, 57  
 Colin's nasal speculum, 80  
 Concha, 31  
 Conversation-tube, 408  
 Corti, membrane of, 60  
   organ of, 60  
 Cotton-carrier, aluminium, 75  
 Crista helices, 32  
   vestibuli, 56  
 Croupous inflammation of ex-  
 ternal auditory canal, 120  
 Cupping-glass, 168  
 Curette forceps, 74
- D**EAF-MUTISM, 402  
   causes of, 402  
   pathology of, 402  
   prognosis of, 404  
   treatment of, 404  
 Deafness due to collapse of carti-  
 laginous meatus, 400  
   due to old age, 400  
   prognosis of, 400  
   from quinine, 151  
 Decalcified chicken-bone drain-  
 age-tube, 356  
 Dermatitis of auricle, 104  
   treatment of, 104  
 Dermoid cysts of auricle, 109  
 Diagnostic tube, 81  
 Differential diagnosis between  
 perichondritis auriculæ and  
 hæmatoma, 102  
 Diphtheritic cast from the mid-  
 dle ear, 305  
   inflammation of the external  
   auditory canal, 121  
 Disease of middle and internal  
   ears from mumps,  
     394  
   diagnosis of, 394  
   treatment of, 390  
 Drumhead, bistoury for incising,  
   170  
   danger of rupturing from forcible  
   inflation, 89  
   perforation of, 263  
 Drumhead, treatment of, 263  
   by nitrate of silver, 263  
   by paper disks, 263  
   by scarification, 263  
   rupture of, from diving, 141  
 Dry method of treatment in  
 chronic purulent otitis media,  
 251
- E**AR, anatomy of, 30  
   -cough, 135  
   external, 30  
   foreign bodies in, 130  
     persistent cough due to,  
       131  
     prognosis of, 131  
     symptoms of, 131  
     treatment of, 116, 131  
   internal, 55  
     affections of, 382  
     diseases of, 382  
       causes of, 382  
       diagnosis of, 386  
       due to injuries, 384  
       due to micro-organisms,  
         383  
       prognosis of, 385  
       symptoms of, 384  
   middle, danger of removal of  
     polypi from, 336  
   dry catarrh of, 206  
   examination of, 81  
   granulations of, 269  
     treatment of, 275  
       by sharp curette, 275  
   inflammation of, chronic  
     purulent, 240  
   inflation of, Gruber's method,  
     85  
     Politzer's method, 82  
     Valsalvian method, 82  
   polypi of, 269  
     diagnosis of, 273  
     prognosis of, 274  
     symptoms of, 272  
     treatment of, 275  
       by avulsion, 278  
       by galvano-cautery, 280  
       with polypus snare, 277  
   varieties of, 270  
     angiomas, 254, 270

- Ear, middle, polypi of, varieties  
     of, fibromata, 270  
     mucous, 270  
     myxomata, 272  
     physiology of, 30  
     syringe, 128  
     syringing of, basins for, 129  
 Eczema, 106  
     artificial, from use of improper  
     ear-drops, 108  
     intertrigo in children, 108  
     of auricle, 106  
     symptoms of, 107  
     treatment of, 108  
     varieties of, 106  
     of external auditory canal, 125  
 Electric light and portable bat-  
     tery, 69  
     motor and rheostat, 70  
 Electricity in Ménière's disease,  
     394  
 Erysipelas of auricle, 104  
     causation of, 104  
     treatment of, 91, 105  
     a complication of acute puru-  
     lent otitis media, 162  
 Ether instead of chloroform in  
     mastoid operations, 315  
 Eustachian catheter, 86  
     Blake's, 86  
     obstacles to introduction of,  
     89  
     tube, 49  
     blood-supply of, 52  
     catheterization of, 86  
     examination of, 81  
     of orifices of, 190  
     functions of, 64  
     narrowing of, 226  
     diagnosis of, 226  
     treatment of, 227  
     by bougies, 227  
     osseous, 50 (Plate I.)  
     stricture of, 226  
 Exostoses of external meatus,  
     136, 138  
     diagnosis of, 138  
     treatment of, 138  
 External auditory canal, 34, 112,  
     121  
     ear, 30  
     meatus, 34, 135  
 Extradural abscess, 338  
     pathology of, 335  
     symptoms of, 339  
     treatment of, 340  
**F**ACIAL nerve, 54  
     disease of, 291  
     paralysis, of central origin,  
     292  
     due to extradural abscess,  
     339  
     due to malignant disease,  
     164  
 Fenestra ovalis, 55  
 Fibroma of auricle, 110  
 Fibromata, 198, 271  
     diagnosis of, 198  
     symptoms of, 198  
     treatment of, 199  
 Fibro-mucous polypi, 197  
     symptoms of, 197  
     treatment of, 197  
 Fissures of Santorini, 35  
 Fistula auris congenita, 99  
 Foramen, stylo-mastoid, 43  
 Forceps, foreign-body, 75  
 Fossa of antihelix, 32  
     subarcuata, 294  
 Fovea hemispherica, 55  
 Free incision in drumhead, 170  
 Frog face, due to a fibroma in  
     nasopharynx, 198  
 Frost-bite of auricle, 105  
     treatment of, 106  
 Furunculosis of external auditory  
     canal, 116  
  
**G**ALTON whistle, 93, 400  
 Ganglion spirale, 59  
 Gottstein curette, 179  
 Gradle forceps, 179, 180  
 Gruber's method of inflation of  
     middle ear, 85  
     speculum, 72  
     tenotome, 231  
  
**H**ÆMATOMA, appearances of,  
     100  
     auris, or othæmatoma, 100

Hæmatoma, causes of, 100  
 deformity resulting from, 101  
 treatment of, 101  
 Hearing distance, 90  
   tuning-fork for testing the, 93  
   watch for testing the, 90  
 Helix, 32  
 Hemorrhage after excision of  
   tonsils, 187  
   causes of, 389  
   from ear, 135  
   into labyrinth, 389  
 Herpes zoster of auricle, 109  
   of external auditory canal,  
     125  
 Hewitt's apparatus for washing  
   out the attic, 256  
   incus-hook, 259  
 Hooper's forceps, 179  
   method of removing adenoids,  
     178  
 Horsley's instrument for explor-  
   ing brain, 354  
 Hydrops ex vacuo, 152  
 Hyperæmia of auricle, 104  
   treatment of, 104  
   of labyrinth, 387  
     causes of, 362, 387  
     diagnosis of, 388  
     symptoms of, 387  
     treatment of, 388  
 Hyperæsthesia acustica, 215, 401  
 Hyperostoses of external meatus,  
   136

**I**NCISURA intertragica, 32  
 Infarctions due to sinus throm-  
   bosis, 363  
 Inflation, forcible, danger of rup-  
   ture of drumhead from, 89  
 Influenza a cause of mastoid dis-  
   ease, 298, 299, 302  
 Ingrowing hairs in external  
   meatus, 135  
 Inspissated cerumen, 126  
 Internal ear, 55  
 Intracranial complications, 335  
 Intravenous injection of normal  
   saline solution (Hare), 375  
 Iodoform gauze as a dressing in  
   mastoid disease, 320

**J**ACOBSON'S nerve, 48  
 Jugular fossa, 290

**K**ELOID of auricle, 109  
 Knife for incising membrana  
   tympani and for dividing  
   adhesions, 258  
 König rods, 93, 386, 400  
 Küster's method, 329

**L**ABYRINTH, 55, 387  
 anæmia of, 388  
 blood-supply of, 62  
 concussion of, due to injury,  
   143  
 disease of, due to action of  
   drugs, 398  
 hemorrhage into, 389  
 hyperæmia of, 387  
 inflammation of, 390  
 membranous, 61  
 syphilis of, 395  
 Labyrinthine disease due to ac-  
   tion of drugs, 398  
 Lamina spiralis, 58  
   membranous, 58  
   osseous, 58  
 Laminated epithelial plugs, or  
   keratosis obturans, 127  
 Leiter coil, 307  
 Leiter's electric lamp, 70  
 Leptomeningitis, 376  
   acute, due to cerebral abscess,  
     351  
   purulent, 377  
     diagnosis of, 378  
     prognosis of, 379  
     symptoms of, 378  
     treatment of, 380  
   serous, 377  
 Levator palati muscle, 52  
 Ligamentum spirale, 59  
 Ligation of internal jugular vein,  
   369, 373  
 Lobule, 31  
   cleft, due to wearing brass ear-  
     rings, 100  
 Löffler bacillus in middle ear dis-  
   ease, 305  
 Lucae's pressure probe, 223

Lupus of auricle, 109

Luschka's tonsil, 175

Lymphatics of scalp, 359

**MACEWEN'S** burrs, 318

Mackenzie's bull's-eye lens  
and reflector, 68  
tonsillotome, 186

Macula acustica, 61

Malignant disease a cause of acute  
purulent otitis media, 163

Malleus, excision of handle of,  
229

fracture of handle of, 145

short process of, 76

Masseur of Delstanche, 78

Mastoid abscess in children, 304

antrum, 43, 290, 295

cells, inflammation of, acute,  
due to acute  
suppurative  
otitis media,  
298

causes of, 298

course of, 302

micro-organ-  
isms in, 307

prognosis of,  
305

symptoms of,  
299

treatment of,  
306

primary acute inflammation  
of, 296

causes of, 296

differential diagnosis of, 297

prognosis of, 297

symptoms of, 297

treatment of, 297

disease, blood-clot in, 321

due to chronic purulent otitis  
media, 323

causes of, 324

diagnosis of, 325

prognosis of, 325

symptoms of, 324

treatment of, 326

danger from use of blisters  
in, 308

diagnostic symptoms of, 301

Mastoid disease due to diabetes,  
328

due to exanthematous dis-  
eases, 308, 309

due to removal of adenoid  
growths, 311

due to teething, 311

early operation in, 302

facial paralysis in, 303, 323

following excision of ade-  
noids, 181

free incision of drumhead in,  
304, 306, 308

iodoform gauze dressing in,  
320

micro organisms in, 305

secondary operation in, 321

operations, injury to dura in,  
319

to sigmoid sinus in, 319

line of incision in, 317

periosteum, inflammation of,  
primary, 295

causes of, 295

symptoms of, 295

treatment of, 296

by artificial leech, 296

by Leiter coil, 296

process, 39, 53, 288

acute inflammation of, 298

anatomy of, 290

in children, 292

danger of delay in operations  
on, 314

diploëtic variety of, 55, 294

diseases of, 288

pneumatic diploëtic variety  
of, 294

varieties of, 54, 294

primary acute inflammation  
of, 296

sclerosed, 327

treatment of, 327

sequestra from, 286

tip, tenderness on pressure  
over, 314

vein, 291, 359

Mastoiditis externa, 295

interna, 296

Masto squamosal suture, 303

Mathieu tonsillotome, 186

Mayer tubes, 203

- Meatus, external, adhesions of, 136  
 blood-supply of, 36  
 contractions of, 136  
 exostoses in, 136, 138  
 hyperostoses in, 138  
 ingrowing hairs in, 135  
 isthmus of, 38  
 nervous distribution of, 37  
 or external auditory canal, 34
- Membrana basilaris, 59
- tectoria, 59
- tympani, 39, 76  
 anterior folds of, 77  
 artificial, 261  
 opening in, 229  
 flaccida, or Shrapnell's membrane, 40  
 injuries of, 141  
 diagnosis of, 143  
 prognosis of, 144  
 treatment of, 144  
 normal, 40  
 posterior fold of, 74  
 progressive growth of dermoid layer of, 237  
 section of posterior fold of, 230  
 vibrans, 77
- Membrane of Corti, or membrana tectoria, 60  
 flaccida, or Shrapnell's membrane, 77  
 of Reissner, 59
- Membranous labyrinth, 61
- Ménière's disease, 391  
 causes of, 392  
 prognosis of, 393  
 symptoms of, 392  
 treatment of, 393
- Method of incising the drumhead when bulging, 170
- Meyer's annular knife for excision of adenoid growths, 177
- Micro-organisms in acute purulent otitis media, 169
- Microtia, 97
- Molluscum fibrosum of auricle, 109
- Mouth-breathing due to adenoids, 175
- Mucous polypi of middle ear, 270
- Mumps, 394
- Muscle, attollens aurem, 32  
 attrahens aurem, 32  
 of auricle, 32  
 levator palati, 51  
 retrahens aurem, 32  
 stapedius, 47  
 tensor palati, 51  
 tympani, 44, 46
- Myringitis, acute, 140  
 symptoms of, 140  
 treatment of, 141  
 chronic, 141  
 symptoms of, 141  
 treatment of, 141
- Myxofibroma of auricle, 109
- Myxomata, 272
- N**ASAL passages, appearance of  
 normal, 79  
 diseases of, 173  
 polypi, 196  
 treatment of, 196  
 septum, cartilaginous, deviation of, 199  
 diagnosis of, 200  
 symptoms of, 200  
 treatment of, 200
- Nasopharynx, 149  
 appearance of normal, 79  
 digital examination of, 150
- Nerve, auditory, 62  
 chorda tympani, 45  
 -deafness, 382  
 facial, 54  
 Jacobson's, 48
- Nervous distribution of auricle, 37  
 of external meatus, 37  
 of tympanum, 48
- New growths affecting the inner ear, 401
- Normal saline solution, intravenous injection of, 375
- Nose, examination of, 187
- O**SSEOUS erosion of tympanic roof, 335  
 meatus, 35
- Ossicles, or ossicula, 44  
 excision of, 228, 231, 265



- Ossification of auricle, 109  
 Otagia, 238  
 Othæmatoma, 100  
 Otitis externa circumscripta acuta, 116  
     causes of, 116  
     diagnosis of, 117  
     symptoms of, 116  
     treatment of, 118  
 crouposa, 120  
 diffusa acuta, 113  
     causes of, 113  
     symptoms of, 113  
     treatment of, 115  
 chronica, 114  
 diphtheritica, 121  
 hæmorrhagica, 119  
 interna or inflammation of labyrinth, 390  
     causes of, 391  
     diagnosis of, 391  
 media acuta, or acute inflammation of middle ear, 145  
     acute catarrhal, 145  
     purulent, 155  
     catarrhalis acuta, 145  
         appearance of membrana tympani in, 149  
         causation of, 146  
         symptoms of, 147  
         treatment of, 149  
     chronica, 206  
         exudative variety of, 206  
         sclerotic variety of, 206  
         adhesions in, 208  
         ankylosis of ossicles in, 209  
         appearances of membrana tympani in, 211  
         atrophic changes of drumhead in, 213  
         causes of, 210  
         diagnosis of, 216  
         heredity in, 210  
         obliteration of attic in, 208  
         prognosis of, 217  
         symptoms of, 213  
         treatment of, 219  
     subacuta, 152  
         treatment of, 153  
 Otitis media, chronic catarrhal, 206  
     purulent, 240  
     purulenta acuta, 155  
         appearances of membrana tympani in, 157  
         complications of, 160  
         course of, 160  
         diagnosis of, 163  
         etiology of, 156  
         free incision in, 170  
         micro-organisms in, 169  
         pathology of, 155  
         permanent disturbances of hearing in, 161  
         prognosis of, 165  
         symptoms of, 159  
         treatment of, 167  
         use of powders in, 171  
     chronica, 240  
         anatomical appearances of, 241  
         appearances of external auditory canal in, 244  
         of membrana tympani in, 244  
         character of discharge in, 243  
         diagnosis of, 248  
         perforation in Shrapnell's membrane in, 246  
         prognosis of, 248  
         symptoms of, 242  
         treatment of, 249  
         by Blake's middle-ear syringe, 255  
         by caustic applications, 254  
         by excision of carious ossicles, 256  
         by Hewitt's apparatus, 256  
         by instillation of alcohol, 252  
         of astringent solutions, 250  
         by insufflation of powders, 251  
         by sharp spoons, 253

Otitis media purulenta chronica,  
     treatment by syringing  
         through Eustachian  
         tube, 250  
     by wick method, 253  
     subacute catarrhal, 152  
 Otoliths, 61  
 Otomycosis, 122  
     aspergillus flavus, 122  
     fumigatus, 122  
     niger or nigricans, 122  
     etiology of, 122  
     symptoms of, 123  
     treatment of, 124  
 Otophone, 409  
 Ozaena, 194  
     treatment of, 194

# PARACUSIS Willisiana, 215

    Parietal clot, 361  
 Parotiditis due to inflammation  
     of external meatus, 289  
 Perichondritis auriculæ, 101  
     appearances of, 102  
     deformity resulting from, 102  
     treatment of, 102  
 Petroso-squamosal suture, 42, 322,  
     336  
 Pharynx, appearance of normal,  
     79  
 Plexus, tympanic, 48  
 Pneumococci a cause of mastoid  
     disease, 371  
 Pneumonia a complication of  
     mastoid disease, 309  
 Politzer's bag, 85  
     eyelet, 230  
     forceps, 258  
     head-mirror, 67  
     method of inflation of middle  
         ear, 82  
     of removing fluid from tym-  
         panum, 154  
     periosteal elevator, 316  
     ring-knife, 275  
     sharp spoons, 254  
     speculum, 72  
 Polyotia, 97  
 Polypi, fibro-mucous, 197  
     mucous, 196  
     nasal, 196

Polypi of external auditory canal,  
     124  
     of naso-pharynx, 197  
 Porrigo contagiosa of auricle, 109  
 Primary disease of bony laby-  
     rinthine capsule,  
         398  
     symptoms of, 399  
     treatment of, 399  
 Processus cochleariformis, 44  
 Promontory, 42  
 Prussak's space, 45, 46  
 Pyæmia, 380  
     causes of, 380  
     symptoms of, 381  
 Pyramid, 43

# PAREFACTEUR, or masseur     of Delstanche, 78

Recumbent method of removing  
     adenoids, 178  
 Reid's base line, 357  
 Reissner, membrane of, 59  
 Report of case of sinus thrombosis  
     in child, 366  
 Retrahens aurem muscle, 32  
 Rhinitis, 191  
     atrophic, 193  
     chronic atrophic, 193  
     nasopharyngeal, 194  
     hypertrophic, 191  
 Rhinoscopy, anterior, 187  
     posterior, 189  
     mirror for, 80  
 Rhodes' audiphone, 409  
 Rinne's test, 94  
 Rivinian segment, 35  
 Rongeur forceps, 357

# SACCULE, 61

    Saline solution, normal, 375  
 Scala tympani, 59  
     vestibuli, 59  
 Scarificator, 167  
 Schwartz's chisels and gouges,  
     317  
     -Stacke operation, 332  
 Sclerotic otitis media, 210  
 Sebaceous cyst of auricle, 110  
 Seborrhœa of external auditory  
     canal, 125

- Semicircular canals, 57  
     functions of, 64
- Septicæmia, 380  
     causes of, 380  
     symptoms of, 381
- Sero-mucous catarrh, 152  
     prognosis of, 153  
     symptoms of, 152  
     treatment of, 153
- Sharp curettes, 275  
     spoons, 318
- Shrapnell's membrane, 40, 77  
     perforation in, 246, 255
- Siegle's pneumatic speculum, 78
- Sigmoid groove, defects in, 294  
     sinus, 327  
         knee or anterior convexity  
         of, 359
- Sinus thrombosis due to acute  
     otitis media, 370  
     re establishment of blood-  
     current in, 374  
     time to operate in 369
- Sound-conducting apparatus, 30  
     -perceiving apparatus, 30
- Spina suprameatum, 54
- Stacke operation, 330  
     modifications of, 334
- Stapedectomy, 232  
     alarming symptoms following,  
     235
- Stapedius muscle, 47
- Stapes, excision of, 232
- Steel finger-nail for removing  
     adenoids, 180
- Sterilizer, 315
- Streptococci in brain abscess,  
     356  
     in sinus thrombosis, 370
- Stylo-mastoid foramen, 43
- Sulcus spiralis, 59
- Suppurative leptomeningitis due  
     to osseous erosion, 336
- Suture, petroso squamosal, 42
- Symptoms of Ménière's disease  
     due to middle-ear disease, 389
- Syphilis of external auditory  
     canal, 121  
     of labyrinth, 395  
     diagnosis of, 396  
     prognosis of, 396  
     symptoms of, 395
- Syphilis of labyrinth, treatment  
     of, 397
- Syphilitic diseases of auricle, 111
- TEETHING**, a cause of acute  
     purulent otitis media, 162
- Tegmen tympani, defects in, 290
- Temperature-chart, brain abscess,  
     344, 345  
     thrombosis, sigmoid sinus,  
     365  
     sinus thrombosis, leptomen-  
     ingitis, 379
- Temporal bone, caries of, 280  
     cholesteatoma of, 266  
     diagnosis of, 267  
     pathology of, 266  
     symptoms of, 267  
     treatment of, 268  
     necrosis of, 280  
     causes of, 280  
     frequency of involvement  
     of different portions, 304  
     prognosis of, 284  
     symptoms of, 283  
     treatment of, 285
- Temporo-sphenoidal abscess, 341  
     causes of, 341  
     prognosis of, 352  
     symptoms of, 343  
     treatment of, 352
- Tenotomy of tensor tympani mus-  
     cle, 230
- Tensor palati muscle, 51
- Thrombosis of sigmoid and other  
     sinuses, 357  
     course of, 362  
     diagnosis of, 368  
     different types of, 367  
     pathology of, 337, 361  
     prognosis of, 371  
     symptoms of, 363  
     time to operate, 369  
     treatment of, 372
- Thrombus, 360  
     obstructing, 361  
     primary or marasmic, 360  
         causation of, 360  
     secondary or infective, 360  
         causes of, 361  
         micro-organisms in, 362

- Tinea tonsurans of auricle, 109  
 Tongue depressor, 189  
 Tonsils, enlarged, 183  
     causes of, 183  
     symptoms of, 183  
     tonsillotomy for, 185  
     treatment of, 184  
     excision of, hemorrhage from, 187  
 Toxic effects of iodoform gauze, 355  
 Toynbee's artificial membrane, 261  
 Tragus, 32  
 Treatment of acute circumscribed inflammation of external auditory canal, 118  
     diffuse inflammation of external auditory canal, 115  
     inflammation of mastoid cells occurring in connection with acute purulent otitis media, 306  
     of adenoid growths, 176  
     of adhesions and contractions of external meatus, 137  
     of anæmia of labyrinth, 388  
     of brain abscess, 352  
     of caries and necrosis of temporal bone, 285  
     of cerebellar abscess, 356  
     of cerumen inspissatum, or inspissated cerumen, 128  
     of cholesteatoma of temporal bone, 268  
     of chronic atrophic catarrh, 194  
     hypertrophic catarrh, 193  
     nasopharyngeal catarrh, 194  
     of deaf-mutism, 404  
     of dermatitis of auricle, 104  
     of deviation of cartilaginous nasal septum, 200  
     of disease of middle and internal ear due to mumps, 395  
     of eczema of auricle, 108  
     of enlarged tonsils, 184  
     of erysipelas of auricle, 104  
     of exostoses of external meatus, 138  
     of extradural abscess, 340  
     of facial paralysis due to caries of temporal bone, 287  
 Treatment of fibroma of auricle, 110  
     of fibromata of nasopharynx, 199  
     of fibro-mucous polypi of nasopharynx, 197  
     of foreign bodies in ear, 131  
     of frost-bite of auricle, 106  
     of furunculosis of external auditory canal, 118  
     of granulations of middle ear, 275  
     of hæmatoma auris or othæmatoma, 101  
     of hyperæmia of auricle, 104  
     of labyrinth, 388  
     of increased pressure of labyrinthine fluid, 390  
     of injuries of membrana tympani, 144  
     of leptomeningitis, 380  
     of mastoid disease in connection with chronic purulent otitis media, 326  
     of Ménière's disease, 393  
     of myringitis, acute, 141  
     chronic, 141  
     of narrowing and stricture of Eustachian tube, 227  
     of nasal polypi, 196  
     of otitis externa circumscripta acuta, 118  
     diffusa acuta, 115  
     media, catarrhalis acuta, 149  
     chronica, 219  
     subacuta, 153  
     purulenta acuta, 167  
     chronica, 249  
     of otomycosis, 124  
     of ozæna, 194  
     of perforation of drumhead, 263  
     in Shrapnell's membrane, 247, 255  
     of perichondritis auriculæ, 102  
     of polypi of middle ear, 277  
     of primary acute inflammation of mastoid cells, 297  
     disease of bony labyrinthine capsule, 399

- Treatment of primary inflammation of mastoid periosteum, 296  
 of sclerosed mastoid process, 327  
 of sebaceous cyst of auricle, 110  
 of sero mucous catarrh, 153  
 of syphilis of labyrinth, 397  
 of temporo sphenoidal abscess, 352  
 of thrombosis of sigmoid and other sinuses, 371  
 of tumors of auricle, 109  
 Trephining for abscess in temporo-sphenoidal lobe, 354  
 for cerebellar abscess, 356  
 Tubal catarrh, 152  
 Tumors, sebaceous, of external auditory canal, 125  
 Tuning fork, Blake's, 94  
 -forks for testing hearing distance, 93  
 Tympanic cavity, 39  
 epithelial masses in, 266  
 plexus, 48  
 Tympanotomy, exploratory, 236  
 Tympanum, blood-supply of, 47  
 description of, 39
- Tympanum, nervous distribution of, 48
- UMBO, 76  
 Urates, deposition of, in auricle, 109  
 Utricle, 61
- VALSALVIAN method of inflation of middle ear, 82  
 Vestibule, 55  
 Vicarious menstruation, 135  
 Villate's solution, 286  
 Viola tricolor in treatment of acute eczema, 108  
 Volkmann's spoon, 355
- WATCH for testing hearing distance, 90  
 Weber's test, 95  
 White erysipelas of scalp a complication of mastoid disease, 312
- ZONA arcuata, 60.







# CATALOGUE OF PUBLICATIONS OF LEA BROTHERS & COMPANY,

706, 708 & 710 Sansom St., Philadelphia.  
111 Fifth Ave., New York.

The books in the annexed list are for sale by all booksellers, or will be sent by mail, post-paid, to any Post-Office in the United States, on receipt of the printed prices.

## INDEX.

- ANATOMY.** Gray, p. 11 ; Treves, 30 ; Gerrish 11 ; Collins, 4.  
**DICTIONARIES.** Dunglison p. 9 ; Duane, 8 ; National, 4.  
**PHYSICS.** Draper, p. 8 ; Martin & Rockwell, 19.  
**PHYSIOLOGY.** Foster, p. 10 ; Chapman, 5 ; Schofield, 25 ; Collins & Rockwell, 6 ; Hall, 12. [Remsen, 24.  
**CHEMISTRY.** Simon, p. 25 ; Atfield, 3 ; Martin & Rockwell, 19 ;  
**PHARMACOLOGY.** Cushny, p. 6 ; Culbreth, 7.  
**PHARMACY.** Caspari, p. 5.  
**MATERIA MEDICA.** Culbreth, p. 7 ; Maisch, 19 ; Farquharson, 9 ;  
**DISPENSATORY.** National, p. 20. [Bruce, 4 ; Schleif, 24.  
**THERAPEUTICS.** Hare, p. 13 ; Fothergill, 10 ; Whitla, 31 ; Hayem & Hare, 14 ; Bruce, 4 ; Schleif, 24 ; Cushny, 7 ; Tirard, 29.  
**PRACTICE.** Flint, p. 10 ; Loomis & Thompson, 18 ; Malsbary, 19 ; Thompson, 29.  
**DIAGNOSIS.** Musser, p. 20 ; Hare, 13 ; Simon, 25 ; Herrick, 14 ; Hutchison & Rainey, 15 ; Collins, 6.  
**CLIMATOLOGY.** Solly, p. 26 ; Hayem & Hare, 14.  
**NERVOUS DISEASES.** Dercum, p. 8 ; Potts, 23.  
**MENTAL DISEASES.** Clouston, p. 6 ; Folsom, 10 ; Potts, 23.  
**BACTERIOLOGY.** Abbott, p. 2 ; Vaughan & Novy 30 ; Senn's (Surgical), 25. Park, 22 ; Coates, 6. [Vale, 21.  
**HISTOLOGY.** Klein, p. 17 ; Schafer, 24 ; Dunham, 8 ; Nichols &  
**PATHOLOGY.** Green, p. 12 ; Ewing, 9 ; Coats, 6 ; Nichols & Vale, 21.  
**SURGERY.** Park, p. 22 ; Dennis, 8 ; Roberts, 24 ; Ashhurst, 3 ; Treves, 29 ; Cheyne & Burghard, 5 ; Gallaudet, 11.  
**SURGERY—OPERATIVE.** Stimson, p. 27 ; Smith, 26 ; Treves, 29.  
**SURGERY—ORTHOPEDIC.** Young, p. 31 ; Whitman, 31.  
**SURGERY—MINOR.** Wharton, p. 30. [Wipperrn 4.  
**FRACTURES and DISLOCATIONS.** Stimson, p. 27. [Ballenger, &  
**OPHTHALMOLOGY.** Norris & Oliver, p. 21 ; Nettleship, 21.  
**OTOLOGY.** Politzer, p. 23 ; Burnett, 5 ; Field, 10 ; Bacon, 3.  
**LARYNGOLOGY and RHINOLOGY.** Coakley, p. 6 ;  
**DENTISTRY.** Essig (Prosthetic), p. 9 ; Kirk (Operative), 17 ; American System, 2 ; Coleman, 6 ; Burchard 4.  
**URINARY DISEASES.** Roberts, p. 24 ; Black, 4.  
**VENEREAL DISEASES.** Taylor, p. 28 ; Hayden, 14 ; Cornil, 6 ;  
**SEXUAL DISORDERS.** Fuller, p. 11 ; Taylor, 28.  
**DERMATOLOGY.** Hyde, p. 16 ; Jackson, 16 ; Pye-Smith, 23 ; Morris, 20 ; Jamieson, 16 ; Hardaway, 12 ; Grindon, 12.  
**GYNECOLOGY.** American System, p. 3 ; Thomas & Mundé, 29 Emmet, 9 ; Davenport, 7 ; May, 19 ; Dudley, 8 ; Crockett, 7.  
**OBSTETRICS.** American System, p. 3 ; Davis, 7 ; Parvin, 22 ; Playfair, 22 ; King, 17 ; Jewett, 16 ; Evans, 9.  
**PEDIATRICS.** Smith, p. 26 ; Thomson, 29 ; Williams, 31 ; Tuttle, 30.  
**HYGIENE.** Egbert, p. 9 ; Richardson, 24 ; Harrington, 14.  
**MEDICAL JURISPRUDENCE.** Taylor, p. 28.  
**QUIZ SERIES, POCKET TEXT-BOOKS and MANUALS.**  
Pp. 17, 25 and 27,

**ABBOTT (A. C.). PRINCIPLES OF BACTERIOLOGY:** a Practical Manual for Students and Physicians. Fifth edition thoroughly revised and greatly enlarged. In one handsome 12mo. vol. of 585 pages, with 109 engrav., of which 26 are colored. Cloth, \$2.75, *net*.

One of its most attractive characteristics is that the directions are so clearly given that anyone with a moderate amount of laboratory training can, with a little care as to detail, make his experiments successfully. To those who require a condensed yet nevertheless complete work upon Bacteriology we most cordially recommend it.—*The Therapeutic Gazette*.

**AMERICAN SYSTEM OF PRACTICAL MEDICINE.** A SYSTEM OF PRACTICAL MEDICINE. In contributions by Various American Authors. Edited by ALFRED L. LOOMIS, M.D., LL.D., and W. GILMAN THOMPSON, M.D. In four very handsome octavo volumes of about 900 pages each, fully illustrated. *Complete work now ready*. Per volume, cloth, \$5; leather, \$6; half Morocco, \$7. *For sale by subscription only*. Prospectus free on application.

Every chapter is a masterpiece of completeness, and is particularly excellent in regard to treatment, many original prescriptions, formulæ, charts and tables being given for the guidance of the practitioner.

"The American System of Medicine" is a work of which every American physician may reasonably feel proud, and in which every practitioner will find a safe and trustworthy counsellor in the daily responsibilities of practice.—*The Ohio Medical Journal*.

**AMERICAN SYSTEM OF DENTISTRY.** In treatises by various authors. Edited by WILBUR F. LITCH, M.D., D.D.S. In three very handsome super-royal octavo volumes, containing about 3200 pages, with 1873 illustrations and many full-page plates. Per vol., cloth, \$6; leather, \$7; half Morocco, \$8. *For sale by subscription only*. Prospectus free on application to the Publishers.

**AMERICAN TEXT-BOOKS OF DENTISTRY.** In Contributions by Eminent American Authorities. In two very handsome octavo volumes, richly illustrated:

**PROSTHETIC DENTISTRY.** Edited by CHARLES J. ESSIG, M.D., D.D.S., Professor of Mechanical Dentistry and Metallurgy, Department of Dentistry, University of Pennsylvania, Philadelphia. New (2d) edition. 807 pages, 1089 engravings. Cloth, \$6; leather, \$7. *Net*.

No more thorough production will be found either in this country or in any country where dentistry is understood as a part of civilization.—*The International Dental Journal*.

It is up to date in every particular. It is a practical course on prosthetics which any student can take up during or after college.—*Dominion Dental Journal*.

**OPERATIVE DENTISTRY.** Edited by EDWARD C. KIRK, D.D.S., Professor of Clinical Dentistry, Department of Dentistry, University of Pennsylvania. New (2d) edition. 857 pages, 897 engravings. Cloth, \$6.00; leather, \$7.00. *Net*.

Written by a number of practitioners as well known at the chair as in journalistic literature, many of them teachers of eminence in our colleges. It should be included in the list of text-books set down as most useful to the college student.—*The Dental News*.

It is replete in every particular and treats the subject in a progressive manner. It is a book that every progressive dentist should possess, and we can heartily recommend it to the profession.—*The Ohio Dental Journal*.

**AMERICAN SYSTEMS OF GYNECOLOGY AND OBSTETRICS.** In treatises by the most eminent American specialists. Gynecology edited by MATTHEW D. MANN, A. M., M. D., and Obstetrics edited by BARTON C. HIRST, M. D. In four large octavo volumes comprising 3612 pages, with 1092 engravings, and 8 colored plates. Per volume, cloth, \$5; leather, \$6; half Russia, \$7. *For sale by subscription only.* Prospectus free on application to the Publishers.

**AMERICAN TEXT-BOOK OF ANATOMY.** See *Gerrish*, page 11.

**ALLEN (HARRISON). A SYSTEM OF HUMAN ANATOMY; WITH AN INTRODUCTORY SECTION ON HISTOLOGY,** by E. O. SHAKESPEARE, M. D. Comprising 813 double-columned quarto pages, with 380 engravings on stone, 109 plates, and 241 wood cuts in the text. In six sections, each in a portfolio. Price per section, \$3.50. Also, bound in one volume, cloth, \$23. *Sold by subscription only.*

**A PRACTICE OF OBSTETRICS BY AMERICAN AUTHORS.** See *Jewett*, page 17.

**A TREATISE ON SURGERY BY AMERICAN AUTHORS. FOR STUDENTS AND PRACTITIONERS OF SURGERY AND MEDICINE.** Edited by ROSWELL PARK, M. D. See page 22.

**ASHHURST (JOHN, JR.). THE PRINCIPLES AND PRACTICE OF SURGERY.** For the use of Students and Practitioners. Sixth and revised edition. In one large and handsome octavo volume of 1161 pages, with 656 engravings. Cloth, \$6; leather, \$7.

As a masterly epitome of what has been said and done in surgery, as a succinct and logical statement of the principles of the subject, as a model text-book, we do not know its equal. It is the best single text-book of surgery that we have yet seen in this country.—*New York Post-Graduate.*

**A SYSTEM OF PRACTICAL MEDICINE BY AMERICAN AUTHORS.** Edited by WILLIAM PEPPER, M. D., LL. D. In five large octavo volumes, containing 5573 pages and 198 illustrations. Price per volume, cloth, \$5; leather \$6; half Russia, \$7. *Sold by subscription only.* Prospectus free on application to the Publishers.

**ATTFIELD (JOHN). CHEMISTRY; GENERAL, MEDICAL AND PHARMACEUTICAL.** Sixteenth edition, specially revised by the Author for America. In one handsome 12mo. volume of 784 pages, with 88 illustrations. Cloth, \$2.50, *net*.

It is replete with the latest information, and considers the chemistry of every substance recognized officially or in general practice. The modern scientific chemical nomenclature has been adopted, bringing the work into close touch with the latest *United States Pharmacopœia*, of which it is a worthy companion.—*The Pittsburg Medical Review.*

**BARNES (ROBERT AND FANCOURT). A SYSTEM OF OBSTETRIC MEDICINE AND SURGERY.** Octavo, 872 pages, with 231 illus. Cloth, \$5; leather, \$6.

**BACON (GORHAM). ON THE EAR.** New (2d) edition. One 12mo. volume, 422 pages, 114 engravings and 3 colored plates. Cloth, *net*, \$2.25.

It is the best manual upon otology. An intensely practical book for students of medicine.—*Cleveland Journal of Medicine.*

**BALLENGER (W. L.) AND WIPPERN (A. G.).** A POCKET TEXT-BOOK OF DISEASES OF THE EYE, EAR, NOSE AND THROAT. In one handsome 12mo. volume of 525 pages, with 148 illustrations, and 6 colored plates. *Just ready.* Cloth, \$2.00, *net*; limp leather, \$2.50, *net.* *Lea's Series of Pocket Text-books*, edited by BERN B. GALLAUDET, M. D. See p. 17.

**BARTHOLOW (ROBERTS).** CHOLERA; ITS CAUSATION, PREVENTION AND TREATMENT. In one 12mo. volume of 127 pages, with 9 illustrations. Cloth, \$1.25.

**BILLINGS (JOHN S.).** THE NATIONAL MEDICAL DICTIONARY. Including in one alphabet English, French, German, Italian and Latin Technical Terms used in Medicine and the Collateral Sciences. In two very handsome imperial octavo volumes containing 1574 pages and two colored plates. Per volume, cloth, \$6; leather, \$7; half Morocco, \$8.50. *For sale by subscription only.* Specimen pages on application to the publishers.

**BLACK (D. CAMPBELL).** THE URINE IN HEALTH AND DISEASE, AND URINARY ANALYSIS, PHYSIOLOGICALLY AND PATHOLOGICALLY CONSIDERED. In one 12mo. volume of 256 pages, with 73 engravings. Cloth, \$2.75.

A concise, yet complete manual, treating of the subject from a practical and clinical standpoint.—*The Ohio Medical Journal.* Concise, practical, clinical, well illustrated and well printed.—*Maryland Medical Journal.*

**BLOXAM (C. L.).** CHEMISTRY, INORGANIC AND ORGANIC. With Experiments. New American from the fifth London edition. In one handsome octavo volume of 727 pages, with 292 illustrations. Cloth, \$2; leather, \$3.

**BRUCE (J. MITCHELL).** MATERIA MEDICA AND THERAPEUTICS. New (6th) edition. In one 12mo. volume of 600 pages. Cloth, \$1.50, *net.* See *Student's Series of Manuals*, page, 27.

This new edition increases the value and more firmly establishes the reputation of a work already known and appreciated. The book is a good one for the student and as a busy man's reference.—*Medical Review of Reviews.*

— PRINCIPLES OF TREATMENT. In one octavo volume of 625 pages. Cloth, \$3.75, *net.*

One of the most useful books in which the practitioner can invest. It is a book worthy of reading from cover to cover; for if he does so with studious intent, he will learn many facts, and receive numerous valuable suggestions that he can carry with him to the bedside for the good of his patient.—*Virginia Medical Semi-Monthly.*

**BRYANT (THOMAS).** THE PRACTICE OF SURGERY. Fourth American from the fourth English edition. In one imperial octavo vol. of 1040 pages, with 727 illustrations. Cloth, \$6.50; leather, \$7.50.

**BURCHARD (HENRY H.).** DENTAL PATHOLOGY AND THERAPEUTICS. Handsome octavo, 575 pages, with 400 illustrations. Cloth, *net*, \$5.00; leather, *net*, \$6.00.

In the treatment of the subject the method pursued by the author is a valuable text-book on a subject which has heretofore not been adequately represented.—*Dental Cosmos*

**BURNETT CHARLES H.** THE EAR: ITS ANATOMY, PHYSIOLOGY AND DISEASES. A Practical Treatise for the Use of Students and Practitioners. Second edition. In one 8vo. volume of 580 pages, with 107 illustrations. Cloth, \$4; leather, \$5.

**CARTER (R. BRUDENELL) AND FROST (W. ADAMS).** OPHTHALMIC SURGERY. In one pocket-size 12mo. volume of 559 pages, with 91 engravings and one plate. Cloth, \$2.25. See *Series of Clinical Manuals*, page 25.

**CASPARI CHARLES JR.** A TREATISE ON PHARMACY. For Students and Pharmacists. In one handsome octavo volume of 680 pages, with 288 illustrations. Cloth, \$4.50.

The author's duties as Professor of Theory and Practice of Pharmacy in the Maryland College of Pharmacy, and his contact with students made him aware of their exact wants in the matter of a manual. His work is admirable, and the student who cannot understand must be dull indeed. The book is full of new, clean, sharp illustrations, which tell the story frequently at a glance. The index is full and accurate.—*National Druggist*.

**CHAPMAN (HENRY C.)** A TREATISE ON HUMAN PHYSIOLOGY. New (2d) edition. In one octavo volume of 921 pages, with 595 illustrations. Cloth, \$4.25; leather, \$5.25, *net*.

In every respect the work fulfils its promise, whether as a complete treatise for the student or as an admirable work of reference for the physician.—*North Carolina Medical Journal*.

**CHARLES (T. CRANSTOWN).** THE ELEMENTS OF PHYSIOLOGICAL AND PATHOLOGICAL CHEMISTRY. Octavo, 451 pages, with 38 engravings and 1 colored plate. Cloth, \$3.50.

**CHEYNE (W. WATSON).** THE TREATMENT OF WOUNDS, ULCERS AND ABSCESES. In one 12mo. volume of 207 pages. Cloth, \$1.25.

One will be surprised at the amount of practical and useful information it contains; information that the practitioner is likely to need at any moment. The sections devoted to ulcers and abscesses are indispensable to any physician.—*The Charlotte Medical Journal*.

**CHEYNE (W. W.) AND BURGHARD (F. F.).** SURGICAL TREATMENT. In seven octavo volumes, illustrated. *Now ready.* Volume 1, 299 pages and 66 engravings. Cloth, \$3.00 *net*. Volume 2, 382 pages, 141 engravings. Cloth, \$4.00 *net*. Vol. 3, 305 pages, 100 engravings. Cloth, \$3.50, *net*. Vol. IV., 383 pages, 138 engravings. Cloth, \$3.75, *net*. Vol. V., *in press*.

The book is especially strong from the practical point of view, and contains many useful hints, often upon minor details which contribute so much to surgical success. Treatment receives a very large share of attention. The illustrations are clear and useful, and the index has evidently been very carefully made.—*Medical Record*.

**CLARKE (W. B.) AND LOCKWOOD (C. B.).** THE DISSECTOR'S MANUAL. In one 12mo. volume of 396 pages, with 49 engravings. Cloth, \$1.50. See *Students' Series of Manuals*, page 27.

**CLELAND (JOHN).** A DIRECTORY FOR THE DISSECTION OF THE HUMAN BODY. In one 12mo. vol. of 178 pages. Cloth, \$1.25.

**CLINICAL MANUALS.** See *Series of Clinical Manuals*, page 25.



**CLOUSTON (THOMAS S.).** CLINICAL LECTURES ON MENTAL DISEASES. New (5th) edition. In one octavo volume of 750 pages, with 19 colored plates. Cloth, \$4.25, *net*.

*FOLSON'S Abstract of Laws of U. S. on Custody of Insane*, octavo, \$1.50, is sold in conjunction with *Clouston on Mental Diseases* for \$5.00, *net*, for the two works.

**CLOWES (FRANK).** AN ELEMENTARY TREATISE ON PRACTICAL CHEMISTRY AND QUALITATIVE INORGANIC ANALYSIS. From the fourth English edition. In one handsome 12mo. volume of 387 pages, with 55 engravings. Cloth, \$2.50.

**COAKLEY (CORNELIUS G.).** THE DIAGNOSIS AND TREATMENT OF DISEASES OF THE NOSE, THROAT, NASOPHARYNX AND TRACHEA. New (2d) edition. In one 12mo. volume of 556 pages, with 103 engravings and 4 colored plates. Cloth, \$2.75, *net*.

The work is a convenient and inexpensive guide to the entire field of the diseases of the nose and throat, which may be recommended as a complete and trustworthy summary of the subject.—*Medical News*.

**COATES (W. E., JR.).** A POCKET TEXT-BOOK OF BACTERIOLOGY. In one handsome 12mo. volume of about 350 pages, with many illustrations. *Shortly*. *Lea's Series of Pocket Text-books*, edited by BERN B. GALLAUDET, M. D. See page 17.

**COATS (JOSEPH).** A TREATISE ON PATHOLOGY. In one vol. of 829 pages, with 339 engravings. Cloth, \$5.50; leather, \$6.50.

**COLEMAN (ALFRED).** A MANUAL OF DENTAL SURGERY AND PATHOLOGY. With Notes and Additions to adapt it to American Practice. By THOS. C. STELLWAGEN, M.A., M.D., D.D.S. In one handsome octavo vol. of 412 pages, with 331 engravings. Cloth, \$3.25.

**COLLINS (C. P.).** A POCKET TEXT-BOOK OF MEDICAL DIAGNOSIS. In one handsome 12mo. volume of about 350 pages, with many illustrations. *Shortly*. *Lea's Series of Pocket Text-books*, edited by BERN B. GALLAUDET, M. D. See page 17.

**COLLINS (H. D.).** A POCKET TEXT-BOOK OF ANATOMY. In one handsome 12mo. volume of about 400 pages, with many illustrations. *Shortly*. *Lea's Series of Pocket Text-books*, edited by BERN B. GALLAUDET, M. D. See page 17.

**COLLINS (H. D.) AND ROCKWELL (W. H.).** A POCKET TEXT-BOOK OF PHYSIOLOGY. 12mo. of 316 pages, with 153 illustrations. *Just ready*. Cloth, \$1.50; flexible red leather, \$2.00, *net*. *Lea's Series of Pocket Text-books*, edited by BERN B. GALLAUDET, M. D. See page 17.

Well written and up to date. It is a manual admirably adapted to teach the beginner the essentials of physiology, and to acquaint the practitioner with the advances in this subject.—*The Physician and Surgeon*.

**CONDIE (D. FRANCIS).** A PRACTICAL TREATISE ON THE DISEASES OF CHILDREN. Sixth edition, revised and enlarged. In one large 8vo. volume of 719 pages. Cloth, \$5.25; leather, \$6.25.

**CORNIL (V.).** SYPHILIS: ITS MORBID ANATOMY, DIAGNOSIS AND TREATMENT. Translated, with Notes and Additions, by J. HENRY C. SIMES, M.D. and J. WILLIAM WHITE, M.D. In one 8vo. volume of 461 pages, with 84 illustrations. Cloth, \$3.75.

**CROCKETT (M. A.).** A POCKET TEXT-BOOK OF DISEASES OF WOMEN. In one handsome 12mo. volume of 368 pages, with 107 illustrations. Cloth, \$1.50, *net*; flexible leather, \$2.00, *net*. *Lea's Series of Pocket Text-books*, edited by BERN B. GALLAUDET, M. D. See page 17.

This is, like all the other manuals in this series, a most excellent guide for students and a handy reference book for practitioners.—*St. Louis Medical and Surgical Journal*.

**CROOK (JAMES K.)** ON MINERAL WATERS OF THE UNITED STATES. Octavo, 575 pages. Cloth, \$3.50, *net*.

In such a book as this the medical profession will find a wonderfully complete in every detail, giving the results of analyses of every water of any known medicinal properties.—*The Louisville Monthly Journal*.

**CULBRETH (DAVID M. R.).** MATERIA MEDICA AND PHARMACOLOGY. New (2d) edition. In one handsome octavo volume of 881 pages, with 464 illustrations. Cloth, \$4.50, *net*.

**CUSHNY (ARTHUR R.).** TEXT-BOOK OF PHARMACOLOGY. New (2d) ed. Handsome 8vo., 732 pp., with 47 illus. Cloth, \$3.75, *net*.

The best exposition of our knowledge of pharmacology which has yet been given to the medical public. We can cordially recommend it to all our readers who are desirous of acquainting themselves with the very latest knowledge on this very important subject.—*The Montreal Medical Journal*.

**DALTON (JOHN C.).** A TREATISE ON HUMAN PHYSIOLOGY. Seventh edition. Octavo, 722 pages, with 252 engravings. Cloth, \$5; leather, \$6.

— DOCTRINES OF THE CIRCULATION OF THE BLOOD. In one handsome 12mo. volume of 293 pages. Cloth, \$2.

**DAVENPORT (F. H.).** DISEASES OF WOMEN. A Manual of Gynecology. For the use of Students and Practitioners. New (3d) edition. In one handsome 12mo. volume of 387 pages, with 150 illustrations. Cloth, \$1.75, *net*.

Dr. Davenport has the happy faculty of selecting just those points in gynecological therapeutics and surgery which the student and junior practitioner most stand in need of knowing, and presents these principles in a clear, concise and thorough manner. The book can be highly commended.—*The Medical Age*.

**DAVIS (EDWARD P.).** A TREATISE ON OBSTETRICS. FOR STUDENTS AND PRACTITIONERS. In one very handsome octavo volume of 546 pages, with 217 engravings and 30 full-page plates in colors and monochrome. Cloth, \$5; leather, \$6.

From a practical standpoint the thoroughly scientific and brilliant work is all that could be desired. A treatise on obstetrics.—*Med. News*.

**DAVIS (F. H.).** LECTURES ON CLINICAL MEDICINE. Second edition. In one 12mo. volume of 287 pages. Cloth, \$1.75.

**DE LA BECHE'S** GEOLOGICAL OBSERVER. In one large octavo volume of 700 pages, with 300 engravings. Cloth, \$4.

**DENNIS (FREDERIC S.) AND BILLINGS (JOHN S.).** A SYSTEM OF SURGERY. In contributions by American Authors. Complete work in four very handsome octavo volumes, containing 3652 pages, with 1585 engravings and 45 full-page plates in colors and monochrome. Per volume, cloth, \$6.00; leather, \$7.00; half Morocco, gilt back and top, \$8.50. *For sale by subscription only.* Full prospectus free on application to the publishers.

No work in English can be considered as the rival of this.—*The American Journal of the Medical Sciences.*

**DERCUM (FRANCIS X., EDITOR).** A TEXT-BOOK ON NERVOUS DISEASES. By American Authors. In one handsome octavo volume of 1054 pages, with 341 engravings and 7 colored plates. Cloth, \$6.00; leather, \$7.00. *Net.*

The most thoroughly up-to-date treatise that we have on this subject.—*American Journal of Insanity.* The best text-book in any language.—*The Medical Fortnightly.*

**DE SCHWEINITZ (GEORGE E.).** THE TOXIC AMBLYOPIAS. Their Classification, History, Symptoms, Pathology and Treatment. Very handsome octavo, 240 pages, 46 engravings, and 9 full-page plates in colors. Limited edition, de luxe binding, \$4. *Net.*

**DRAPER (JOHN C.).** MEDICAL PHYSICS. A Text-book for Students and Practitioners of Medicine. In one handsome octavo volume of 734 pages, with 376 engravings. Cloth, \$4.

**DRUITT (ROBERT).** THE PRINCIPLES AND PRACTICE OF MODERN SURGERY. A new American, from the twelfth London edition, edited by STANLEY BOYD, F.R.C.S. In one large octavo volume of 965 pages, with 373 engravings. Cloth, \$4; leather, \$5.

**DUANE (ALEXANDER).** A DICTIONARY OF MEDICINE AND THE ALLIED SCIENCES. Comprising the Pronunciation, Derivation and Full Explanation of Medical, Dental, Pharmaceutical and Veterinary Terms. Together with much Collateral Descriptive Matter. Numerous Tables, etc. New (3d) edition. Square octavo of 652 pages, with 8 colored plates, with thumb index. Cloth, \$3.00, *net*; limp leather, \$4.00, *net.*

**DUDLEY (E. C.).** THE PRINCIPLES AND PRACTICE OF GYNECOLOGY. New (2d) edition. Handsome octavo of 717 pages, with 453 illustrations in black and colors, and 8 colored plates. Cloth, \$5.00, *net*; leather, \$6.00, *net*; half Morocco, \$6.50, *net.*

The book can be safely recommended as a complete and reliable exposition of the principles and practice of modern gynecology.—*International Medical Magazine.*

**DUNCAN (J. MATTHEWS).** CLINICAL LECTURES ON THE DISEASES OF WOMEN. Delivered in St. Bartholomew's Hospital. In one octavo volume of 175 pages. Cloth, \$1.50.

**DUNHAM (EDWARD K.).** MORBID AND NORMAL HISTOLOGY. Octavo, 450 pages, with 363 illustrations. Cloth, \$3.25, *net.*

The best one-volume text or reference book on histology that we know of published in America.—*Virginia Medical Semi-Monthly.*

—NORMAL HISTOLOGY. New (2d) edition. Octavo, 319 pages, with 244 illustrations. Cloth, \$2.50, *net.*

**DUNGLISON (ROBLEY).** A DICTIONARY OF MEDICAL SCIENCE. Containing a full explanation of the various subjects and terms of Anatomy, Physiology, Medical Chemistry, Pharmacy, Pharmacology, Therapeutics, Medicine, Hygiene, Dietetics, Pathology, Surgery, Ophthalmology, Otology, Laryngology, Dermatology, Gynecology, Obstetrics, Pediatrics, Medical Jurisprudence, Dentistry, etc., etc. By ROBLEY DUNGLISON, M. D., LL. D., late Professor of Institutes of Medicine in the Jefferson Medical College of Philadelphia. Edited by RICHARD J. DUNGLISON, A. M., M. D. Twenty-second edition, thoroughly revised and greatly enlarged and improved, with the Pronunciation, Accentuation and Derivation of the Terms. With Appendix. In one magnificent imperial octavo volume of 1350 pages, with thumb index. Cloth, \$7.00, *Net*; leather, \$8.00, *Net*. This edition contains portrait of Dr. Dunglison.

The most satisfactory and authoritative guide to the derivation, definition and pronunciation of medical terms.—*The Charlotte Med. Journal*.

Covering the entire field of medicine, surgery and the collateral sciences, its range of usefulness can

scarcely be measured.—*Med. Record*.

Pronunciation is indicated by the phonetic system. The definitions are unusually clear and concise. The book is wholly satisfactory.—*University Medical Magazine*.

**EDES (ROBERT T.).** TEXT-BOOK OF THERAPEUTICS AND MATERIA MEDICA. In one 8vo. volume of 544 pages. Cloth, \$3.50; leather, \$4.50.

**EDIS (ARTHUR W.).** DISEASES OF WOMEN. A Manual for Students and Practitioners. In one handsome 8vo. volume of 576 pages, with 148 engravings. Cloth, \$3; leather, \$4.

**EGBERT (SENECA).** A MANUAL OF HYGIENE AND SANITATION. New (2d) edition. In one 12mo. volume of 427 pages, with 77 illustrations. Cloth, *Net*, \$2.25.

It is written in plain language, and, while primarily designed for physicians, it can be studied with profit by any one of ordinary intelligence. The writer has adapted it to American conditions, and his suggestions are, above all, practical.—*The New York Medical Journal*.

**ELLIS (GEORGE VINER).** DEMONSTRATIONS IN ANATOMY. Eighth edition. Octavo, 716 pages, with 249 engravings. Cloth, \$4.25; leather, \$5.25.

**EMMET (THOMAS ADDIS).** THE PRINCIPLES AND PRACTICE OF GYNÆCOLOGY. Third edition. Octavo, 880 pages, with 150 original engravings. Cloth, \$5; leather, \$6.

**ERICHSEN (JOHN E.).** THE SCIENCE AND ART OF SURGERY. Eighth edition. In two large octavo volumes containing 2316 pages, with 984 engravings. Cloth, \$9; leather, \$11.

**ESSIG (CHARLES J.).** PROSTHETIC DENTISTRY. See *American Text-Books of Dentistry*, page 2.

**EVANS (DAVID J.).** A POCKET TEXT-BOOK OF OBSTETRICS. In one handsome 12mo. volume of 409 pages, with 148 illustrations. *Just ready*. Cloth, \$1.75, *Net*; limp leather, \$2.25, *Net*. *Lea's Series of Pocket Text-books*, edited by BERN B. GALLAUDET, M.D. See p 17.

**EWING (JAMES)** ON THE BLOOD AND ITS DISEASES. Handsome octavo, 423 pages, 28 engravings, 14 colored plates. *Just ready*. Cloth, *net*, \$3.50.

**FARQUHARSON (ROBERT).** A GUIDE TO THERAPEUTICS. Fourth American from fourth English edition, revised by FRANK WOODBURY, M. D. In one 12mo. volume of 581 pages. Cloth, \$2.50.

**FIELD (GEORGE P.).** A MANUAL OF DISEASES OF THE EAR. Fourth edition. In one octavo volume of 391 pages, with 73 engravings and 21 colored plates. Cloth, \$3.75.

**FLINT (AUSTIN).** A TREATISE ON THE PRINCIPLES AND PRACTICE OF MEDICINE. Seventh edition, thoroughly revised by FREDERICK P. HENRY, M. D. In one large 8vo. volume of 1143 pages, with engravings. Cloth, \$5.00; leather, \$6.00.

The work has well earned its leading place in medical literature.—*Amer. Medico-Surgical Medical Record.* The best of American text-books on Practice.—*Amer. Medico-Surgical Bulletin.*

— A MANUAL OF AUSCULTATION AND PERCUSSION; of the Physical Diagnosis of Diseases of the Lungs and Heart, and of Thoracic Aneurism. Fifth edition, revised by JAMES C. WILSON, M. D. In one handsome 12mo. volume of 274 pages, with 12 engravings.

— A PRACTICAL TREATISE ON THE DIAGNOSIS AND TREATMENT OF DISEASES OF THE HEART. Second edition enlarged. In one octavo volume of 550 pages. Cloth, \$4.

— ON PHTHISIS: ITS MORBID ANATOMY, ETIOLOGY, ETC. A Series of Clinical Lectures. In one 8vo. volume of 442 pages. Cloth, \$3.50.

**FOLSOM (C. F.).** AN ABSTRACT OF STATUTES OF U. S. ON CUSTODY OF THE INSANE. In one 8vo. vol. of 108 pages. Cloth, \$1.50. With *Clouston on Mental Diseases* (new edition, see page 6) \$5.00, net, for the two works.

**FORMULARY, POCKET,** see page 32.

**FOSTER (MICHAEL).** A TEXT-BOOK OF PHYSIOLOGY. Sixth and revised American from the sixth English edition. In one large octavo volume of 923 pp., with 257 illus. Cloth, \$4.50; leather, \$5.50.

Unquestionably the best book that can be placed in the student's hands, and as a work of reference for the busy physician it can scarcely be excelled.—*The Phila. Polyclinic.* This single volume contains all that will be necessary in a college course, and all that the physician will need as well.—*Dominion Med. Monthly.*

**FOTHERGILL (J. MILNER).** THE PRACTITIONER'S HANDBOOK OF TREATMENT. Third edition. In one handsome octavo volume of 664 pages. Cloth, \$3.75; leather, \$4.75.

**FOWNES (GEORGE).** A MANUAL OF ELEMENTARY CHEMISTRY (INORGANIC AND ORGANIC). Twelfth edition. Embodying WATTS' *Physical and Inorganic Chemistry*. In one royal 12mo. volume of 1061 pages, with 168 engravings, and 1 colored plate. Cloth, \$2.75; leather, \$3.25.

**FRANKLAND (E.) AND JAPP (F. R.).** INORGANIC CHEMISTRY. In one handsome octavo volume of 677 pages, with 51 engravings and 2 plates. Cloth, \$3.75; leather, \$4.75.

**FULLER (HENRY).** ON DISEASES OF THE LUNGS AND AIR PASSAGES. Their Pathology, Physical Diagnosis, Symptoms and Treatment. From second English edition. In one 8vo. volume of 475 ges. Cloth, \$3.50.



**FULLER (EUGENE).** DISORDERS OF THE SEXUAL ORGANS IN THE MALE. In one very handsome octavo volume of 258 pages, with 25 engravings and 8 full-page plates. Cloth, \$2.

It is an interesting work, and one which is timely and needed.—*Medical Fortnightly*.

The book is valuable and instructive and brings views of sound pathology and rational treatment to many cases of sexual disturbance whose treatment has been too often fruitless for good.—*Annals of Surgery*.

**GALLAUDET (BERN B.).** A POCKET TEXT-BOOK ON SURGERY. In one handsome 12mo. volume of about 400 pages, with many illustrations. *Shortly*. *Lea's Series of Pocket Text-books*, edited by BERN B. GALLAUDET, M. D. See page 17.

**GANT (FREDERICK JAMES).** THE STUDENT'S SURGERY. A Multum in Parvo. In one square octavo volume of 845 pages, with 159 engravings. Cloth, \$3.75.

**GAYLORD (HARVEY R.).** AN ATLAS OF PATHOLOGICAL ANATOMY. 325 pages, 70 engravings and 29 full-page heliotype plates in colors and black. *In Press*.

**GERRISH (FREDERIC H.).** A TEXT-BOOK OF ANATOMY. By American Authors. Edited by Frederic H. Gerrish, M. D. In one imp. octavo volume of 915 pages, with 950 illustrations in black and colors. Cloth, \$6.50; flexible waterproof, \$7; leather, \$7.50, *net*; half Morocco, \$8.00, *net*.

The illustrations far outnumber and exceed in size and in profusion of colors those in any previous work; and they can well claim to be the most successful series of anatomical pictures in the world.—*The American Practitioner and News*.

The chief merit in the book will be found in the descriptive text, which is accurate, concise, and gives the essentials of descriptive anatomy

with less waste of words and better emphasis of important points than any similar text-book with which we are familiar.—*The Boston Medical and Surgical Journal*.

We believe that this volume not only takes rank with all other works on anatomy, but in some respects is superior to any now available.—*The Chicago Medical Recorder*.

**GIBBES (HENEAGE).** PRACTICAL PATHOLOGY AND MORBID HISTOLOGY. Octavo, 314 pages, with 60 illustrations. Cloth, \$2.75.

**GRAY (HENRY).** ANATOMY, DESCRIPTIVE AND SURGICAL. New and thoroughly revised American edition, much enlarged in text, and in engravings in black and colors. In one imperial octavo volume of 1239 pages, with 772 large and elaborate engravings on wood. Price of edition with illustrations in colors: cloth, \$7; leather, \$8. Price of edition with illustrations in black: cloth, \$6; leather, \$7.

This is the best single volume upon Anatomy in the English language.—*University Medical Magazine*.

*Gray's Anatomy* should be the first work which a medical student should purchase, nor should he be without a copy throughout his professional career.—*Pittsburg Medical Review*.

*Gray's Anatomy* affords the student more satisfaction than any other treatise with which we are familiar.—*Buffalo Med. Journal*.

The most largely used anatomical text-book published in the English language.—*Annals of Surgery*.

Holds first place in the esteem of both teachers and students.—*The Brooklyn Medical Journal*.



**GOULD (A. PEARCE).** SURGICAL DIAGNOSIS. In one 12mo. vol. of 589 pages. Cloth, \$2. See *Student's Series of Manuals*, p. 27.

**GREEN (T. HENRY).** PATHOLOGY AND MORBID ANATOMY. New (9th) American from the ninth London edition. In one handsome octavo volume of 577 pages, with 339 engravings and 4 colored plates. Cloth, \$3.25, *net*.

A work that is the text-book of probably four-fifths of all the students of pathology in the United States and Great Britain.—*The American Practitioner and News*. The work is an essential to the practitioner—whether as surgeon or physician. It is the best of up-to-date text-books.—*Virginia Medical Monthly*.

**GREENE (WILLIAM H.).** A MANUAL OF MEDICAL CHEMISTRY. For the Use of Students. Based upon BOWMAN'S *Medical Chemistry*. In one 12mo. vol. of 310 pages, with 74 illus. Cloth, \$1.75.

**GROSS (SAMUEL D.).** A PRACTICAL TREATISE ON THE DISEASES, INJURIES AND MALFORMATIONS OF THE URINARY BLADDER, THE PROSTATE GLAND AND THE URETHRA. Third edition. Octavo, 574 pages, with 170 illustrations. Cloth, \$4.50.

**GRINDON (JOSEPH).** A POCKET TEXT-BOOK OF SKIN DISEASES. In one handsome 12mo. volume of 350 pages, with many illustrations. *Shortly*. *Lea's Series of Pocket Text-books*, edited by BERN B. GALLAUDET, M. D. See page 17.

**HABERSHON (S. O.).** ON THE DISEASES OF THE ABDOMEN. Second American from the third English edition. In one octavo volume of 554 pages, with 11 engravings. Cloth, \$3.50.

**HALL (WINFIELD S.).** TEXT-BOOK OF PHYSIOLOGY. Octavo of 672 pages, with 343 engravings, and 6 full page colored plates. Cloth, \$4.00; leather, \$5.00, *net*.

Truly a scientific treatment of the subject. The clearness with which physiological facts are demonstrated makes it of special value to the medical student. The science of physiology is one, the importance of which needs to be more strongly impressed upon students. A book which makes this so easily possible is to be highly commended.—*Western Medical Review*.

**HAMILTON (ALLAN McLANE).** NERVOUS DISEASES, THEIR DESCRIPTION AND TREATMENT. Second and revised edition. In one octavo volume of 598 pages, with 72 engravings. Cloth, \$4.

**HARDAWAY (W. A.).** MANUAL OF SKIN DISEASES. New (2d) edition. In one 12mo. volume of 560 pages, with 40 illustrations and 2 plates. Cloth, \$2.25, *net*.

The best of all the small books to recommend to students and practitioners. Probably no one of our dermatologists has had a wider everyday clinical experience. His great strength is in diagnosis, descriptions of lesions and especially in treatment.—*Indiana Medical Journal*.

**HARE (HOBART AMORY)** ON THE MEDICAL COMPLICATIONS AND SEQUELÆ OF TYPHOID FEVER. Octavo, 276 pages, 21 engravings and two full-page plates. Cloth, \$2.40, *net*.

A very valuable production. One of the very best products of Dr. Hare and one that every man can read with great profit.—*Cleveland Journal of Medicine*.

**HARE (HOBART AMORY).** PRACTICAL DIAGNOSIS. THE USE OF SYMPTOMS IN THE DIAGNOSIS OF DISEASE. Fourth edition. In one octavo volume of 623 pages, with 205 engravings and 14 full-page colored plates. Cloth, \$5.00, *net*; half Morocco, \$6.50, *net*.

It is unique in many respects, and the author has introduced radical changes which will be welcomed by all. Anyone who reads this book will become a more acute observer, will pay more attention to the simple yet indicative signs of disease, and

he will become a better diagnostician. This is a companion to *Practical Therapeutics*, by the same author, and it is difficult to conceive of any two works of greater practical utility.—*Medical Review*.

**HARE (HOBART AMORY).** A TEXT-BOOK OF PRACTICAL THERAPEUTICS, with Special Reference to the Application of Remedial Measures to Disease and their Employment upon a Rational Basis. With articles on various subjects by well-known specialists. Eighth and revised edition. In one octavo volume of 796 pages, with 37 engravings and 3 colored plates. Cloth, \$4.00, *net*; leather, \$5.00, *net*; half Morocco, \$5.50, *net*.

Its classifications are inimitable, and the readiness with which anything can be found is the most wonderful achievement of the art of indexing. This edition takes in all the latest discovered remedies.—*The St. Louis Clinique*.

The great value of the work lies in the fact that precise indications for administration are given. A complete index of diseases and remedies makes it an easy reference work. It has been arranged so that

it can be readily used in connection with Hare's *Practical Diagnosis*. For the needs of the student and general practitioner it has no equal.—*Medical Sentinel*.

The best planned therapeutic work of the century.—*American Practitioner and News*.

It is a book precisely adapted to the needs of the busy practitioner, who can rely upon finding exactly what he needs.—*The National Medical Review*.

**HARE'S SYSTEM OF PRACTICAL THERAPEUTICS.** In a series of contributions by eminent practitioners. New (2d) edition. *Just ready*. In three large octavo volumes containing 2593 pages, with 457 engravings and 26 full-page plates. Price per volume, cloth, \$5.00; leather, \$6.00; half morocco, \$7.00. Full prospectus free on application. *For sale by subscription only*.

The Hare's *System* of ten years ago will hardly be recognized in this new edition, so complete are the changes, so extended the dissertation and so complete the re-dress. The additions alone are sufficient to make a new volume. The choice of subjects is wide and the names of the authors are a sufficient guarantee of the character of the mode of treatment. The dominant feature of the work, one that the well-

known editor constantly presents, is the every day workability of treatments advocated. Here are no lengthy theoretical dissertations largely padded by quotations from European authors, but concise, practical rules that can be made to fit present-day needs. WHAT, WHY and HOW are the questions with reference to the use of drugs that the authors answer—particularly the HOW.—*Medical News*.

**HARRINGTON (CHARLES).** PRACTICAL HYGIENE. Handsome octavo, 721 pages, 105 engravings, 12 plates. *Just ready.* Net, \$1.25.

**HARTSHORNE (HENRY).** ESSENTIALS OF THE PRINCIPLES AND PRACTICE OF MEDICINE. Fifth edition. In one 12mo. volume, 669 pages, with 144 engravings. Cloth, \$2.75.

— A HANDBOOK OF ANATOMY AND PHYSIOLOGY. In one 12mo. volume of 310 pages, with 220 engravings. Cloth, \$1.75.

— A CONSPECTUS OF THE MEDICAL SCIENCES. Comprising Manuals of Anatomy, Physiology, Chemistry, Materia Medica, Practice of Medicine, Surgery and Obstetrics. Second edition. In one royal 12mo. vol. of 1028 pages, with 477 illus. Cloth, \$4.25; leather, \$5.

**HAYDEN (JAMES R.).** A MANUAL OF VENEREAL DISEASES. Second edition. In one 12mo. volume of 304 pages, with 54 engravings. Cloth, \$1.50, *net*.

It is practical, concise, definite and of sufficient fulness to be satisfactory.— <i>Chicago Clinical Review.</i>	It is well written, up to date, and will be found very useful.— <i>International Medical Magazine.</i>
---	--

**HAYEM (GEORGES) AND HARE (H. A.).** PHYSICAL AND NATURAL THERAPEUTICS. The Remedial Use of Heat, Electricity, Modifications of Atmospheric Pressure, Climates and Mineral Waters. Edited by Prof. H. A. HARE, M. D. In one octavo volume of 414 pages, with 113 engravings. Cloth, \$3.

**HERMAN (G. ERNEST).** FIRST LINES IN MIDWIFERY. In one 12mo. vol. of 198 pages, with 80 engravings. Cloth, \$1.25. See *Student's Series of Manuals*, page 27.

**HERMANN (L.).** EXPERIMENTAL PHARMACOLOGY. A Handbook of the Methods for Determining the Physiological Actions of Drugs. Translated by ROBERT MEADE SMITH, M. D. In one 12mo. volume of 199 pages, with 32 engravings. Cloth, \$1.50.

**HERRICK (JAMES B.).** A HANDBOOK OF DIAGNOSIS. In one handsome 12mo. volume of 429 pages, with 80 engravings and 2 colored plates. Cloth, \$2.50.

We commend the book not only to the undergraduate, but also to the physician who desires a ready means of refreshing his knowledge of diagnosis in the exigencies of professional life.— <i>Memphis Medical Monthly.</i>	Excellentlly arranged, practical, concise, up-to-date, and eminently well fitted for the use of the practitioner as well as of the student.— <i>Chicago Med. Recorder.</i>
--	--

**HILL (BERKELEY).** SYPHILIS AND LOCAL CONTAGIOUS DISORDERS. In one 8vo. volume of 479 pages. Cloth, \$3.25.

**HILLIER (THOMAS).** A HANDBOOK OF SKIN DISEASES. Second edition. In one royal 12mo. volume of 353 pages, with two plates. Cloth, \$2.25.

**HIRST (BARTON C.) AND PIERSOL (GEORGE A.).** HUMAN MONSTROSITIES. Magnificent folio, containing 220 pages of text and illustrated with 123 engravings and 39 large photographic plates from nature. In four parts, price each, \$5. *Limited edition. For sale by subscription only.*

**HOBLYN (RICHARD D.).** A DICTIONARY OF THE TERMS USED IN MEDICINE AND THE COLLATERAL SCIENCES. New (13th) edition. In one 12mo. volume of 845 pages. Cloth, \$3.00, *net*.

**HODGE (HUGH L.).** ON DISEASES PECULIAR TO WOMEN, INCLUDING DISPLACEMENTS OF THE UTERUS. Second and revised edition. In one 8vo. vol. of 519 pp., with illus. Cloth, \$4.50.

**HOFFMANN (FREDERICK) AND POWER (FREDERICK B.).** A MANUAL OF CHEMICAL ANALYSIS, as Applied to the Examination of Medicinal Chemicals and their Preparations. Third edition, entirely rewritten and much enlarged. In one handsome octavo volume of 621 pages, with 179 engravings. Cloth, \$4.25.

**HOLMES (TIMOTHY).** A TREATISE ON SURGERY. Its Principles and Practice. A new American from the fifth English edition. Edited by T. PICKERING PICK, F.R.C.S. In one handsome octavo volume of 1008 pages, with 428 engravings. Cloth, \$6; leather, \$7.

— A SYSTEM OF SURGERY. With notes and additions by various American authors. Edited by JOHN H. PACKARD, M.D. In three very handsome 8vo. volumes containing 3137 double-columned pages, with 979 engravings and 13 lithographic plates. Per volume, cloth, \$6; leather, \$7; half Russia, \$7.50. *For sale by subscription only.*

**HORNER (WILLIAM E.).** SPECIAL ANATOMY AND HISTOLOGY. Eighth edition, revised and modified. In two large 8vo. volumes of 1007 pages, containing 320 engravings. Cloth, \$6.

**HUDSON (A.).** LECTURES ON THE STUDY OF FEVER. In one octavo volume of 308 pages. Cloth, \$2.50.

**HUNTINGTON (GEORGE S.).** A TREATISE ON ABDOMINAL ANATOMY. Imperial octavo, with 250 pages of text and 250 full-page plates. *Shortly.*

**HYDE (JAMES NEVINS).** A PRACTICAL TREATISE ON DISEASES OF THE SKIN. New (6th) edition, thoroughly revised. Octavo, 832 pages, with 107 engravings and 27 full-page plates, 9 of which are colored. *Just ready.* Cloth, \$4.50, *net*; leather, \$5.50, *net*; half Morocco, \$6.00, *net*.

This edition has been carefully revised, and every real advance has been recognized. The work answers the needs of the general practitioner, the specialist, and the student.—*The Ohio Med. Jour.*

A treatise of exceptional merit characterized by conscientious care and scientific accuracy.—*Buffalo Med. Journal.*

A complete exposition of our knowledge of cutaneous medicine as it exists to-day. The teaching in-

culcated throughout is sound as well as practical.—*The American Journal of the Medical Sciences.*

It is the best one-volume work that we know.—*Virginia Medical Semi-Monthly.*

A full and thoroughly modern text-book on dermatology.—*The Pittsburg Medical Review.*

The most practical handbook on dermatology with which we are acquainted.—*Chicago Medical Recorder.*

**JACKSON (GEORGE THOMAS).** THE READY-REFERENCE HANDBOOK OF DISEASES OF THE SKIN. Third edition. In one 12mo. volume of 637 pages, with 75 illustrations and a colored plate. Cloth, \$2.50, *net*.

As a student's manual, it may be considered beyond criticism. The book is singularly full.—*St. Louis Medical and Surgical Journal.*

Without doubt forms one of the best guides for the beginner in dermatology that is to be found in the English language.—*Medicine.*

**JAMIESON (W. ALLAN).** DISEASES OF THE SKIN. Third edition. In one octavo volume of 656 pages, with 1 engraving and 9 double-page chromo-lithographic plates. Cloth, \$6.

**JEWETT (CHARLES).** ESSENTIALS OF OBSTETRICS. In one 12mo. volume of 356 pages, with 80 engravings and 3 colored plates. Cloth, \$2.25.

An exceedingly useful manual for student and practitioner. The author has succeeded unusually well in condensing the text and in arrang-

ing it in attractive and easily tangible form. The book is well illustrated throughout.—*Nashville Jour. of Medicine and Surgery.*

— THE PRACTICE OF OBSTETRICS. By American Authors. One large octavo volume of 763 pages, with 441 engravings in black and colors, and 22 full-page colored plates. Cloth, \$5.00, *net*; leather, \$6.00, *net*; half Morocco, \$6.50, *net*.

A clear and practical treatise upon obstetrics by well-known teachers of the subject. A special feature of this work would seem to be the excellent illustrations with which

the book abounds. The work is sure to be popular with medical students, as well as being of extreme value to the practitioner.—*The Medical Age.*

**JONES (C. HANDFIELD).** CLINICAL OBSERVATIONS ON FUNCTIONAL NERVOUS DISORDERS. Second American edition. In one octavo volume of 340 pages. Cloth, \$3.25.



**JULER (HENRY).** A HANDBOOK OF OPHTHALMIC SCIENCE AND PRACTICE. Second edition. In one octavo volume of 549 pages, with 201 engravings, 17 chromo-lithographic plates, test-types of Jaeger and Snellen, and Holmgren's Color-Blindness Test. Cloth, \$5.50; leather, \$6.50.

The volume is particularly rich in color blindness, etc. The sections matter of practical value, such as devoted to treatment are singularly directions for diagnosing, use of full and concise.—*Medical Age*. instruments, testing for glasses, for

**KING (A. F. A.).** A MANUAL OF OBSTETRICS. Eighth edition. In one 12mo. volume of 612 pages, with 264 illustrations. Cloth, \$2.50, *net*.

From first to finish it is thoroughly cyclopedias. The well-arranged practical, concise in expression, well index renders the book useful to illustrated, and includes a statement the practitioner who is in haste to of nearly every fact of importance refresh his memory.—*Virginia Medical Semi-Monthly*. discussed in obstetric treatises or

**KIRK (EDWARD C.).** OPERATIVE DENTISTRY. New (2d) edition. Handsome octavo of 857 pages, with 897 illustrations. See *American Text-Books of Dentistry*, page 2.

We have only the highest praise tempted. We can heartily recom- for this valuable work. It is replete mend it to the profession.—*The Ohio Dental Journal*. in every particular, and surpasses anything of the kind heretofore at-

**KLEIN (E.).** ELEMENTS OF HISTOLOGY. New (5th) edition. In one 12mo. volume of 506 pages, with 296 engravings. Cloth, \$2.00, *net*. See *Student's Series of Manuals*, page 27.

It is the most complete and con- This work deservedly occupies a cise work of the kind that has yet first place as a text-book on his- emanated from the press.—*The Med- tology*.—*Canadian Practitioner*. ical Age.

**LANDIS (HENRY G.).** THE MANAGEMENT OF LABOR. In one handsome 12mo. volume of 329 pages, with 28 illus. Cloth, \$1.75.

**LAURENCE (J. Z.) AND MOON (ROBERT C.).** A HANDY-BOOK OF OPHTHALMIC SURGERY. Second edition. In one octavo volume of 227 pages, with 66 engravings. Cloth, \$2.75.

**LEA'S SERIES OF POCKET TEXT-BOOKS**, edited by BERN B. GALLAUDET, M. D. Covering the entire field of Medicine in a series of 16 very handsome 12mo. volumes of 350-450 pages each, profusely illustrated. Compendious, clear, trustworthy and modern. The following volumes constitute the series.

COATES' Bacteriology. COLLINS' Anatomy. COLLINS and ROCKWELL'S Physiology. MARTIN and ROCKWELL'S Chemistry and Physics. NICHOLS and VALE'S Histology and Pathology. SCHLEIF'S Materia Medica, Therapeutics, Medical Latin, etc. MALSBARY'S Practice of Medicine. COLLINS' Diagnosis. POTTS' Nervous and Mental Diseases. GALLAUDET'S Surgery. GRINDON'S Dermatology. BALLENGER and WIPPERN'S Diseases of the Eye, Ear, Throat and Nose. EVANS' Obstetrics. CROCKETT'S Gynecology. TUTTLE'S Diseases of Children.

For separate notices see under various authors' names.



**LEA (HENRY C.).** A HISTORY OF AURICULAR CONFESSION AND INDULGENCES IN THE LATIN CHURCH. In three octavo volumes of about 500 pages each. Per volume, cloth, \$3.00.

—— CHAPTERS FROM THE RELIGIOUS HISTORY OF SPAIN; CENSORSHIP OF THE PRESS; MYSTICS AND ILLUMINATI—THE ENDEMONIADAS; EL SANTO NIÑO DE LA GUARDIA; BRIANDA DE BARDAXI. 12mo., 522 pages. Cloth, \$2.50.

—— THE MORISCOS OF SPAIN, THEIR CONVERSION AND EXPULSION. In one royal 12mo. volume of 425 pages. *Just ready.* Cloth, \$2.25, *net.*

—— SUPERSTITION AND FORCE; ESSAYS ON THE WAGER OF LAW, THE WAGER OF BATTLE, THE ORDEAL AND TORTURE. Fourth edition, thoroughly revised. In one handsome royal 12mo. volume of 629 pages. Cloth, \$2.75.

—— STUDIES IN CHURCH HISTORY. The Rise of the Temporal Power—Benefit of Clergy—Excommunication. New edition. In one handsome 12mo. volume of 605 pages. Cloth, \$2.50.

—— AN HISTORICAL SKETCH OF SACERDOTAL CELIBACY IN THE CHRISTIAN CHURCH. Second edition. In one handsome octavo volume of 685 pages. Cloth, \$4.50.

**LOOMIS (ALFRED L.) AND THOMPSON (W. GILMAN, EDITORS).** A SYSTEM OF PRACTICAL MEDICINE. In Contributions by Various American Authors. In four very handsome octavo volumes of about 900 pages each, fully illustrated in in black and colors. *Complete work now ready.* Per volume, cloth, \$5; leather, \$6; half Morocco, \$7. *For sale by subscription only.* Full prospectus free on application to the Publishers. See *American System of Practical Medicine*, page 2.

**LYMAN (HENRY M.).** THE PRACTICE OF MEDICINE. In one very handsome octavo volume of 925 pages, with 170 engravings. Cloth, \$4.75; leather, \$5.75.

Complete, concise, fully abreast of the times and needed by all students and practitioners.—*Univ. Med. Mag.* | An exceedingly valuable text-book. Practical, systematic, and well balanced.—*Chicago Med. Recorder.*

**LYONS (ROBERT D.).** A TREATISE ON FEVER. In one octavo volume of 362 pages. Cloth, \$2.25.

**MACKENZIE (JOHN NOLAND).** ON THE NOSE AND THROAT. Handsome octavo, about 600 pages, richly illustrated. *Preparing.*

**MAISCH (JOHN M.).** A MANUAL OF ORGANIC MATERIA MEDICA. Seventh edition, thoroughly revised by H. C. C. MAISCH, Ph. G., Ph. D. In one very handsome 12mo. volume of 512 pages, with 285 engravings. Cloth, \$2.50, *net*.

Used as text-book in every college of pharmacy in the United States and recommended in medical colleges.—*American Therapist*.

Noted on both sides of the Atlantic and esteemed as much in Germany as

in America. The work has no equal.—*Dominion Med. Monthly*.

The best handbook upon pharmacognosy of any published in this country.—*Boston Med. & Sur. Jour.*

**MALSARY (GEORGE E.).** A POCKET TEXT-BOOK OF THEORY AND PRACTICE OF MEDICINE. In one handsome 12mo. volume of 405 pages, with 45 illustrations. Cloth, \$1.75, *net*; flexible red leather, \$2.25, *net*. *Lea's Series of Pocket Text-books*, edited by BERN B. GALLAUDET, M. D. See page 17.

Will readily commend itself to students and busy practitioners, bringing forward as it does the most recent advances in medicine with the best of that which is old. It

deals briefly and systematically with each disease, as to its history, etiology, symptomatology, diagnosis, prognosis and treatment.—*Medical Review of Reviews*.

**MANUALS.** See *Student's Quiz Series*, page 27, *Student's Series of Manuals*, page 27, and *Series of Clinical Manuals*, page 25.

**MARSH (HOWARD).** DISEASES OF THE JOINTS. In one 12mo. volume of 463 pages, with 64 engravings and a colored plate. Cloth, \$2. See *Series of Clinical Manuals*, page 25.

**MARTIN (EDWARD).** A MANUAL OF SURGICAL DIAGNOSIS. In one 12mo. volume of about 400 pp., fully illustrated. *Preparing*.

**MARTIN (WALTON) AND ROCKWELL (WM. H.).** A POCKET TEXT-BOOK OF CHEMISTRY AND PHYSICS. In one handsome 12mo. volume of 366 pages, with 137 illustrations. Cloth, \$1.50, *net*; limp leather, \$2.00, *net*. *Lea's Series of Pocket Text-Books*, edited by BERN B. GALLAUDET, M. D. See page 17.

Contains everything of the sciences of chemistry and physics necessary for the medical student and practitioner. The work accu-

ately reflects both sciences in their present development. The arrangement of the matter is excellent.—*The Medical and Surgical monitor*.

**MAY (C. H.).** MANUAL OF THE DISEASES OF WOMEN. For the use of Students and Practitioners. Second edition, revised by L. S. RAU, M. D. In one 12mo. volume of 360 pages, with 31 engravings. Cloth, \$1.75.

**MEDICAL NEWS POCKET FORMULARY**, see page 32.

**MITCHELL (S. WEIR).** CLINICAL LESSONS ON NERVOUS DISEASES. In one 12mo. volume of 299 pages, with 19 engravings and 2 colored plates. Cloth, \$2.50.

The book treats of hysteria, recurrent melancholia, disorders of sleep, choreic movements, false sensations of cold, ataxia, hemiplegic pain, treatment of sciatica, erythromelalgia, reflex ocularneurosis, hysteric contractions, rotary movements in the feeble minded, etc. Few can speak with more authority than the author.—*The Journal of the American Medical Association*.

**MITCHELL (JOHN K.).** REMOTE CONSEQUENCES OF INJURIES OF NERVES AND THEIR TREATMENT. In one handsome 12mo. volume of 239 pages, with 12 illustrations. Cloth, \$1.75.

**MORRIS (MALCOLM).** DISEASES OF THE SKIN. Second edition. In one 12mo. volume of 601 pages, with 10 chromo-lithographic plates and 26 engravings. Cloth, \$3.25, *net*.

The work is essentially clinical and practical in its scope and is characterized throughout by clearness and simplicity of style and strong common sense. It is alike suitable for the student, physician and specialist.—*Buffalo Medical Journal*.

**MÜLLER (J.).** PRINCIPLES OF PHYSICS AND METEOROLOGY. In one large 8vo. vol. of 623 pages, with 538 cuts. Cloth, \$4.50.

**MUSSER (JOHN H.).** A PRACTICAL TREATISE ON MEDICAL DIAGNOSIS, for Students and Physicians. New (4th) edition, thoroughly revised. In one octavo volume of 1104 pages, with 250 engravings and 49 full-page colored plates. Cloth, \$6.00, *net*; leather, \$7.00, *net*; half Morocco, \$7.50, *net*.

We have no work of equal value in English.—*University Medical Magazine*.

From its pages may be made the diagnosis of every malady that afflicts the human body, including those which in general are dealt with only by the specialist.—*North-western Lancet*.

It so thoroughly meets the precise demands incident to modern research that it has been adopted as the leading text-book by the medical colleges of this country.—*North American Practitioner*.

The best of its kind, invaluable to the student, general practitioner and teacher.—*Montreal Medical Journal*.

**NATIONAL DISPENSATORY.** See *Stillé, Maisch & Caspari*, p. 27.

**NATIONAL FORMULARY.** See *Stillé, Maisch & Caspari's National Dispensatory*, page 27.

**NATIONAL MEDICAL DICTIONARY.** See *Billings*, page 4.

**NETTLESHIP (E.). DISEASES OF THE EYE.** New 6th American from sixth English edition, thoroughly revised. In one 12mo. volume of 562 pages, with 192 engravings, and 5 colored plates, test-types, formulæ and color-blindness test. Cloth, \$2.25, *net*.

By far the best student's text-book on the subject of ophthalmology.—*The Clinical Review*.

This work for compactness, practicality and clearness has no superior in the English language.—*Journal of Medicine and Science*.

The present edition is the result of revision both in England and America, and therefore contains the latest and best ophthalmological ideas of both continents.—*The Physician and Surgeon*.

**NICHOLS (JOHN B.) AND VALE (F. P.). A POCKET TEXT-BOOK OF HISTOLOGY AND PATHOLOGY.** In one handsome 12mo. volume of 452 pages, with 213 illustrations. Cloth, \$1.75, *net*; flexible red leather, \$2.25, *net*.

*Lea's Series of Pocket Text-books*, edited by BERN B. GALLAUDET, M. D. See page 17.

So systematically arranged that it is, in the highest degree, interesting. Thoroughly up to date. The book is an exceptionally good one. We

can safely and conscientiously recommend it to both students and practitioners.—*The St. Louis Medical and Surgical Journal*.

**NORRIS (WM. F.) AND OLIVER (CHAS. A.). TEXT-BOOK OF OPHTHALMOLOGY.** In one octavo volume of 641 pages, with 357 engravings and 5 colored plates. Cloth, \$5; leather, \$6.

It is practical in its teachings. We unreservedly endorse it as the best, the safest and the most comprehensive volume upon the subject that

has ever been offered to the American medical public.—*Annals of Ophthalmology and Otology*.

**OWEN (EDMUND). SURGICAL DISEASES OF CHILDREN.** In one 12mo. volume of 525 pages, with 85 engravings and 4 colored plates. Cloth, \$2. See *Series of Clinical Manuals*, page 25.

**PARK (ROSWELL). A TREATISE ON SURGERY BY AMERICAN AUTHORS.** Condensed edition. In one royal octavo volume of 1261 pages, with 625 engravings and 37 full-page plates. Cloth, \$6.00, *net*; leather, \$7.00, *net*.

The work is fresh, clear and practical, covering the ground thoroughly yet briefly, and well arranged for rapid reference, so that it will be of special value to the student and busy practitioner. The pathology is broad, clear and scientific, while the suggestions upon treatment are

clear-cut, thoroughly modern and admirably resourceful.—*Johns Hopkins Hospital Bulletin*.

The latest and best work written upon the science and art of surgery. *Columbus Medical Journal*.

It is thoroughly practical and yet thoroughly scientific.—*Med. News*.

**PARK (WILLIAM H.).** BACTERIOLOGY IN MEDICINE AND SURGERY. 12mo., 688 pages, with 87 illustrations in black and colors, and 2 plates. Cloth, \$3.00 *net*.

This book fills a very distinct gap. None of the text-books in our language take up the subject of bacteriology so thoroughly and so soundly as does this from the point of view of the hygienist and public health officer. The work is correct and very well up to date.—*The Montreal Medical Journal*.

**PARRY (JOHN S.).** EXTRA-UTERINE PREGNANCY, ITS CLINICAL HISTORY, DIAGNOSIS, PROGNOSIS AND TREATMENT. In one octavo volume of 272 pages. Cloth, \$2.50.

**PARVIN (THEOPHILUS).** THE SCIENCE AND ART OF OBSTETRICS. Third edition. In one handsome octavo volume of 677 pages, with 267 engravings and 2 colored plates. Cloth, \$4.25; leather, \$5.25.

Parvin's work is practical, concise and comprehensive. We commend it as first of its class in the English language.—*Medical Fortnightly*.

**PEPPER'S SYSTEM OF MEDICINE.** See page 3.

**PEPPER (A. J.).** FORENSIC MEDICINE. *In press*. See *Student's Series of Manuals*, page 27.

—— SURGICAL PATHOLOGY. In one 12mo. volume of 511 pages, with 81 engravings. Cloth, \$2. See *Student's Series of Manuals*, p. 27.

**PICK (T. PICKERING).** FRACTURES AND DISLOCATIONS. In one 12mo. volume of 530 pages, with 93 engravings. Cloth, \$2. See *Series of Clinical Manuals*, page 25.

**PLAYFAIR (W. S.).** A TREATISE ON THE SCIENCE AND PRACTICE OF MIDWIFERY. Seventh American from the ninth English edition. In one octavo volume of 700 pages, with 207 engravings and 7 plates. Cloth, \$3.75 *net*; leather, \$4.75, *net*.

An epitome of the science and practice of midwifery, which embodies all recent advances. — *The Medical Fortnightly*. A safe guide to both student and obstetrician. It holds a place among the ablest English-speaking authorities on the obstetric art.—*Buffalo Medical and Surgical Journal*.

This work must occupy a foremost place in obstetric medicine as

—— THE SYSTEMATIC TREATMENT OF NERVE PROSTRATION AND HYSTERIA. In one 12mo. volume of 97 pages. Cloth, \$1.

**POCKET FORMULARY.** see page 32.

**POCKET TEXT-BOOKS,** see page 18.

**POLITZER (ADAM).** A TEXT-BOOK OF THE DISEASES OF THE EAR AND ADJACENT ORGANS. Second American from the third German edition. Translated by OSCAR DODD, M. D., and edited by SIR WILLIAM DALBY, F. R. C. S. In one octavo volume of 748 pages, with 330 original engravings.

**POTTS (CHARLES S.).** A POCKET TEXT-BOOK OF NERVOUS AND MENTAL DISEASES. In one handsome 12mo. volume of 445 pages, with 88 engravings. Cloth, \$1.75, *net*; limp leather, \$2.25, *net*. *Lea's Series of Pocket Text-books*, edited by BERN B. GALLAUDET, M. D. See page 17.

Dr. Potts has succeeded in depicting the main facts in a manner that will be appreciated by students and general practitioners. The gist of the numerous discoveries in every branch of neurology is clearly presented. The book is a reliable guide. —*The Medical Bulletin*.

**PROGRESSIVE MEDICINE,** see page 32.

**PURDY (CHARLES W.).** BRIGHT'S DISEASE AND ALLIED AFFECTIONS OF THE KIDNEY. In one octavo volume of 288 pages, with 18 engravings. Cloth, \$2.

**PYE-SMITH (PHILIP H.).** DISEASES OF THE SKIN. In one 12mo. vol. of 407 pp., with 28 illus., 18 of which are colored. Cloth, \$2.

**QUIZ SERIES.** See *Student's Quiz Series*, page 27.

**RALFE (CHARLES H.).** CLINICAL CHEMISTRY. In one 12mo. volume of 314 pages, with 16 engravings. Cloth, \$1.50. See *Student's Series of Manuals*, page 27.

**RAMSBOTHAM (FRANCIS H.).** THE PRINCIPLES AND PRACTICE OF OBSTETRIC MEDICINE AND SURGERY. In one imperial octavo volume of 640 pages, with 64 plates and numerous engravings in the text. Strongly bound in leather, \$7.

**REMSEN (IRA).** THE PRINCIPLES OF THEORETICAL CHEMISTRY. Fifth edition, thoroughly revised. In one 12mo. volume of 326 pages. Cloth, \$2.

A clear and concise explanation of a difficult subject. We cordially recommend it.—*The London Lancet*.

The book is equally adapted to the student of chemistry or the practitioner who desires to broaden his theoretical knowledge of chemistry. —*New Orleans Med. and Surg. Jour.*



**RICHARDSON (BENJAMIN WARD).** PREVENTIVE MEDICINE. In one octavo volume of 729 pages. Cloth, \$4; leather, \$5.

**ROBERTS (JOHN B.).** THE PRINCIPLES AND PRACTICE OF MODERN SURGERY. New (2d) edition. In one octavo volume of 838 pages with 473 engravings and 8 plates. Cloth, \$4 25, *net*; leather, \$5.25, *net*.

A clear, concise, comprehensive and practical presentation of the most modern surgery. The student or practitioner will not find a more satisfactory or valuable single volume work on this subject.—*Pacific Medical Journal*.

**ROBERTS (SIR WILLIAM).** A PRACTICAL TREATISE ON URINARY AND RENAL DISEASES, INCLUDING URINARY DEPOSITS. Fourth American from the fourth London edition. In one very handsome 8vo. vol. of 609 pp., with 81 illus. Cloth, \$3.50.

**ROSS (JAMES).** A HANDBOOK OF THE DISEASES OF THE NERVOUS SYSTEM. In one handsome octavo volume of 726 pages, with 184 engravings. Cloth, \$4.50; leather, \$5.50.

**SCHAFER (EDWARD A.).** THE ESSENTIALS OF HISTOLOGY, DESCRIPTIVE AND PRACTICAL. For the use of Students. Fifth edition. In one handsome octavo volume of 359 pages, with 392 illustrations. Cloth, \$3.00, *net*.

Nowhere else will the same very moderate outlay secure as thoroughly useful and interesting an atlas of structural anatomy.—*The American Journal of the Medical Sciences*.

The most satisfactory elementary text-book of histology in the English language.—*The Boston Med. and Sur. Jour.*

—A COURSE OF PRACTICAL HISTOLOGY. Second edition. In one 12mo. volume of 307 pages, with 59 engravings. Cloth, \$2.25.

**SCHLEIF (WILLIAM).** MATERIA MEDICA, THERAPEUTICS, PRESCRIPTION WRITING, MEDICAL LATIN, ETC. 12mo., 352 pages. Cloth, \$1.50, *net*; flexible red leather, \$2.00, *net*. *Lea's Series of Pocket Text-books*. Edited by BERN B. GALLAUDET, M. D. See page 17.

We commend the book for it contains in a concise, definite, and assimilable form the essential knowledge required in the most complete college courses on Materia Medica and Therapeutics.—*The National Medical Review*.

**SCHOFIELD (ALFRED T.).** ELEMENTARY PHYSIOLOGY FOR STUDENTS. In one 12mo. volume of 380 pages, with 227 engravings and 2 colored plates. Cloth, \$2.

**SENN (NICHOLAS).** SURGICAL BACTERIOLOGY. Second edition. In one octavo volume of 268 pages, with 13 plates, 10 of which are colored, and 9 engravings. Cloth, \$2.

**SERIES OF CLINICAL MANUALS.** A Series of Authoritative Monographs on Important Clinical Subjects, in 12mo. volumes of about 550 pages, well illustrated. The following volumes are now ready: YEO on Food in Health and Disease, second edition, \$2.50; CARTER and FROST's Ophthalmic Surgery, \$2.25; MARSH on Diseases of the Joints, \$2; OWEN on Surgical Diseases of Children, \$2; PICK on Fractures and Dislocations, \$2.

For separate notices, see under various authors' names.

**SERIES OF STUDENT'S MANUALS.** See page 27.

**SIMON (CHARLES E.).** A TEXT-BOOK ON PHYSIOLOGICAL CHEMISTRY. Octavo of about 450 pages, amply illustrated. *In press.*

**SIMON (CHARLES E.).** CLINICAL DIAGNOSIS, BY MICROSCOPICAL AND CHEMICAL METHODS. New (3d) edition. In one very handsome octavo volume of 563 pages, with 138 engravings and 18 full-page colored plates. Cloth, \$3.50, *net*.

This book thoroughly deserves its success. It is a very complete, authentic and useful manual of the microscopical and chemical methods which are employed in diagnosis. Very excellent colored plates illustrate this work.—*New York Medical Journal.*

In all respects entirely up to date. —*Medical Record.*

The chapter on examination of the urine is the most complete and advanced that we know of in the English language.—*Canadian Practitioner.*

**SIMON (W.).** MANUAL OF CHEMISTRY. A Guide to Lectures and Laboratory Work for Beginners in Chemistry. A Text-book specially adapted for Students of Pharmacy and Medicine. Sixth edition. In one 8vo. volume of 536 pages, with 46 engravings and 8 plates showing colors of 64 tests. Cloth, \$3.00, *net*.

It is difficult to see how a better book could be constructed. No man who devotes himself to the practice of medicine need know more about chemistry than is contained between the covers of this book.—*The Northwestern Lancet.*

Its statements are all clear and its teachings are practical.—*Virginia Med. Monthly.*

**SLADE (D. D.).** DIPHTHERIA; ITS NATURE AND TREATMENT. Second edition. In one royal 12mo. vol., 158 pp. Cloth, \$1.25.

**SMITH (EDWARD).** CONSUMPTION; ITS EARLY AND REMEDIABLE STAGES. In one 8vo. volume of 253 pp. Cloth, \$2.25.

**SMITH (J. LEWIS).** A TREATISE ON THE DISEASES OF INFANCY AND CHILDHOOD. Eighth edition, thoroughly revised and rewritten and much enlarged. In one large 8vo. volume of 983 pages, with 273 engravings and 4 full-page plates. Cloth, \$4.50; leather, \$5.50.

A safe guide for students and physicians.—*The Am. Jour. of Obstetrics.*  
For years the leading text-book on children's diseases in America.—*Chicago Medical Recorder.*

The most complete and satisfactory text-book with which we are acquainted.—*American Gynecological and Obstetrical Journal.*

**SMITH (STEPHEN).** OPERATIVE SURGERY. Second and thoroughly revised edition. In one octavo volume of 892 pages, with 1005 engravings. Cloth, \$4; leather, \$5.

One of the most satisfactory works on modern operative surgery yet published. The book is a compen-

dium for the modern surgeon.—*Boston Medical and Surgical Journal.*

**SOLLY (S. EDWIN).** A HANDBOOK OF MEDICAL CLIMATOLOGY. In one handsome octavo volume of 462 pages, with engravings and 11 full-page plates, 5 of which are in colors. Cloth, \$4.00.

Every practitioner of medicine should possess himself of a copy and study it, and we are sure he will never regret it.—*St. Louis Medical and Surgical Journal.*

A clear and lucid summary of what is known of climate in relation to its influence upon human beings.—*The Therapeutic Gazette.*

**STILLÉ (ALFRED).** CHOLERA; ITS ORIGIN, HISTORY, CAUSATION, SYMPTOMS, LESIONS, PREVENTION AND TREATMENT. In one 12mo. volume of 163 pages, with a chart showing routes of previous epidemics. Cloth, \$1.25.

— THERAPEUTICS AND MATERIA MEDICA. Fourth and revised edition. In two octavo volumes, containing 1936 pages. Cloth, \$10; leather, \$12.

**STILLÉ (ALFRED), MAISCH (JOHN M.) AND CASPARI (CHAS. JR.).** THE NATIONAL DISPENSATORY: Containing the Natural History, Chemistry, Pharmacy, Actions and Uses of Medicines, including those recognized in the latest Pharmacopœias of the United States, Great Britain and Germany, with numerous references to the French Codex. Fifth edition, revised and enlarged, including the new U. S. Pharmacopœia, Seventh Decennial Revision. With Supplement containing the new edition of the National Formulary. In one magnificent imperial octavo volume of about 2025 pages, with 320 engravings. Cloth, \$7.25; leather, \$8. With ready reference Thumb-letter Index. Cloth, \$7.75; leather, \$8.50.

**STIMSON (LEWIS A.). A MANUAL OF OPERATIVE SURGERY.**

New (4th) edition. In one royal 12mo. volume of 581 pages, with 293 engravings. Cloth, \$3.00, *net*. *Just ready.*

A useful and practical guide for all students and practitioners.—*Am. Journal of the Medical Sciences.* The book is worth the price for the illustrations alone.—*Ohio Medical Journal.*

**STIMSON (LEWIS A.). A TREATISE ON FRACTURES AND**

**DISLOCATIONS.** New (3d) edition. In one handsome octavo volume of 842 pages, with 336 engravings and 32 plates. Cloth, \$5.00, *net*; leather, \$6.00, *net*; half Morocco, \$6.50, *net*.

Præeminently the authoritative text-book upon the subject. The vast experience of the author gives to his conclusions an unimpeachable value. The work is profusely illustrated. It will be found indispensable to the student and the practitioner alike.—*The Medical Age.* The work is the best one in English to-day.—*St. Louis Medical and Surgical Journal.*

**STUDENT'S QUIZ SERIES.** Thirteen volumes, convenient, authoritative, well illustrated, handsomely bound in cloth. 1. Anatomy (double number); 2. Physiology; 3. Chemistry and Physics; 4. Histology, Pathology, and Bacteriology; 5. Materia Medica and Therapeutics; 6. Practice of Medicine; 7. Surgery (double number); 8. Genito-Urinary and Venereal Diseases; 9. Diseases of the Skin; 10. Diseases of the Eye, Ear, Throat and Nose; 11. Obstetrics; 12. Gynecology; 13. Diseases of Children. Price, \$1 each, except Nos. 1 and 7, *Anatomy* and *Surgery*, which being double numbers are priced at \$1.75 each. Full specimen circular on application to publishers.

**STUDENT'S SERIES OF MANUALS.** 12mos. of from 300–540 pages, profusely illustrated, and bound in red limp cloth. BRUCE'S *Materia Medica and Therapeutics* (sixth edition), \$1.50, *net*. GOULD'S *Surgical Diagnosis*, \$2; KLEIN'S *Elements of Histology* (5th edition), \$2.00, *net*; PEPPER'S *Surgical Pathology*, \$2; TREVES' *Surgical Applied Anatomy*; RALFE'S *Clinical Chemistry*, \$1.50; and CLARKE and LOCKWOOD'S *Dissector's Manual*, \$1.50.

For separate notices, see under various author's names.

**STURGES (OCTAVIUS). AN INTRODUCTION TO THE STUDY OF CLINICAL MEDICINE.** In one 12mo. volume. Cloth, \$1.25.

**SUTTON (JOHN BLAND). SURGICAL DISEASES OF THE OVARIES AND FALLOPIAN TUBES.** Including Abdominal Pregnancy. In one 12mo. volume of 513 pages, with 119 engravings and 5 colored plates. Cloth, \$3.

**TAIT (LAWSON). DISEASES OF WOMEN AND ABDOMINAL SURGERY.** Vol. I. contains 546 pages and 3 plates. Cloth, \$3.

**TANNER (THOMAS HAWKES)** ON THE SIGNS AND DISEASES OF PREGNANCY. From the second English edition. In one octavo volume of 490 pages, with 4 colored plates and 16 engravings. Cloth, \$4.25.

**TAYLOR (ALFRED S.).** MEDICAL JURISPRUDENCE. New American from the twelfth English edition, specially revised by CLARK BELL, ESQ., of the N. Y. Bar. In one 8vo. vol. of 831 pages, with 54 engravings and 8 full-page plates. Cloth, \$4.50; leather, \$5.50

To the student, as to the physician, we would say, get *Taylor* first, and then add as means and inclination enable you.—*American Practitioner and News*.

It is the authority accepted as final by the courts of all English-speaking countries. The work will

be found to be thorough, authoritative and modern.—*Albany Law Journal*.

Probably the best work on the subject written in the English language. The work has been thoroughly revised and is up to date.—*Pacific Medical Journal*.

— ON POISONS IN RELATION TO MEDICINE AND MEDICAL JURISPRUDENCE. Third American from the third London edition. In one octavo volume of 788 pages, with 104 illustrations. Cloth, \$5.50; leather, \$6.50.

**TAYLOR (ROBERT W.).** GENITO-URINARY AND VENEREAL DISEASES AND SYPHILIS. New (2d) edition. In one very handsome octavo volume of 720 pages, with 130 engravings and 27 colored plates. Cloth, \$5.00, *Net*; leather, \$6.00, *Net*.

By long odds the best work on venereal diseases.—*Louisville Medical Monthly*.

The clearest, most unbiased and ably presented treatise as yet published on this vast subject.—*The Medical News*.

It is a veritable storehouse of our knowledge of the venereal diseases. It is commended as a conservative, practical, full exposition of the greatest value.—*Chicago Clinical Review*.

**TAYLOR (ROBERT W.).** A PRACTICAL TREATISE ON SEXUAL DISORDERS IN THE MALE AND FEMALE. New (2d) edition. In one 8vo. volume of 434 pages, with 91 engravings and 13 colored plates. Cloth, \$3.00, *net*.

The author has presented to the profession the ablest and most scientific work as yet published on sexual disorders, and one which, if carefully

followed, will be of unlimited value to both physician and patient.—*Medical News*.

— A CLINICAL ATLAS OF VENEREAL AND SKIN DISEASES. Including Diagnosis, Prognosis and Treatment. In eight large folio parts, measuring 14 x 18 inches, and comprising 213 beautiful figures on 58 full-page chromo-lithographic plates, 85 fine engravings and 425 pages of text. Complete work now ready. Price per part, sewed in heavy embossed paper, \$2.50. Bound in one volume, half Russia, \$27; half Turkey Morocco, \$28. *For sale by subscription only*. Address the publishers. Specimen plates by mail on receipt of ten cents.

**TAYLOR (SEYMOUR).** INDEX OF MEDICINE. A Manual for the use of Senior Students and others. In one large 12mo. volume of 802 pages. Cloth, \$3.75.



**THOMAS (T. GAILLARD) AND MUNDE (PAUL F.).** A PRACTICAL TREATISE ON THE DISEASES OF WOMEN. Sixth edition, thoroughly revised by PAUL F. MUNDE, M. D. In one large and handsome octavo volume of 824 pages, with 347 engravings. Cloth, \$5; leather, \$6.

The best practical treatise on the subject in the English language. It will be of especial value to the general practitioner as well as to the specialist. The illustrations are very satisfactory. Many of them are new and are particularly clear and attractive.—*Boston Med. and Sur. Jour.*

This work, which has already gone through five large editions, and has been translated into French, German, Spanish and Italian, is the most practical and at the same time the most complete treatise upon the subject.—*The Archives of Gynecology, Obstetrics and Pediatrics.*

**THOMPSON (W. GILMAN).** A TEXT-BOOK OF PRACTICAL MEDICINE. For Student's and Practitioners. In one handsome octavo volume of 1012 pages, with 79 engravings. Cloth, \$5.00, *net*; leather, \$6.00, *net*; half Morocco, \$6.50, *net*.

**THOMPSON (SIR HENRY).** CLINICAL LECTURES ON DISEASES OF THE URINARY ORGANS. Second and revised edition. In one octavo vol. of 203 pp., with 25 engravings. Cloth, \$2.25.

— **THE PATHOLOGY AND TREATMENT OF STRICTURE OF THE URETHRA AND URINARY FISTULÆ.** From the third English edition. In one octavo volume of 359 pages, with 47 engravings and 3 lithographic plates. Cloth, \$3.50.

**THOMSON (JOHN).** DISEASES OF CHILDREN. In one crown octavo volume of 350 pages, with 52 illus. Cloth, \$1.75, *net*.

In this admirable work the subject is approached from a purely clinical stand-point. It differs from anything that has yet appeared upon diseases of children, and does not

encroach upon any existing work. It contains many things not to be found in the text-books, and is practical in the extreme.—*Archives of Pediatrics.*

**TIRARD (NESTOR).** MEDICAL TREATMENT OF DISEASES AND SYMPTOMS. Handsome octavo volume of 627 pages. Cloth, \$4.00, *net*.

This work will rapidly come into favor with students and practitioners. It deals comprehensively with therapeutical medications and presents a great number of well-selected formulas of every day use. Certainly

this is a work destined to become popular, and we take great pleasure in commending it in the highest terms.—*Nashville Journal of Medicine and Surgery.*

**TODD (ROBERT BENTLEY).** CLINICAL LECTURES ON CERTAIN ACUTE DISEASES. In one 8vo. vol. of 320 pp., cloth, \$2.50.

**TREVES (FREDERICK).** OPERATIVE SURGERY. In two 8vo. vols. containing 1550 pp., with 422 illus. Cloth, \$9; leath., \$11.

— **A SYSTEM OF SURGERY.** In Contributions by Twenty-five English Surgeons. In two large octavo volumes. Vol. I., 1178 pages, with 463 engravings and 2 colored plates. Vol. II., 1120 pages, with 487 engravings and 2 colored plates. Complete work, cloth, \$16.00.



**TREVES (FREDERICK).** SURGICAL APPLIED ANATOMY. New edition. In one 12mo. volume of 600 pages, with 61 engravings. *Shortly.* See *Student's Series of Manuals*, page 27.

**TUTTLE (GEORGE M.).** A POCKET TEXT-BOOK OF DISEASES OF CHILDREN. In one handsome 12mo. volume of 374 pages, with 5 plates. Cloth, \$1.50, *net*; flexible red leather, \$2.00, *net*. *Lea's Series of Pocket Text-books*, edited by BERN B. GALLAUDET, M. D. See p. 17.

It is a good work—the author having condensed most of the leading points in connection with diseases of infancy and childhood into short and readable chapters.—*Virginia Medical Semi-Monthly*.

**VAUGHAN (VICTOR C.) AND NOVY (FREDERICK G.).** PTOMAINS, LEUCOMAINS, TOXINS AND ANTITOXINS, or the Chemical Factors in the Causation of Disease. New (4th) edition. In one 12mo. volume of about 650 pages. *Shortly.*

The work has been brought down to date, and will be found entirely satisfactory.—*Journal of the American Medical Association*.

The most exhaustive and most recent presentation of the subject.—*American Jour. of the Med. Sciences*.

The present edition has been not only thoroughly revised throughout but also greatly enlarged, ample consideration being given to the new subjects of toxins and antitoxins.—*Tri-State Medical Journal*.

**VISITING LIST.** THE MEDICAL NEWS VISITING LIST for 1902. Four styles: Weekly (dated for 30 patients); Monthly (undated for 120 patients per month); Perpetual (undated for 30 patients each week); and Perpetual (undated for 60 patients each week). The 60-patient book consists of 256 pages of assorted blanks. The first three styles contain 32 pages of important data, thoroughly revised, and 160 pages of assorted blanks. Each in one volume, price, \$1.25. With thumb-letter index for quick use, 25 cents extra. Special rates to advance-paying subscribers to THE MEDICAL NEWS or THE AMERICAN JOURNAL OF THE MEDICAL SCIENCES, or both. See p. 32.

**WATSON (THOMAS).** LECTURES ON THE PRINCIPLES AND PRACTICE OF PHYSIC. A new American from the fifth and enlarged English edition, with additions by H. HARTSHORNE, M. D. In two large 8vo. vols. of 1840 pp., with 190 cuts. Cloth, \$9; leather, \$11.

**WEST (CHARLES).** LECTURES ON THE DISEASES PECULIAR TO WOMEN. Third American from the third English edition. In one octavo volume of 543 pages. Cloth, \$3.75; leather, \$4.75.

— ON SOME DISORDERS OF THE NERVOUS SYSTEM IN CHILDHOOD. In one small 12mo. volume of 127 pages. Cloth, \$1.

**WHARTON (HENRY R.).** MINOR SURGERY AND BANDAGING. New (4th) edition. In one 12mo. volume of 594 pages, with 502 engravings, many of which are photographic. \$3.00, *net*.

The part devoted to bandaging is perhaps the best exposition of the subject in the English language. It can be highly commended to the student, the practitioner and the specialist.—*The Chicago Medical Recorder*.

Well written, conveniently arranged and amply illustrated. It covers the field so fully as to render it a valuable text-book, as well as a work of ready reference for surgeons.—*North Amer. Practitioner*.

**WHITLA (WILLIAM).** DICTIONARY OF TREATMENT, OR THERAPEUTIC INDEX. Including Medical and Surgical Therapeutics. In one square octavo volume of 917 pages. Cloth, \$4.

**WHITMAN'S (ROYAL).** ORTHOPEDIC SURGERY. One octavo volume of 642 pages, with 447 illustrations. Cloth, \$5.50, *net*.

**WILLIAMS (DAWSON).** THE MEDICAL DISEASES OF CHILDREN. New (2d) edition. Specially revised for America by F. S. CHURCHILL, A.M., M.D. In one octavo volume of 538 pages, with 52 illustrations, and 2 plates. Cloth, \$3.50, *net*.

The descriptions of symptoms are full, and the treatment recommended will meet general approval. Under each disease are given the symptoms, diagnoses, prognosis, complications, and treatment. The work is up to date in every sense.—*The Charlotte Medical Journal*.

**WILSON (ERASMUS).** A SYSTEM OF HUMAN ANATOMY. A new and revised American from the last English edition. Illustrated with 397 engravings. In one octavo volume of 616 pages. Cloth, \$4; leather, \$5.

**WINCKEL** ON PATHOLOGY AND TREATMENT OF CHILDREN. Translated by JAMES R. CHADWICK, A.M., M.D. With additions by the Author. In one octavo volume of 484 pages. Cloth, \$4.

**WÖHLER'S** OUTLINES OF ORGANIC CHEMISTRY. Translated from the eighth German edition, by IRA REMSEN, M.D. In one 12mo. volume of 550 pages. Cloth, \$3.

**YEO (I. BURNEY).** FOOD IN HEALTH AND DISEASE. Second edition. In one 12mo. volume of 592 pages, with 4 engravings. Cloth, \$2.50. See *Series of Clinical Manuals*, page 26.

We doubt whether any book on dietetics has been of greater or more widespread usefulness than has this much-quoted and much-consulted work of Dr. Yeo's. The value of the work is not to be overestimated.—*New York Medical Journal*.

**YOUNG (JAMES K.).** ORTHOPEDIC SURGERY. In one 8vo. volume of 475 pages, with 286 illustrations. Cloth, \$4; leather, \$5.

In studying the different chapters, one is impressed with the thoroughness of the work. The illustrations are numerous—the book thoroughly practical.—*Medical News*.

It is a thorough, a very comprehensive work upon this legitimate

surgical specialty and every page abounds with evidences of practicality. It is the clearest and most modern work upon this growing department of surgery.—*The Chicago Clinical Review*.

# PERIODICALS.

## PROGRESSIVE MEDICINE.

A Quarterly Digest of New Methods, Discoveries, and Improvements in the Medical and Surgical Sciences by Eminent Authorities. Edited by Dr. Hobart Amory Hare. In four abundantly illustrated, cloth bound, octavo volumes, of 400-500 pages each, issued quarterly, commencing March 1st, 1899. Per annum (4 volumes), \$10.00 delivered.

## THE MEDICAL NEWS.

Weekly, \$4.00 per Annum.

Each number contains 40 quarto pages, abundantly illustrated. A crisp, fresh weekly professional newspaper.

## THE AMERICAN JOURNAL OF THE MEDICAL SCIENCES.

Monthly, \$4.00 Per Annum.

Each issue contains 128 octavo pages, fully illustrated. The most advanced and enterprising American exponent of scientific medicine.

## THE MEDICAL NEWS VISITING LIST.

Four styles, Weekly (dated for 30 patients); Monthly (undated, for 120 patients per month); Perpetual (undated, for 30 patients weekly per year); and Perpetual (undated, for 60 patients per year). Each style in one wallet-shaped book, leather bound, with pocket, pencil and rubber. Price, each, \$1.25. Thumb-letter index, 25 cents extra.

## THE MEDICAL NEWS POCKET FORMULARY.

New (3d) Edition.

Containing over 1700 prescriptions representing the latest and most approved methods of administering remedial agents. Strongly bound in leather; with pocket and pencil. Price, \$1.50, net.

## COMBINATION RATES:

PER ANNUM.	American Journal of the Medical Science, . . . . .	Alone. \$ 4.00	In Combination.
	Medical News . . . . .	4.00	\$7.50 } \$15.00
	Progressive Medicine . . . . .	10.00	
	Medical News Visiting List . . . . .	1.25	
	Medical News Formulary . . . . .	1.50 net,	

In all \$20.75 for \$16.00

First four above publications in combination . . . \$15.75

All above publications in combination . . . . . 16.00

Other Combinations will be quoted on request.

Full Circulars and Specimens free.

## LEA BROTHERS & CO., Publishers,

706, 708 & 710 Sansom St., Philadelphia.

111 Fifth Avenue, New York.









## Date Due

YALE  
MEDICAL  
LIBRARY

Demco 293-5

Accession no.

2095

Author

Bacon, G.

Manual of otology

Call no.

19th cent.

RF121  
90QB

